2- This arrow point to ?



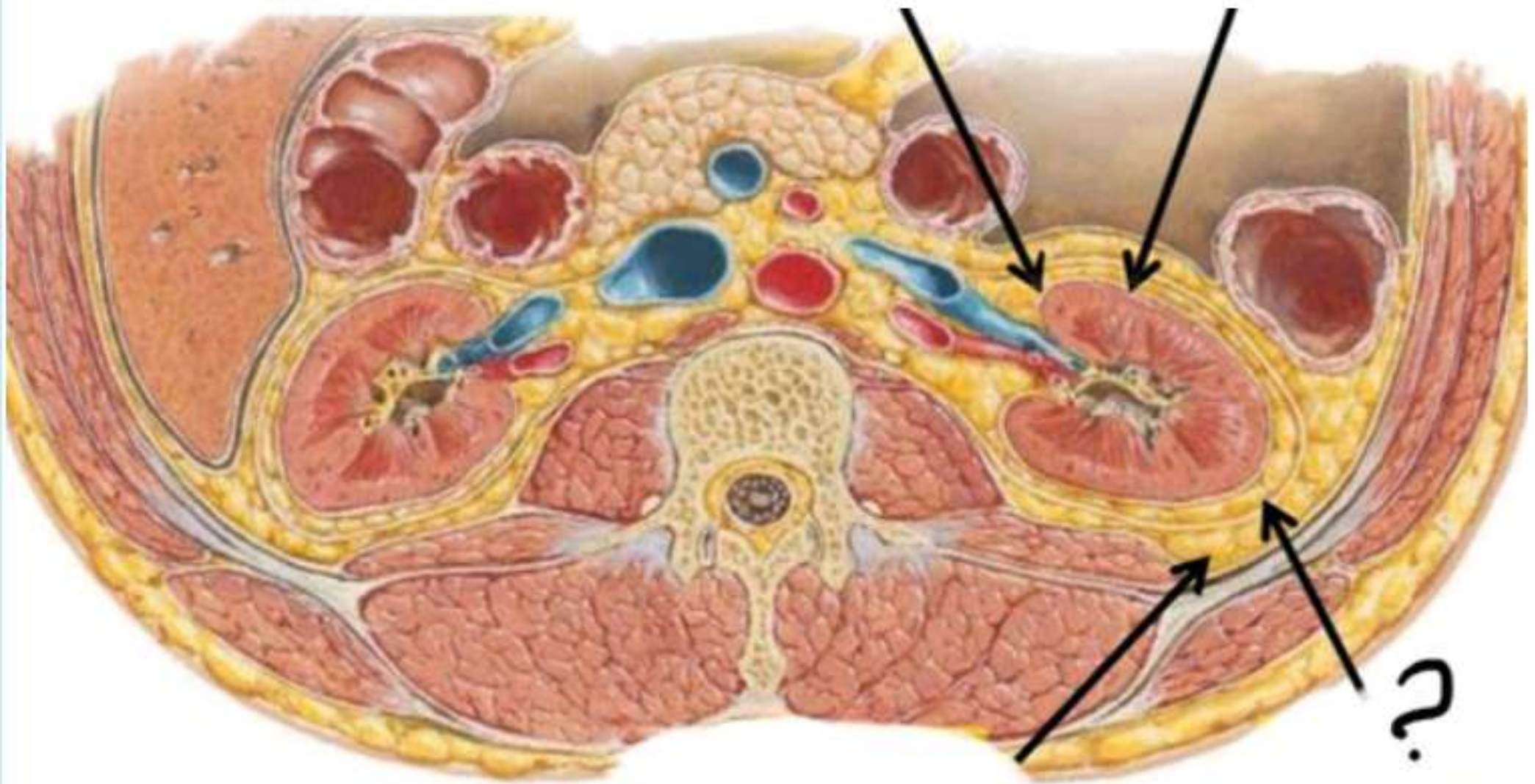

a. Renal fascia ✓

b. Renal fat

c. Perirenal fat

d. Renal capsule

1- Which of the following this nerve supply ?



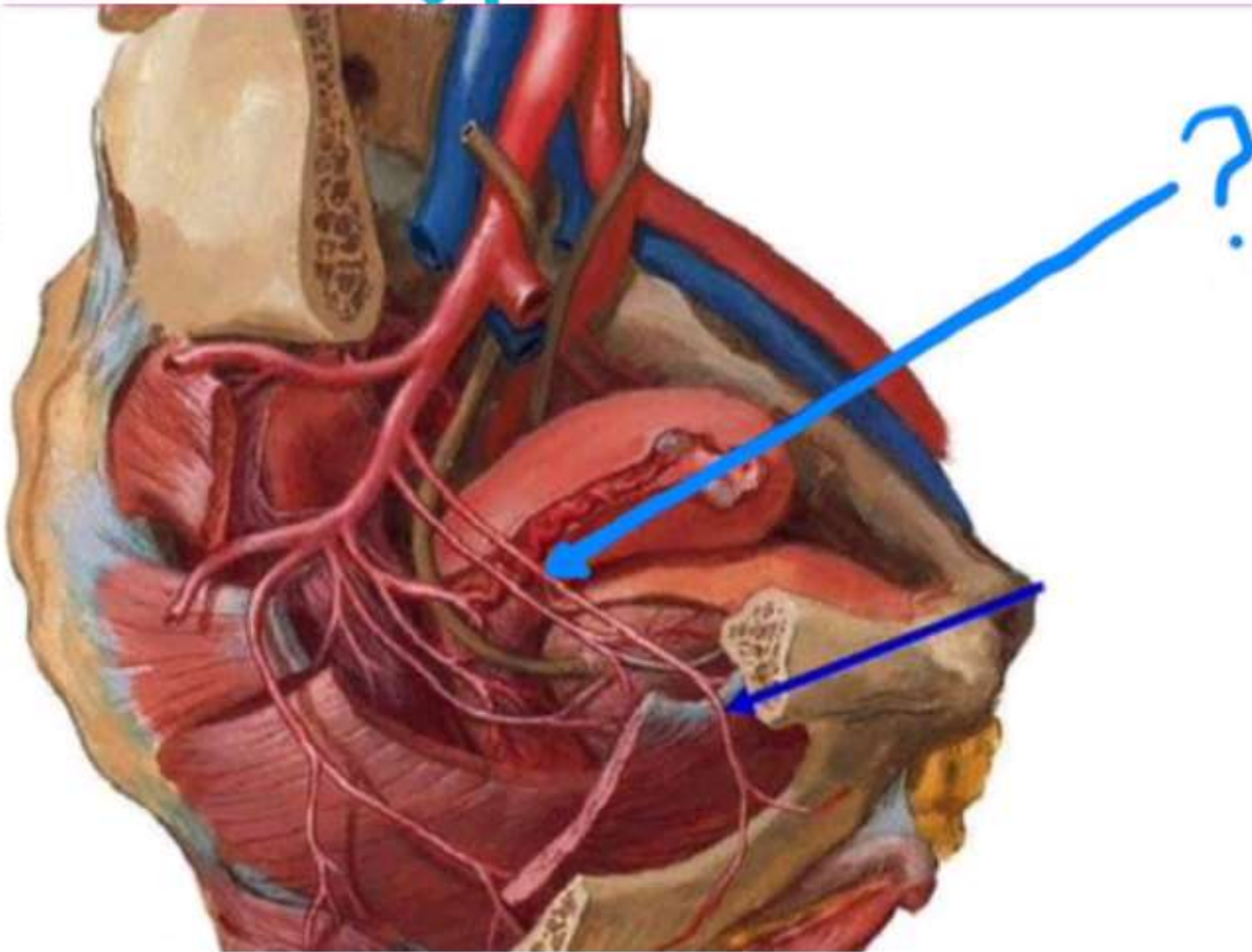

- a. Medial side of the thigh ✓
- b. Testis
- c. Labia minora

What is the labelled structure?



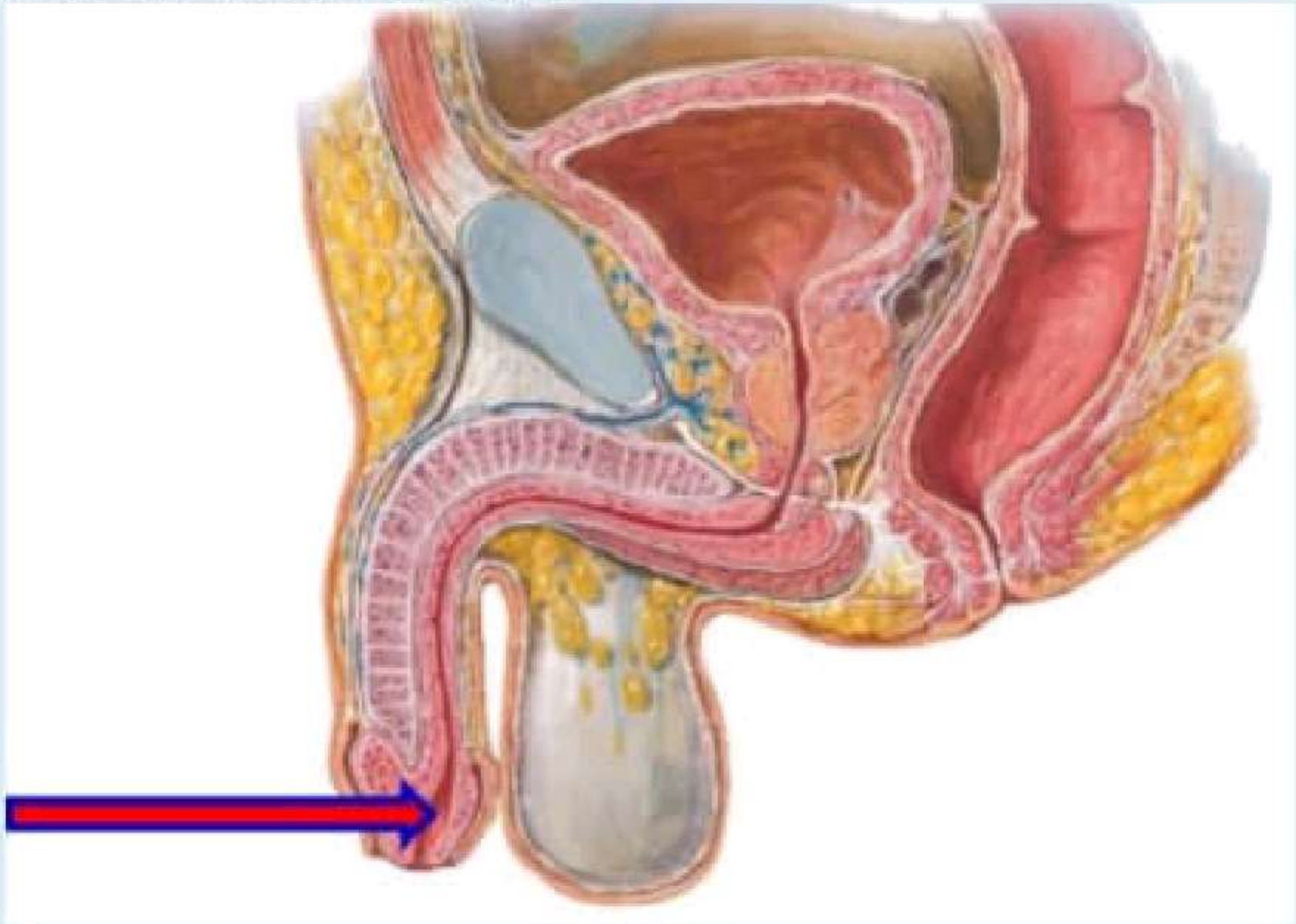

Select one:

- ☐ a. Corpus cavernosum
- ☐ b. Body of penis
- ☐ c. Bulbus spongiosus
- ☒ d. Navicular fossa
- ☐ e. Glans penis

What is the labelled structure?



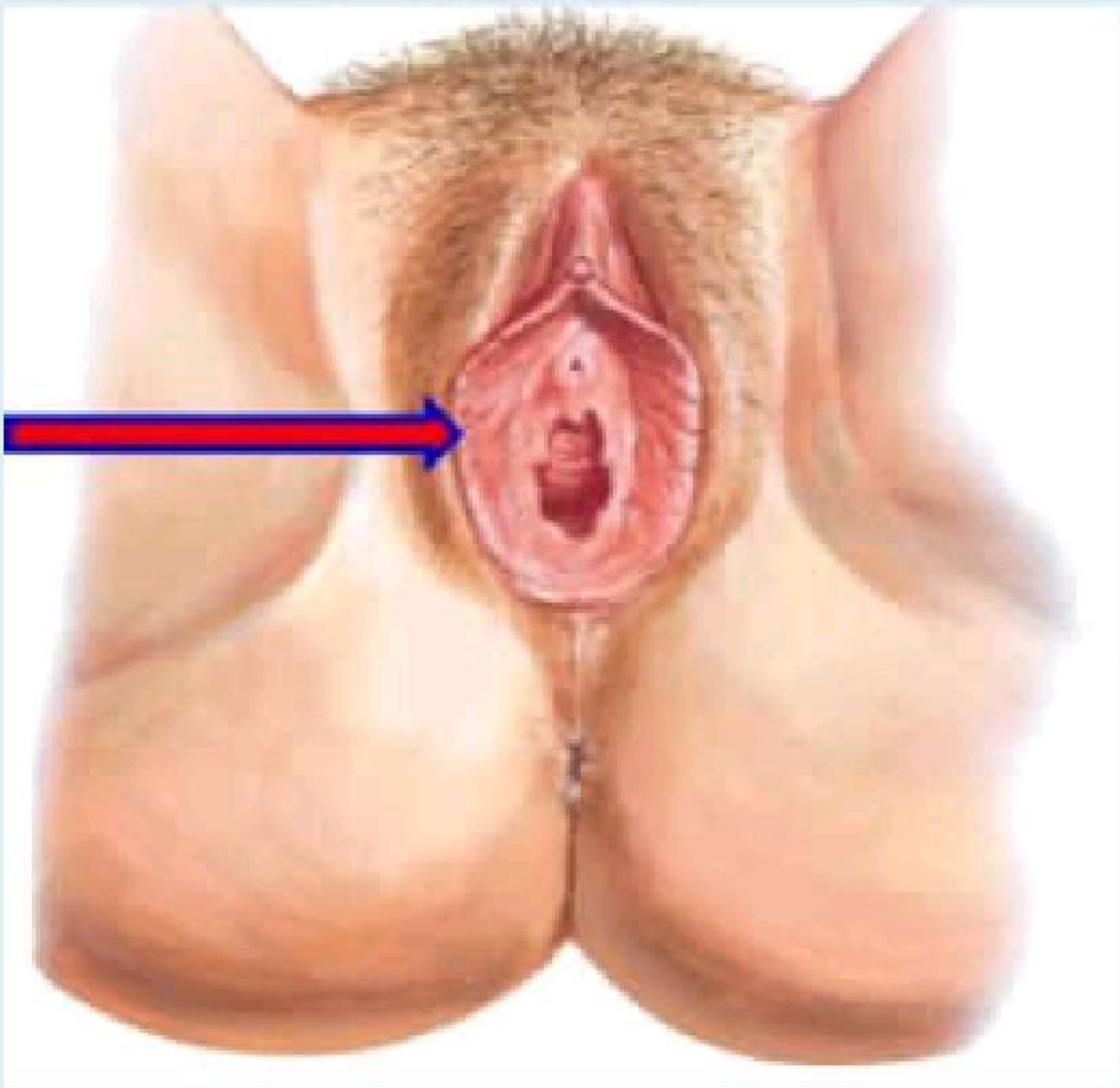

Select one:

- ☐ a. Labia majora
- ☐ b. Vestibule
- ☒ c. Labia minora
- ☐ d. Clitoris
- ☐ e. Mons pubis



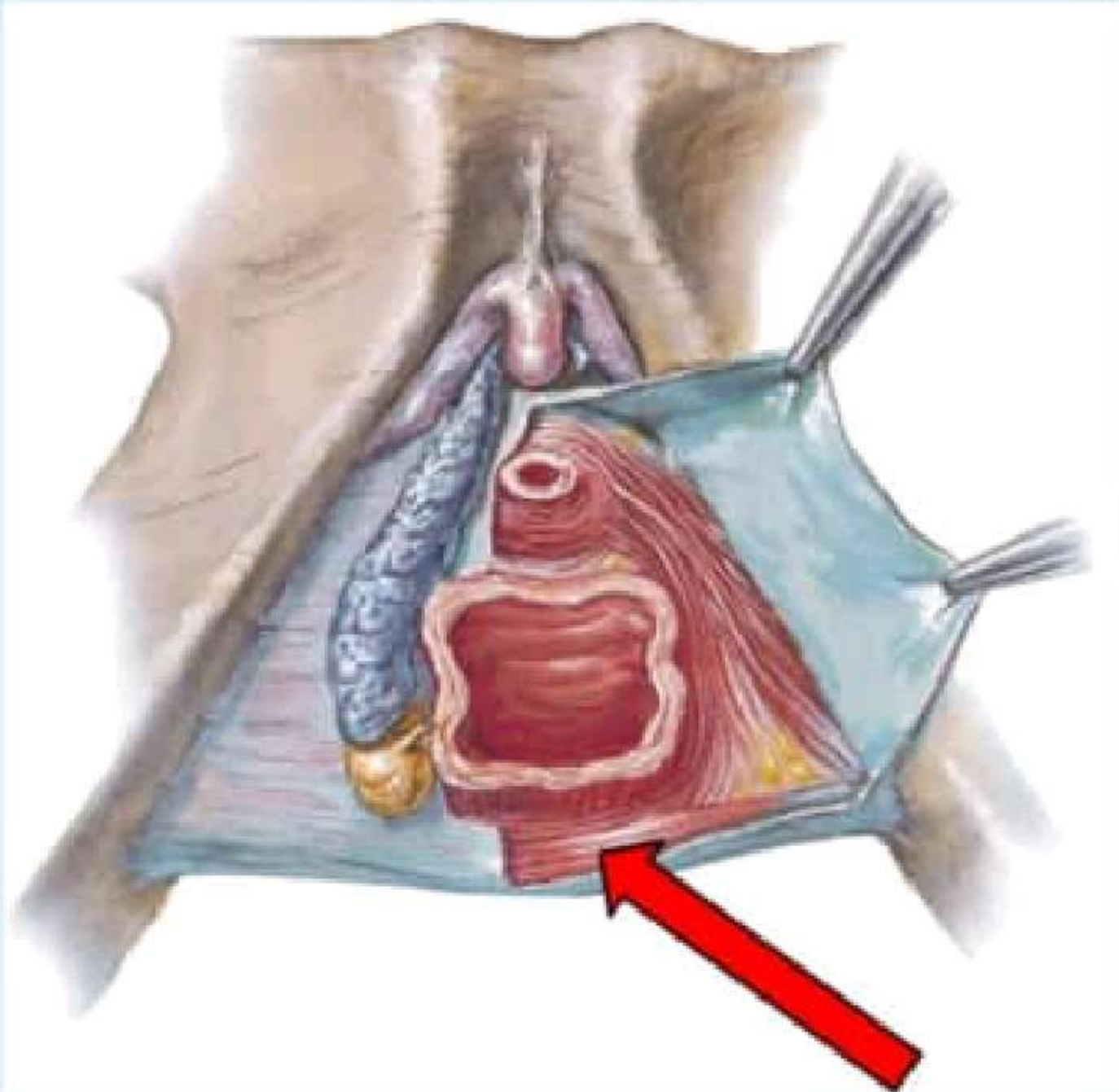

Select one:

- ☐ a. The sphincter urethrae
- ☐ b. The superficial transverse perineal muscle
- ☒ c. Contents of the deep perineal pouch
- ☐ d. Sphincter Vaginalis
- ☐ e. Contents of the superficial perineal pouch

What is the labelled structure?

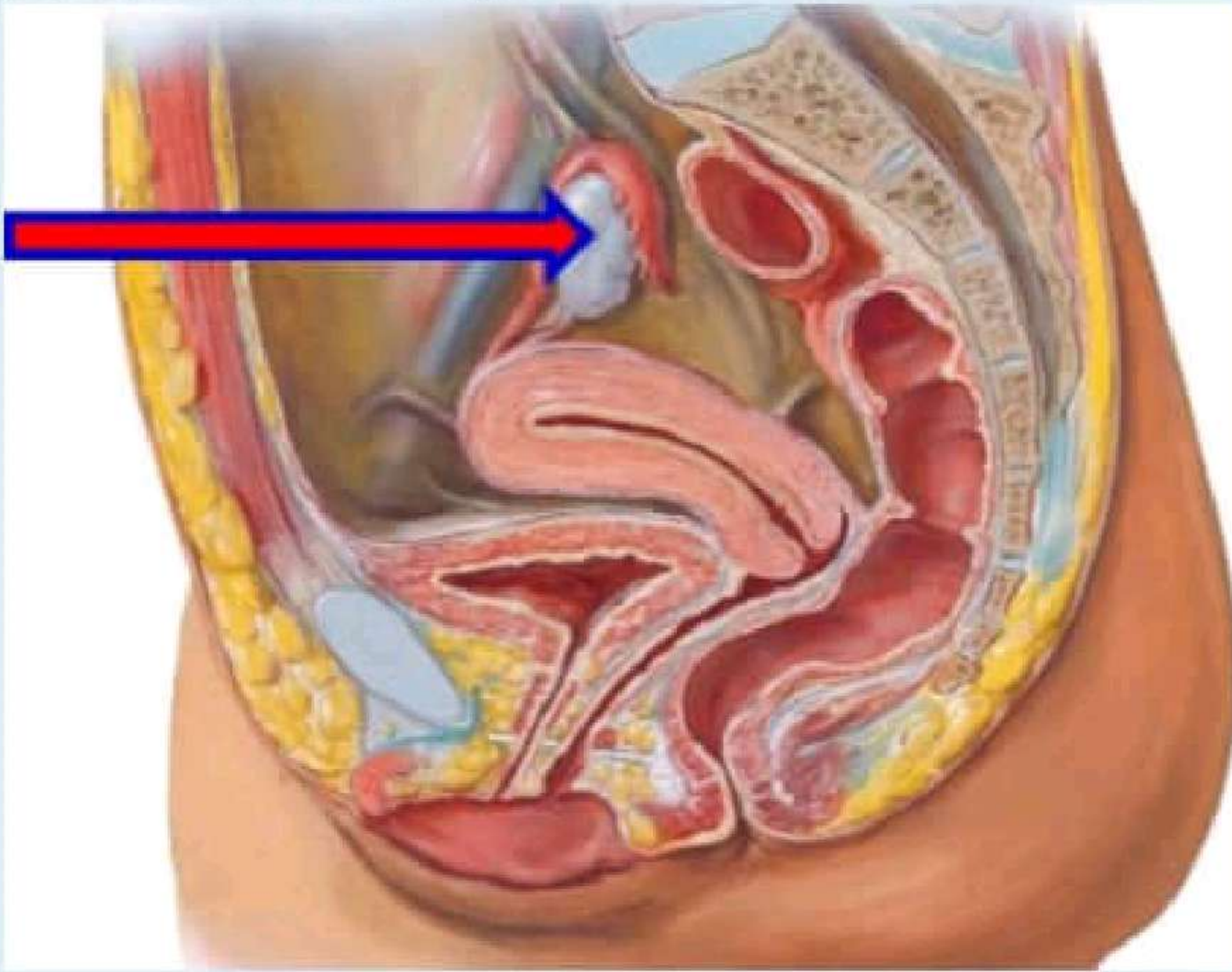

Select one:

- ☒ a. Ovary
- ☐ b. Fundus of uterus
- ☐ c. Cervix of uterus
- ☐ d. Vagina

Activate V
Go to Setting

The pointed part is (be specific):



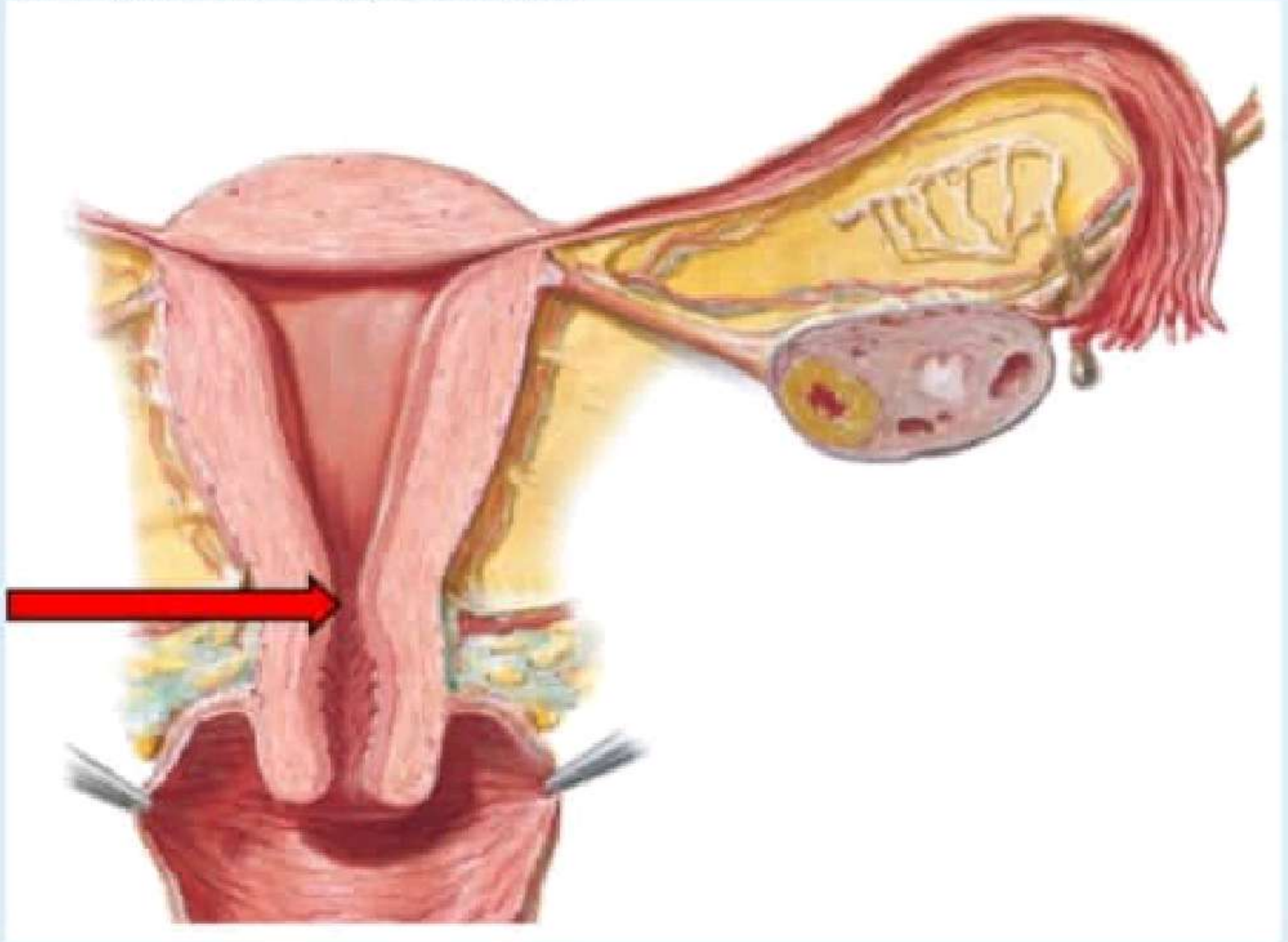

Select one:

- ☐ a. The external os
- ☐ b. The Fundus
- ☐ c. The cervical canal
- ☐ d. The isthmus
- ☒ e. The internal os

The labeled structure is:



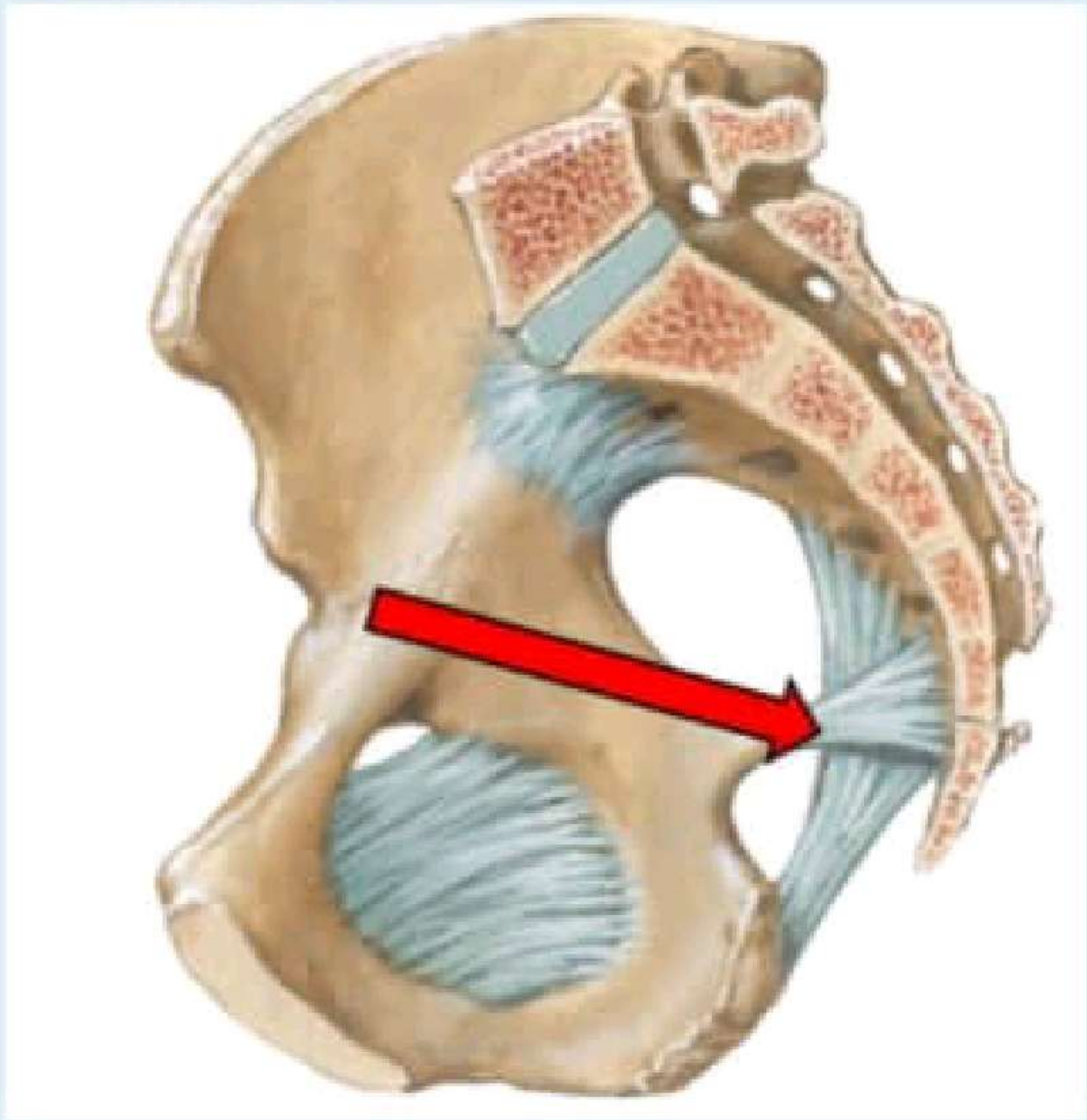

Select one:

- ☐ a. The sacrotuberous ligaments
- ☒ b. Part of the lateral pelvic wall
- ☐ c. Part of the posterior pelvic wall
- ☐ d. Part of the anterior pelvic wall
- ☐ e. An obstetric standpoint

The labeled structure is:

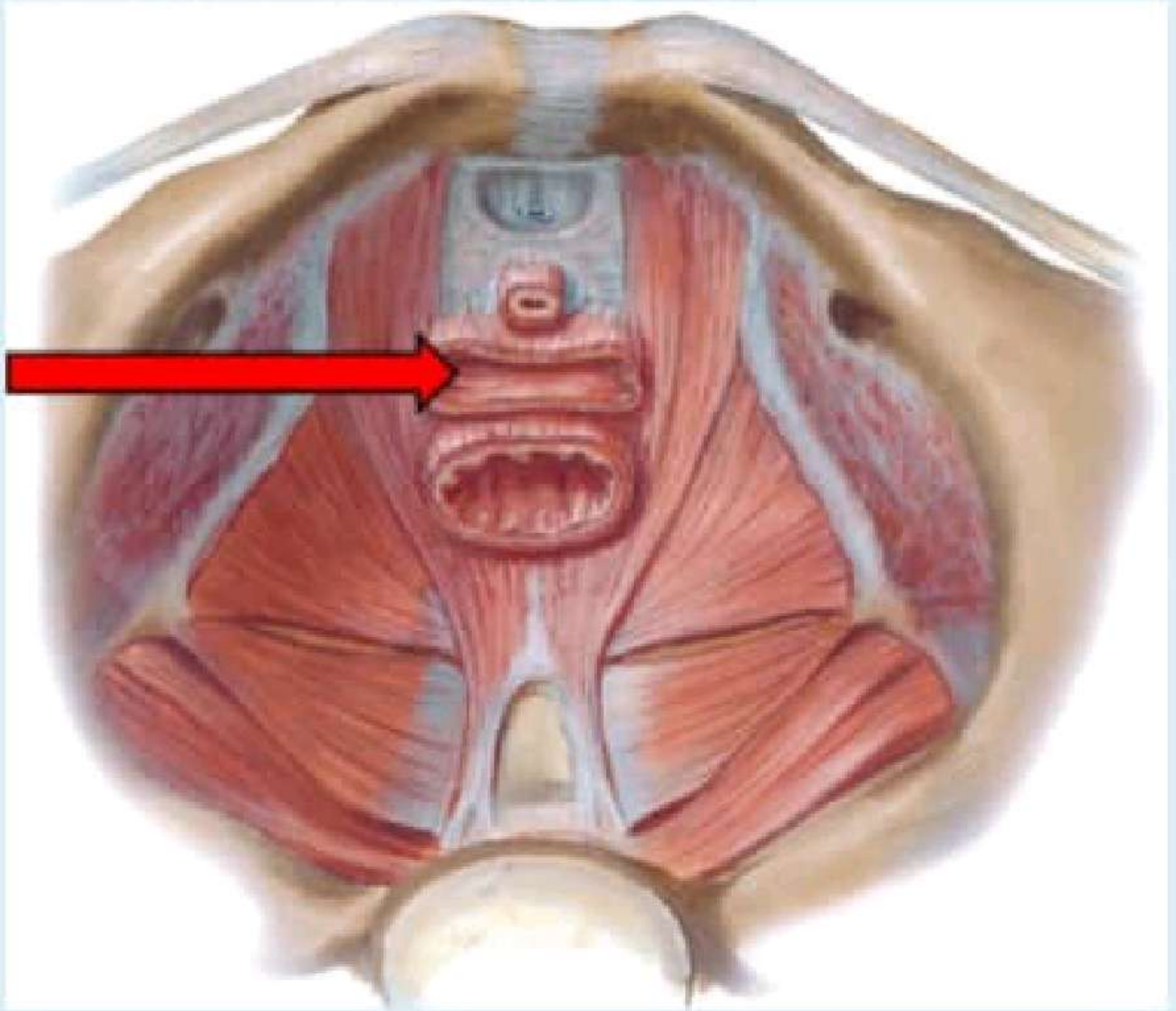

Select one:

- ☐ a. Urethra
- ☐ b. Bartholin gland
- ☐ c. Rectum
- ☒ d. Vagina
- ☐ e. Vulva

perineal body : عبادة العايد

بس مش متأكدة اذا هذه الصورة اللي جات بالضبط و لا غيرها



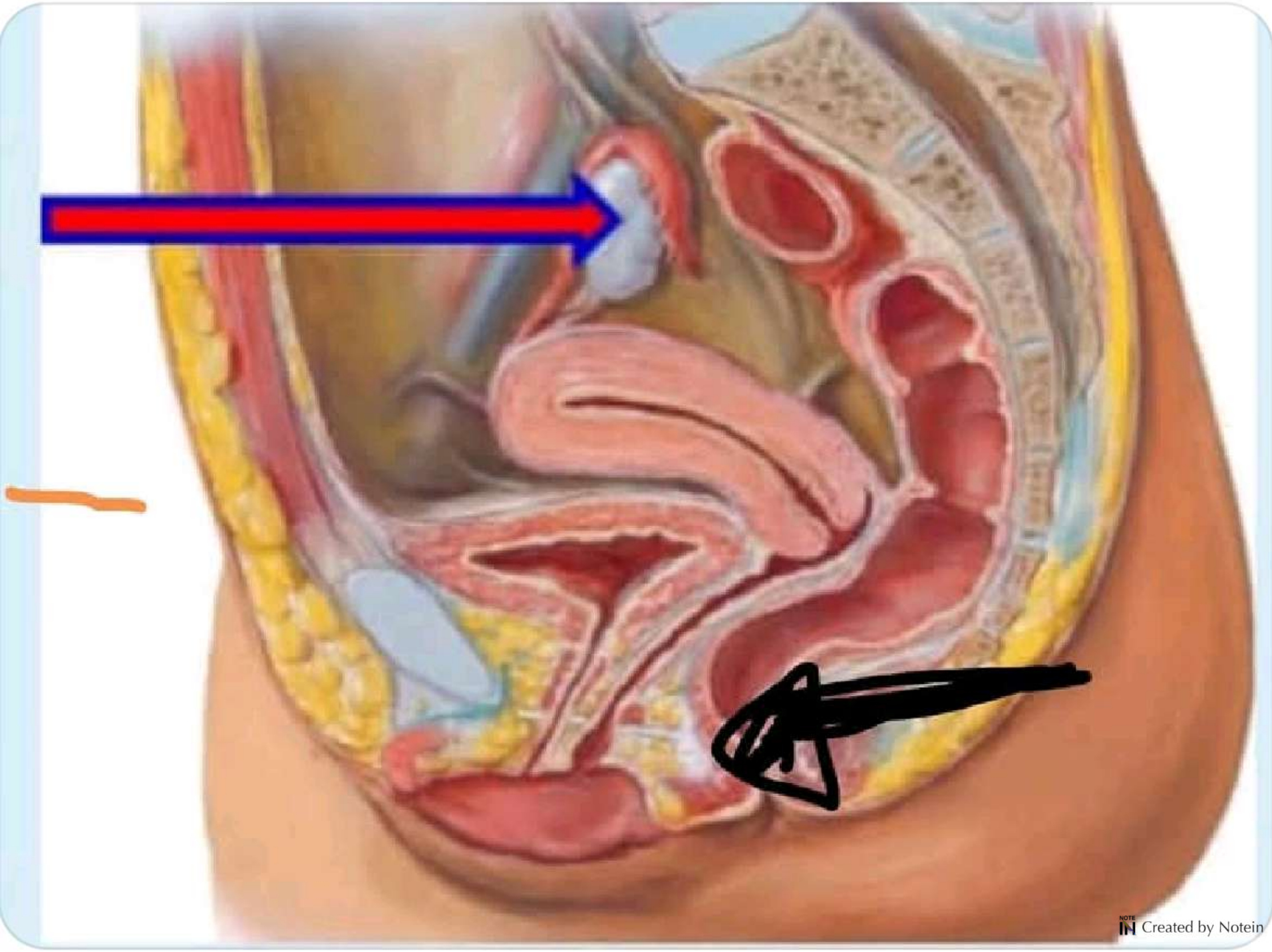

Round
ligament
of uterus



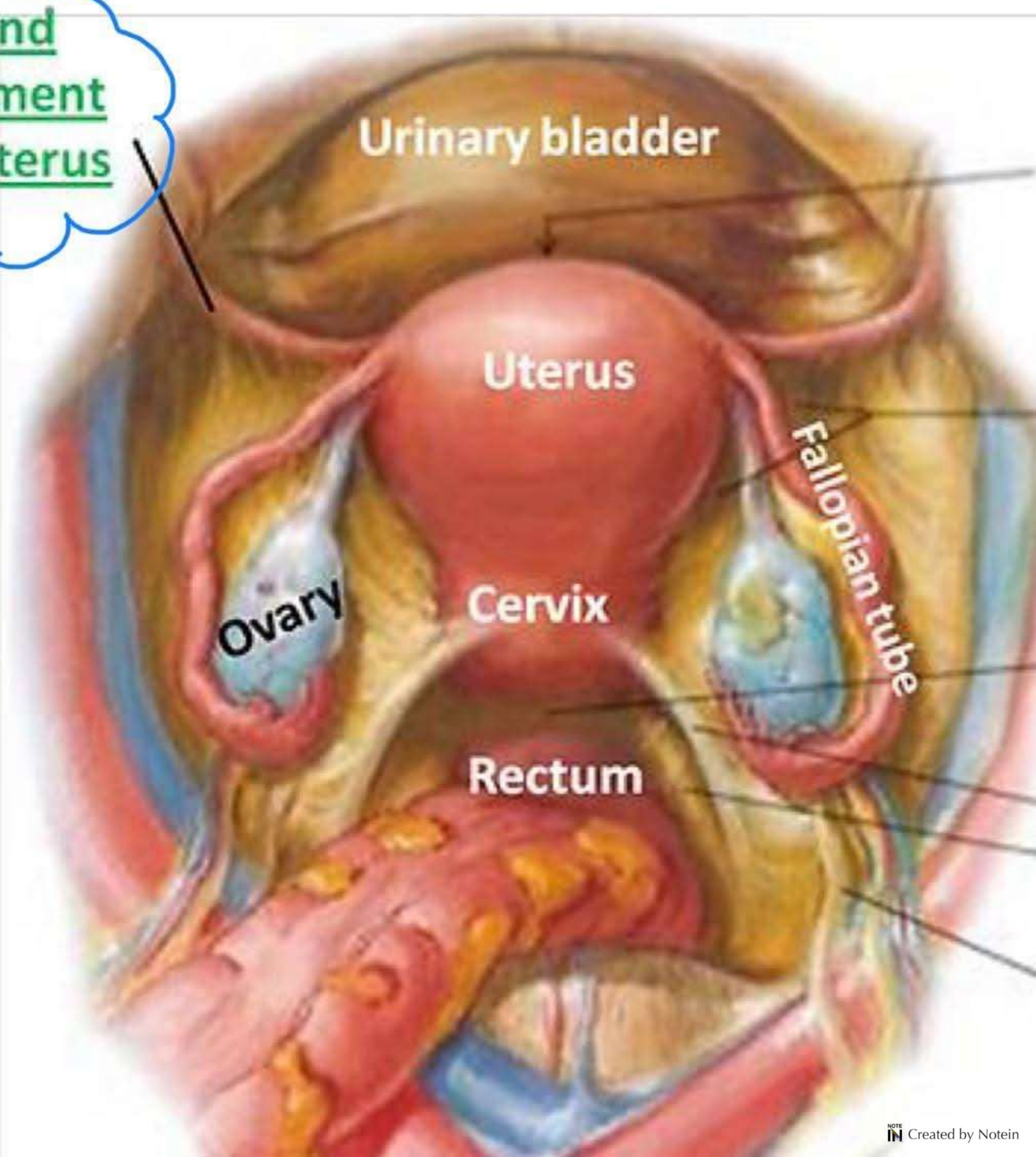

Urinary bladder

Uterus

Ovary

Cervix

Fallopian tube

Rectum



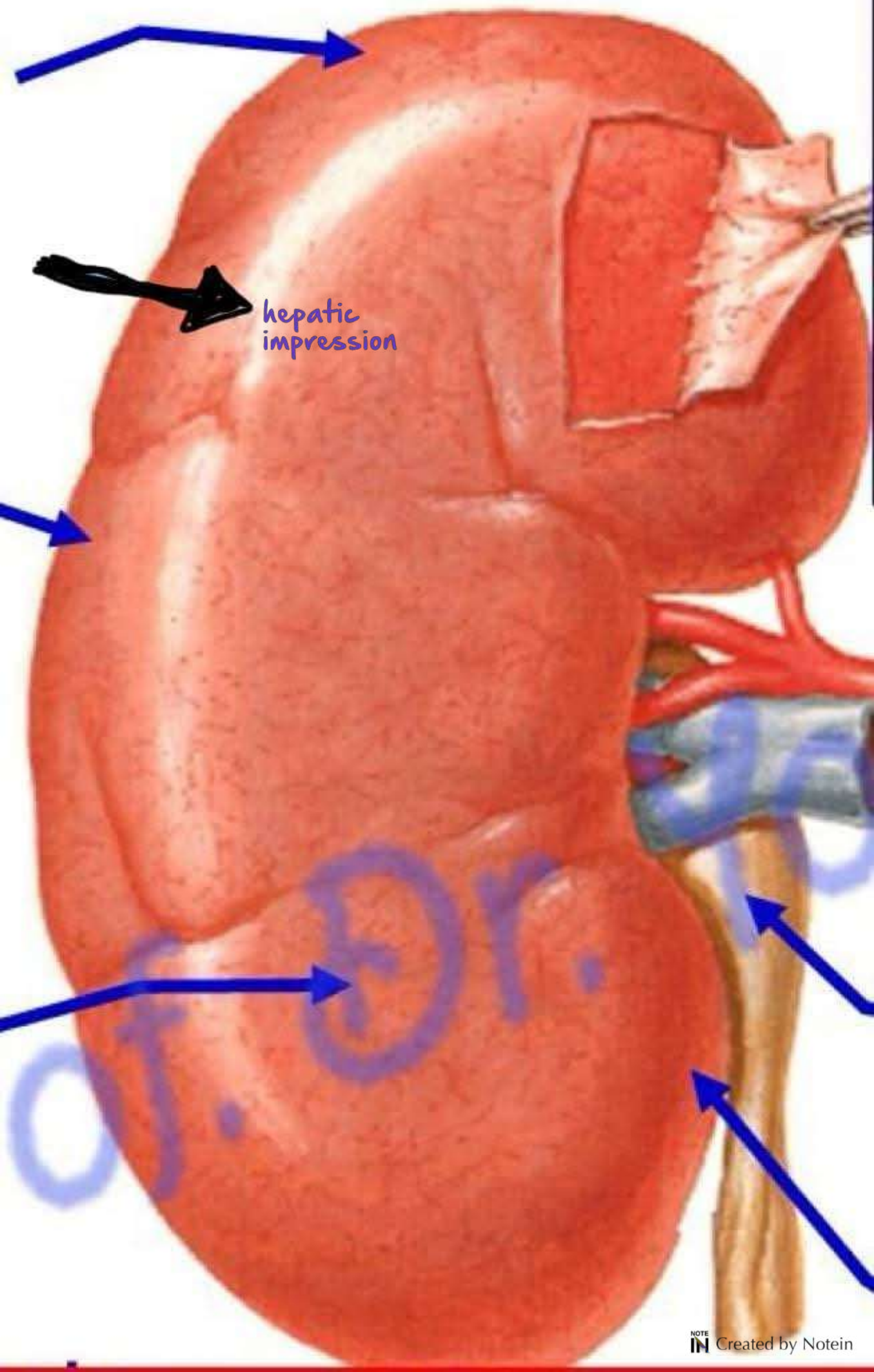

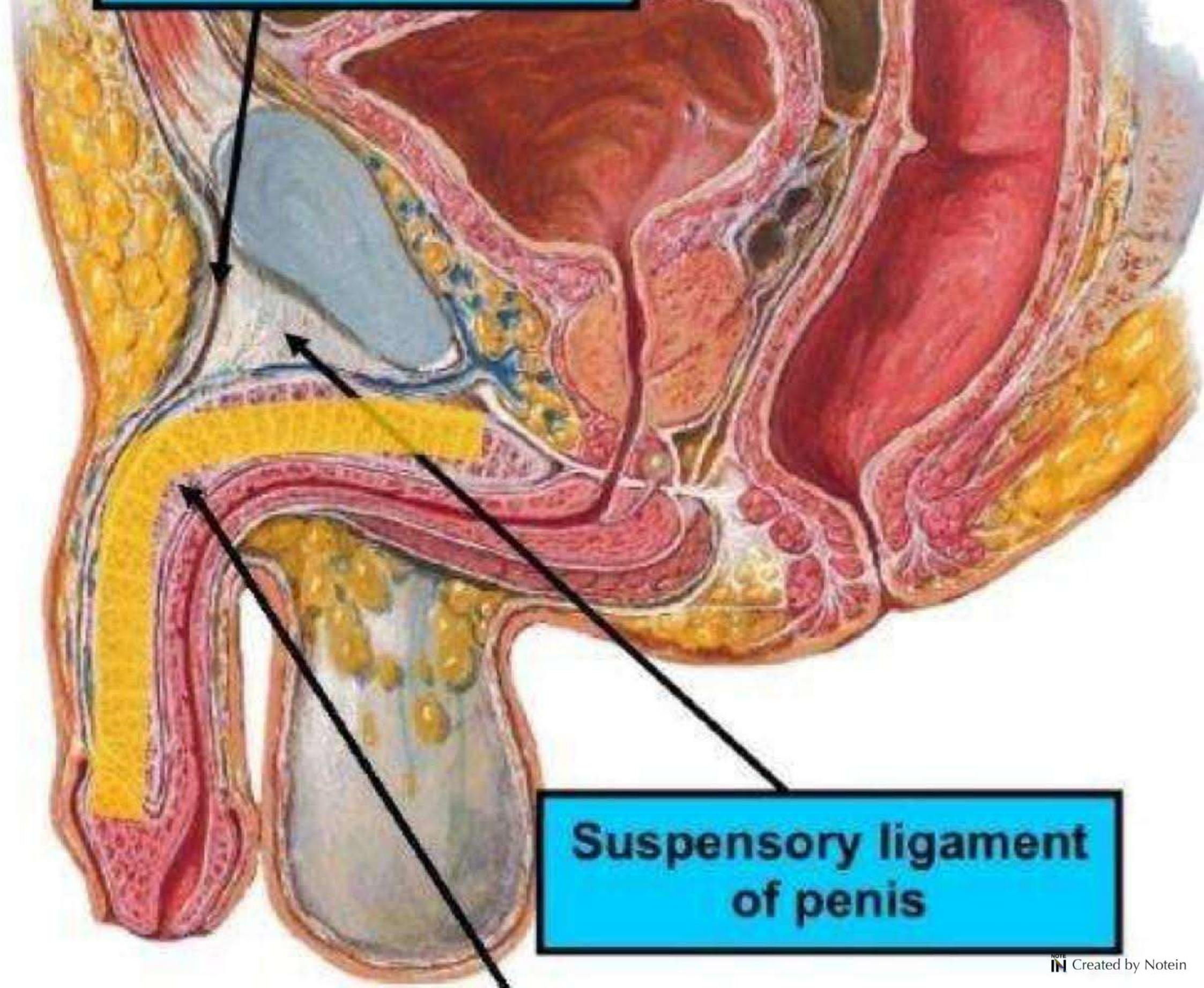

**Suspensory ligament
of penis**

Identify :



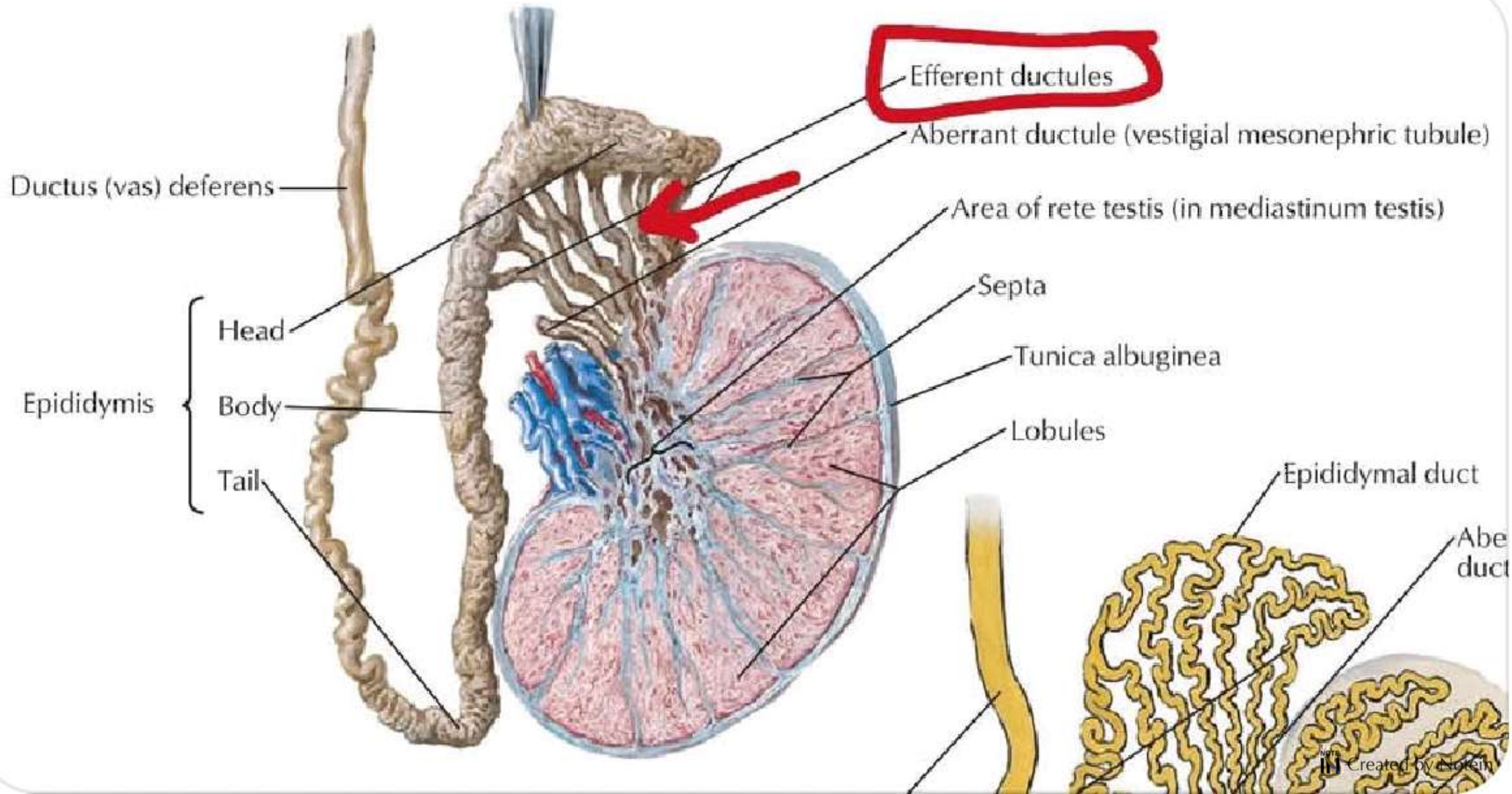

Identify :



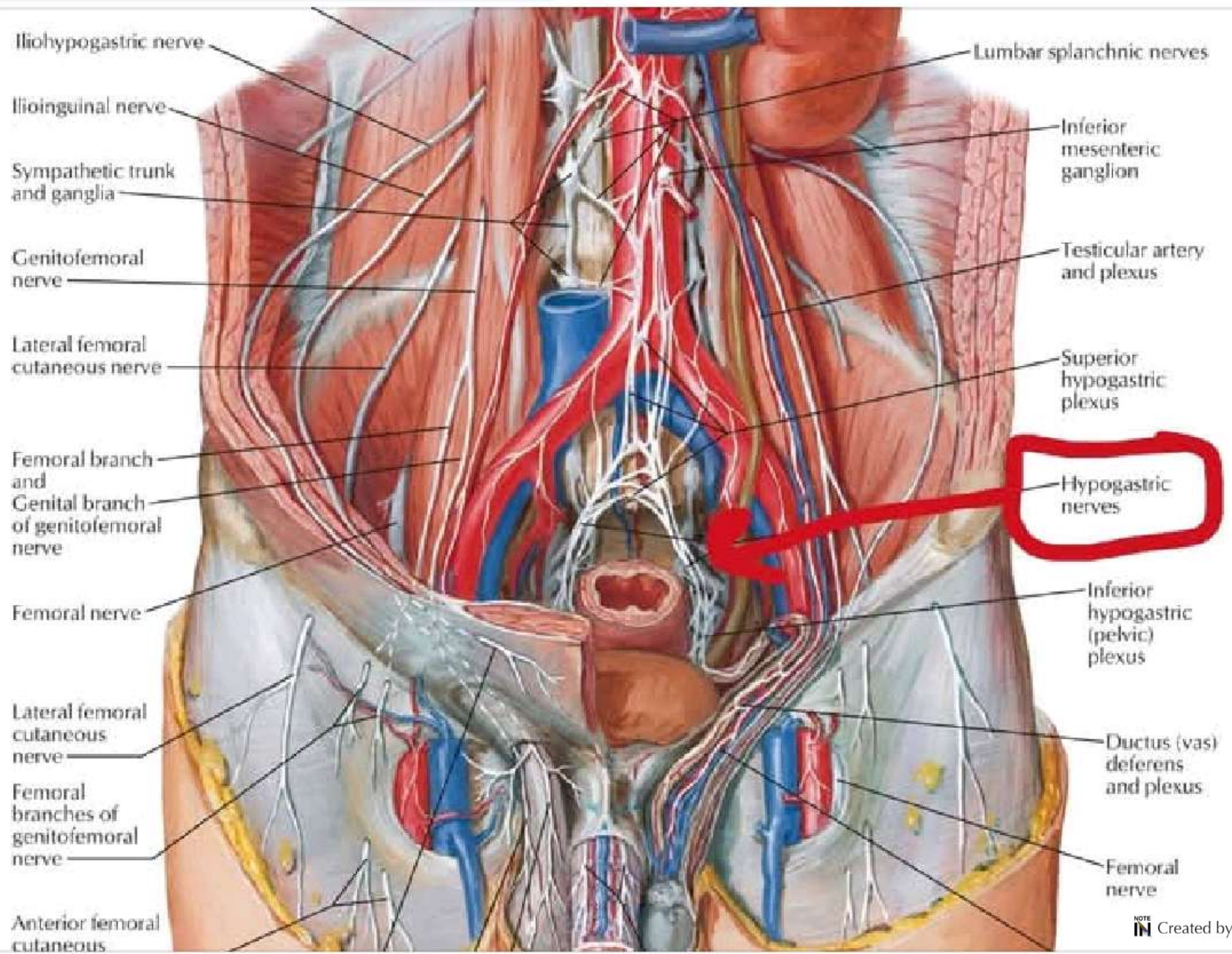

Identify :

A) crura

B) bulb



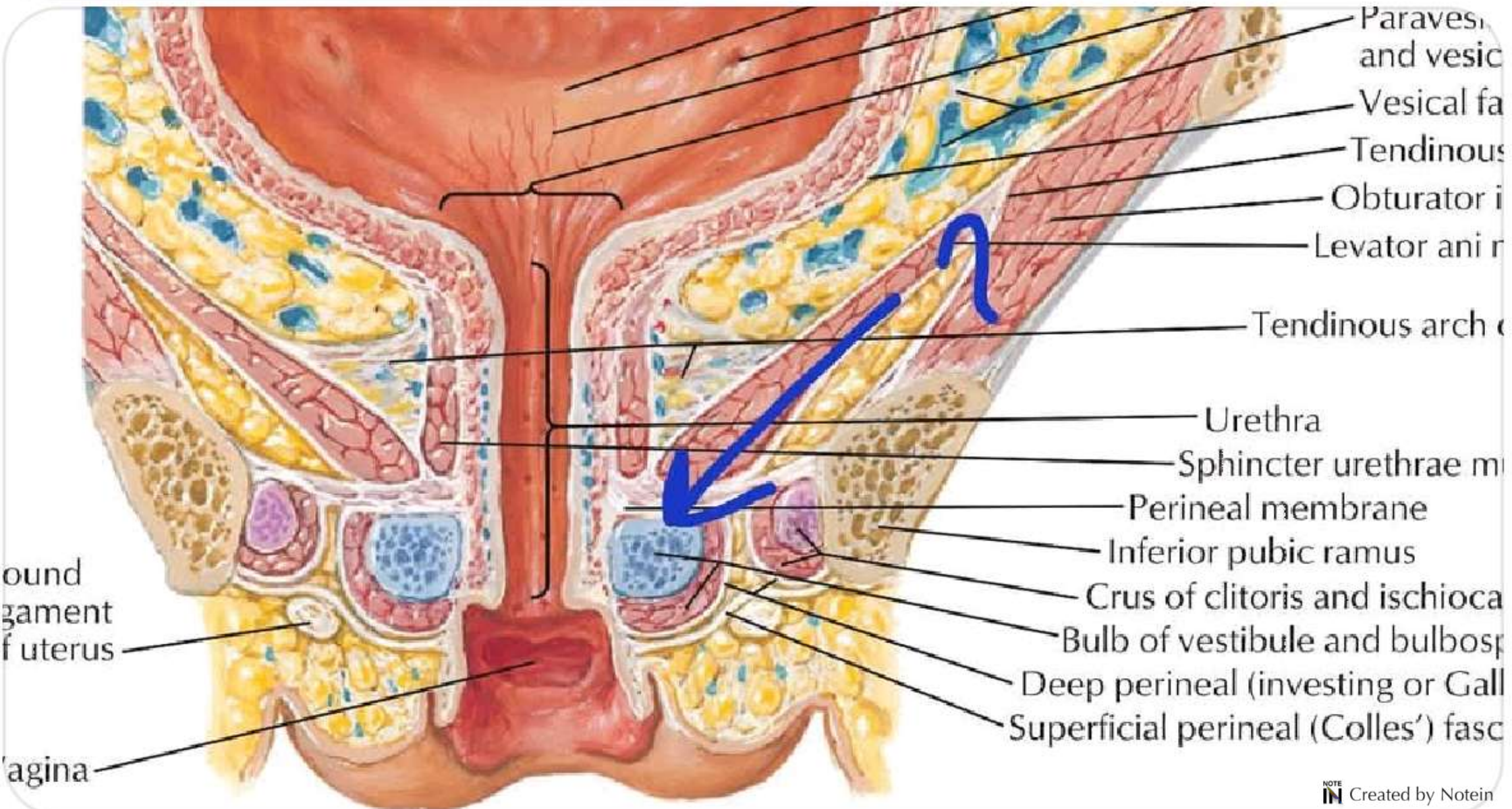

Identify :

A) perineum

B) perinial membrane

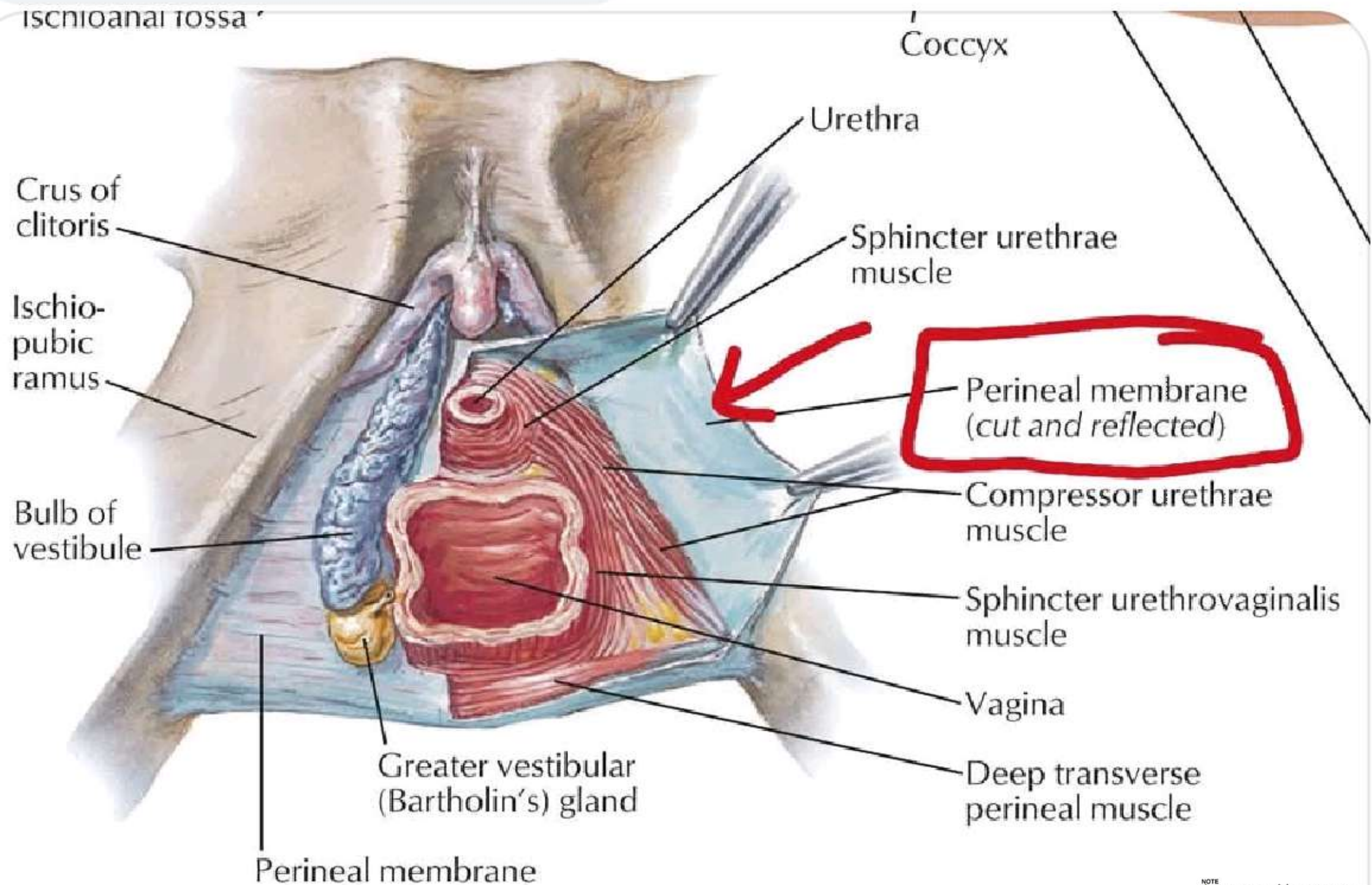

Identify :

- A) superior gluteal
- B) inferior gluteal
- C) internal pudendal
- D) lateral sacral







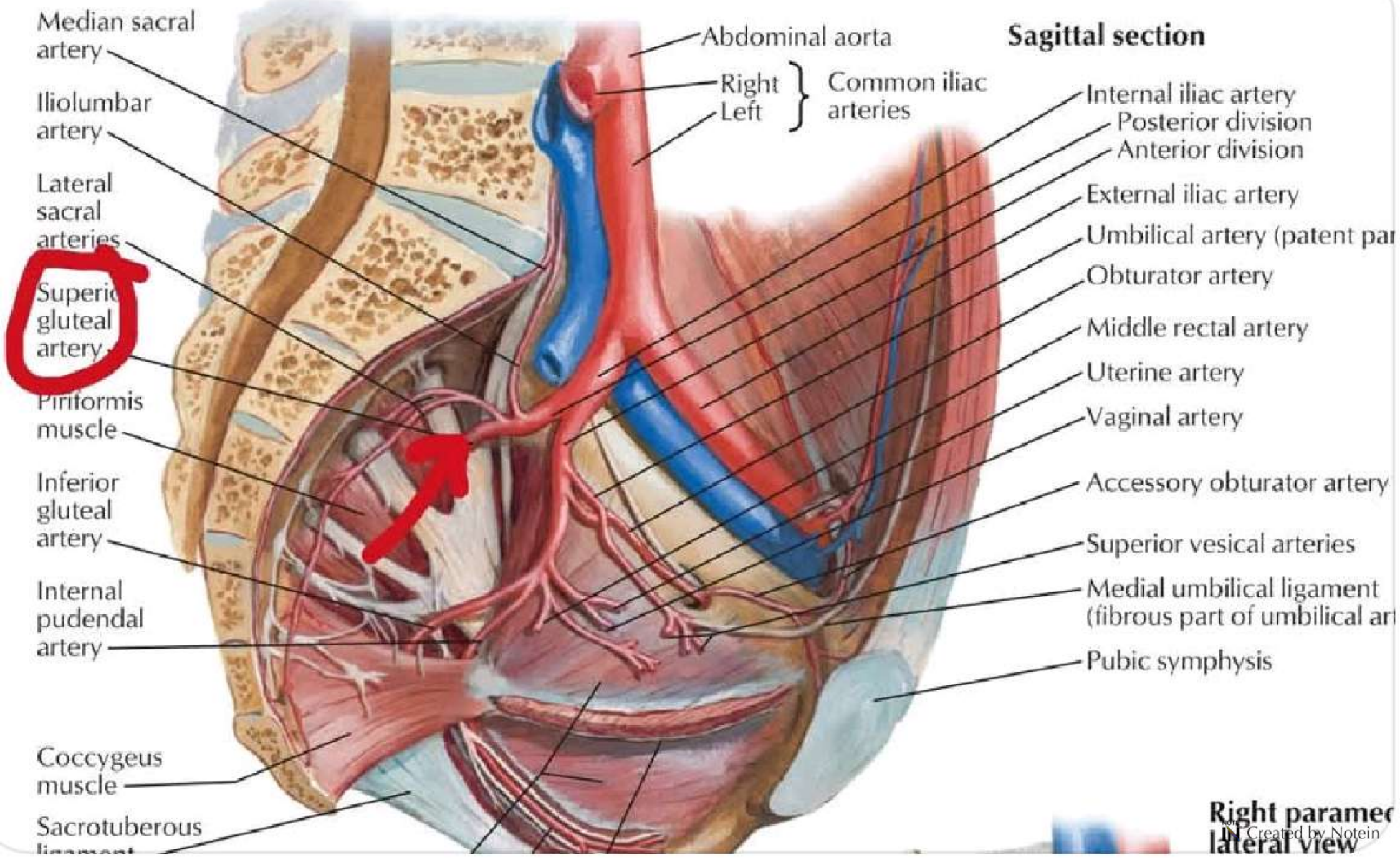

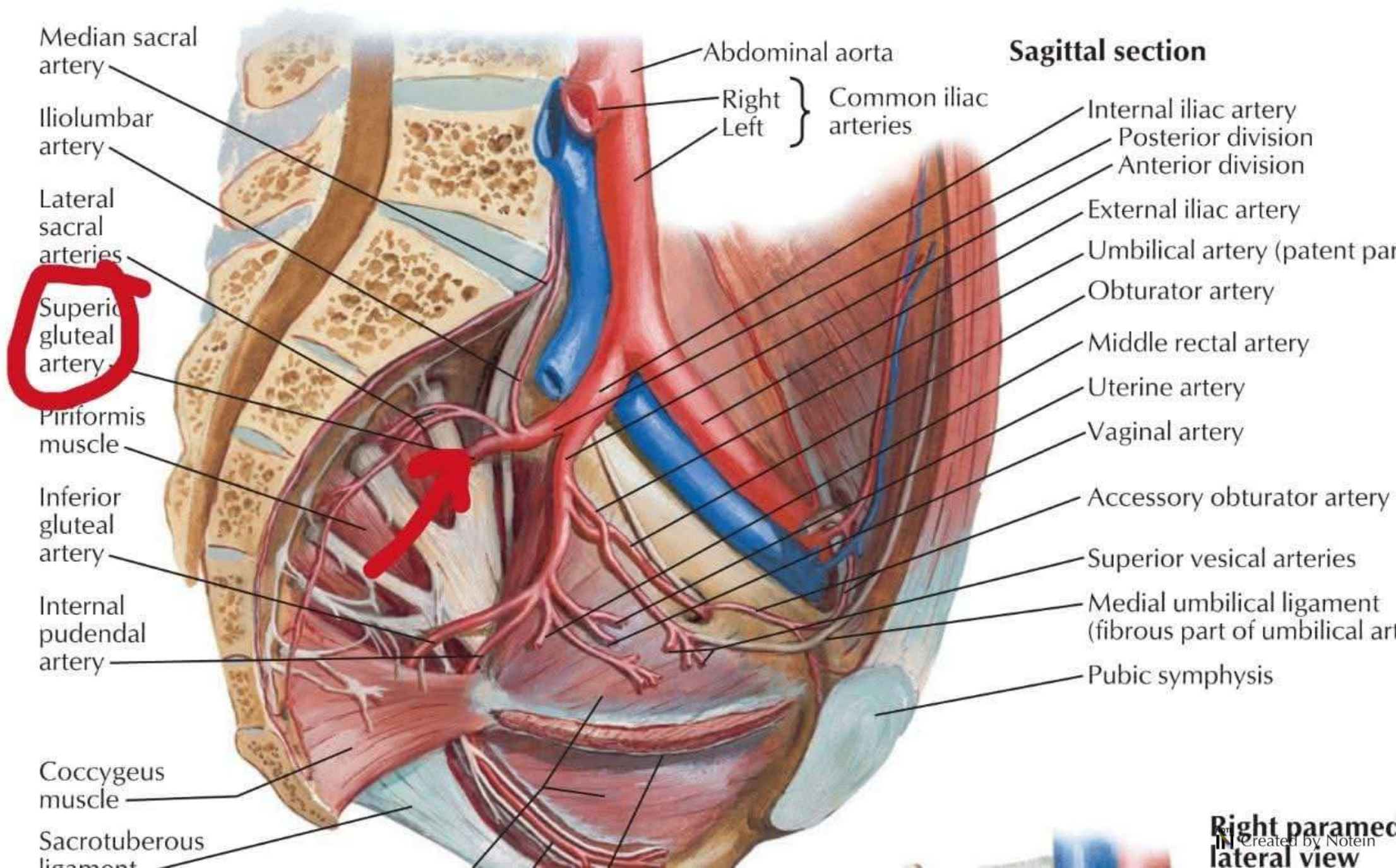

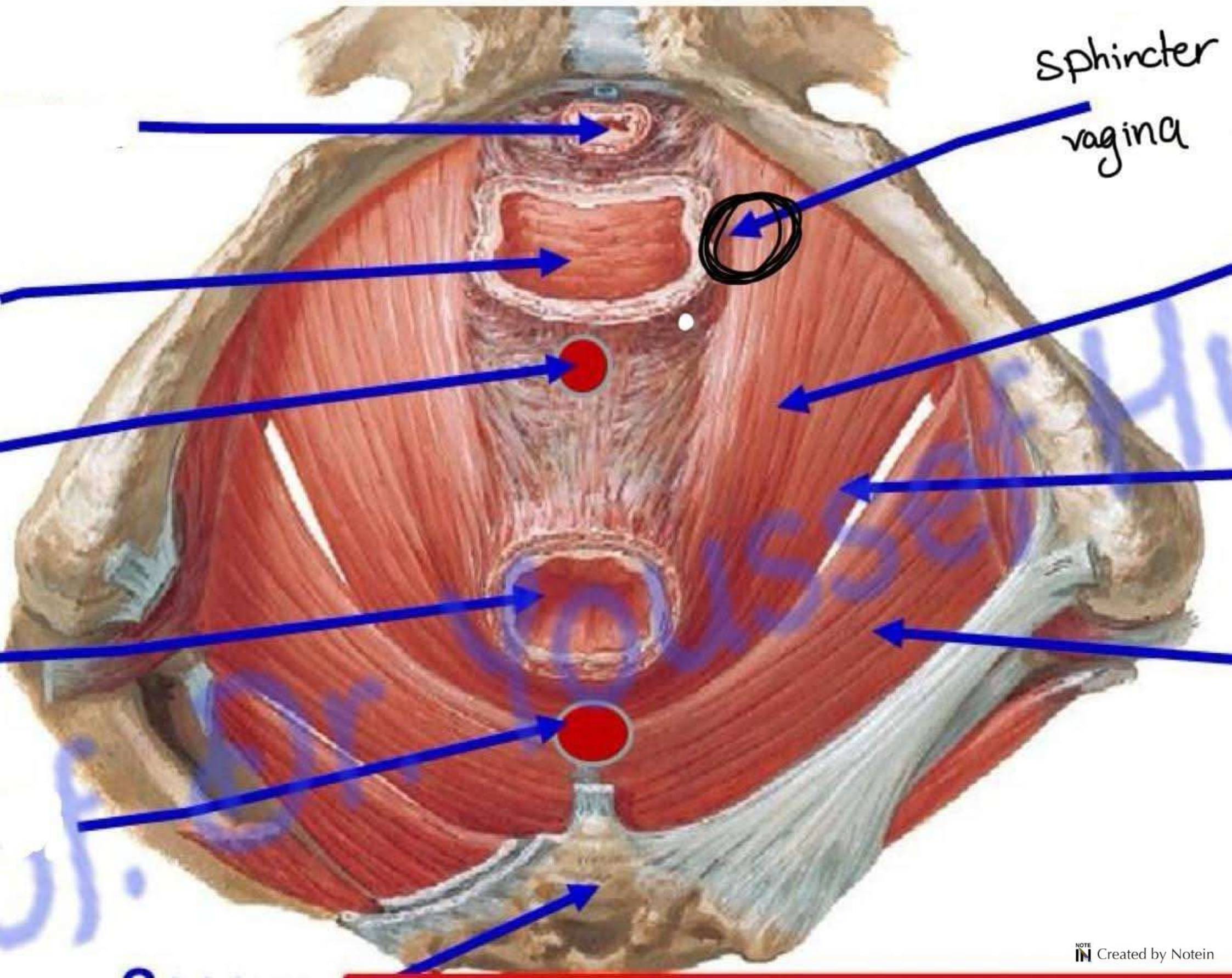

Structure with star is:



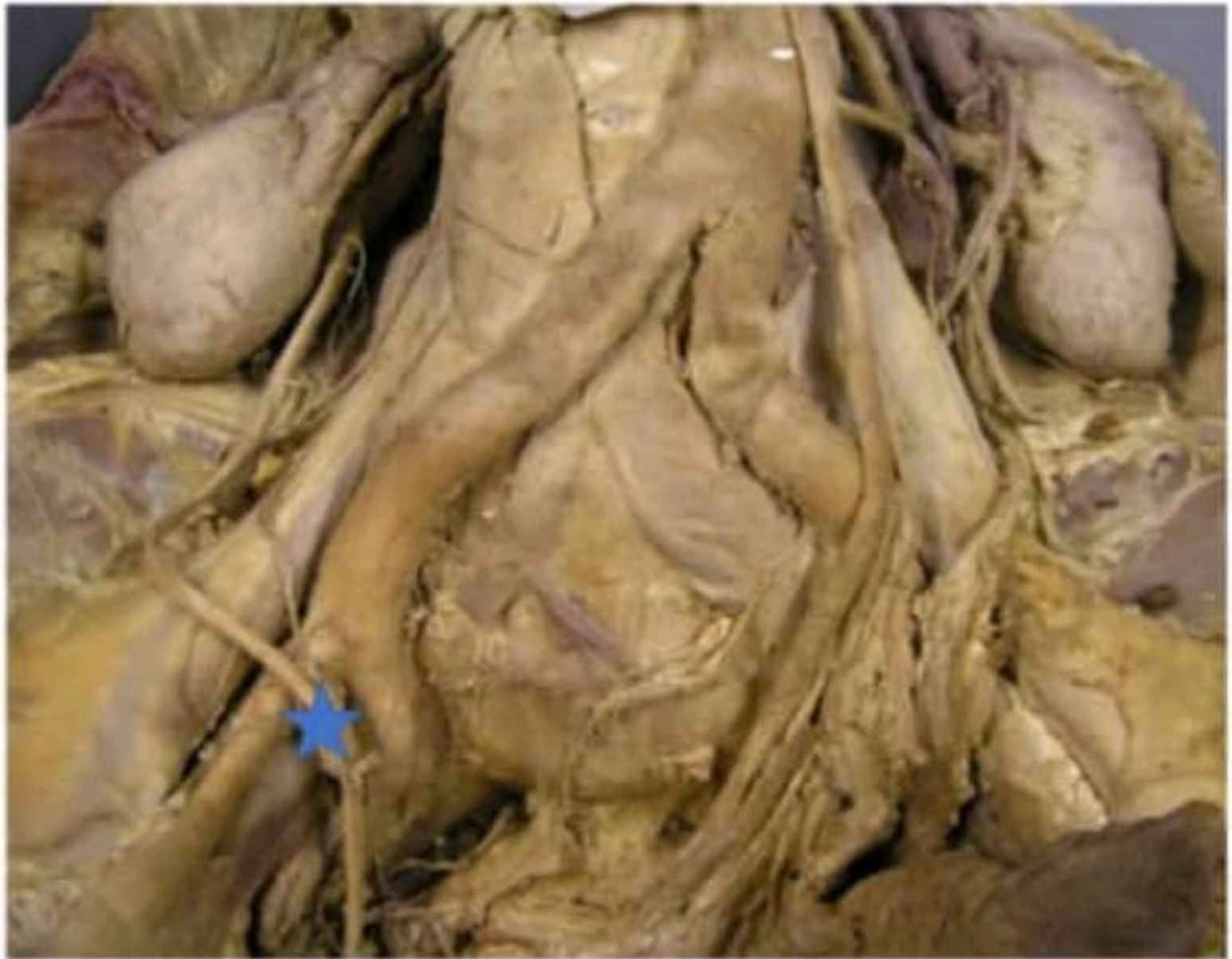

Select one:

- ☐ a. internal iliac artery
- ☐ b. ovarian nerve
- ☐ c. Midian sacral nerve
- ☒ d. Right ureter
- ☐ e. Left ureter

Structure A is:

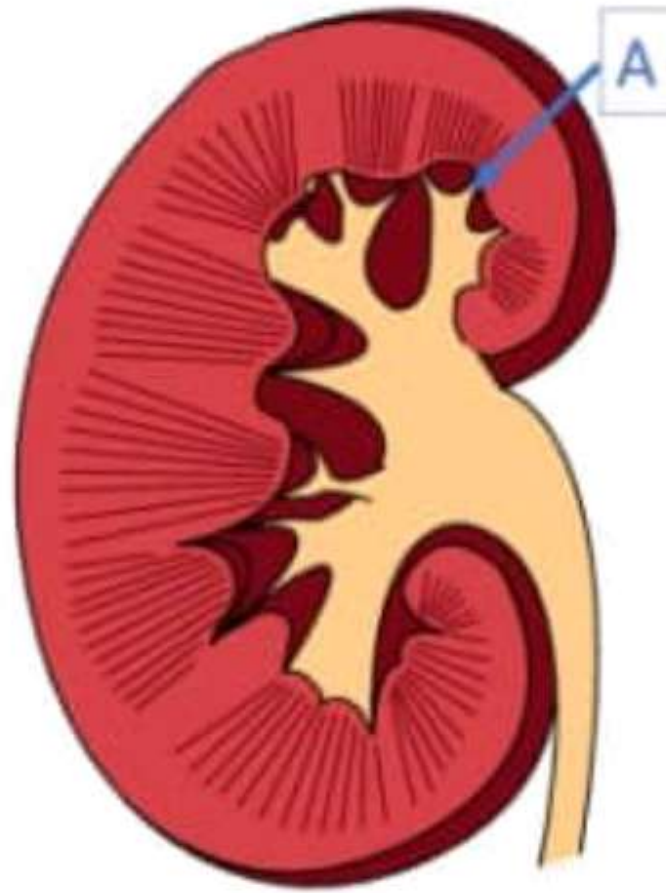

Select one:

- ☒ a. Minor calyces
- ☐ b. Major calyx
- ☐ c. Renal papillae
- ☐ d. Medullary pyramid
- ☐ e. Renal pelvis

Activate W
Go to Settings

The renal artery is structure number:



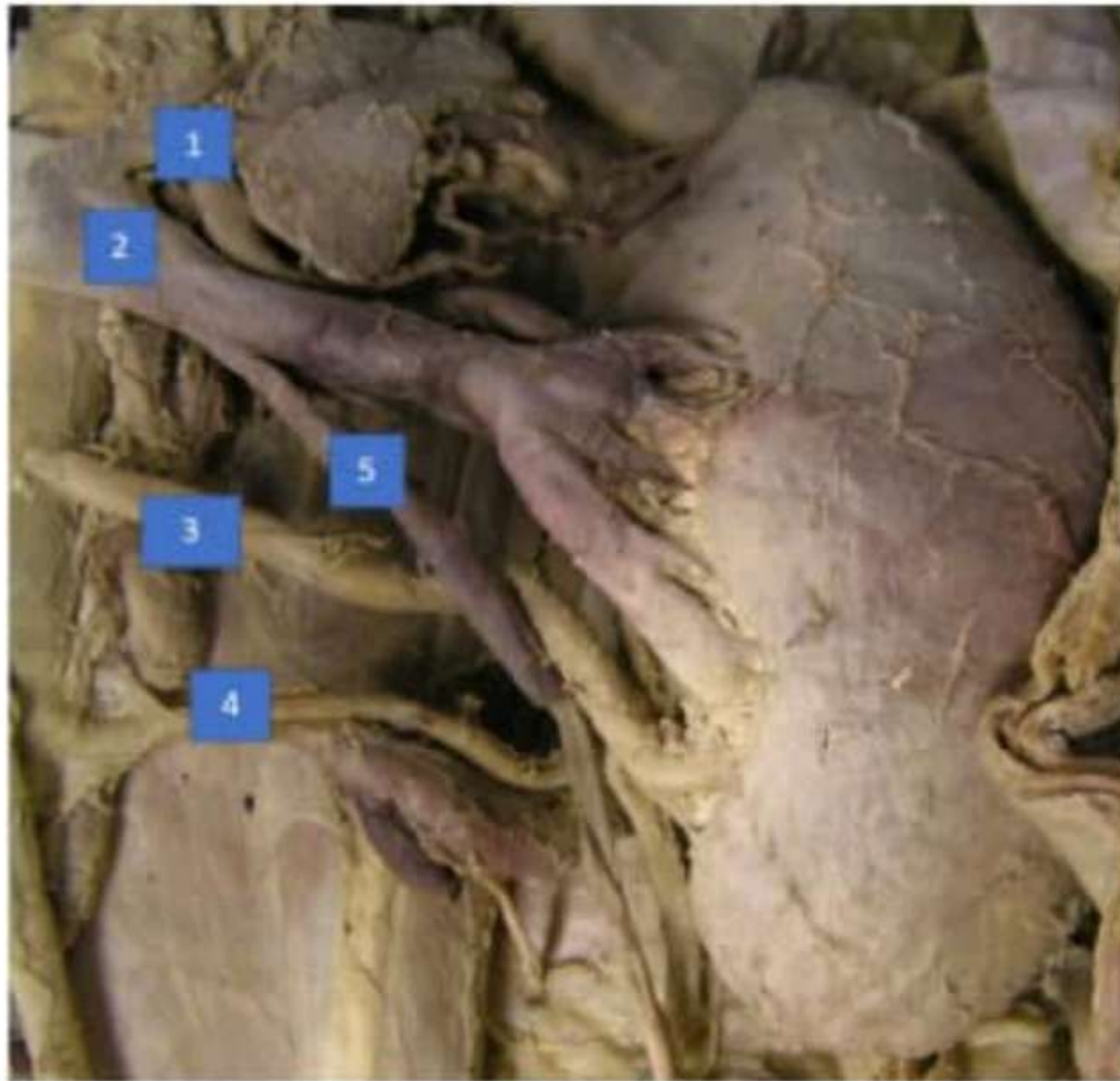

Select one:

- ☐ a. 1
- ☒ b. 2
- ☐ c. 3
- ☐ d. 4

Activate Windows
Go to Settings to activate Windows.