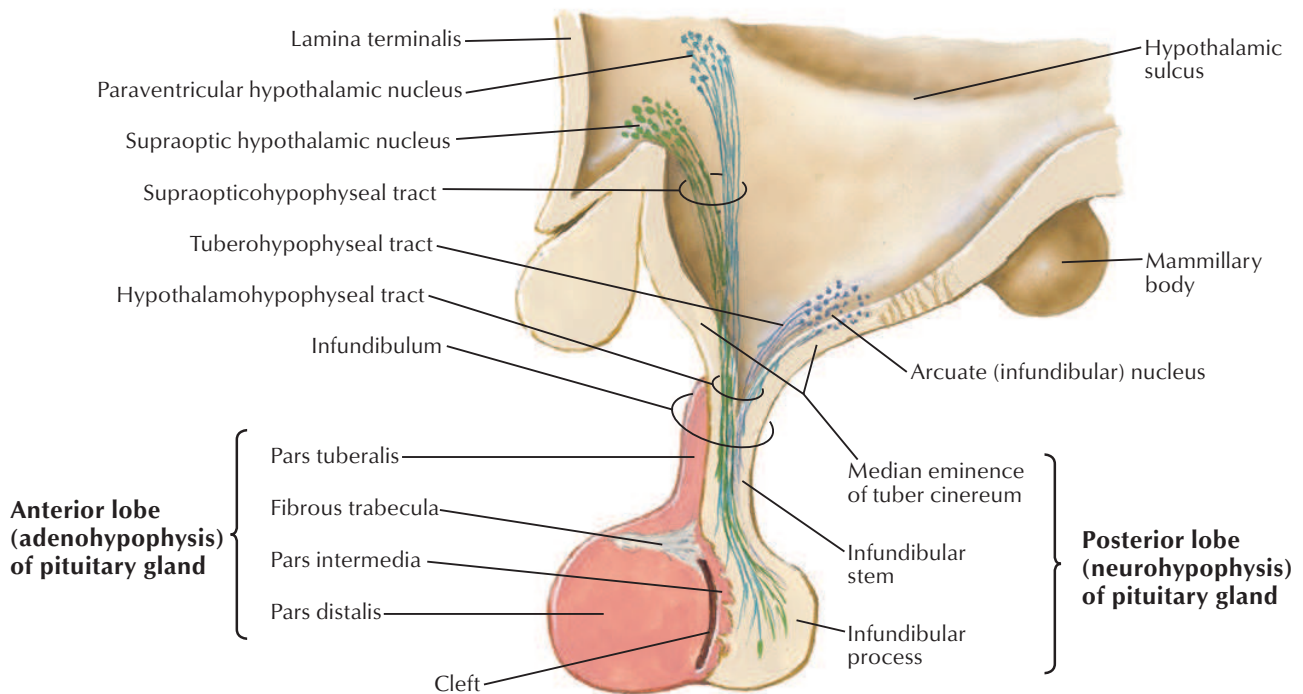
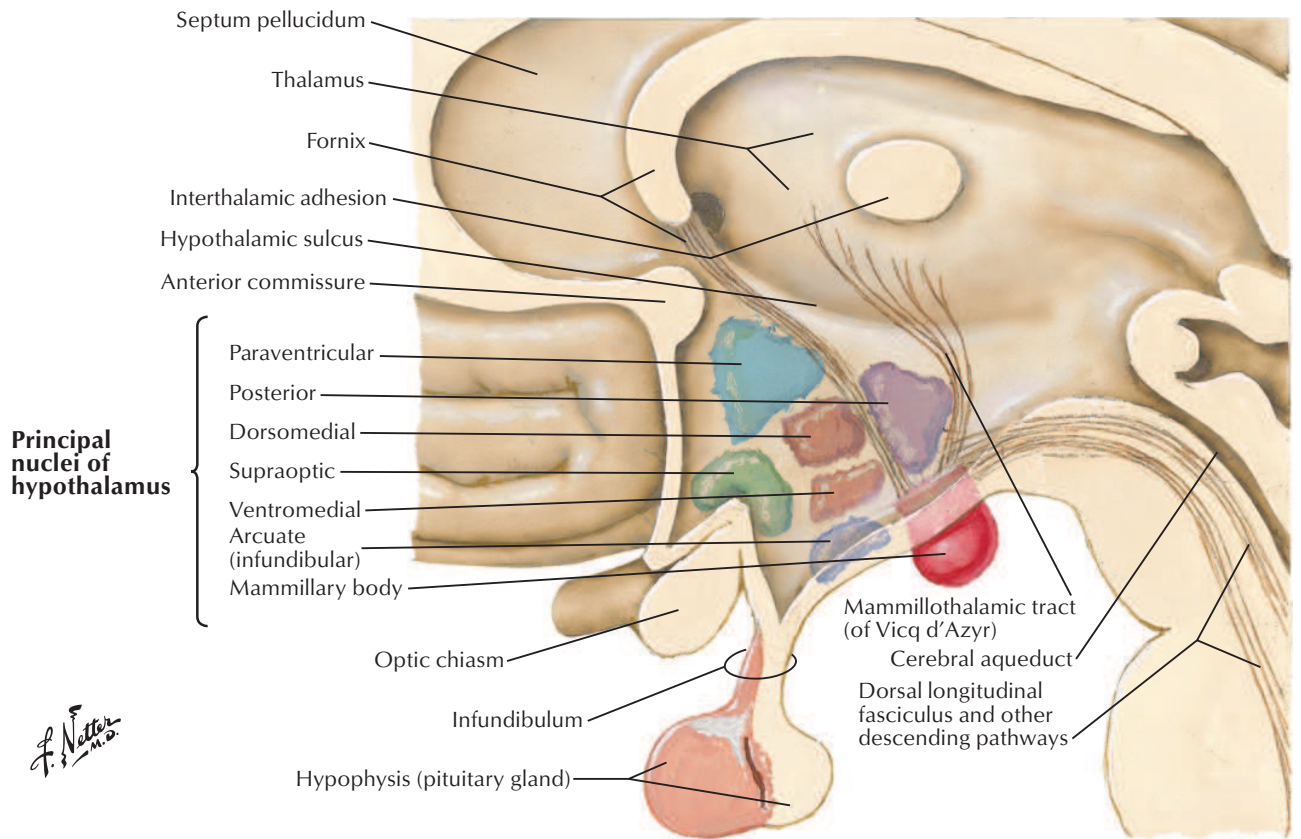
Sagittal section of brain in situ



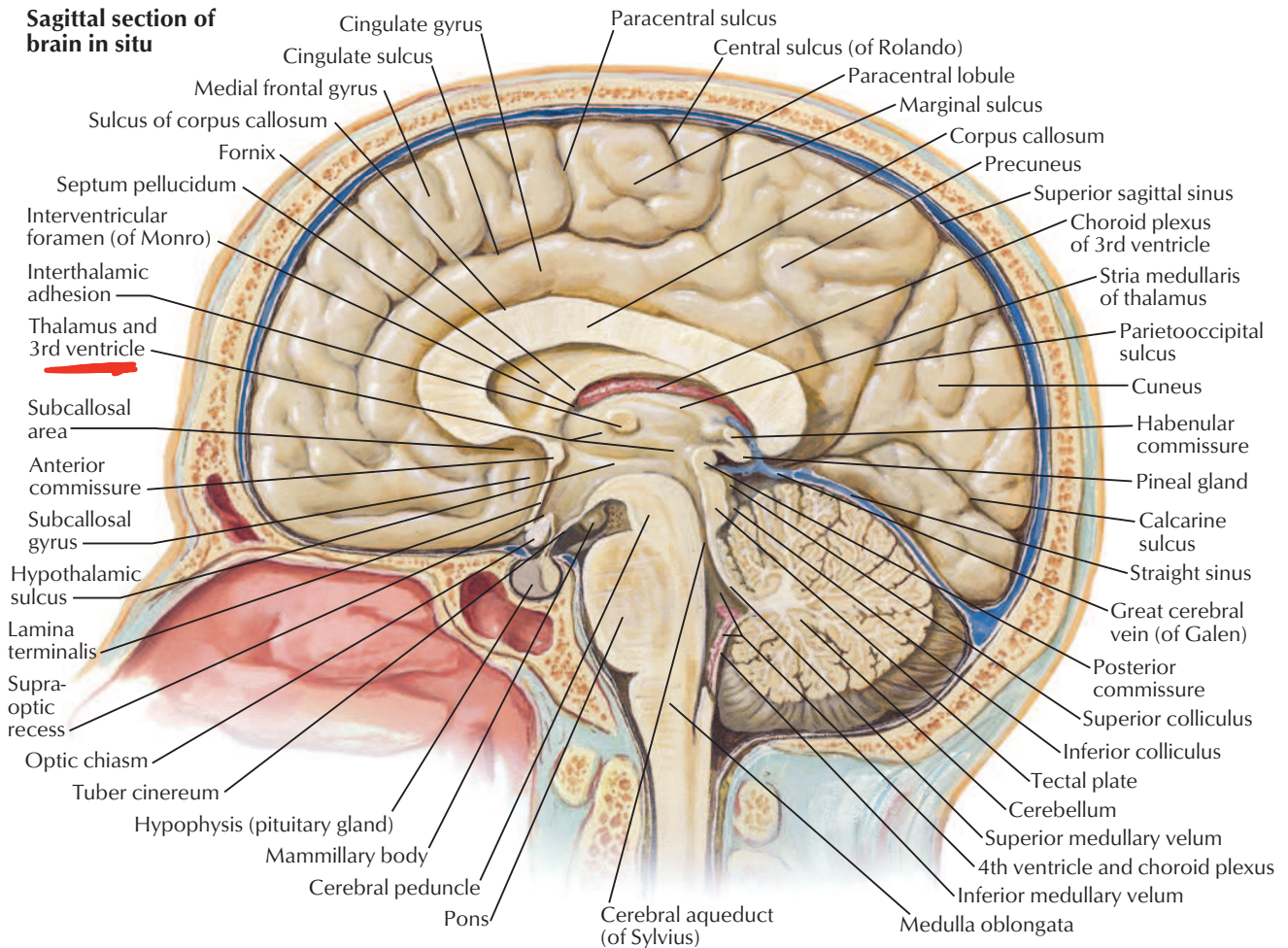

Medial surface of cerebral hemisphere: brain stem excised

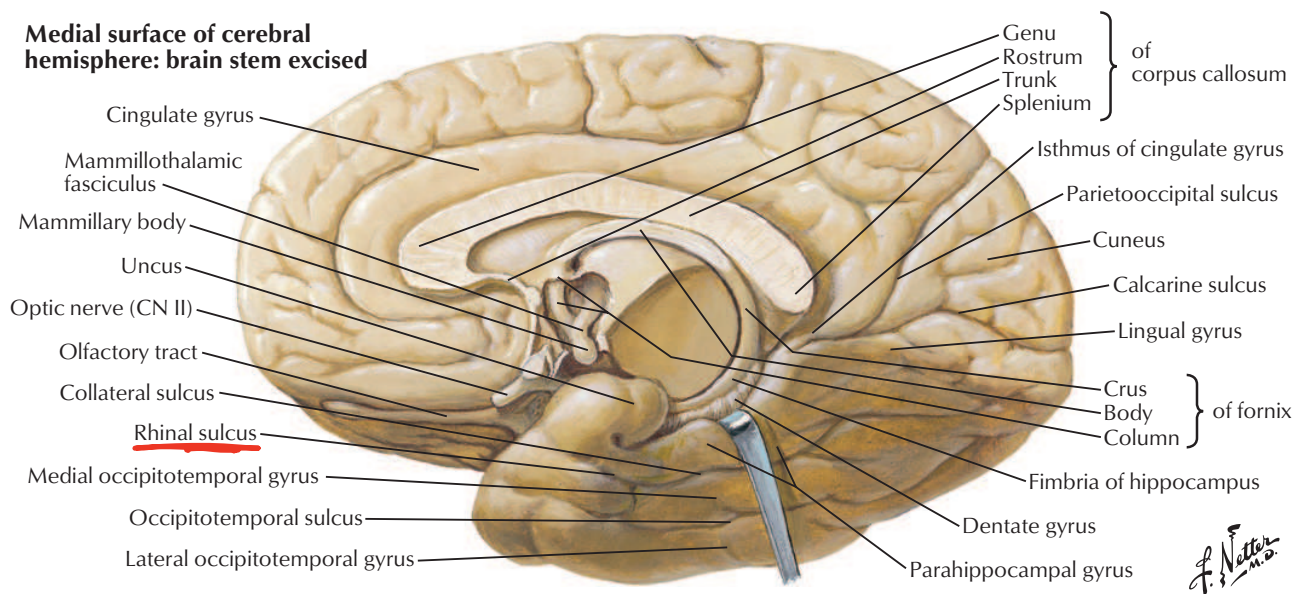

Kidneys in Situ: Anterior Views



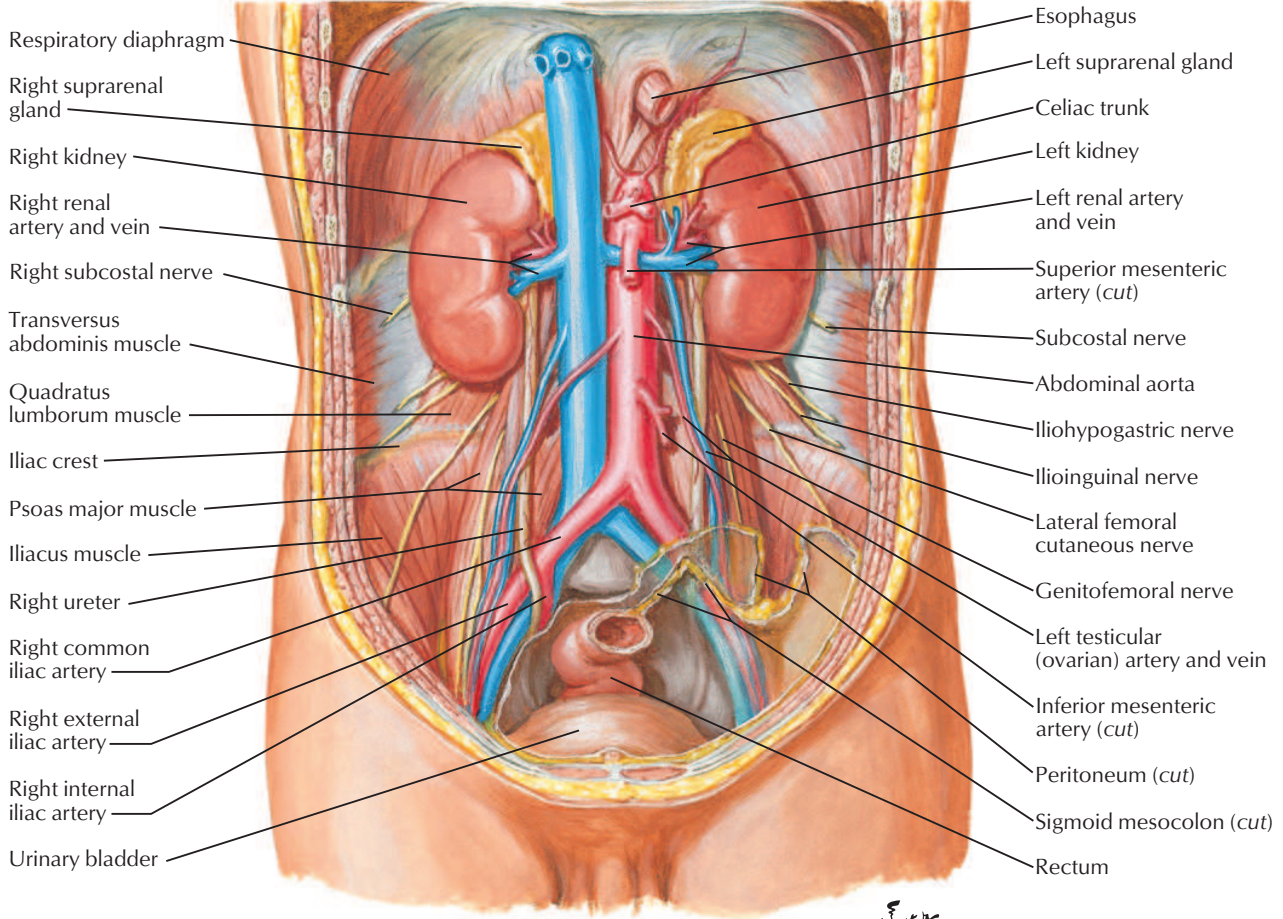

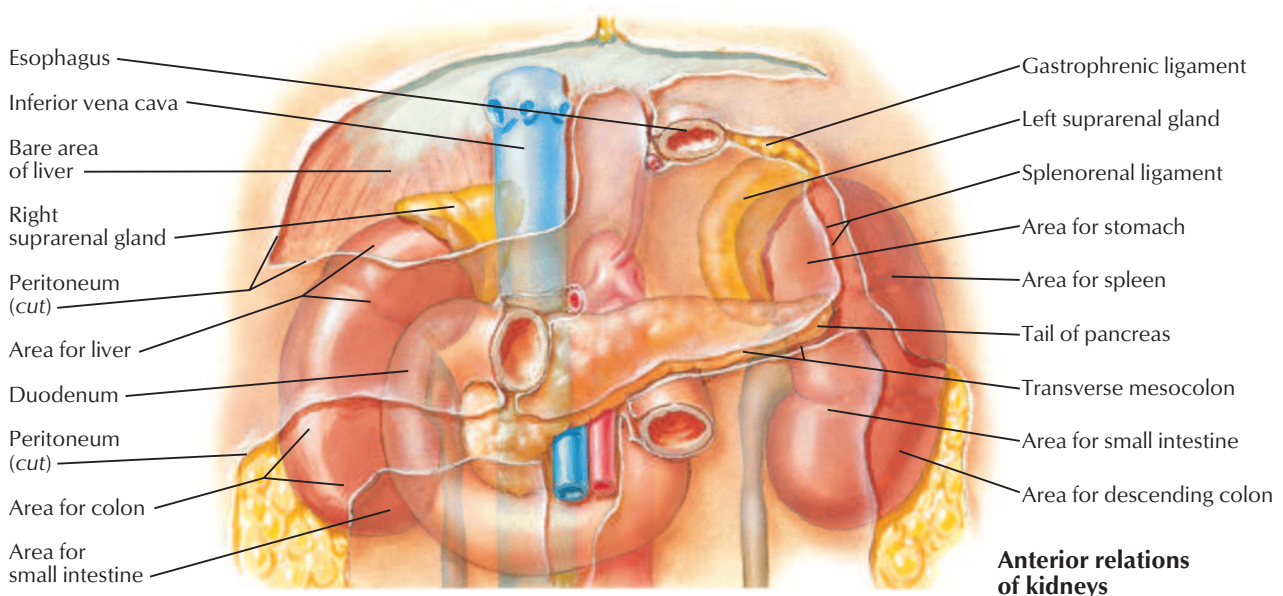

Renal Artery and Vein in Situ





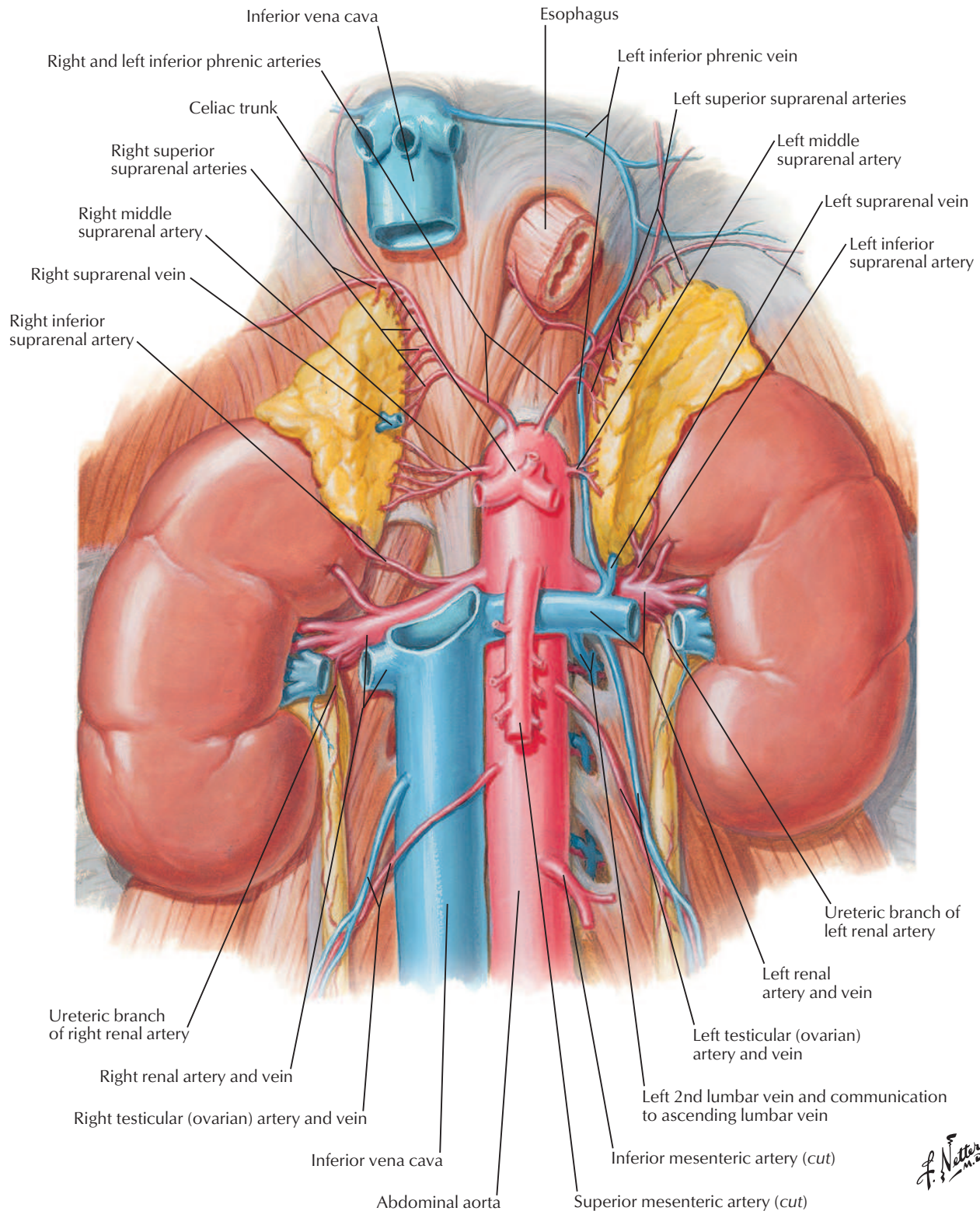

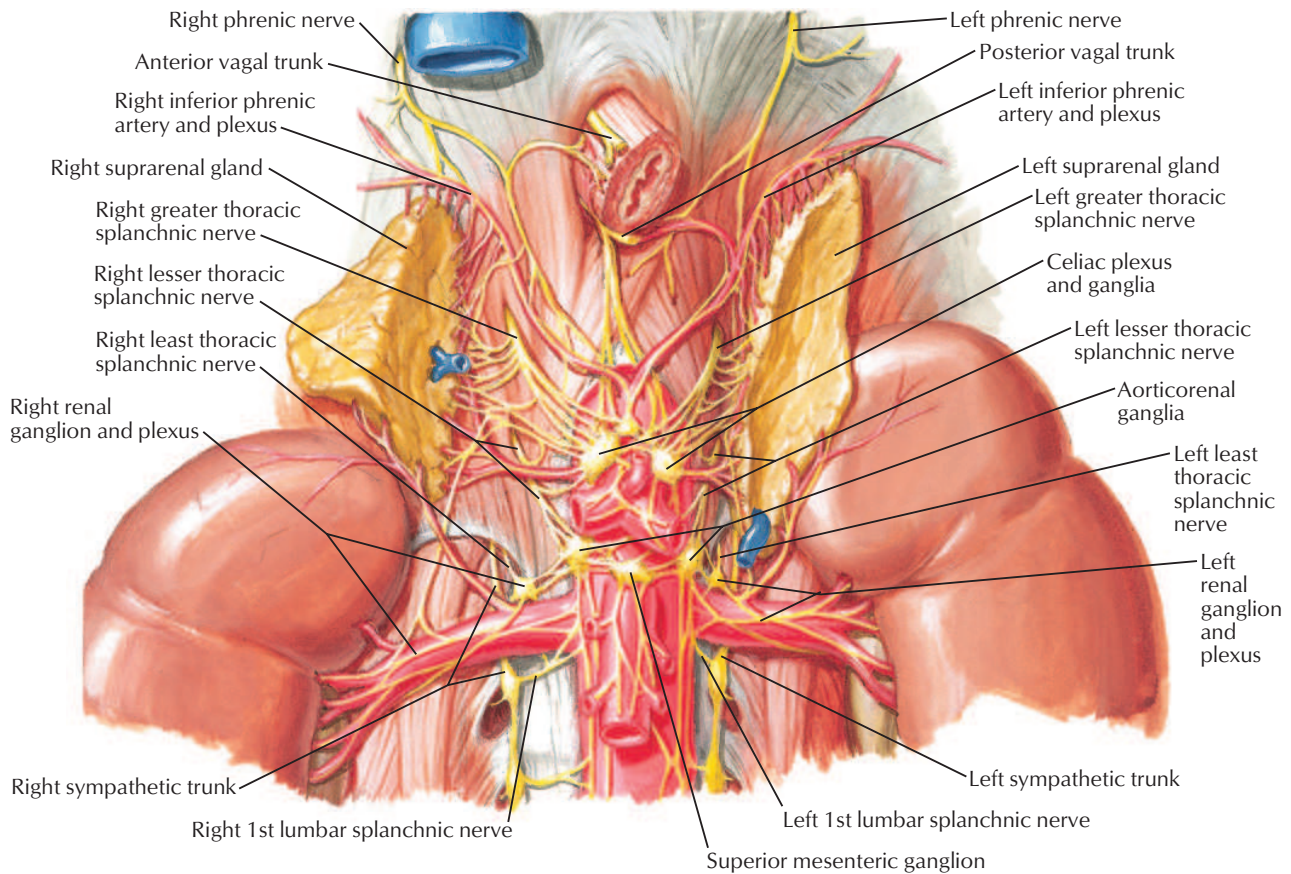

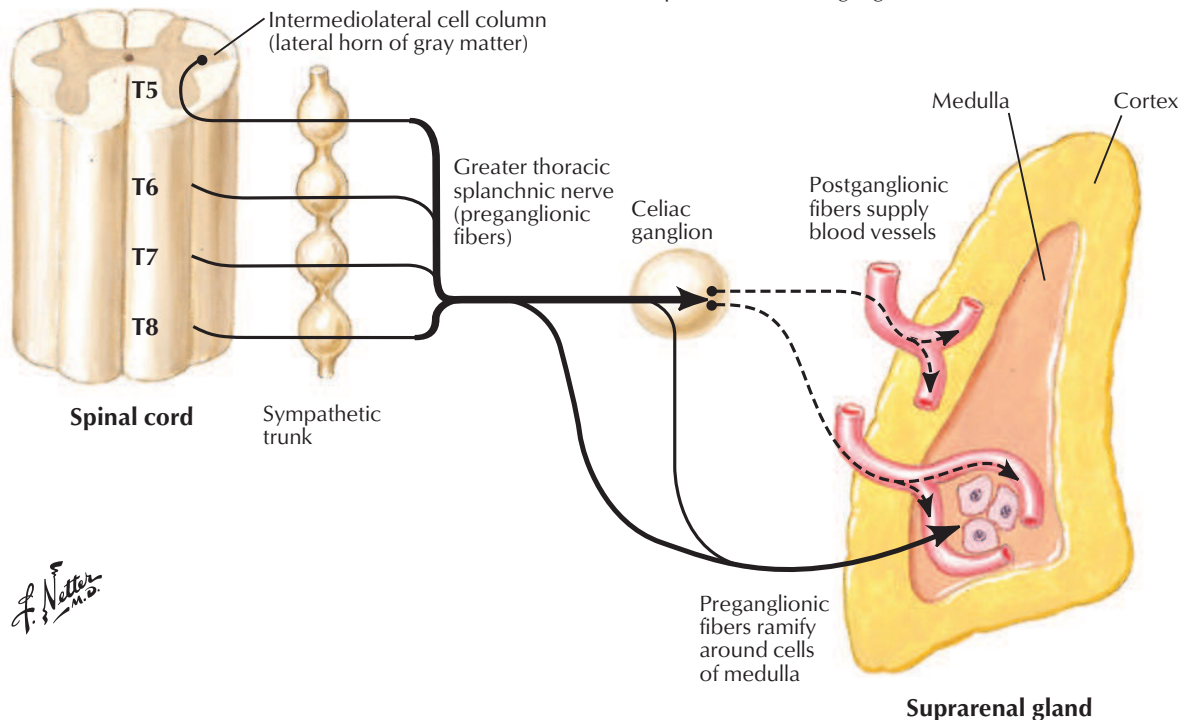

F. Netter M.D.

Arteries and Veins of Suprarenal Glands in Situ

