

Radiology mini osce group B:



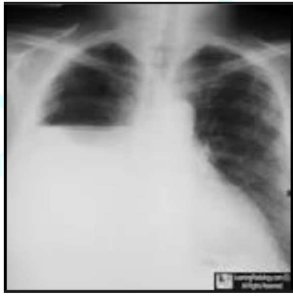

→ hydro-pneumothorax



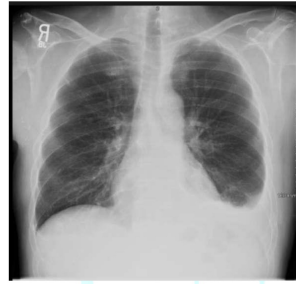

→ left pleural effusion



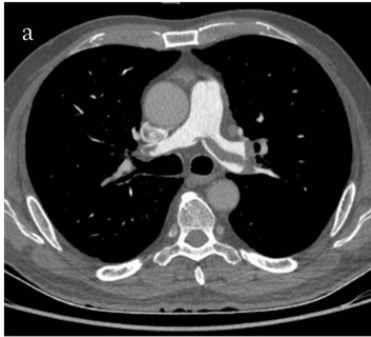

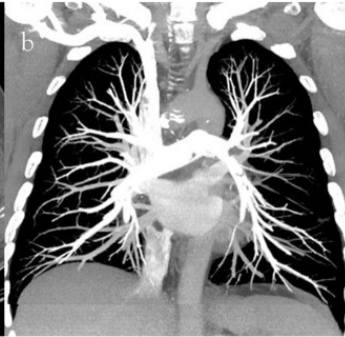

→ major PE



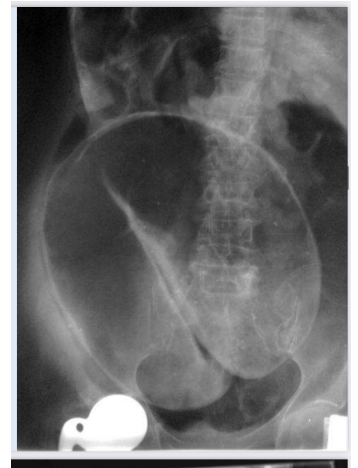

→ urgent surgical intervention



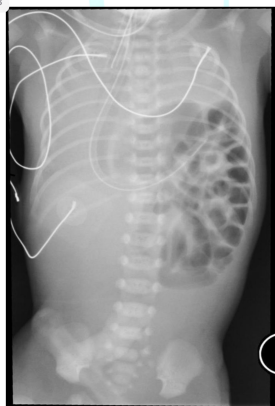

→ CDH needs barium follow through

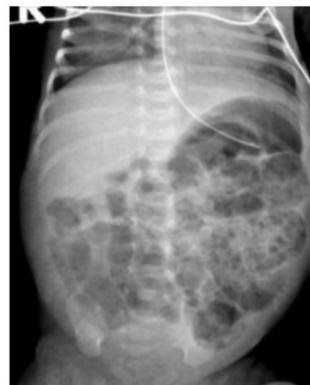

→ pneumatosis intestinalis



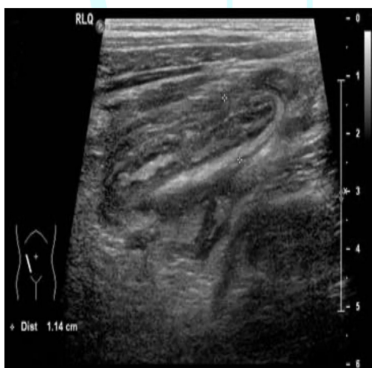

one is false :

→ non blind ended structure



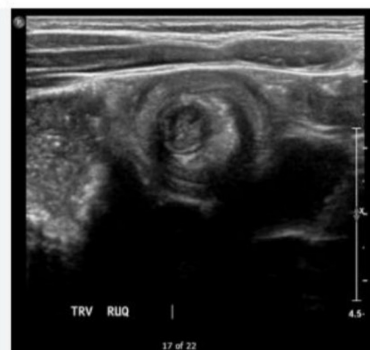

→ air reduction can reduce the number of surgical cases



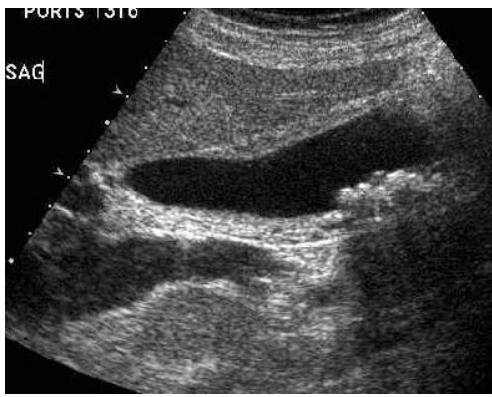

→ calculous cholecystitis



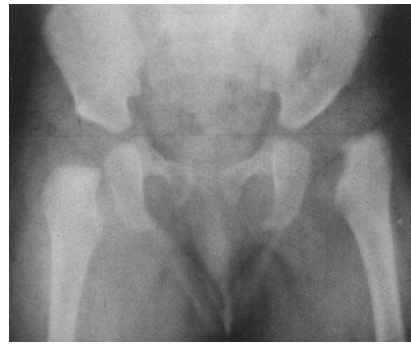

→ left DDH

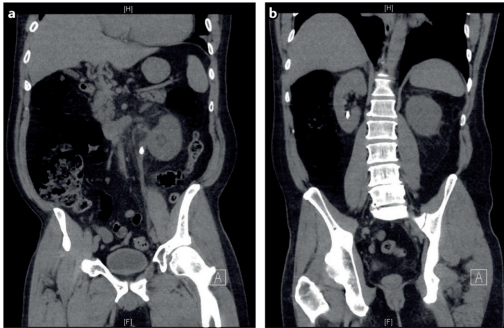

→ CT coronal reconstruction of the abdomen

Nature Reviews | Urology



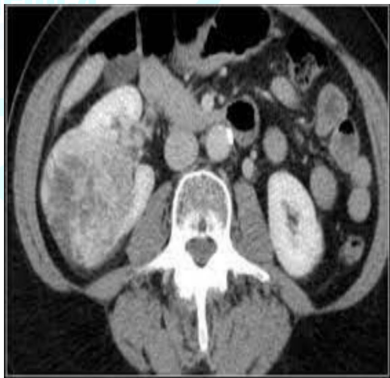

→ right kidney RCC



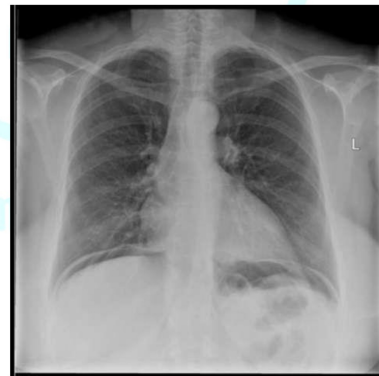

one is false?
→ normal CXR



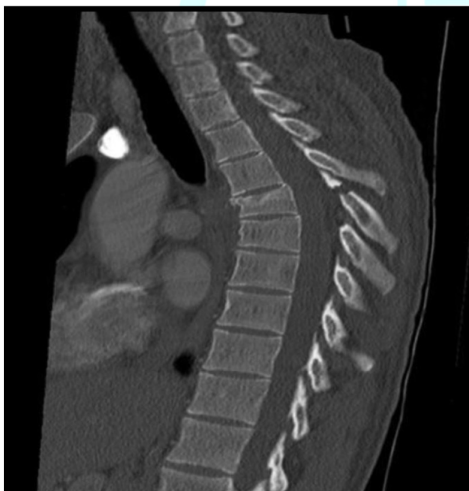

→ thoracic wedge fracture



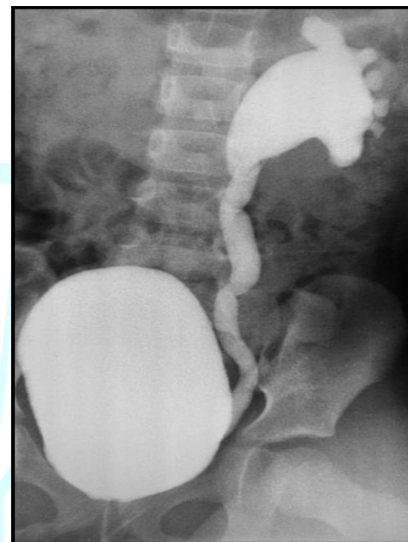

→ moderate to severe VUR grade V?



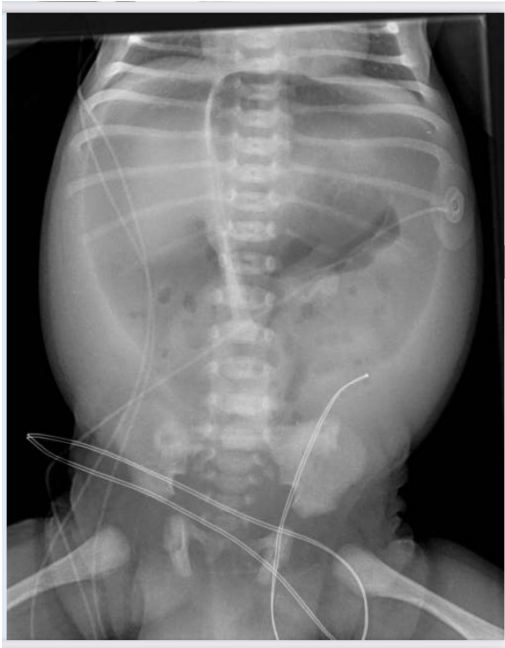

→ football sign +
falciform ligament



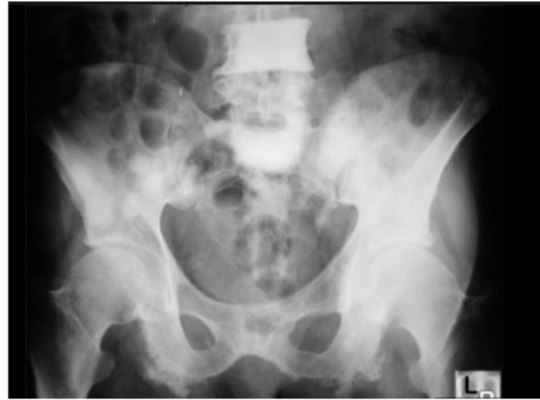

→ osteolytic
mets



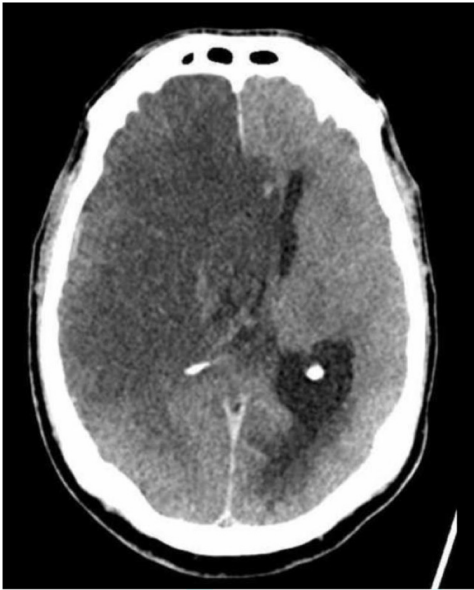

→ right ICA infarction



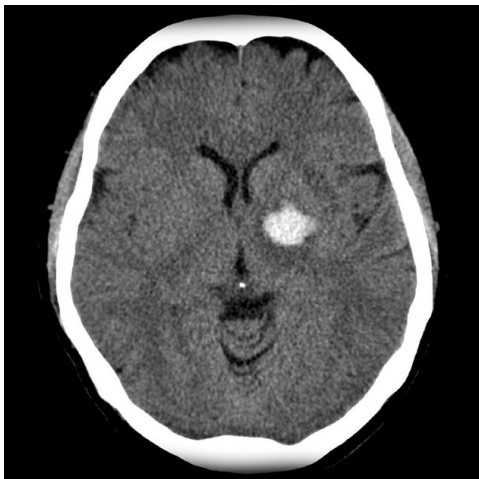

→ left lentiform
hemorrhage



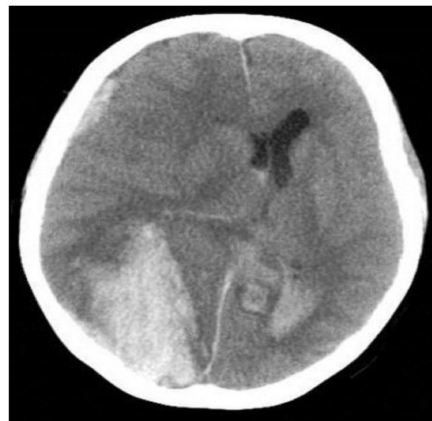

one is false :
→ subdural
hematoma

- reports

