Immune system

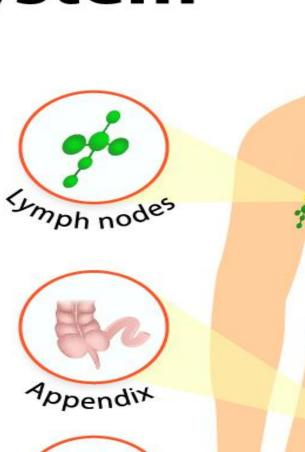



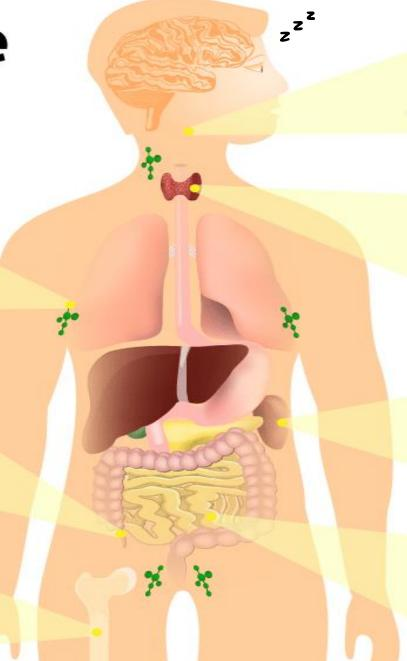



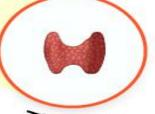



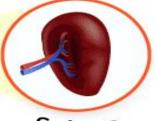

Spleen



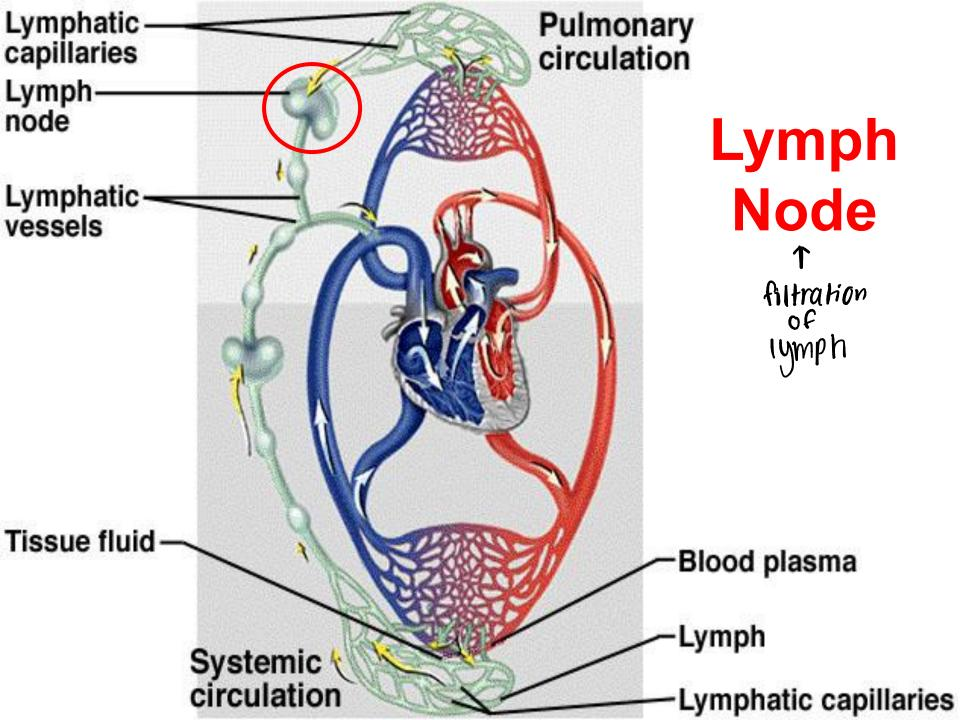

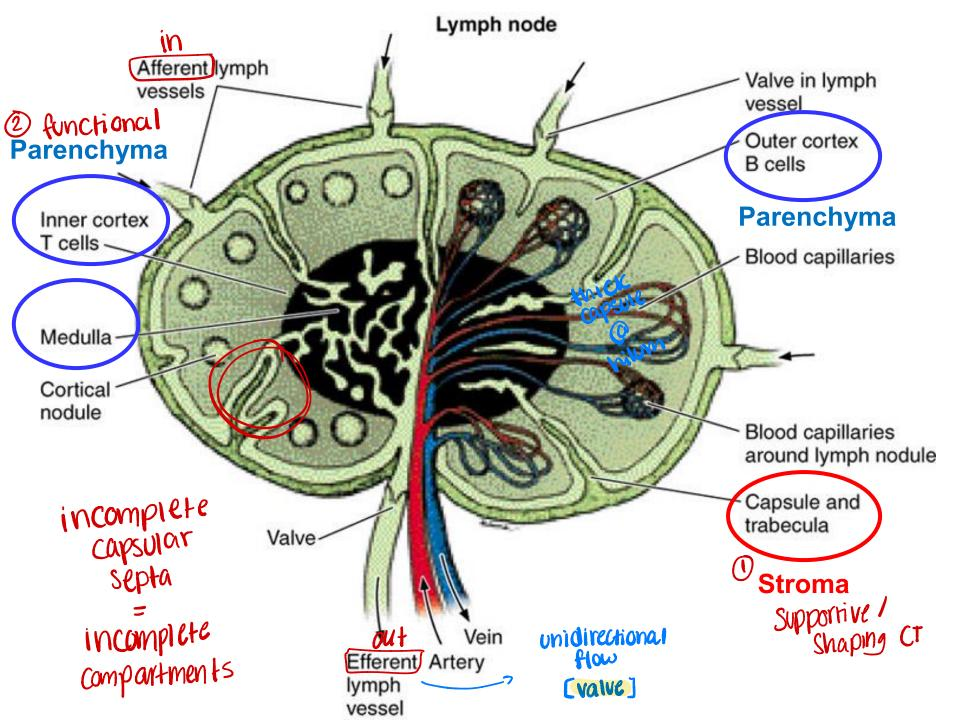

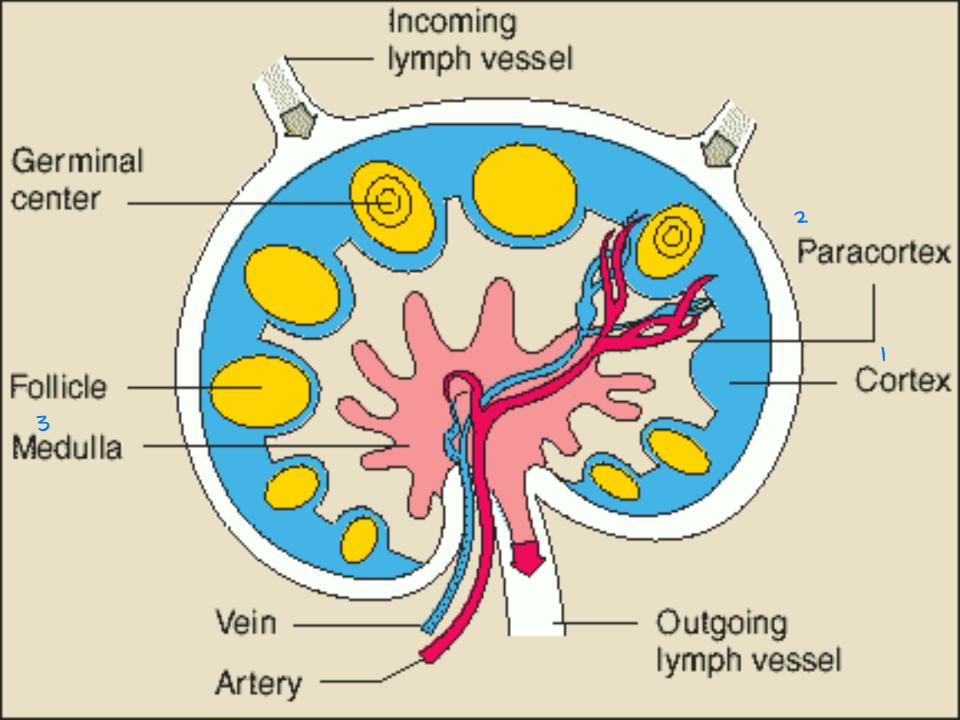

Lymph node

Shape:

- Encapsulated.
- kidney shaped, convex surface and depression (hilum).

Site:

- Distributed throughout the body.
- Along lymphatic vessels (neck, axilla, groin, thorax, and abdomen).

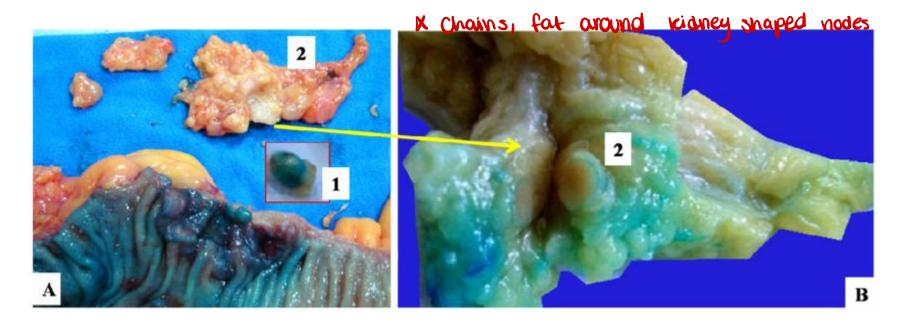

Structure

1- Stroma (supportive CT):

- a) Capsule: dense CT thickened at hilum and form sheath around the BV enter the LN.
- b) Septa: divide node into incomplete compartments.
- Peticular network: reticular cells and fibers holding parenchymal cells in its meshes

2- Parenchyma:

- Outer and inner cortex.
- medulla

A- Cortex

- Outer (superficial) cortex
- Inner (deep) cortex

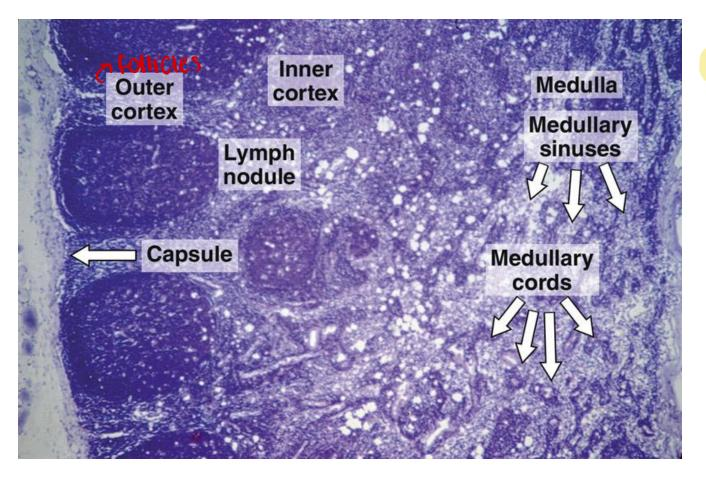

Outer cortex

- Round aggregations of lymphocytes called lymphatic follicles with loose lymphocytes inbetween.
- 2 types of lymphatic follicles:
 - not exposed to Ag

 - contains B-cells, some T-cells, macrophages, reticular cells and Ag presenting cells (follicular dendritic cells).
 - No germinal center.
 - Pry lymphatic follicle:

 exposed to Ag

 - contains <u>activated B-cells</u>
 - central pale germinal center
 - + Mantle zone

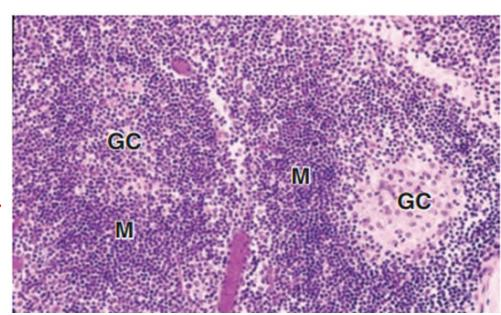

Inner cortex (paracortex) NOT FOILICIES

 Paracortical zone: <u>deeper</u> part between outer cortex and medulla.

- high endethelial venute the thymus. To cells
- HEV: is the point of entry of T cells from blood to lymph node • its endothelial lining is unusual • is cuboidal to facilitate movement of T cells into LN

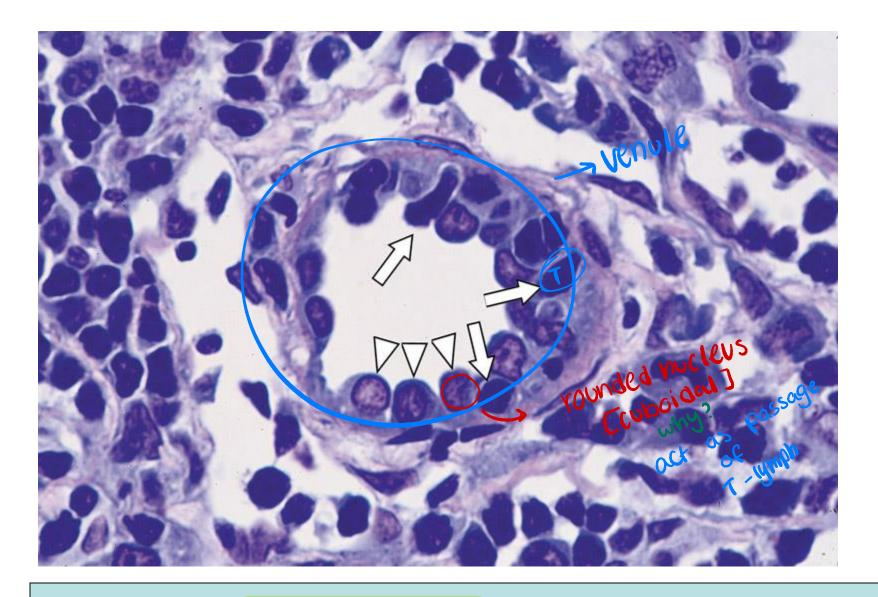

High endothelial venule in a lymph node.
High endothelial cells (arrowheads).
The venule is crossed by lymphocytes (arrows).

Normal Lymph Node Architecture

Concentrates

Sinuses (subcapsular and interfollicular)

Follicles with mantle zones, germinal centers (B cells)

Interfollicular region (paracortex) (T cells)

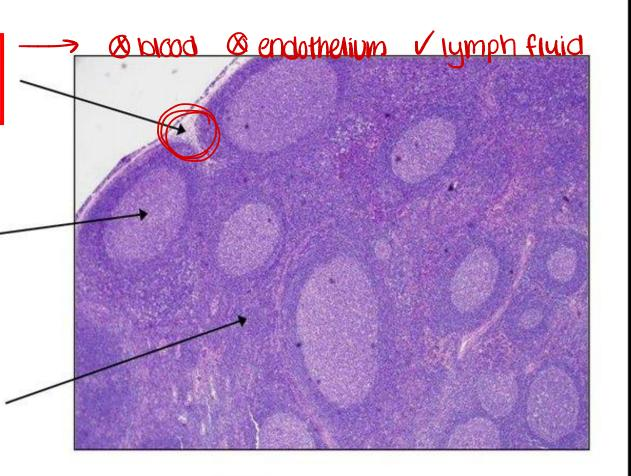

Cortical sinuses

 Irregular spaces lined by reticular cells and macrophages.

- Subcapsular sinuses receive lymph from afferents.
 Paratrabecular sinuses connect subcapsular to medullay.

Lymph passes through sinuses to be filtered.

B- Medulla

- Medullary cords
- Medullary sinuses from COTRX

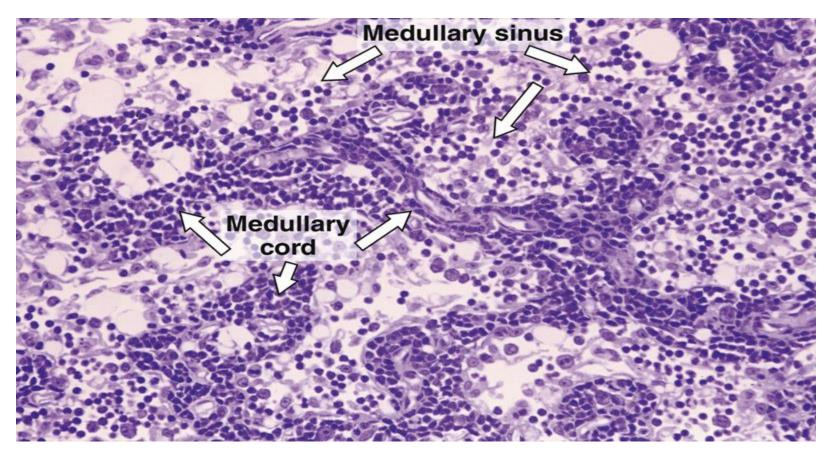

Medullary cords

- Cord like extensions of deep cortical lymphoid tissue.
- Lymphocytes and many plasma cells.

Medullary sinuses

- Receive lymph from cortical sinuses.
- communicate with efferent vessels
- through which lymph leaves the node.
- Movement of lymph is unidirectional due to valves in afferent and efferent lymphatic vessels.

Lymphatic vessels:

- Afferent enter through convex surface.
- Efferent leaves through hilum with BV & nerves.

Lymph circulation:

- Lymph enters through convex surface and leaves through hilum.
- Lymph expose its contents to defensive cells (macrophages, lymphocytes, APCs).

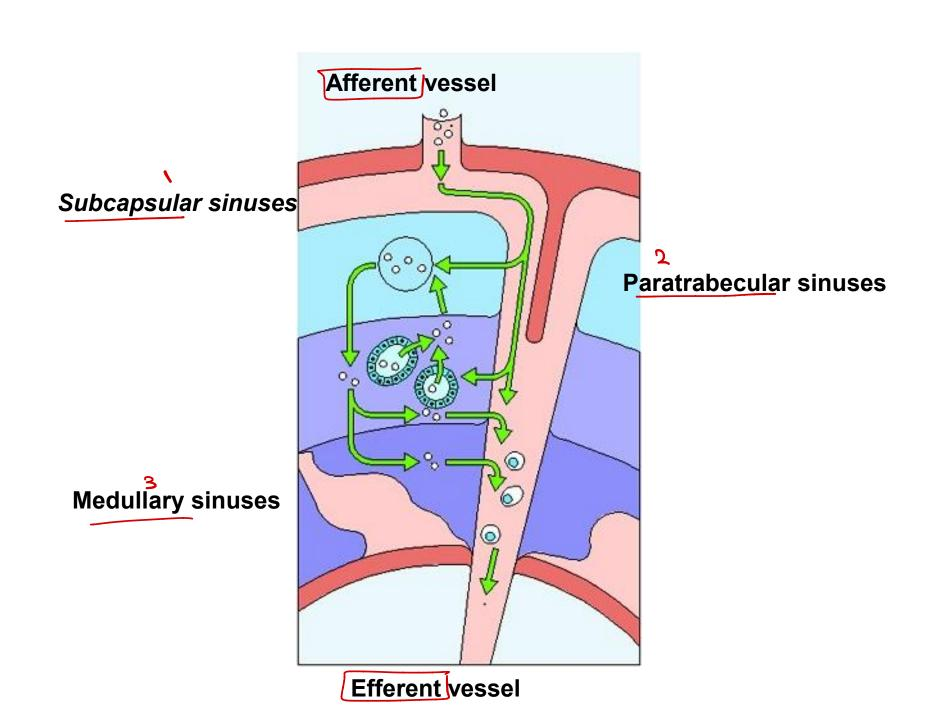

Functions of lymph nodes

1– Immunologic reaction: cellular and humoral.

2– Filtration of lymph:

- Each node receives lymph from limited area of the body.

 - 99% of Ag removed by phagocytoses in sinuses.
 1% passes through follicles to be presented lymphocyte by APCs.

Spleen

Size:

The largest lymphatic organ in body.

Site:

- Lying along course of circulatory system.
- In left side of abdomen beneath diaphragm.

Structure:

- Stroma
- Parenchyma

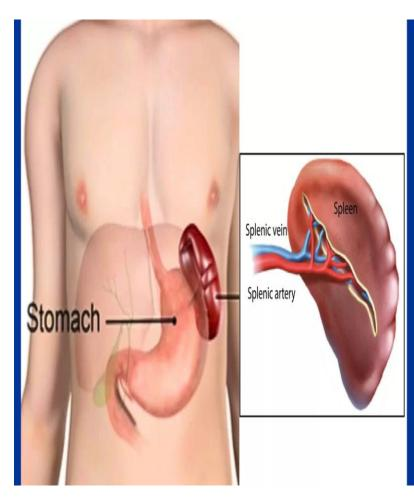

Stroma

1- Capsule:

- · dense C.T.
- few smooth muscle fibers. ! Protection
- thickened at hilum
- covered by peritoneum.

2- Trabeculae:

- some extend from capsule
- others extend from hilum like branching tree.
- trabeculae from hilum connect to those of capsule
- convey BV and nerves.

3- Reticular network:

- connected to capsule and trabeculae
- contains parenchymal cells in its meshes.

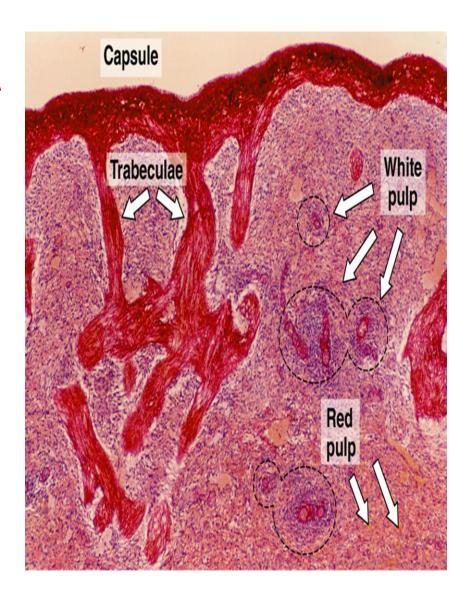

Parenchyma (splenic pulp)

- Fresh section of spleen shows
 - dark red tissue (red pulp). → major, T blood, T shous
 - white spots (white pulp). minor, lymph tissues [less]

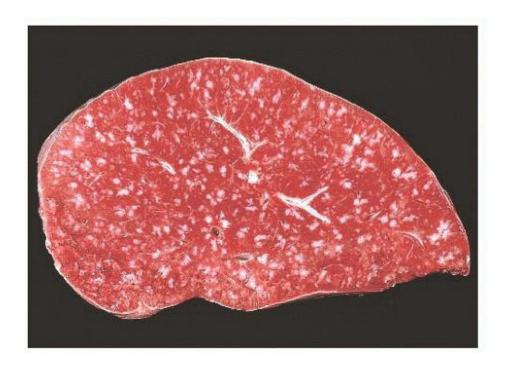

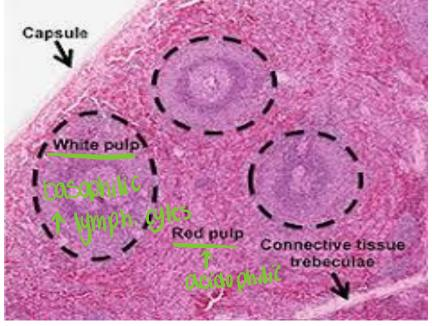

A- WHITE PULP

- Lymphatic tissue forms sheaths around central arteries.
- The sheath thickens at intervals to form lymphatic follicles.
- 1- Periarterial lymphatic sheaths (PALs): (thymus dependant area).
- 2- Lymphatic follicles: becomes
 - B- cells. -₍₂₎

splenic Malpighian corpuscles: with pale germinal centers: contain B cells, activated B cells, plasma cells & macrophages+ mantle zone central artery penetrates follicles in eccentric position.

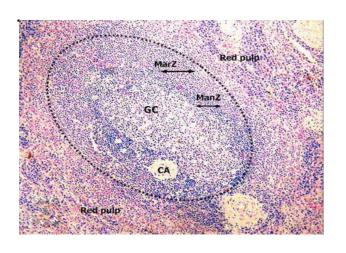

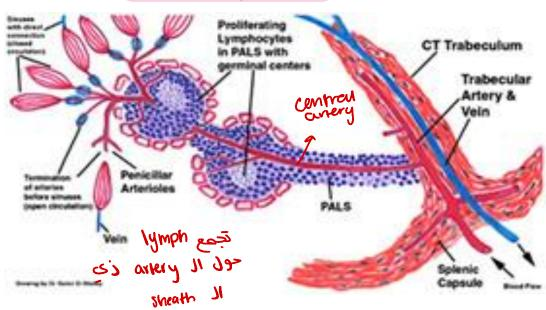

T- lymphocy tes

A- WHITE PULP

3- Marginal zone:

- between white and red pulp.
- lymphatic tissue and blood sinuses around lymphatic follicles and periarterial sheaths.
- macrophages, dendritic cells, B-cells and some T-cells.
- central artery gives branches through the follicle and end in sinuses.
- Sinuses have two roles:
 - Traps Ag presented to lymphocytes by APCs.
 - Route for entry of B- and T- cells to white pulp from blood.
- T-cells migrate to periarterial lymphatic sheaths (PALs).
- Activated B-cells migrate to germinal centers to change to plasma cells that migrate to red pulp releasing AB into sinusoids.

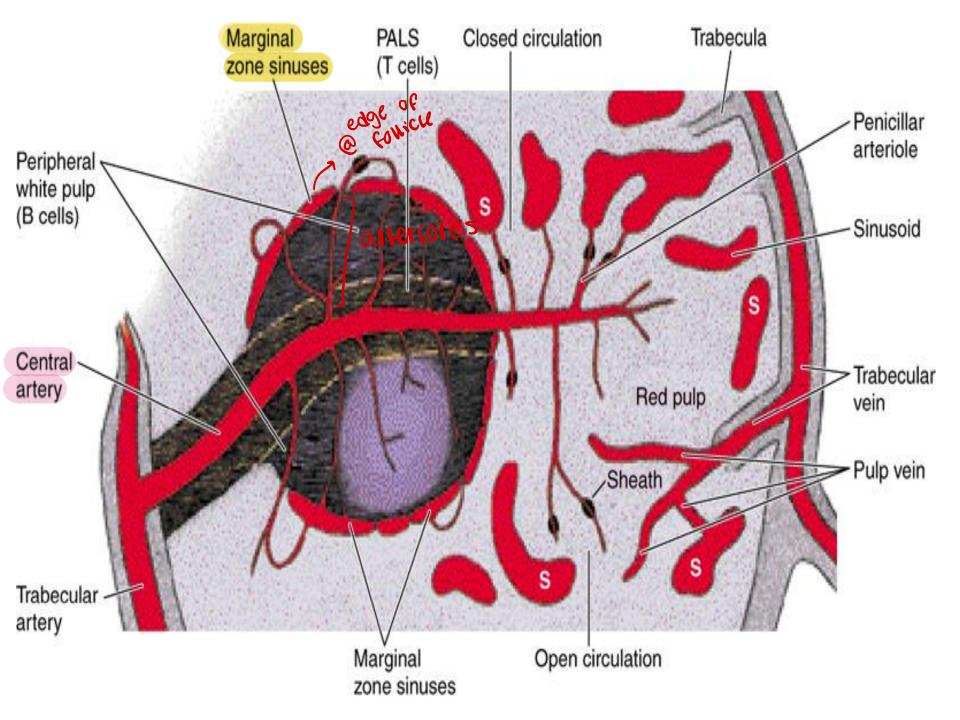

B- RED PULP

- major part of spleen
- red because of <u>large number of erythrocytes</u>.
- composed of:

1- Blood sinusoids

- Large thin walled dilated spaces containing blood.
- Lined by endothelial cells :
 - discontinuous layer.
 - parallel to long axis of sinusoids.
 - with slit-shaped gaps
 - allowing exchange of cells between blood in sinusoids and adjacent tissue.
 - enveloped by reticular fibers perpendicular to long axis of sinusoids.

2- The splenic (Billroth cords)

- Cords of cells between blood sinusoids.
- Contain blood elements, reticular cells, macrophages and plasma cells.

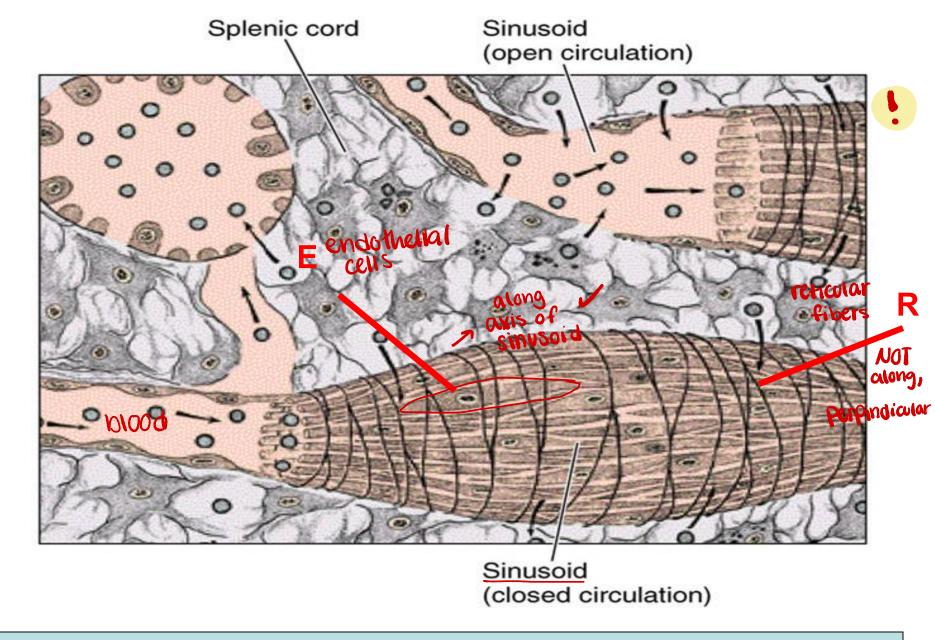

Red pulp: sinusoids and cords with reticular cells and macrophages.
 reticular fibers perpendicular to long axis of sinusoid.



Blood circulation

Splenic artery

enters hilum and branches into trabecular arteries.

Trabecular artery

enters white pulp as central artery.

Central artery

- surrounded by periarterial lymphatic sheath.
- occupies eccentric position in lymphatic follicles.
- leaves white pulp to red pulp as pulp artery.

Pulp artery

subdivides into penicillar arterioles.

Penicillar arterioles

- surrounded near their termination by ellipsoid sheath of macrophages, reticular cells and lymphocytes.
- continue as capillaries.

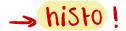

Capillaries carry blood to red pulp sinusoids in various ways:

1- Closed circulation:

capillaries open into sinusoids.

2- Open circulation:

capillaries open into red pulp.

3- Open – closed circulation:

- closed circulation In collapsed spleen.
- open circulation in distended spleen.

- From sinusoids, blood passes to
 - pulp veins
 - trabecular veins
 - splenic vein that merges from hilum.

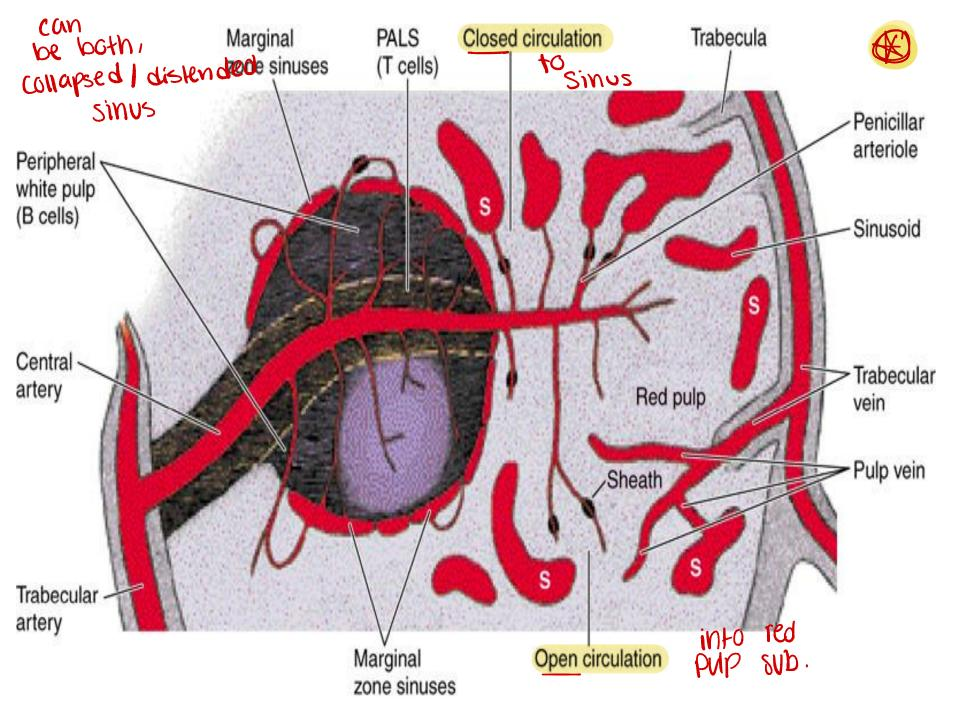

Functions of spleen

- 1- Immunity (Cellular and humoral).
- 2- Filtration of blood (Immunologic).
- 3- Destruction (old RBCs).
- 4- Haematopoietic function (in fetus).
- 5- Storage of blood (in animals).

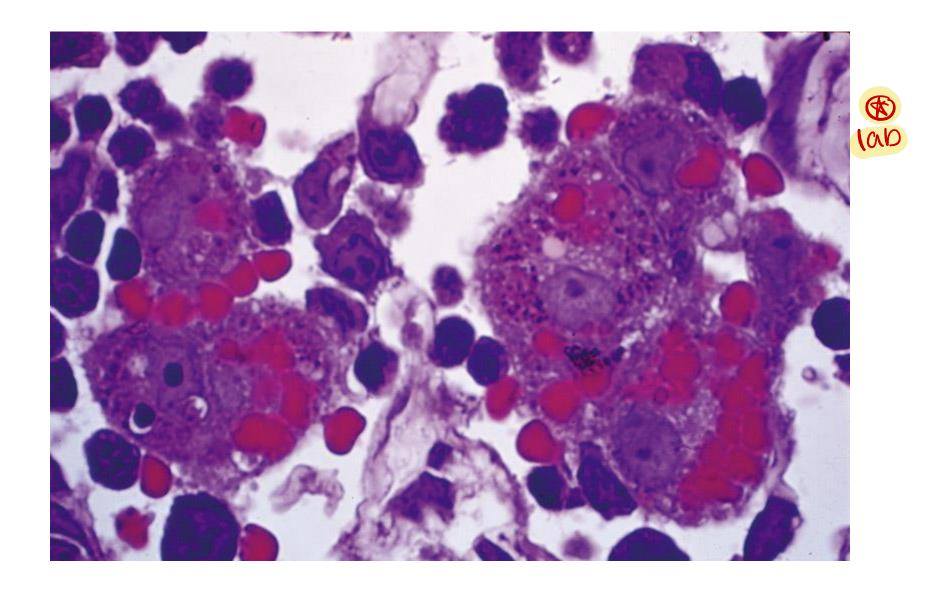

5 spleen macrophages in active phagocytosis of erythrocytes in different stages of degradation.

TONSILS

- Incompletely encapsulated aggregates of lymphoid tissue
- Beneath epithelium of initial part of digestive tract.

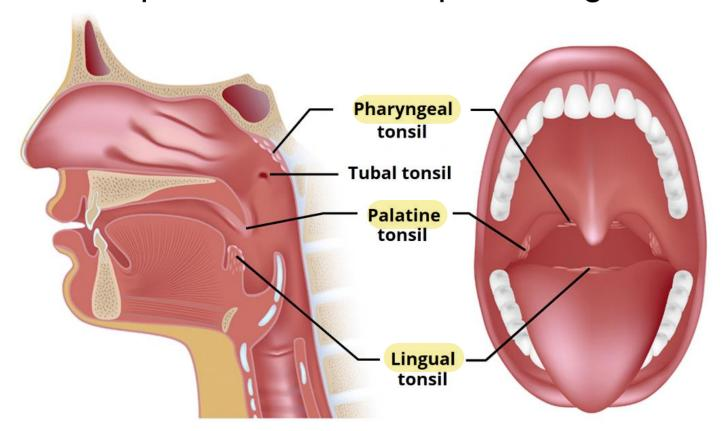

Tonsils	Palatine	Pharyngeal (adenoids)	Lingual
Number	Two (Each contain lymphoid follicles)	One	More numerous (smaller)
Site	oropharynx	nasopharynx	base of tongue
Epithelium	stratified squamous [movth]	pseudostratified columnar ciliated CRS7	Stratified squamous Cmouth 3
Capsule	dense C.T	Thin	Thin
Crypts	10-20	No	Each has a single crypt



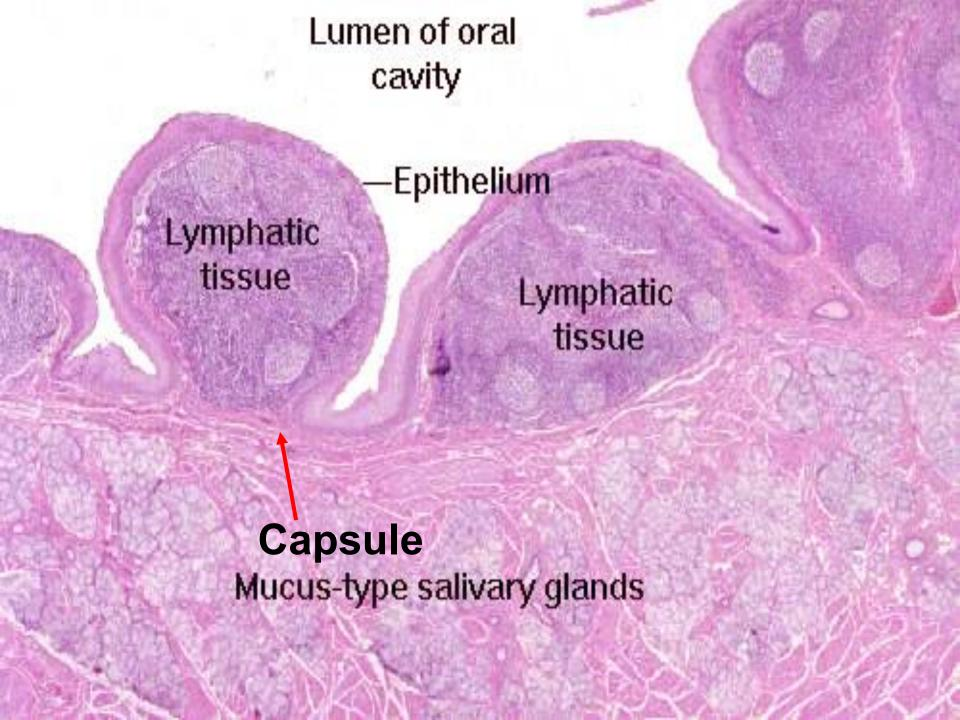

Mucosa-associated lymphoid tissue (MALT)

Many bacteria permanently inhabit the <u>digestive and</u> <u>respiratory tracts</u>.

*To fight these invaders, MALT is especially abundant under the mucosa.

*Examples are: Peyer's patches of ileum and MALT of appendix, lymphocytes in CT of bronchiolar mucosa

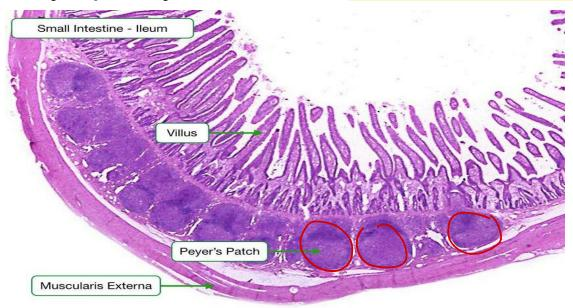

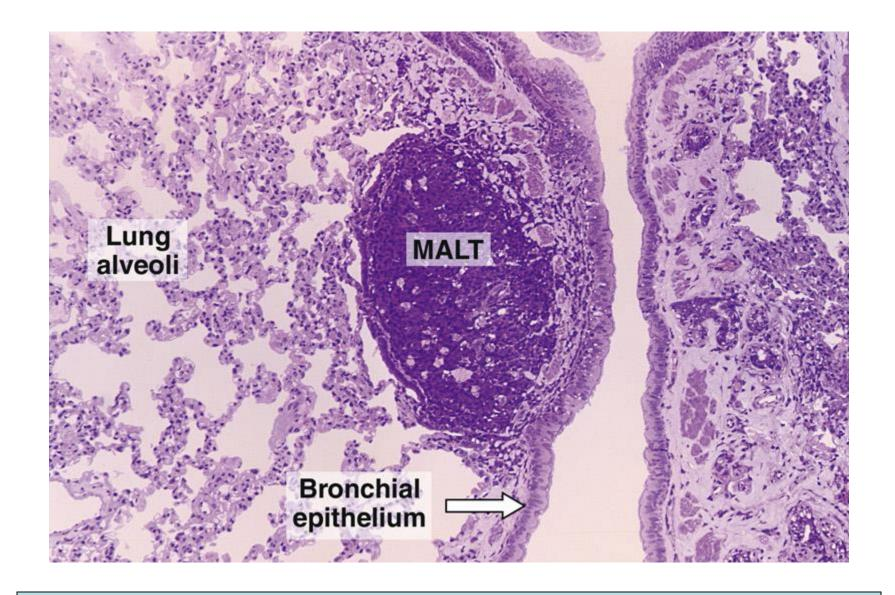

- •lung showing lymphocytes in CT of bronchiolar mucosa,
- •example of mucosa-associated lymphoid tissue (MALT).

Mucosa immunity in intestine

- Luminal Ag are captured by M cells in Peyer's patches.
- Transported to:
 - Lymphocytes
 - Macrophages
 - dendritic cells.
- Macrophages and dendritic cells stimulate B and T cells.
- Stimulated lymphocytes enter lymphatic circulation and later blood circulation.
- They return to mucosa lamina propria, where plasma cells produce IgA.

