Forensic & toxicology group C archive

Q1 :



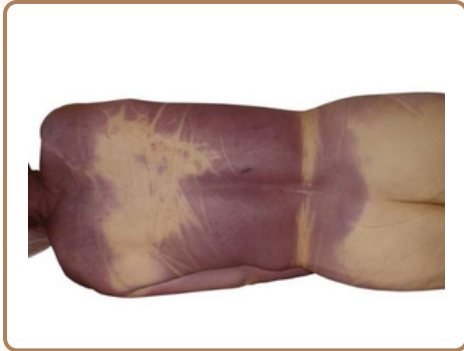

Hypostasis



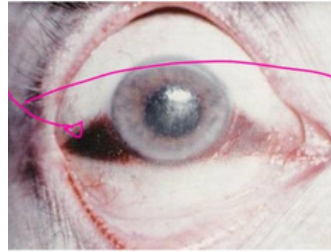

Tach noire



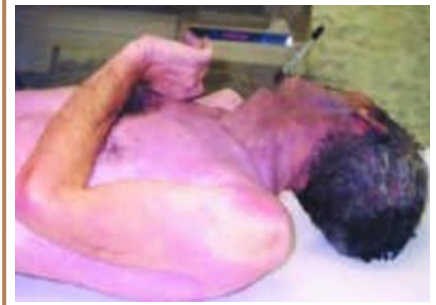

Rigor mortis

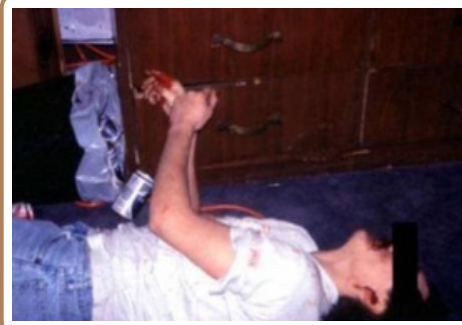

Q2 :?..??



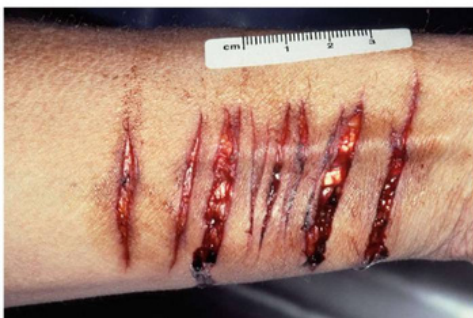

Q3: One is true?

- A) suicidal, cut wound
- B) suicidal ,stab wounds
- C) accidental, cut wound
- D) accidental, stab wounds



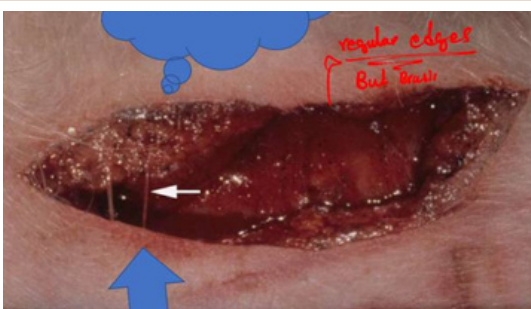

Q4 : One is true?

- A) bridging tissue in cut wound
- B) bridging tissue in stab wounds
- C) bridging tissue in contused wound

A



B



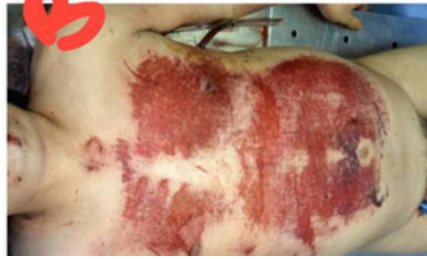

Q5: One is true?

- A) a -am bruises b pm bruises
- B) a am abrasion b pm abrasion
- C) a am bruises b pm bruises
- D) a am abrasion b pm abrasions



كانت صورة زيتها بس انه معلق حاله بالسرير

Q6:

وكان بده الصح

- A) hyoid bone fracture common
 - B) petchial haemorrhage common
- وناسية باقي الخيارات



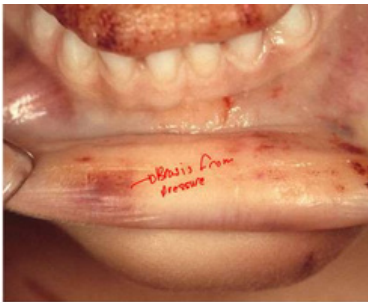

زي فكرة هاي الصورة وبده الصح

Q7:

- A) can occur even with soft material
- B) mostly accidental



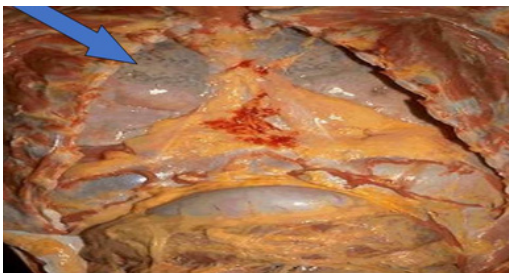

Q8: one is false?

- A) pale lung
- B) sure sign of drowning
- C) froth with characteristic smell
- D) rib marking



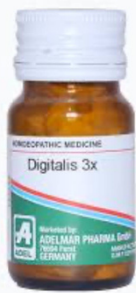

Q9: of the following is used chelating agents?

- A)iron only
- B)digitalis only
- C)both
- D)none



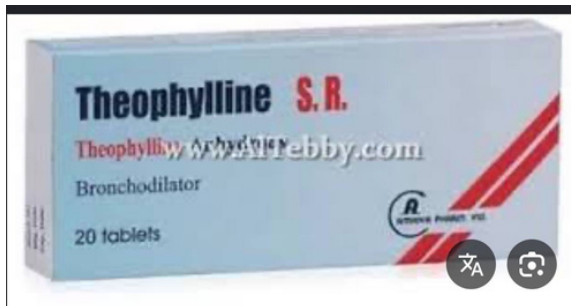

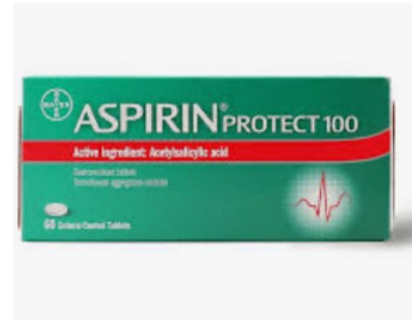

Q10: one of the following used forced alkaline diuresis?

- A)all
- B)all except hcl
- C)thiophyllin only
- D)aspirin only



Q11: all of the following true except?

- A)atropin
- B)aspirin
- C)opioid
- D)organophosphorus



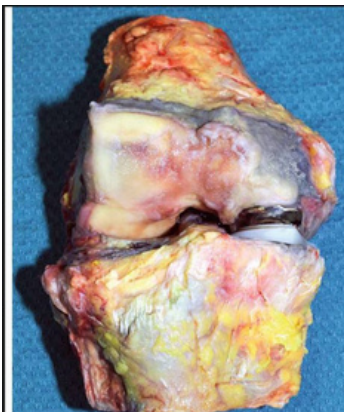

Q12: of identification?
Medical records



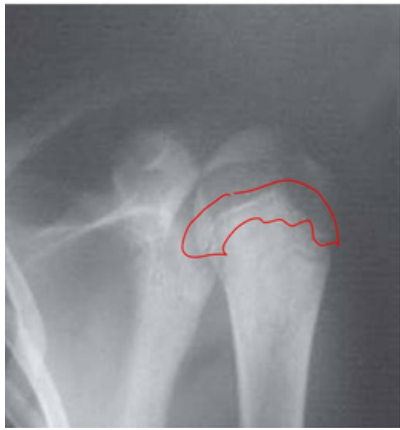

Q13: Age of this patient?

- A)above 20**
- B)below 20**
- C)above 16**
- D)below 16**

A 20 years old male had rheumatic fever was admitted to hospital with severe dyspnea and palpitation, he had generalized edema and marked cyanosis. Echo was done revealing aortic stenosis. Treatment started but he died. Write death certificate

Q14: one is true ?

- A)manner of death accidental**
- B)mode of death cardiovascular failure**
- C)cause of death aortic stenosis**

كان عليها سؤال كيس طويل صراحة ناسيته شو كان بالزبط
وكان بده الغلط

Q15:

- A)Type of anoxia is anemic**
- B)level of co above 70**
- C)red cherry asphyxia**
- D)the curve shift to rt**

Q16 : One of the following not indicate chlid abuse?

- A)corner fracture**
- B)knee abrasions**
- C)avulsion of metaphysis**
- D)lip frenulum**
- E)small circular burn in the back of hand**



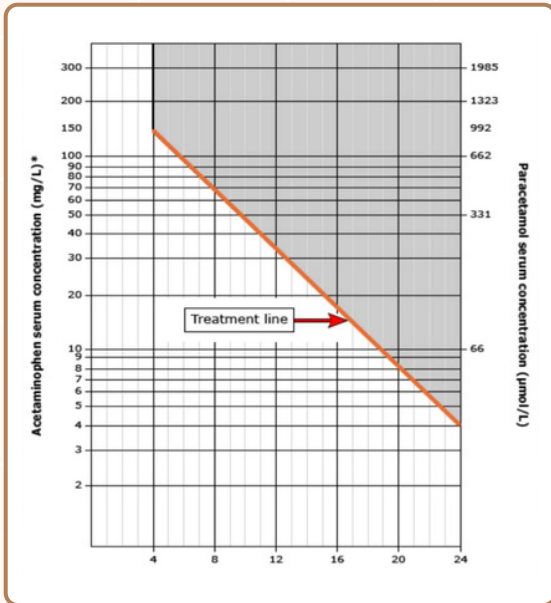

Q17 : One is true?

A- At this line or above it we start NAC

B- we start treatment

C- starting liver transplant

D- starting hemodialysis



Q18: كان معها كيس طويل عن شخص يشتغل بالزراعة وشو اجراءات الطبيب معه والي كانوا انه وكمان عمل atropin and oxime اعطاه gi decontamination

عشان يوقف pupil واستنى لحتى توسعت ال علاج وكان بده الجواب الصح؟

بوافق الدكتور على كل شيء عمله A)

بوافقه على كل شيء عمله ما عدا انه اعطاه B) oxime

بوافقه على كل شيء عمله ما عدا انه اعتمد C) pupil على ال

كيس شخص اجى على الطوارئ خلال ساعتين kerson من استنشاقه

Q19 : شو الاجراء الصح؟

A)give strong analgesia

B)observe the patient

C)start emsis

D)activated charcoal

E)gastric lavage

Q 20: false about scorpion clinical pictures?

A)pain and parathesia

B)tachycardia and hypertension

C)tachypnea

D)local leg swelling

E)hyperthermia



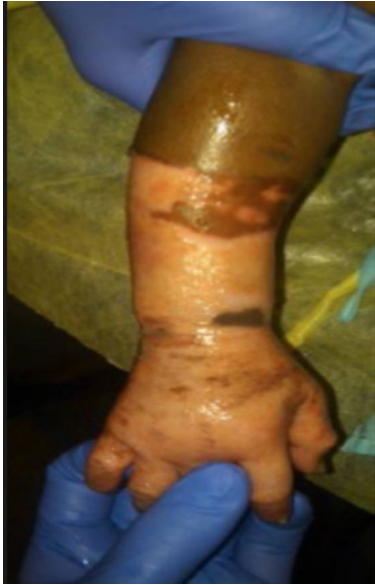

Q 21:

زي هاي تقريبا وبده الخطأ

A)no splash mark

B)geometric pattern

C)non accidental

D)vary in depth

Alcahol - ethanol

Q 22: smth about chronic alcoholism

Q 23:

withdrawal وسؤال عن ال