

- Dear colleague, this file is for practice, please study your lectures then practice & don't rely on this file to pass the course, as exam changes are regularly done.
- This file contains past years questions, and it will be regularly updated.

Nabed group 1

إعداد أميمه أنور مرح رسلان A patterned injury produced by a driver-side seat-belt shoulder strap (in a left hand-drive vehicle

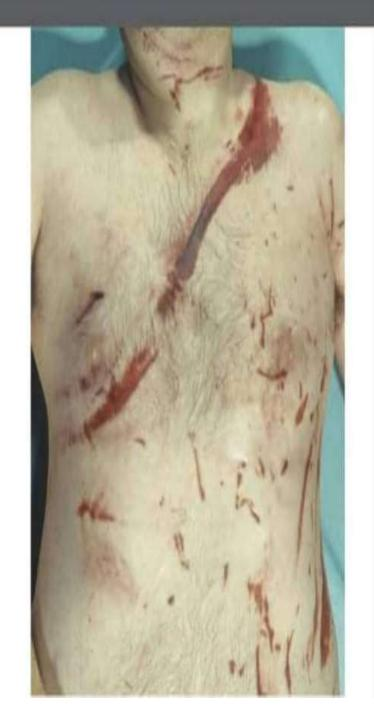

الصورة إجت حرفي من السلايد وكان جوابها pattern injury



هون کان جایب معلومات عن وسال وين الخطأ؟ كان الجواب All causes of co poisoning treated by this device فیه خیارات ثانیه انو بنحط old age فيه الأطفال وإل وغيرها كانت صحيحه

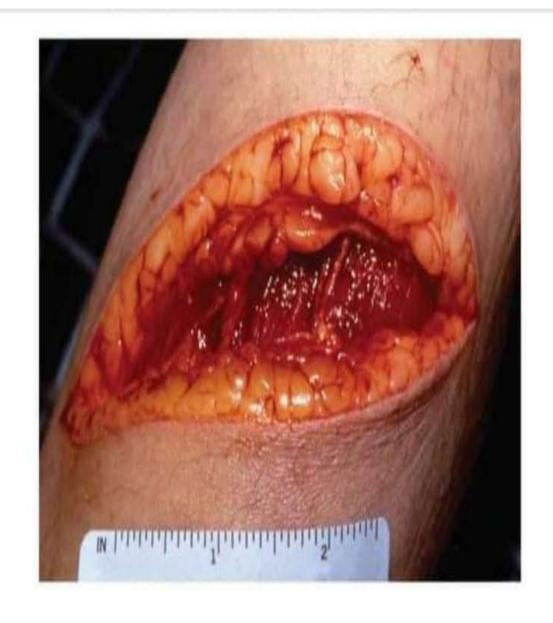

اجت هاي الصوره وسال Cut or lacerated wound عيه cut

مش کتابیات mcq علی شکل two causes بجیبلکم

- يجيبلكم معلومات عن المريض وفحوصات اله وبحط بالخيارات نوع الماده اللي تسمم فيها
 - هون فيه تسمم بالlow o2 saturation مثلا في حال كان عنده Co
 - هون تسمم بالبنادول liver enzymesمثلا خلل بال•
 - ابصموها op اي اعراض •
- بجيبلكم مثلا مريضه ماكله جرعه عاليه من ماده سامه صلبه وفحوصات شبه طبيعيه
 - لانو ما تأثرت والماده سهل تمسك بالفحم AC شو الإجراء الازم؟
 - كل ما كانت الماده أخطر كان الوضع اسوء •
- قليل جدا وانتا محتار بينه وبين ماده بتعمل تقليل للاوكسجين 02 يعني مثلا حاطلك أقوى Co اختار

إجا منها animals poisoning ركزوا على محاصره ال كثير اسئله

- وكان بسأل كل الآتية ثنائيات عدا copra إجا سؤال على أفعى ال•
 - الجواب کان copra not induce respiratory failure
- ptosis ما بتعمل scorpion إجا سؤال حدد الخطا كان الجواب انوا •
- viridea وكان الجواب vasoconstruction كان فيه سؤال عن نوع الافعى اللي بتعمل
 - إجا سؤال ل قدم متعرفه ل لدغه أفعى وكان حاط خيارين بينهم لازم نفرق •
 - والخيار الثاني بعد systemic قبل ما تصير الأعراض antidot لأول كان بعطي ال•
 - الاصح قبل مع انو الصوره بتخربط لانو الرجل مش منتفخه كثير فكثير جاوبوا بعد خطأ

إجا سؤال عن الطريقه المناسبه لاسعاف مريض تعرض ل splint لدغة أفعى الجواب هوه مهم جدا وركز عليها بالريكورد

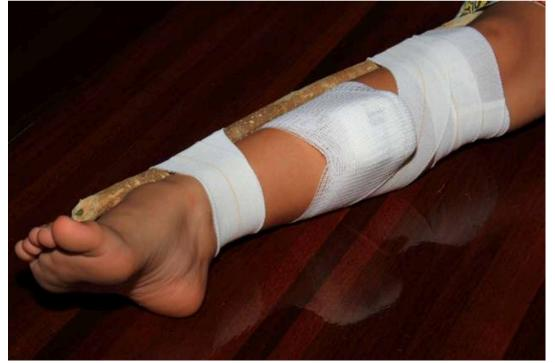

child abuse إجا صوره عن ال إدارة أبي إلى characters of shaking baby وكان بس

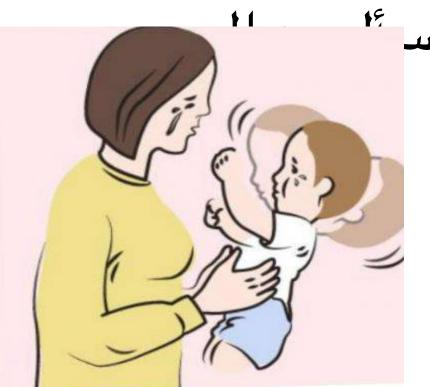

inlet وكان بسئل إذا gun shout كان فيه سؤال عن ال كم المسافه اللي تم إطلاق النار منها + or exit الجواب inlet الجواب 2-4 m

Fempizole بده المعلومه الصبح عنه انه expensive

One of the following is true about abortification drugs abortification with in 9 weeks

اللي بالسلايد cadaveric spasm إجا نفس صوره ال ? antimortum changes or post وكان بده هيي anti



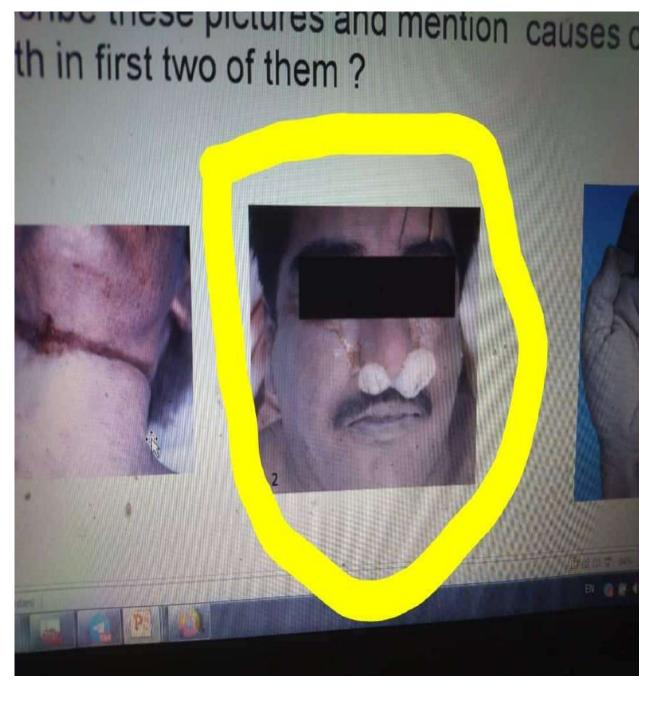

Frothy it's sure sign of drowning or death

powder كان فيه سؤال عن فانيش)دواء غسيل) كان بسال في حال طفل بلعه شو الإجر المناسب كان فيه خيارين محيرين AC الأول بنعطى gastric wash الثاني Ac انا اخترت



كان جايب سؤال child abuse واحد من الاتيه لا يدل على Splash mark وكان عند الطفل بالصوره وكانت هيه الجواب الصوره نفس صوره السلايد *

: ملاحظات مهمه 3-

-1 دنوا على الفرق بين ال cut and lacerated wound كثير اجا عليهم

او مثلا angles افيه اي deep ركزوا اذا كان الجرح2-فيه اي تكدمات حوالي الجرح لانو الصور بتيجي دقيقه كثير

wound +asphyxia +ID+ animals محاضره ال3poison +child abuse اهم من الباقيات كثير ركزوا عليهم

- الاسئله الكتابية اربع اسئله ب ١٦ علامه •
- السؤال الأول اكتب تقرير أصابه وكانت الصوره عباره عن رضوض عددهم ٢ السؤال الثانى تقرير وفاه لمريض سكري وقلب •
- تحدد عكر الشخص واذا رح اعطيك رخصه xray عن طريق صوره ال ID الثالث سؤال قياده ولا لاء
- liver enzymes عن شخص تسمم بماده رفعت عنده ال toxicology السؤال الاخير وبذات الوقت عملتله اعراض زي المغص وغثيان وتعب
 - managementبده تحزر الماده وتحط الفحوصات المطلوبه وال•
 - بالتوفيق للجميع•

Nabed group 2

ساره الصرايره رحمه الصرايره

Bridge of contused

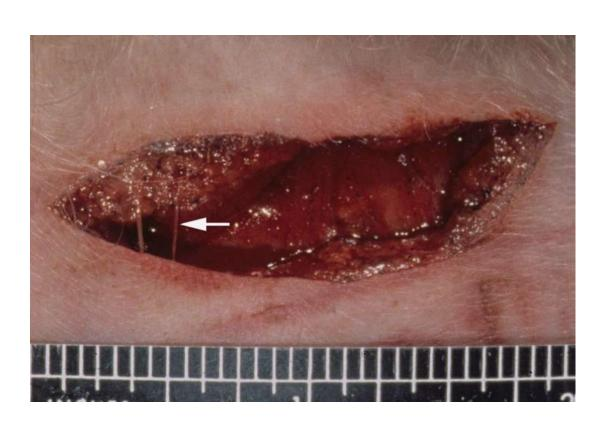

Write a wound report in arabic

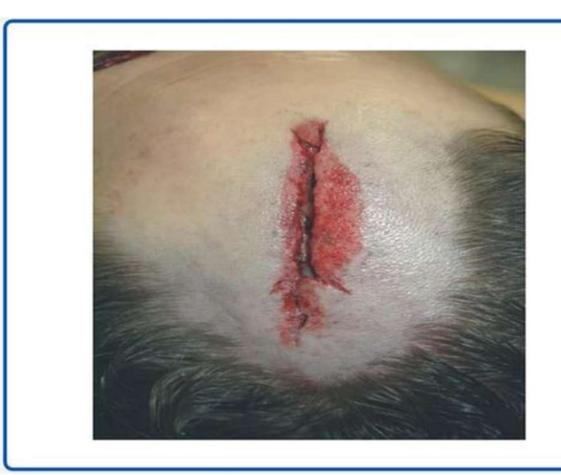

، جرح رمي عدد البعول سن على الوأس في منطقة المبهدة من الجمال الهدى بجارب وأعلى الاذن وجرح بشلا هوبي (يوفيع نحت الملاحظة ليوم اريومين)

والاله إ. اله جلبة رافنه

الاهابات المشنبة بعا:- نزين داخلى ، ارتجاج ، تكسر في العظم م الفحومات : - يعلب له اشعه مقطعية و تلعزيونية

و العلاج إ عدد ر مفاد نيفاس ، مفاد حيوي

• مدة العلاج :- اقل من ما يوم مالم نحدث له معالمات

Mugging



Chocking strangulation unsure drowning

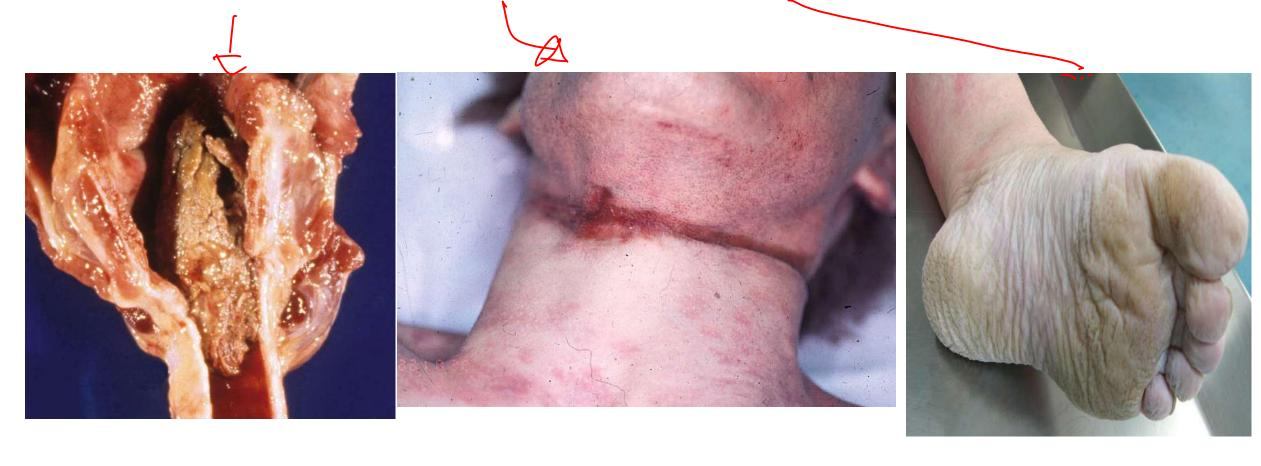

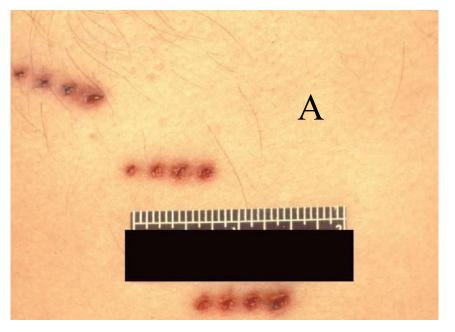

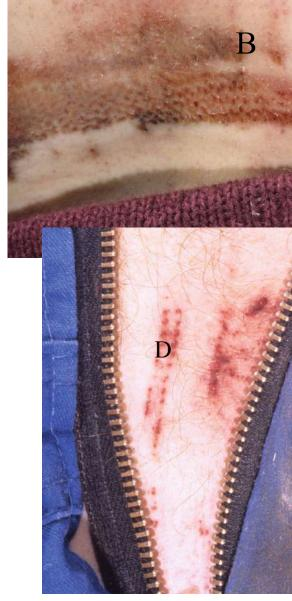

All are **Blunt wounds** except **A**

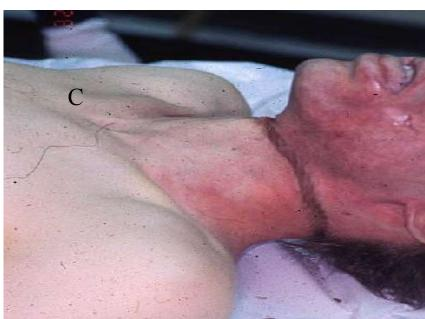

incomplete typical hanging



Hypostasis on back

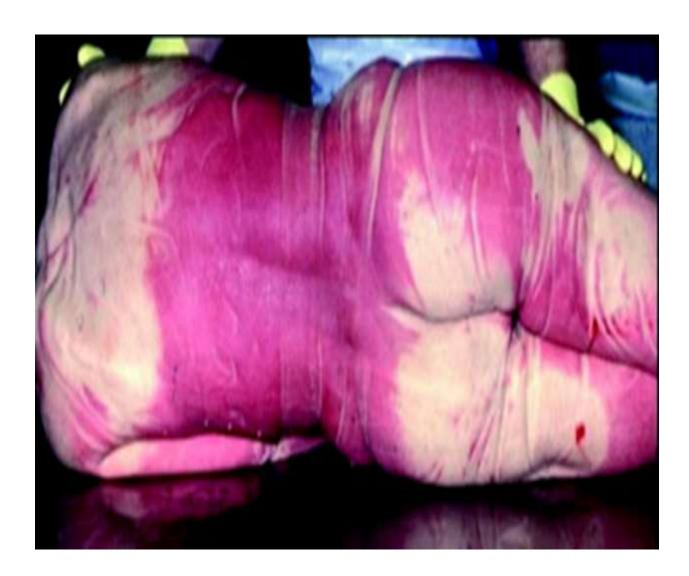

Write death certificate

• A cardiac patient with a history rheumatic heart. He was admitted to ICU in coma. CT was asked, revealing brain infarction. Treatment was started but the patient died

```
المسبب الأيسي: فشل في الجهاز العقبعي المدكني الهالة إلى المعلق المدان عليه المداغ المرفن الاجلى: وماتيزم القلب الامراف المهاحبة ؛ لا يوجد
```

- اجا سؤال كتابي عن التسمم (الدكتور اعطى سيناريو و من ضمنه انه كان مزارع) و سأل ايش و ايش لازم نعمل اله ؟ بكونcyanide الماده
- gut dialysis is: Repeated doses of activated charcoal
- legal bac (blood alcohol content) in Jordan? .08
- Treatment of CO poisoning: (100% oxygen
- All of the following leads to hyperthermia except: methanol hopothermia
- Jalap: Drastic purgative
- Sympathetic: reactive dilated
 - طفل قرصة عقرب و صار معه اعراض منهن Priapism فسأل عن أيgrade ? لانه Priapism فهذا يعني انه systemic فبندور من ضمن الخيارات Or 4 فيه

احنا الجواب كان عنا 3 Grade

Permanent infirmity

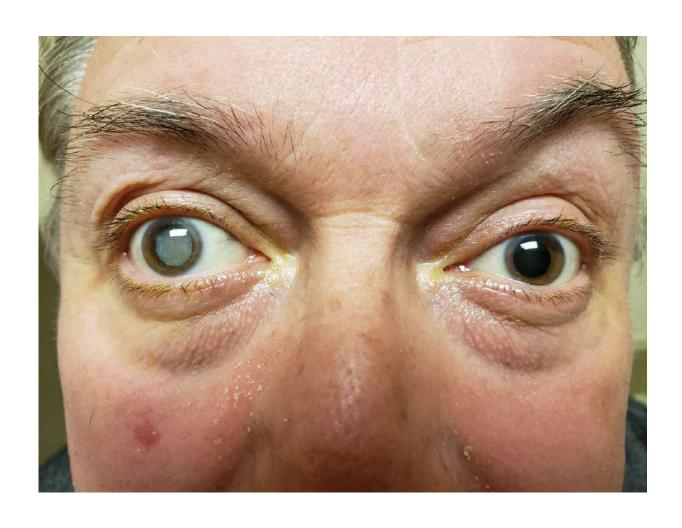

Live reffiling



Non rifled more than 4cm : الجواب central hole الصورة اجت لضربة حقيقية و ما كان فيها فيها

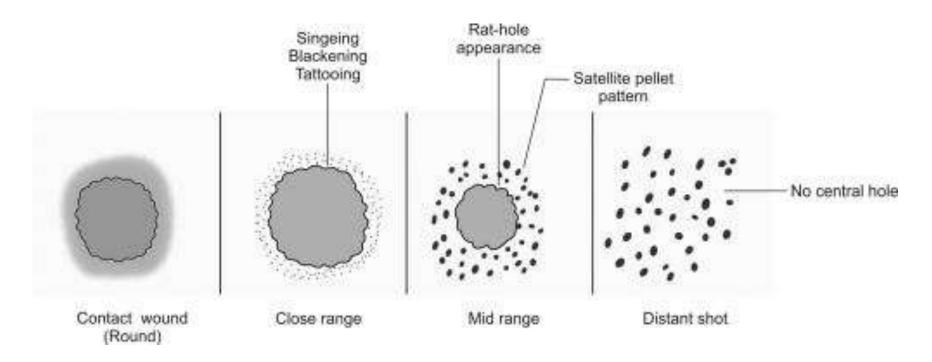

ز*ي* الشكل هذا

طفل شرب منه و بسأل عن ايش لازم نعمل ؟ طبعا الجواب كان (لا احد من الخيارات صحيح)



Cause: paracetamol 24 – 48 h

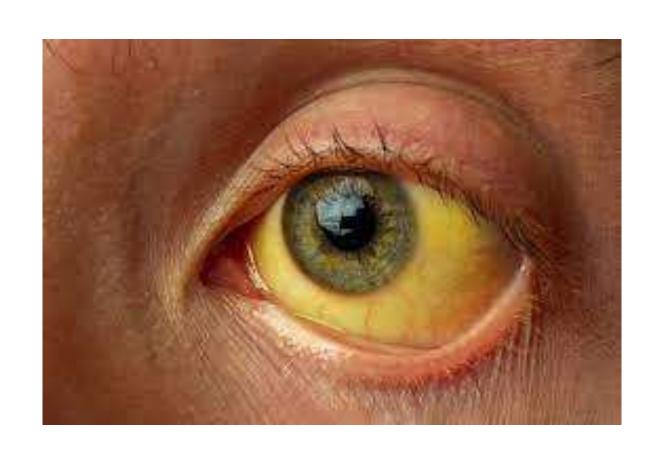

All are child abuse except:

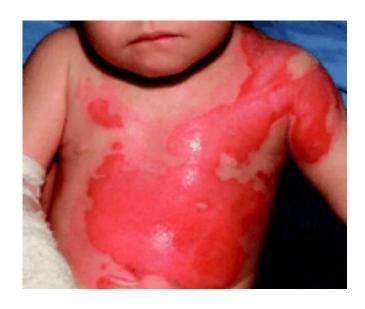

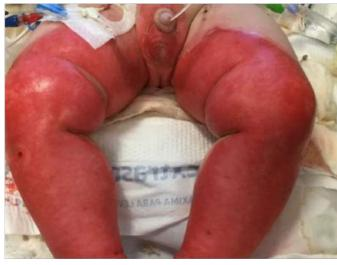



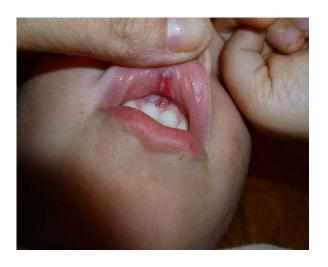

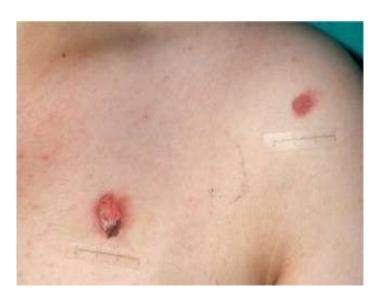

Which of the following is not caused by the following snake bite? viperنوع الافعى بكون الافعى بكون الافعى بكون الافعى بكون الافعى بكون الافعى بكون الافعى المناطقة المناطقة

نوع الافعى بكونviper لانه تأثيرها local و كان من الخيراتptosis و هي ما بتسببه

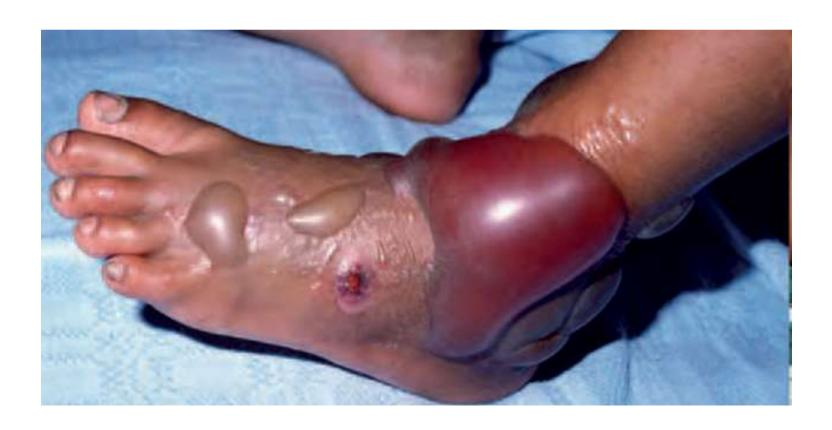

Nabed group 3

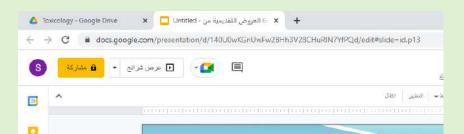

- all of the fowlloing cause pinpoint pupil exept?
- what is the cause of death? (1) co, cyanide and cold.
- * dose this picture represent child abuse?(2)

yes, repeted burn mark of the same cause

- *where is the hypostasis location?(3)
- *child came to ER after drinking (flash).what should you do?
- *when we should start oxime treatment?
- *dose this wound caused by rifled or non rifled gun?
- *what is the distance of shooting (according to tattoing)?
- * what is the treatment of carbamate posining?

Atropin

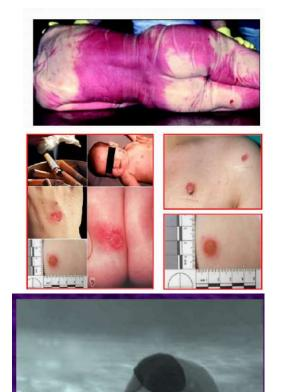

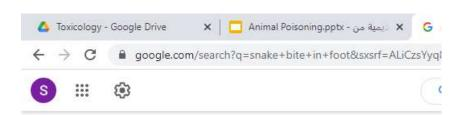

- what is the time of death? (according to rigor mortis)
- what is the correct answer?

intron are repeated non coding part of DNA

- * molecular death defenition?
- *waht is the type of this snake (according to the site of bite
- *what kind of symptom dose the viper cause? vascular.
- *we can use skull x ray for, except? ear fingerprint
- *child came to the ER with his father after snake bite with deffeculty of opening his eye with no swelling at the bite site, then he went into a coma.what should you do? give him antivenom and do not send him home
- *all of the following are indication of abortion exept?
- *the most common cause of hanging? sucidal

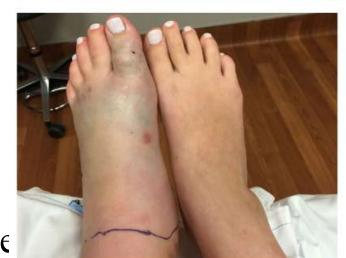

• *all of the following affect the liver except?

death cirtificate

Sample 2

Diabetic female was admitted to hospital • complaining of severe pain in her left calf muscle.the condition was diagnosed as deep vein thrombosis. Suddenly she was cyanotic and dyspnic and was transferred to ICU at once, resuscitation measures was .given but she died.write death. Certificate

السبب المباشر للوفاة توقف التنفس المباشر للوفاة إنحذاف رئوي المرضية المرض الأصلي جلطة بأوردة الساق العميقة. أخرى مرض البول السكري

Nabed group 4

1) Toxicology Case:

• A 6 month year old girl came to ER in winter complaining of nausea, vomiting, headache, ... also her family members had these symptoms.

- a. Differential diagnosis? CO poisoning family poisoning
- b. Investigation?
- c. Treatment?

2) Identification Case:

- What is the age of this female?
 - Less than 19 years
- What joint would you xray to see if she can get married or not?
 - Greater trochanter // medial epicondyle

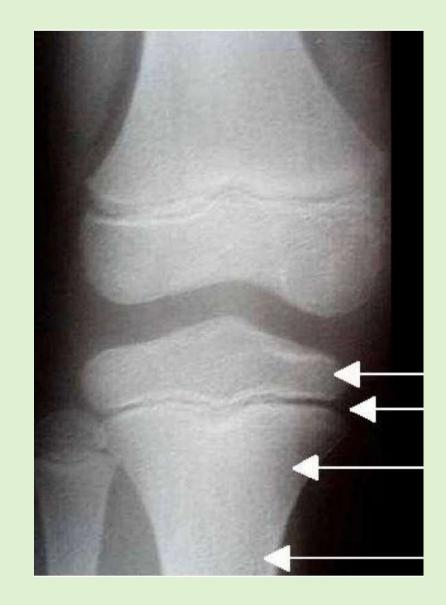

3) Death Report Case:

• A person had prostate cancer then he removed the prostate. The cancer metastasized to the liver causing portal problems and esophageal varices which ruptured and caused massive hemorrhage then he died...

4) Wound Case:

صورة كدمات على جبين الوجه ومحجر العين •

• 5) The wound in the picture simulates?

a. Cut wound

b. Contused wound

c. Lacerated wound

A

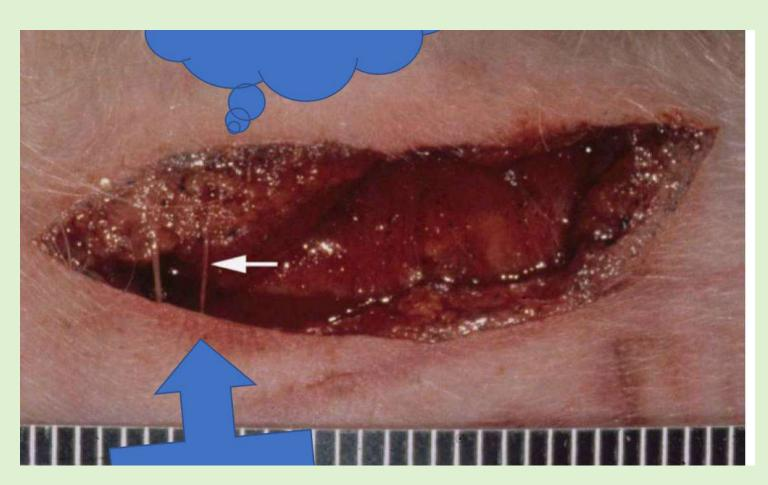

• 6) All of the following are irritant gases, except?

a. Methane

b. Chlorine

Answer: methane

• 7) Skull xray: which can't be determined from this photo? Ear fingerprint

• 8) Jaundice photo: which of the following doesn't cause this condition?

a. Iron

b. Plumbism

c. Paracetamol

d. Alcohol

e. Phosphorus

Answer: ?

- 9) Pinpoint pupil picture: which of the following cause this condition?
 - Opiates, pesticides, cholinergic drugs

- 10) Question about oximes ناسيه لو كان بدو الصح او الخطأ
 - Oximes are used for all cholinesterase inhibitor (false)
 - Oximes are given before enzyme aging (true)

- 11) Picture of corrosive: Someone drank this, what should you do?
- a. Syrup of ipecac
- b. Induce vomiting
- c. Activated charcoal
- d. Gastric lavage
- e. Demulcent

Answer: E

- 12) Castor oil?
- a. Prostaglandin
- b. Poison
- c. Ecbolic
- d. Drastic purgative
- e. Contraceptive

Answer: D

- 13) Syrup of ipecac
- a. Contraindicated in ingestion of sharp object
- b. Indicated in convulsions
- c. Indicated if patient came late

Answer: A

• 14) Answer: Tilt head, jaw thrust, open mouth

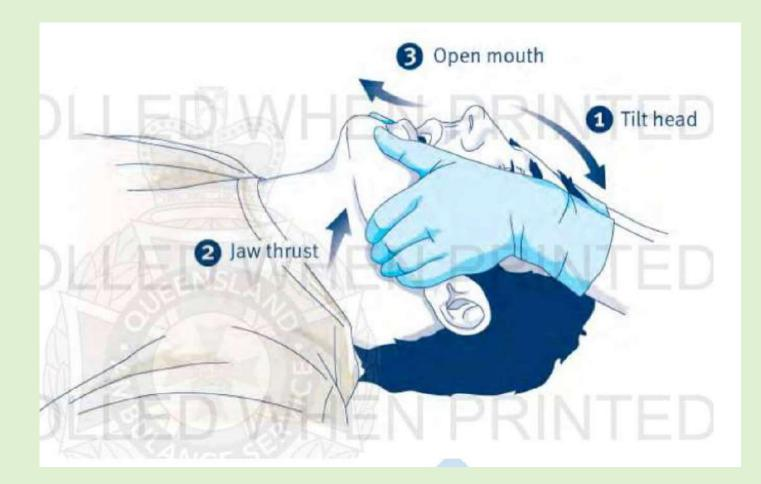

• 15) N-Acetyl Cysteine drug pic:

- a. Given oral only
- b. Given IV only
- c. Given before 4 hours of ingestion
- d. Best given within 8 hours of ingestion
- e. Given only if symptoms appeared

Answer: D

هل هيك كان السؤال اصلا؟؟

- 16) A patient came with and decreased visual acuity. What is the best treatment?
- a. Ethanol, fomepizole, and sodium bicarbonate
- b. gastric lavage, emesis, activated charcoal الخيانات الباقيه كلها كان فيها

Answer: A

- 17) Which is true?
- A. Bucket handle fracture happens only in non-accidental injury
- B. Bucket handle fracture happens only in accidental injury

C. Bucket handle fracture happens in both accidental & non-

accidental injury

• Answer: C

- 18) Which of the following is true?
- a. It may be used to know the cause of death
- b. It can't tell the time of death
- c. In drowning it happens in lower part of body

Answer: A

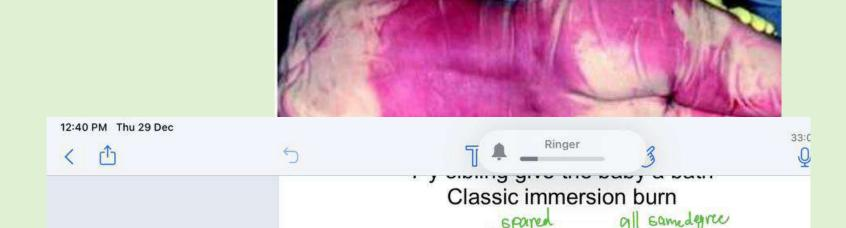

• 19) which of the following is child abuse?

Answer: all except D

الصورة ما كانت نفسها بس نفس الفكرة، بس على الرقبة splash markings كانت

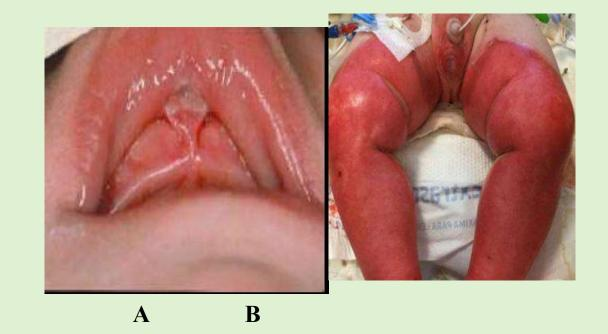

 \mathbf{C} \mathbf{D}

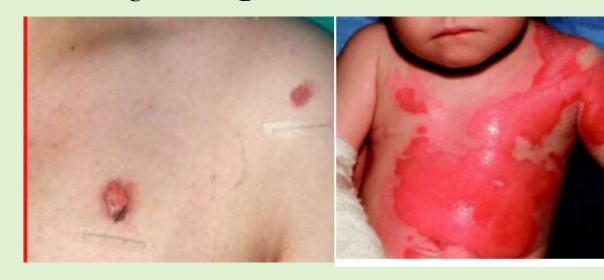

- 20) 4 pictures of bruises: which of the following is true?
 - كانوا كلهم كدمات لونهم ازرق واحمر ما عدا وحدة لونها اصفر. الجواب انهم كلهم قبل الوفاة ما .عدا الكدمة الصفراء بعد الوفاة
 - Answer: all are antemortem except A

• 21) which of the following is true?

a. A is older than B

B is older than A

Answer: A

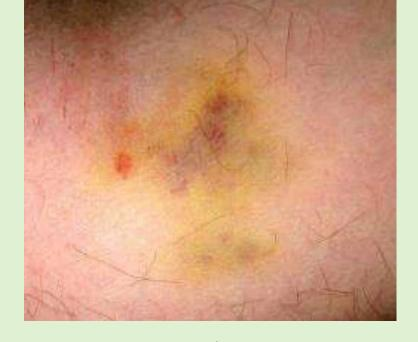

Α

В

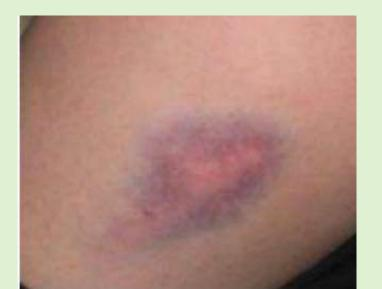

• 22) Cadaveric spasm picture: Which is true?

a. It occurs in all muscles.

o. It occurs in all postmortem death

It is antemortem sure sign

d. Rigor mortis



- واحد شانق حاله ورجليه لامسه الارض شوي :Picture (23
- a. Partial hanging
- b. Complete typical hanging
- Incomplete typical hanging

• 24) Molecular death?

a. Period of time between clinical death and brainstem death

Period of time between cellular death and brainstem death

. Period of time between intrauterine life until death

اجت صورة رصاص بتشبه هاي (25 •

- A) Primary rifling marks of a fired bullet
- B. Primary rifling marks of an unfired bullet
- C. Secondary rifling marks of a fired bullet
- D. Secondary rifling marks of an unfired bullet



صورة جثة مرمية برصاص كثير وفي central hole • 26

a. Rifled gun, less than 2 meter

Not sure of the answer

- 27) What investigation should you do with the following?
 - Coagulopathy test
 - systemic الناقيه كانت اشياء

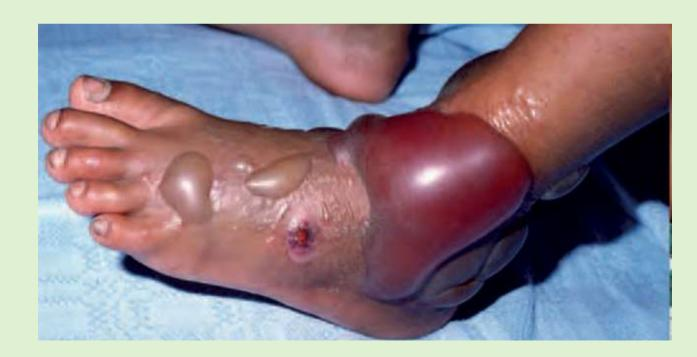

- 28) Which of the following causes this blow to the face?
 - Blunt object

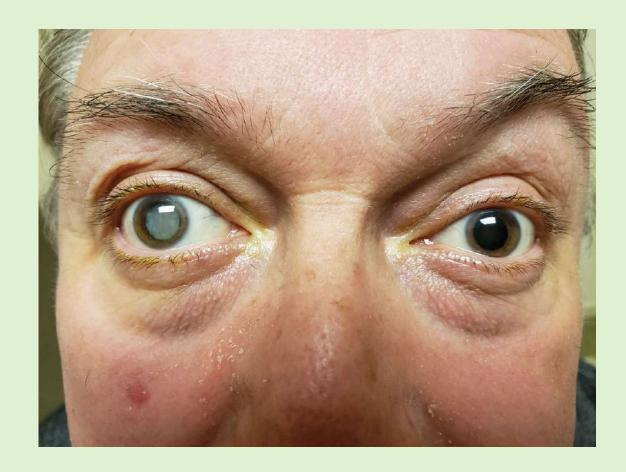

Nabed group 5

Done by: Bayan Masoud, Timaa

1- Hypostasis in limbs with worm body

Time of death: 2-10 hours

2- Sure sign of drawning

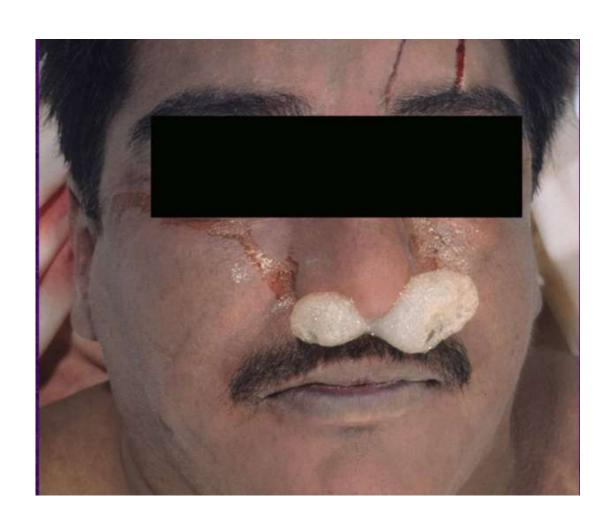

3- Wernicke encephalopathy is

Vit b deficiency

4- All treatment except (cyanide toxicity)

1**-**o2

2- sodium thiosulfate

3- sodium nitroprissin



5-Reactive dilated pupil: sympathetic

- 6- sweating except in : atropine
- 7- plumbism : lead poisning

8- 20-year female, took 12 pills physician a: no need to be admitted physician b: need to be admitted answer??

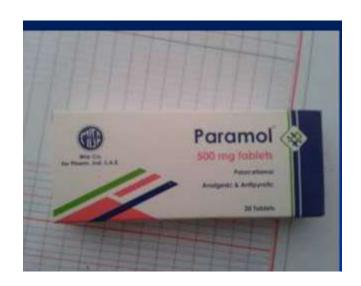

9- time of death

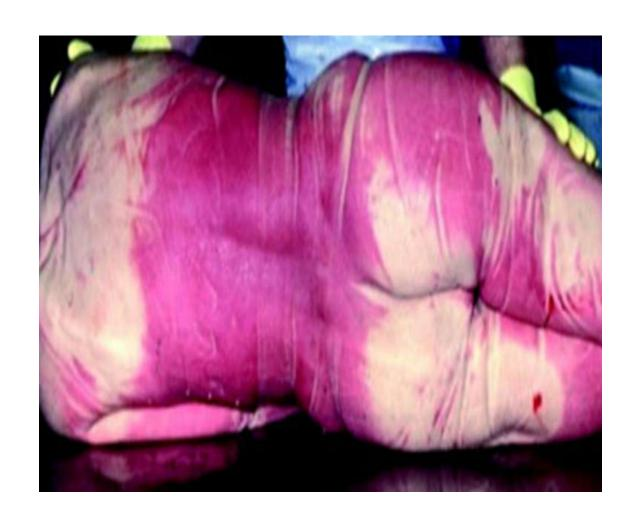

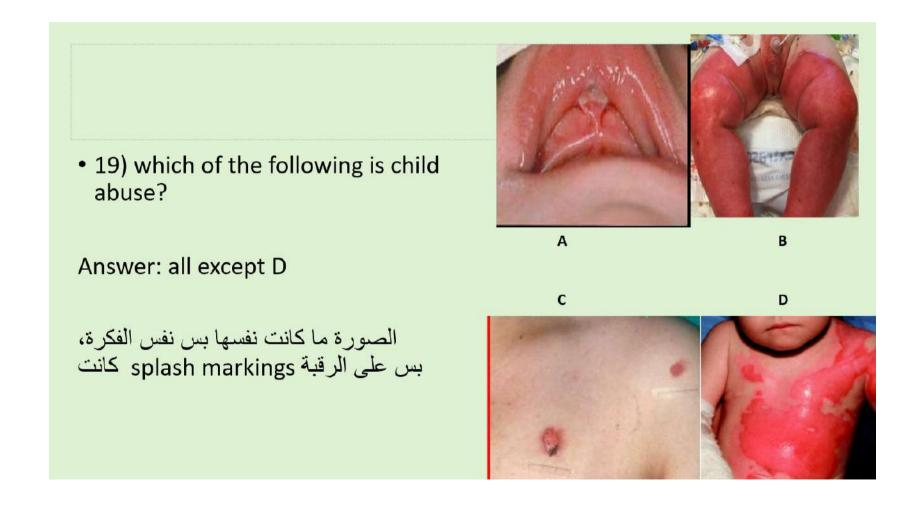

3) Death Report Case:

 A person had prostate cancer then he removed the prostate. The cancer metastasized to the liver causing portal problems and esophageal varices which ruptured and caused massive hemorrhage then he died... Abortifacient pills: mifepristone (anti progesterone) followed, some 36 to 48 hours later, by misoprostol (prostaglandin: stimulate uterine contraction), to induce abortion within nine weeks of pregnancy.

13-10 hours after ingestion came to ER: atropine with toxogonine



14- Child with sever local pain and tachycardia, tachypnea: give antivenom after

skin test

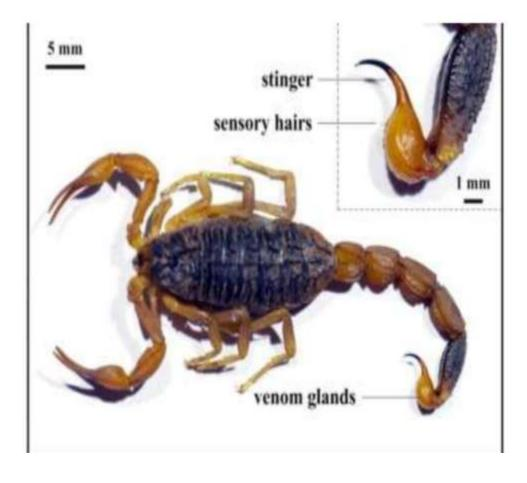

15-hangging ligature mark pattern

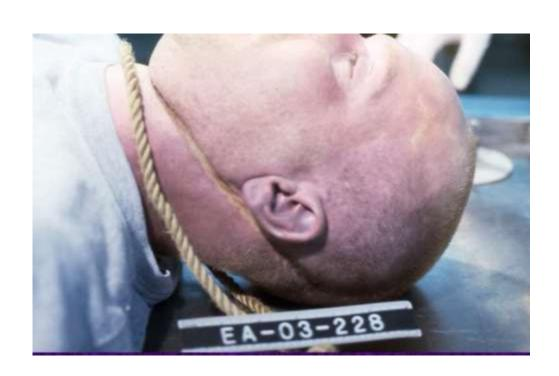

16- bridging tissue in contused wound

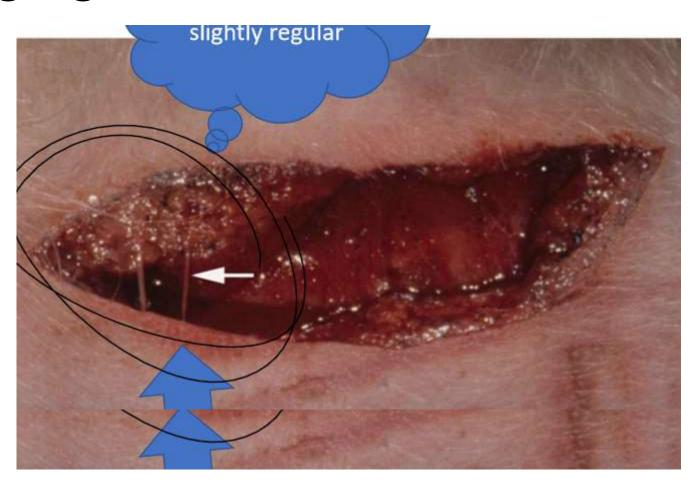

17- medical record

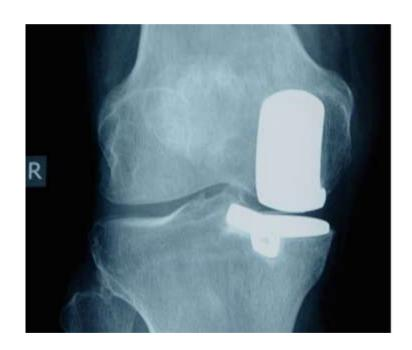

18- all following true except: all finger have the same shape



19- women less than 18 years

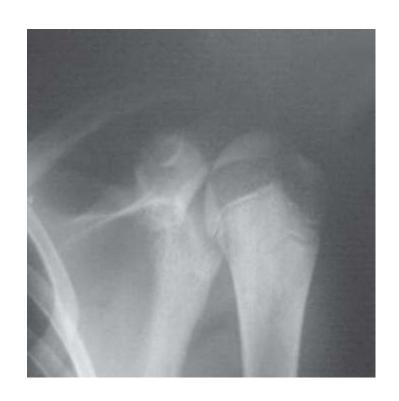

20- most common snake in Jordan : nonpoisonous

21- contused wound (written)

22- firearm (written) differentiated between two type of firearm and how can know the

distance in details

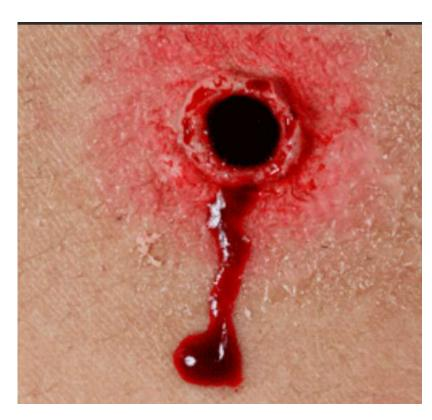

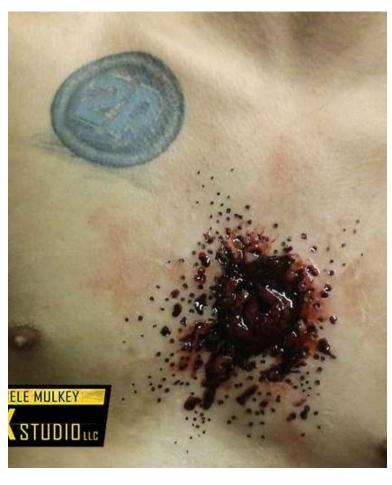

23-Suicidal, cut

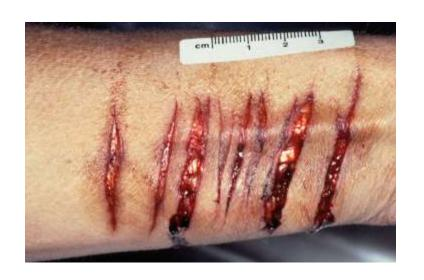

24-non per mothe



25-No CNS depressant

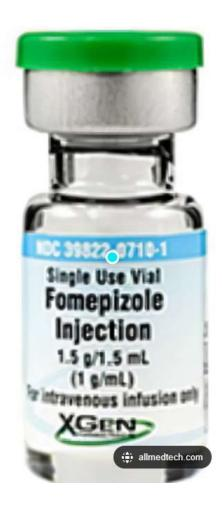

26- SATS: History of toxicology

27- close disaster



1) Toxicology Case:

- A 6 month year old girl came to ER in winter complaining of nausea, vomiting, headache, ... also her family members had these symptoms.
- a. Differential diagnosis? CO poisoning family poisoning
- b. Investigation?
- c. Treatment?

Nabed 6

Safaa Matar Roaa Alzawahreh Raghad Amr

- Written questions
- 1st question: picture of a bruised chest, write a wound report
- 2nd question: a patient who underwent a hip replacement surgery presented with DVT, after a while she complained from dyspnea and was diagnosed with pulmonary embolism, treatment started but she died, write a death report
- 3rd question: 4 pictures 1st frenulum avulsion, 2nd scald burn with splash marks, 3rd scald burn symmetrical on both legs, 4th xray of bucket handle fracture
- - Name these injuries
- - which of these injuries can be accidental and why?
- 4th question: a 20 year old female came to FR after indesting over 50 tablets.

4 pictures of iron, digitalis, morphine and atropine

- -With which of the following can we use chelating agents?
- Iron and digitalis

Which of the following is incorrect about nalxone:

- - part of cocktail for coma
- - diagnostic and therapeutic for coma cause
- - may exacerbate opiate withdrawal manifestation
- - pharmacological antagonist of opioids
- - long acting opioid antidote <

-Picture of aspirin, theophylline and HCl, for which of the following do we use urine alkalinization salicylate only

- Pic of incomplete typical hanging

- -A farmer presents to the er with history of nausea and vomiting, he was using insecticides and some got on his hand and he didn't wash it, his heart rate is 160, what is the cause of the tachycardia?
- vagal inhibition
- Vagal stimulation
- Preganglionic nicotine sympathetic

- A 4 year old child accidentally drank a liquid with a characteristic odor, his xhest x ray shows xhest infiltrates, what is the management? admission with oxygen, antibiotics and steroids

- 3 people were in this building, one died, the 2nd had myocardial ischaemia and the 3rd only suffered from severe headache, what is the management?

hyperbaric oxygen for the 2nd patient

-What is true about this image? Can be used to identify time of death

9- time of death

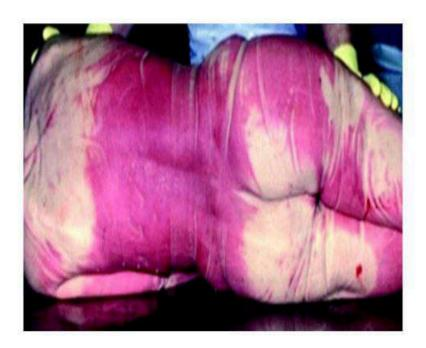

-A picture of cadaveric spasm, what is true about it?

Occurs in vol

Occurs in voluntary muscles



-What is korsakoff psychosis?
Wernicke encephalopathy + amnesia

- -In this young girl bitten by a scorpion, what is the best management? Antivenom after skin sensitivity test

 ✓
- -What is the definition of molecular life?
- Time between brain-stem death and molecular death

- -What is incorrect regarding formpizole?
- Alcohol dehydrogenase inhibitor
- Aldehyde dehydrogenase inhibitor

- -A picture of a collapsed building and a tsunami, which of the following is incorrect about these?
- Number of victims cannot be identified
- open disaster
- closed disaster **V**



- A. Primary rifling marks of a fired bullet 🗸
- B. Primary rifling marks of an unfired bullet
- C. Secondary rifling marks of a fired bullet
- D. Secondary rifling marks of an unfired bullet



-Castor oil?

- a. Prostaglandin
- b. Poison
- e. Ecbolic
- d. Drastic purgative
- e. Contraceptive

-This is an xray of a female who was in a RTA, what is true?

She is between 16 and 18 so she can't drive
She is older than 18 so she can drive

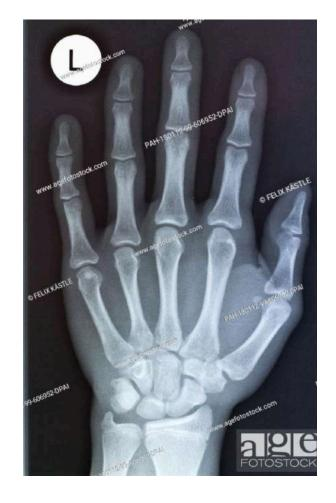

-which of the following is true?

a. A is older than B

b. B is older than A

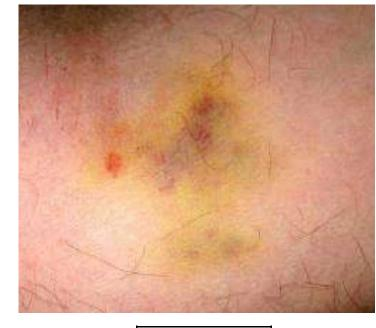

A B

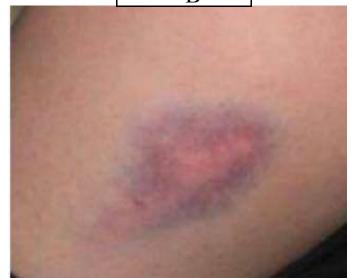

- Picture of two contused wounds on the scalp? Contused wound that stimulate cut wounds

- 4 Pic of different wounds and ask about if there are wound of fall from height

Not the same

nan 4m

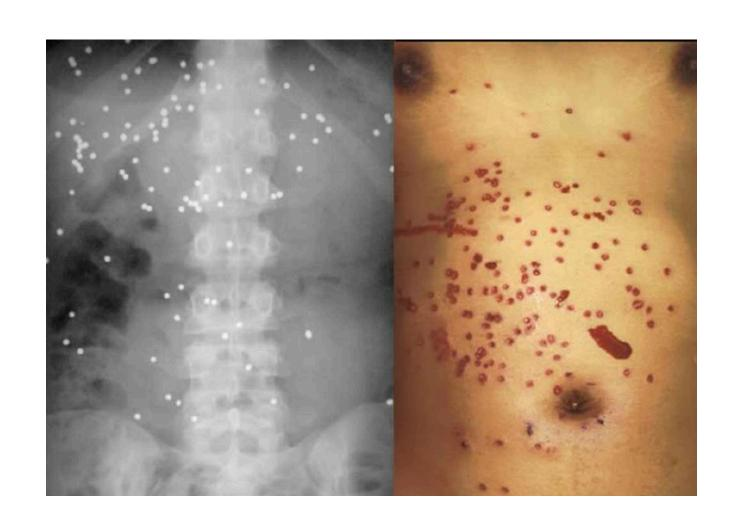

- Pic of CXR with pulmonary edema ask about the poisonous ?? Organophosphorus and opiate

Reactive Dilated pupils is cocaine and amphetamine

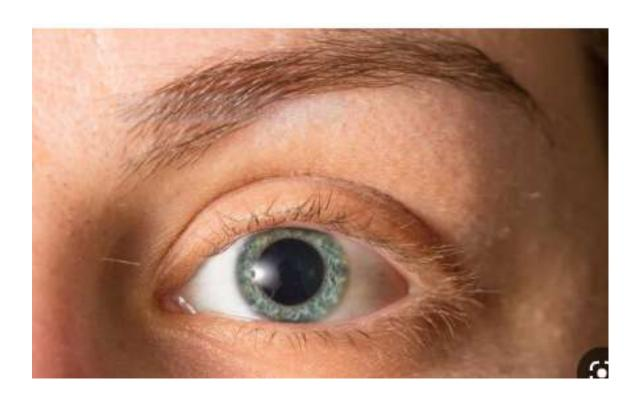

7Nabed Group

Tamara Al-Mahadeen

أسئلة الكتابي

1. wound report

»»»»»»»»

سؤال شهادة الوفاة.2

diabetic obese،chest pain ,echo shows ischemic change,MI کان کاتب بالسؤال

toxin سؤال ال.<mark>3</mark>

Female 25 year take high dose of therapeutic agent, suicidal she has nausea and vomiting, the symptoms has relieved after 24 h, after 36h she go to Hospital, all investigation was normal except in elevatel in liver enzyme

1- name 2 toxin suspected in this cause.

decontamination ، yes or no and why

3- antidote

firearmسؤال .<mark>4</mark>

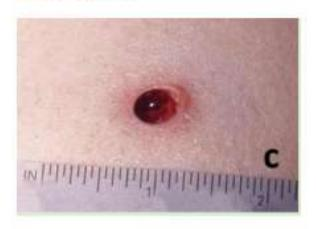

في صوره ثانيه كمان بس مش من السلايد

اول سؤال كان وصف للصوره وهي لشو، وثاني سؤال المسافه مع التبرير

MCOs

1. Type of gas



2

Bridge of contused

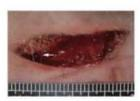

atypical hangingبدو ال .<mark>3</mark>

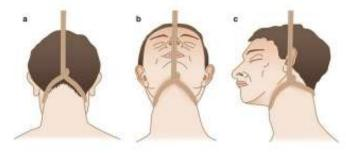

4. triple manoeuver and most common obstruction is the tongue

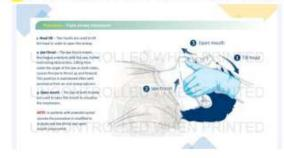

5



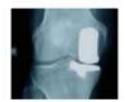

6

23-Suicidal, cut



7

palastaine snake بس کاتب.8

4-This is caused by which type of snake :

Viperidae



3 شروط لل brain stem death

- -deep coma
- on mechanical ventilation due to absence or inadequate respiration.
- -diagnosis of the pathology
- -Rectal temperature must be above 35°C.
- -All the brain stem reflexes must be absent like pupil reflex

10. co, hypothermia, Cyanide, met Hg کان حاط هذول بالسؤال مع الصورة

All of them except met Hg

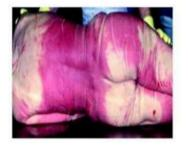

11. which one will be affected» respiratory



التعريف .12

b) Parents History of Abuse and the Cycle of Abuse -1/3 of parents who abuse their child was previously abused by their parents.

13.abortion: expulsion of any conents of the gravid uterus» 28 week

14. early post mortem change

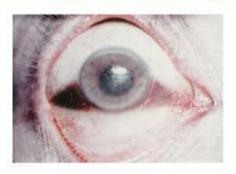

هل ممكن نلاقية بعد الوفاة بشخص ما كان «« ethanol سؤال عن .15 ماخذه

yes, and It can be distinguished from AM

16.Medicines that make wheezing except?

Amphetamine

17.general sign of asphyxia (external)

all except: silver spots

General signs of asphyxia

- External appearance: due to struggle to breath against some resistance.
- · Cyanosis of face, lips & nails.
- Bulging eyes with subconjunctival hemorrhage.
- · Dark blue hypostasis except in red asphyxia.
- . Bloody froth at mouth and nose.
- Protruded tongue, which may be bitten except in hanging with posterior suspension.
- Minute hemorrhages, in the skin above the level of obstruction, especially in the face, eye lids and subconfunctival.

سؤال عن .18

Forced alkaline diuresis



جاب تقريبا زي هاي الصورة وكان حاط عليها خيارات بس مش متذكرة .19 الصيغة

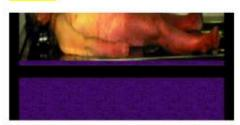

20.most common cause of death from methanol is»» metabolic acidosis

21. Pain or paresthesia away from the site of sting»»

Grade 2

صورة فحم نشط وحاط عليها خيارات 22

Wareed forensic & toxicology exams 7exams 2ND semester

Group C – Wareed Done by: تسنيم الرواشدة الخنازرة

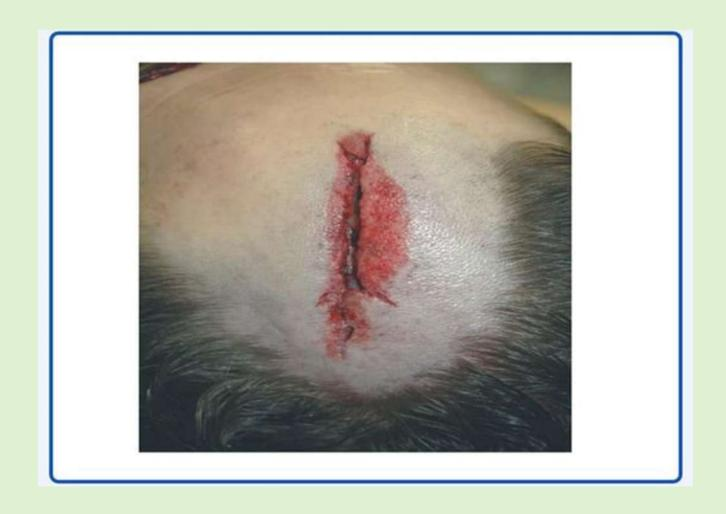

a patient was diagnosed by bladder cancer, he was presented with hematuria and dysuria and stones in the bladder were found, he is on chemotherapy for 6 months, yet he came to the ER with severe dyspnea and cyanosis, died after 2 days.

in arabic, write a death certificate for this patient

السبب المباشر: فشل في وظائف الرئه الحالة المرضية: انتشار ورم سرطاني خبيث الى الرئه المرض الاصلي: ورم سرطاني في المثانه

- *Therapeutic Indications for abortion:Pregnancy diseases,..................... ويده 3 اسباب
- *Inlet vs oulet of firearm injuries write 3 differnces between them
- *Shaken baby syndrome is characterized by :
- *Ligature mark characteristics in strangulation,........
- *Why does Criminal abortion has many complications?
- *True or false: ethanol is used as an antidote for methanol because ethanol inhibits ALD enzyme
- *Disadvantages of visual identification
- *Gut dialysis: repeated doses of AC
- *Change in death definition over years ,yes or no and why?
- *Medicolegal importance of rigor mortis

• describe these pics is the third picture drowning and why?

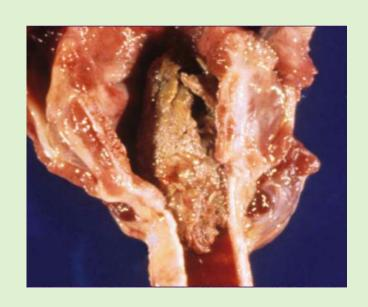

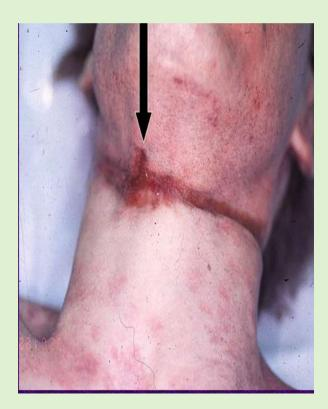

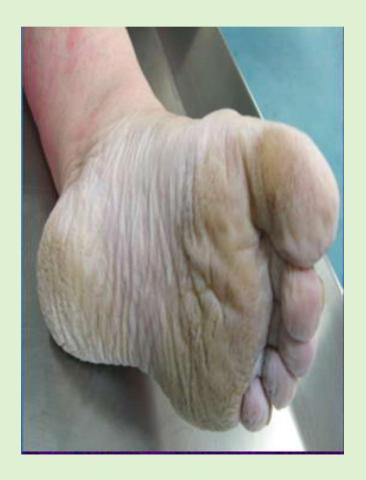

1. Which of the following poisons cause this pattern of hypostasis

A- CO only

B- HCN only

C-HCN+CO

D- CO + HCN + Met-hemoglobin producers

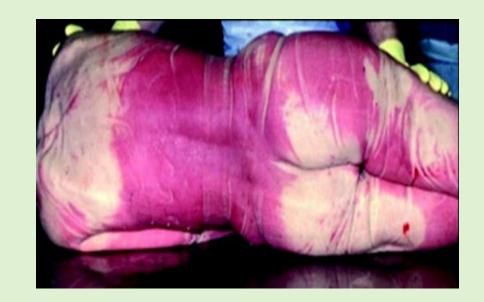

2. This man is bitten by:

A- viper snake

B- elapid snake

c- this effect is vasculotoxic

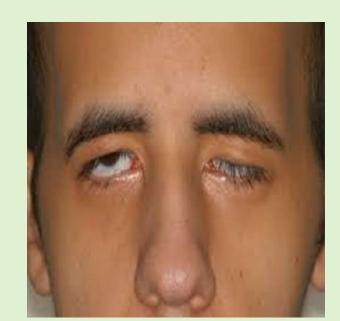

3. Regarding Scorpion antivenom

A-Given in local and systemic manifestations

B- given only in life threatining manifestation

4. gut dialysis is:

A-Repeated doses of activated charcoal

B- same as hemodialysis

C- emesis + gastric lavage

• 5. which of the following is true about methanol

A- ethanol is antidote

B- 4MP is antidote

6. One of the following is true:

A-Pralidoxome is effective when given early

B-parlidoxime is given for carbamates

C- opi causes reversible inhibition of CHE

7. One of the following is true

A- NAC competes with paracetmol in enzymes binding sites

B- NAC is given orally and IV

C-NAC stops the production of Paractemol metabolites

الباقي بس ناسيه صيغة السؤال كامل: Mcq

- -N aceytl cystiene IV and oral
- -One is not Not caused by scorpion sting:
- a)vomiting b)myocarditis c)priapism d)ptosis e) hyperpyrexia

(the doctor) gives a wrong explanation about the picture Example: This wound is from a rifled weapon. and ask you
Do you agree with the type of weapon?
How did you Know?
What range?
تقريبا السؤال بنفس معنى هاذ ,ادرسو الموضوع منيح عليه واجا

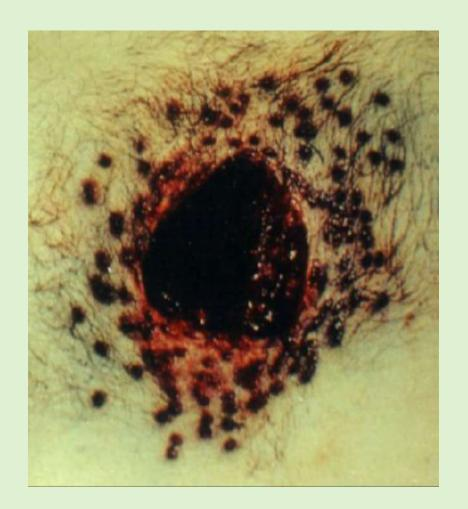

- X RAY of female
- Can she give a consent? And why?

No , Because of presence of growth palate in metacarpals so she is younger than 16 years old

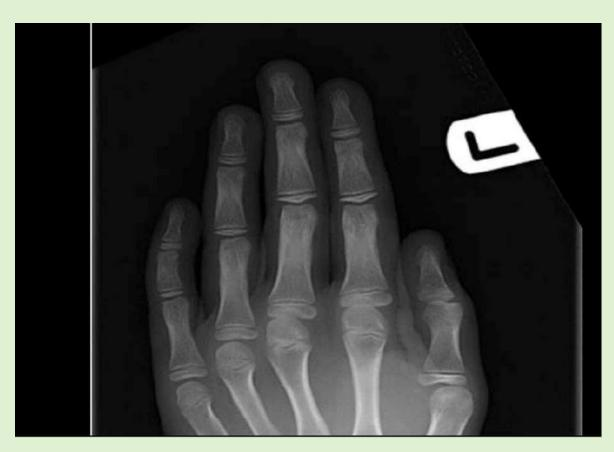

Wareed forensic & toxicology exams 6 exams 2ND semester

Group B – Wareed Done by:
Alaa Alqarawneh

Write a wound report.

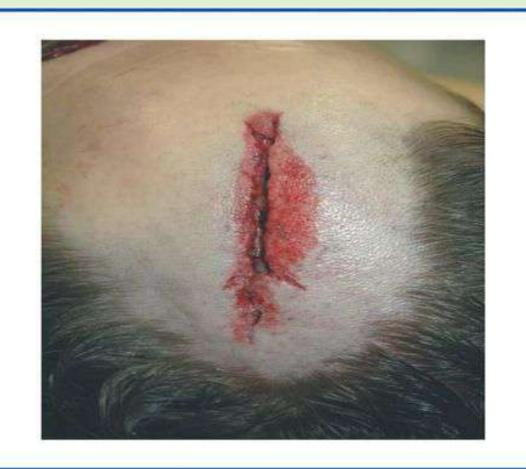

جرح رضي، في فروة الراس، بطول 5سم-. تقريبا

اداة راضة -

متوقع وجود كسور في الجمجمة ، تهتكات-في انسجة الدماغ ، اشتباه ارتجاج ونزيف بالسحايا والمخ

يطلب اشعه عادية للجمجمة واشعة .مقطعية -ورنين مغناطيسي للدماغ

العلاج-:

غیار غرز مضاد حیوی م.ض.ت

ملاحظة **:

يوضع المريض تحت المراقبة ٢٤ ـ ٤٨ ساعه

.Write a death certificate

Female patient who is presented to hospital with heart burn, dyspepsia and epigastric pain ,upper endoscopy showed she had duodenal peptic ulcer ,later on the patient entered in peritonitis and septicemia and deid .

المرض الاصلي: قرحة في المعدة والاثني عشر الحالة المرضية: تسمم في الدم والغشاء البريتوني السبب المباشر للوفاة: هبوط حاد في الدورة الدموية

Can this male have a car license or not? And why?

الصورة ما كانت كثير واضحة كان مكتمل growth plate

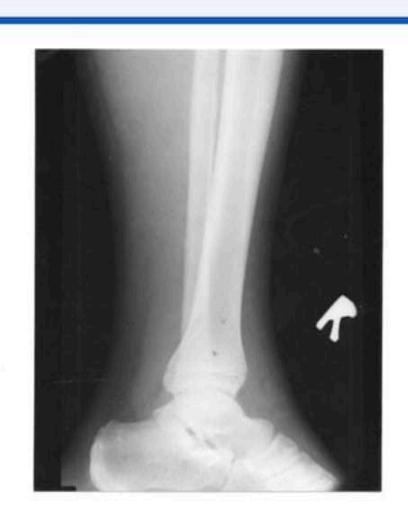

Write three methods of identification can be obtained from this picture.

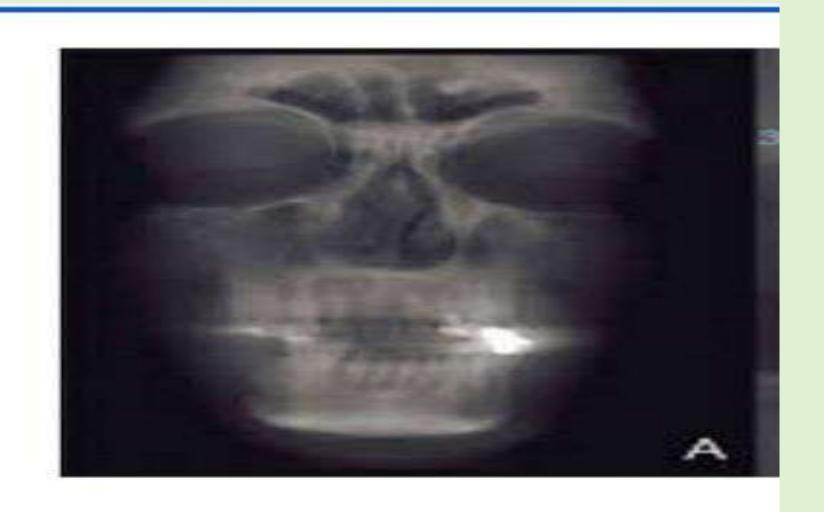

Write 4 differences between Bruises and hypostasis.

Compare between two pictures.

A: proximal

B: distal

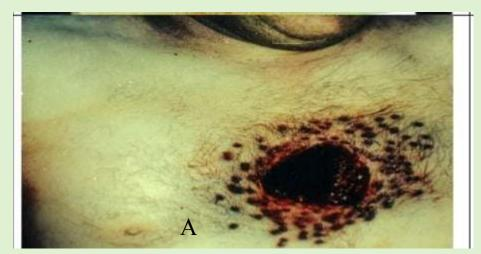

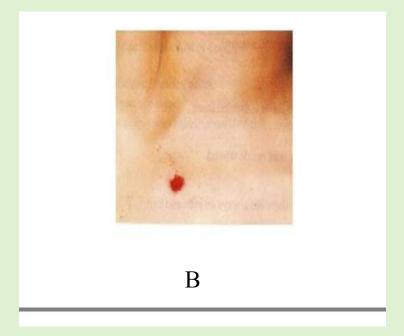

Classify the following according to Gordons :classification

Choking

H₂S

CO

Heart failure

Compare between algor mortis and cadaveric spasm.

Write the type of asphyxia for the following pictures

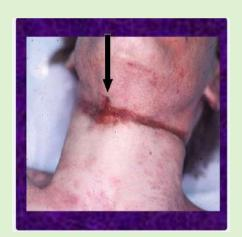

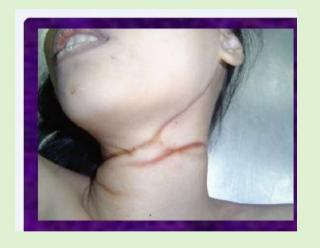



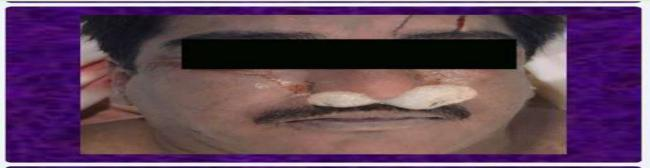

Are these pictures for child abuse or not, and why?

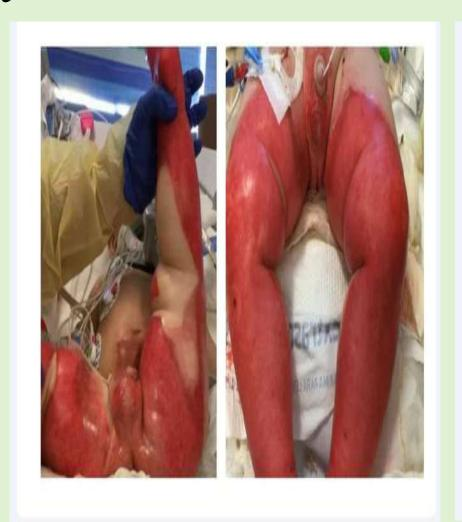

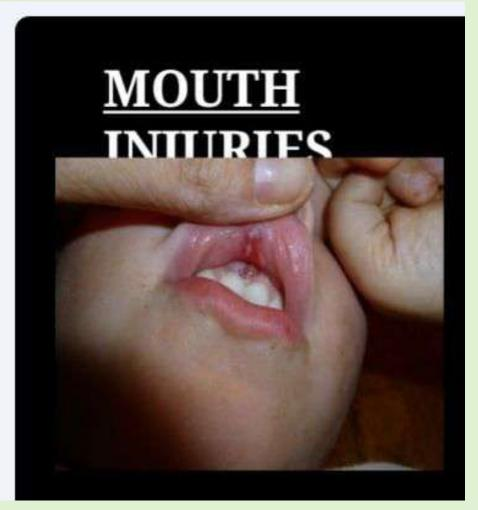

Complete the following sentences:

- 1-Surgical procedures done for abortion,
- 2-Main criteria before assume brain stem death

•••••

- 3-Simple wound doesn't leave
- 4-The amount of blood in external hemorrhage that lead to death is

Toxicology MCQ

1-All of the following leads to hyperthermia except:

Alcohol

2- Most common cause of death in alcohol toxicity is:

Metabolic acidosis

3-Wrong about Non –acetyl- cysteine antidote is:

Given IV and IM

4-This is caused by which type of snake:

Viperidae



5- If a child came to the ER with kerosene poisining, what is true?

Contraindicated to induce emesis since kerosene stimulate aspiration.

6-All of these gases have odor except : Carbon monoxide (odorless gas)

7- regarding this antidote, what is true: Given for parathion toxicity before 48 hrs.

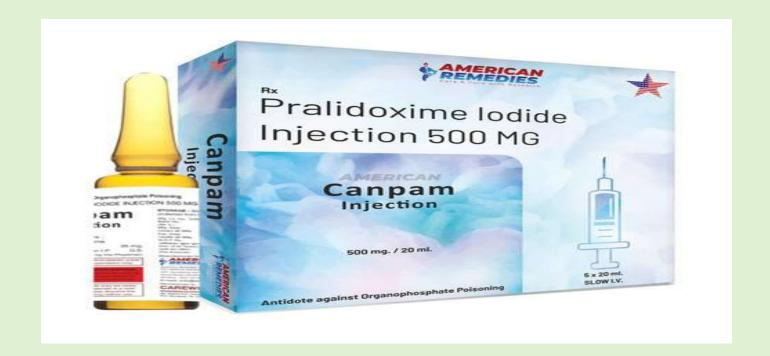

اجانا نفسه بالامتحان بس كان بده الغلط منهم

1.Flumazenil A.Oxalic acid

2. Oximes B. Benzodiazepine

3. Atropine C. Organo Phosphorus

4. Calcium gluconate D. Iron

5.Deferoxamine E.Carbamates

1b 2c 3e 4a 5d

Wareed forensic & toxicology QUIZ

Group B — Wareed Done by: Forat AL-maaitah

5 sessions each one 4 minutes

Write report to this wound جرح رضي ، في فروة الراس ، بطول

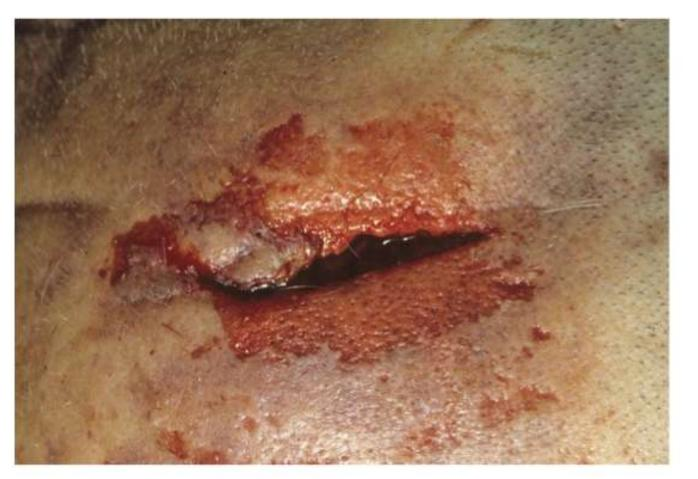

.٣سم تقريبا ، اداة راضة متوقع وجود كسور في الجمجمة ، تهتكات في انسجة الدماغ ، اشتباه ارتجاج ونزيف بالسحايا والمخ يطلب اشعه عادية للجمجمة واشعة مقطعية ورنين مغناطيسى للدماغ العلاج:

> غيار غرز مضاد حيوي م.ض.ت ملاحظة:

يوضع المريض تحت المراقبة ٢٤ ـ ٤٨ ساعه الوقت المتوقع للشفاء ٢١ يوم مالم

Compare

- Open disaster vs closed closed there is a list of name of the deaths and age ... and easy identification ex. plane
- Open difficult identification of the deaths ex. train

Patent vs latent fingerprint.

- 1) Patent prints: visible prints (left because someone's hand had blood, ink, etc. on it.
- 2) Latent Prints: hidden prints that become visible only when fingerprint powder or other special techniques are used. Composed of sweat and body oils.

Complete

**bruises can differentiate betweenand.......

Cut and contused wound الاصح

AM and PM انا کمان حطیت

**hesitation markers is

Multiple self- inflicted incised superficial wounds indecate may be succid case

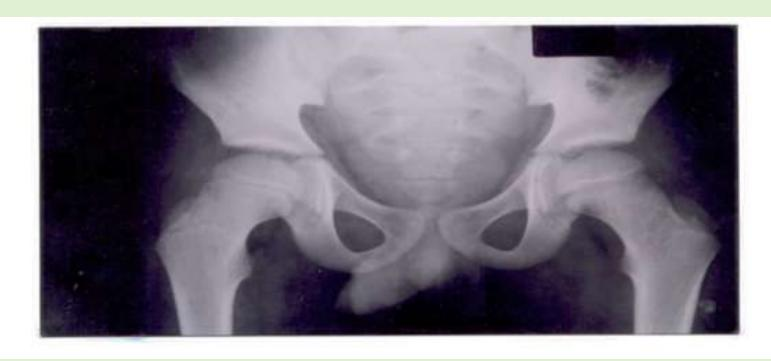

Name all non-union structure and the expected age of union Consider it is male:

- 1) head of femur 18
- 2) acetabulum y shape 15
- 3) Greater trochanter 17
- 4) Iliac crest 23

Name the picture and mention the indication



برضو کان Salt and water مکان مکتوب بالصورة مکان معتوب بالصورة not use for emsis

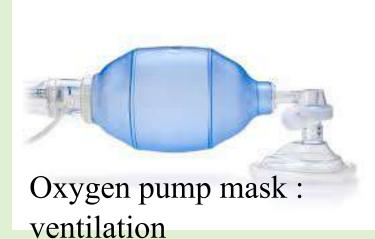



Orogastric tube بالصورة بالصورة عرفه gastric lavage. عرفه واذكر مثال

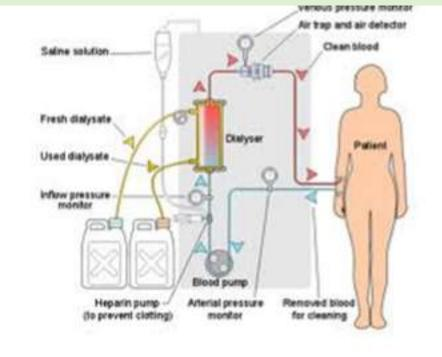

Hemodialysis

Indications: drugs that have the following criteria:

Low molecular weight.

Small volume of distribution.

Low degree of protein-binding.

High water solubility.

تعریفه و مثال صح

Match

1.Flumazenil A.Oxalic acid

2. Oximes B. Benzodiazepine

3. Atropine C. Organo Phosphorus

4. Calcium gluconate D. Iron

5.Deferoxamine E.Carbamates

1b 2c 3e 4a 5d

Choose

The toxic dose of acetaminophen in children is (lesser than ,greater than ,the same as) adult You will give antidote to organophosphate poisoning patient untill (pupils dilated ,dryness of lung secretion, all the symptoms reveal)

Wareed forensic & toxicology exams 5 exams

Group A – Wareed

Collected by: Sulaf maaitah

Written by: Mustafa Al-Fawwaz

Station 1 : اتقرير طبي أولي عن صورة فيها سحجات وكدمات!

الاجابة يجب ان تتضمن التالي - يجب ذكر نوع الجرح والعدد والابعاد والمكان -الاداة المستخدمة - الاصابات المشتبه بها او المصاحبة لها - الفحوصات المطلوية - العلاج - الوقت المتوقع للشفاء

Station 2:

An obese woman who had a successful gastric sleeve surgery complained of shortness of breath on the next day, then she died. She's a known DM patient.

write a Death certificate:

```
المرض الاصلى: السمنة الحالة المرضية: حذوه في الرئة السبب المباشر للوفاة: فشيل في وظائف الرئة
```

Write the Medicolegal importance of diatoms??

- 1- Sure signs of drowning,
- 2- Could still be identified in putrefied bodies,
- 3- Could give an evidence of the site of drowning (fresh or salt water species).

MLI of Nail Examination: mention 5:

- Intrauterine age: at 8th month the nails reach the tip of the fingers, at 9th they become above the tip of the fingers
- Sex: from length and shape
- Social status and occupation: from care and dying
- •Blood under nails: for identification of the assailant
- Color of the nail: indicate the cause of death e.g. blue in cyanosis, pale in hemorrhage, red in red asphyxia
- Toxicity: drugs could be detected in nails.
- Chronic arsenic toxicity: Mee's line.

1) What's the type of the weapon??

Rifled

2) it was a pic of firearm injury and you should determine the

distance of firing?

The answer: short distance

*****الصورة تقريبية



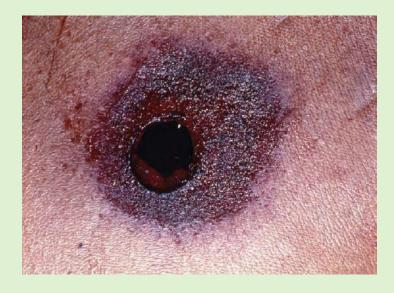

What's the medicolegal importance of this?

X RAY of female Can she give a consent? And why?

No, Because of presence of growth palate in metacarpals so she is younger than 16 years old

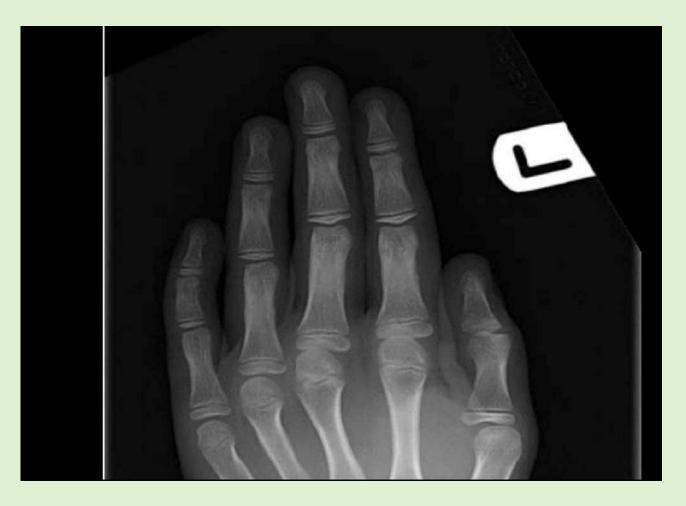

Wareed forensic & toxicology exams 4 exams

Group A – Wareed Done by: Rama Murad, Noon Abdullah, Enas Aldaher, Mohammad Amayreh

Wound report:

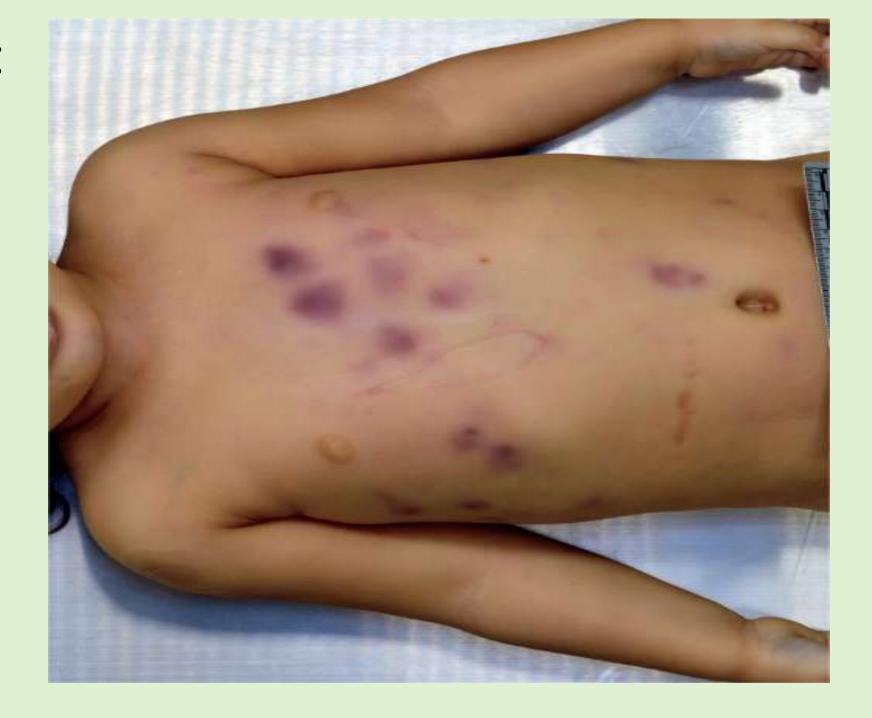

Death certificate

•An old farmer went to the hospital complaining from dysuria, hematuria etc. An Xray showed he has renal stones. Further CT investigations were positive for bladder cancer. After 6 months of chemotherapy, the patient became dyspneic &cyanotic and died.

صيغة السؤال جثة شخص متوفي الها هاي الصور واهل المتوفي يزعموا انه هاي الجثة لابنهم وعمره فوق 23 ,هل هذا الادعاء صحيح ام لا مع التفسير ؟

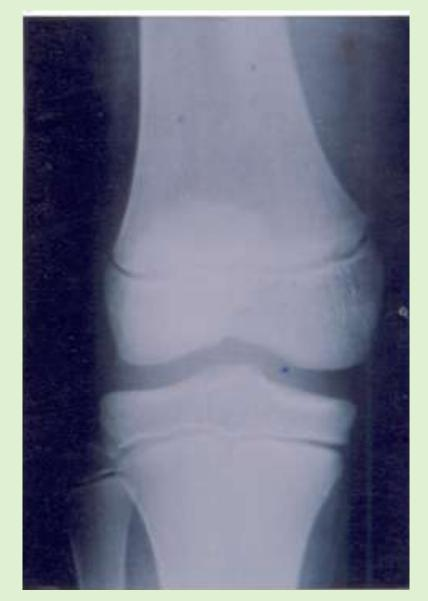

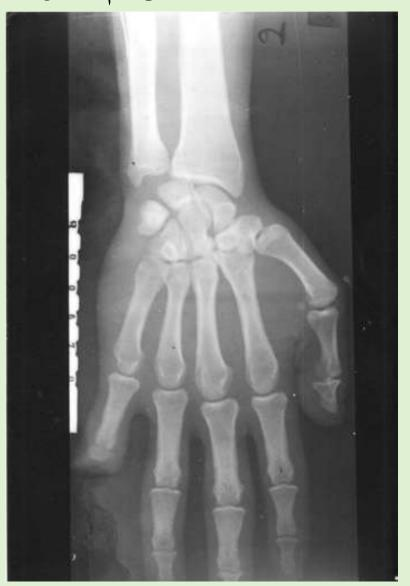

1- Mention the type of each bullet

2- The wound in **picture c** is related to which type of these bullets?





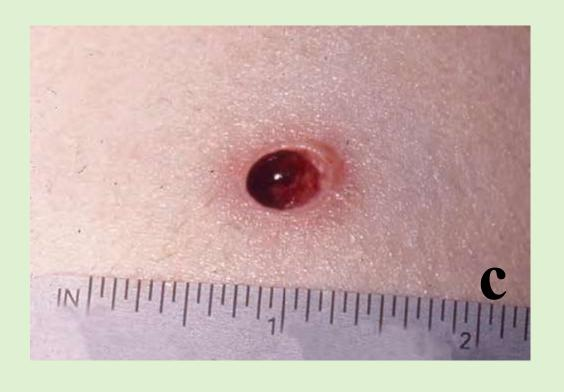

Describe these pictures and mention causes of death in first two of them?

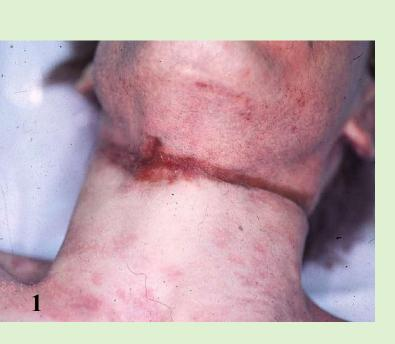

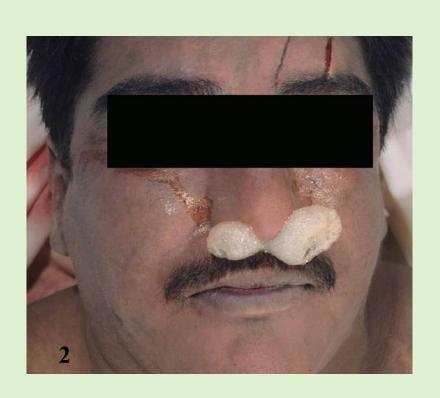



قريب لهاي

- 1- Definition of cycle of abuse?
- 2- Shaken baby syndrome characterized by (3 points)?
- 3- Can the burns in these pictures caused by child abuse or not and why?

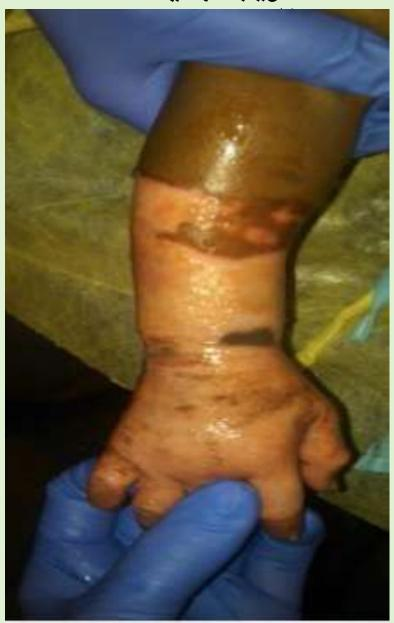

Fill the blanks:

Characters of typical ligature mark in hanging)....,.....

Abortifacient pills: followed, some 36 to 48 hours later, byto induce abortion withinof pregnancy.

How determine age of abrasions?

Medicolegal importance of hypostasis?

MCQs (Toxicology) T) Which is wrong?

Benzodiazepine antidote is naloxone

2) Which is wrong?

Scorpion sting>>>vasculopathy

3) N-acetylcystine?

Best given in the first 8 hours of ingestion of paracetamol

MCQs (Taxicology) ted to kerosene poisoning?

7) child ingested large amount of powder washing product, what is the best initial step?

(the options related to ways of decontamination and one of them was all of the above and I think it was the correct answer)

8) when to take antivenom of snake bite and scorpion venom?

if No local & no systemic manifestations >>> (Nothing, just observation)

9) Methanol toxicity?

Antidote is ethanol

Wareed forensic & toxicology exams 3 exams

Group B – wareed Done by: Ebaa Al khattab

Rupture of uterus Traumatic rupture of uterus (in due to obstructed criminal abortion) labour of -The site -The site of rupture is in the rupture is usually in the fundus. lower segment. -It is longitudinal -It is transverse and taking the shape of instrument.

What is the difference between

Rupture of uterus due to obstructed labour and Traumatic rupture of uterus (in criminal abortion)

Hanging ligature mark

- Typical Ligature mark:
- Not running around full circumference of neck (incomplete.)
- The mark rises to a peak pointing to this junction (node)
- • High: is situated above the thyroid cartilage
- oblique
- • The pattern of the ligature:
- Is imprinted on the neck as a pressure abrasion.

Unsure sign or drowning

- Signs of immersion
- These are found in any body found dead in water (whatever the cause of death).
- Coolness of the body.
- Goose-skin the skin is wrinkled.
- Washerwoman-skin: the skin is sodden.
- Peeling of the epidermis in the form of gloves and stockings.
- Hypostasis

Write 4 soft tissue prints in skull

- Iris print.
- • Ear print.
- Lip prints. Frontal sinus, palatal rugea And others

X-ray of shoulder joint showing non union of head of humarus

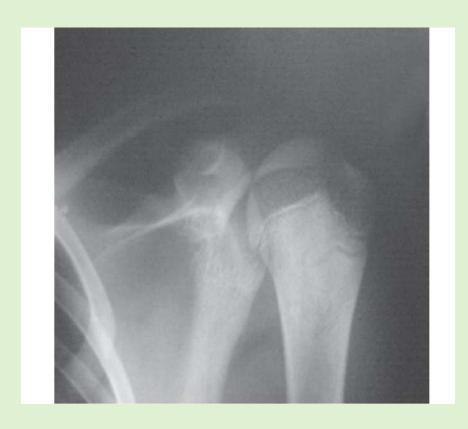

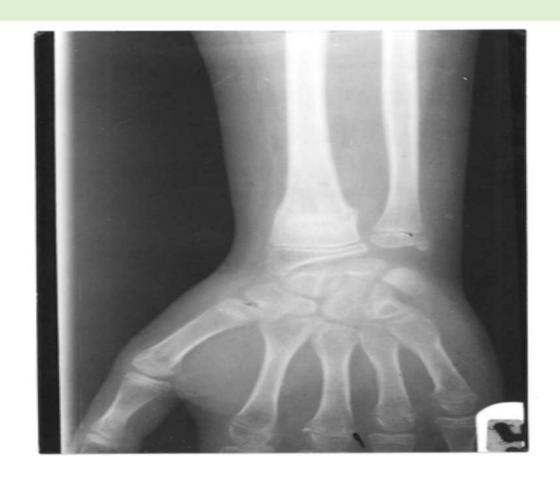

X-ray of forearm and wrist showing that the age is below 18 due to nonunion of the distal ends of metacarpals

CAUSES OF IMPOTENCE:

- •1- Physiological: before puberty:
- •2- Psychological: Is the commonest
- •3. Pathological: various causes can cause it as local congenital anomalies or general diseases as diabetes.

Describe the burn

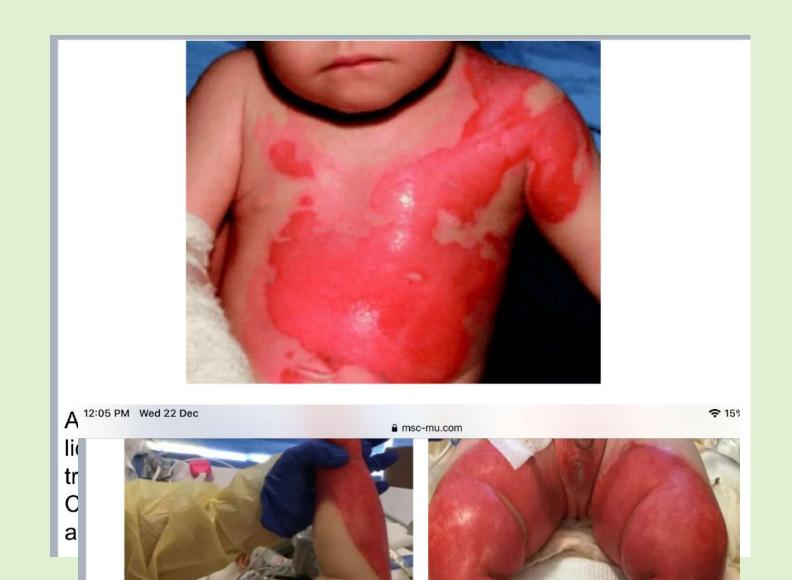

It is child abuse or not and why?

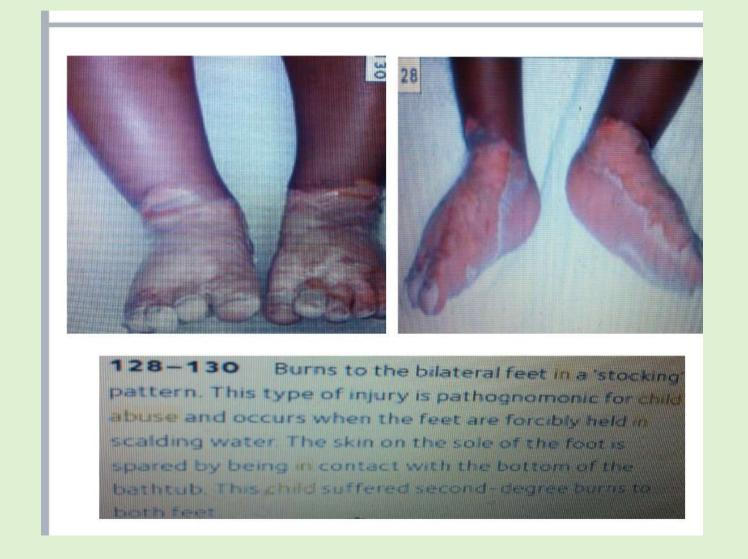

Medicolegal importance of abrasions

- Medicolegal importance of abrasions:
- 1.It may be the only evidence of a crime or violence i.e. signs of resistance.
- 2.Its site may indicate the type of the crime. e.g.
- smothering, throttling, strangulation, rape.
- 3. It can give an idea about the instrument used from its shape e.g. fingernails, radiator of a motor car, rope mark.
- 4. Differentiate incised and contused wounds, inlet and exit of firearm, hypostasis and contusion.
- 5. The <u>age</u> of abrasion gives an idea about the date of the crime.
- •• 2 days: soft scab.

Corrosive decontamination:

Coating by egg and milk

Cadaveric Spasm



Rigor

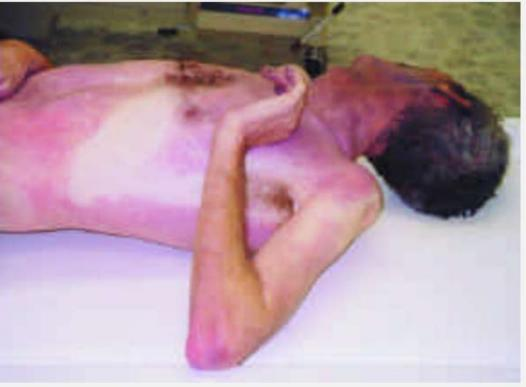

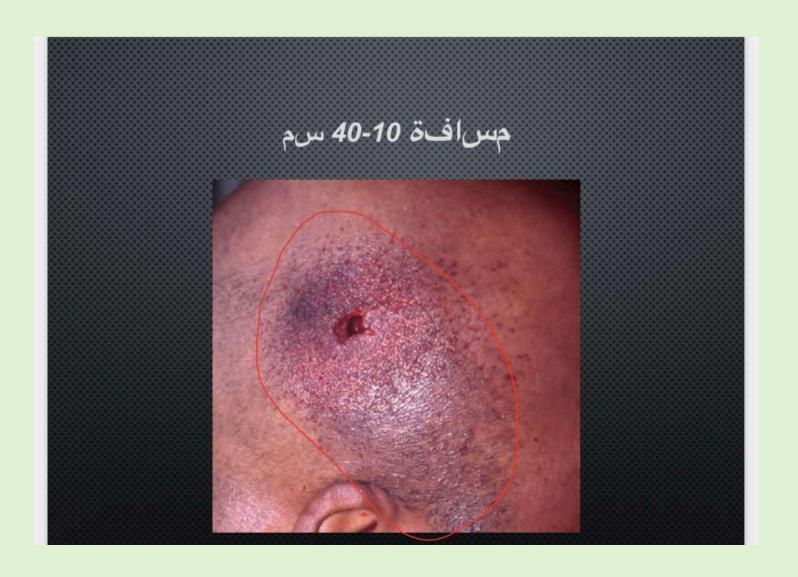

Shotgun

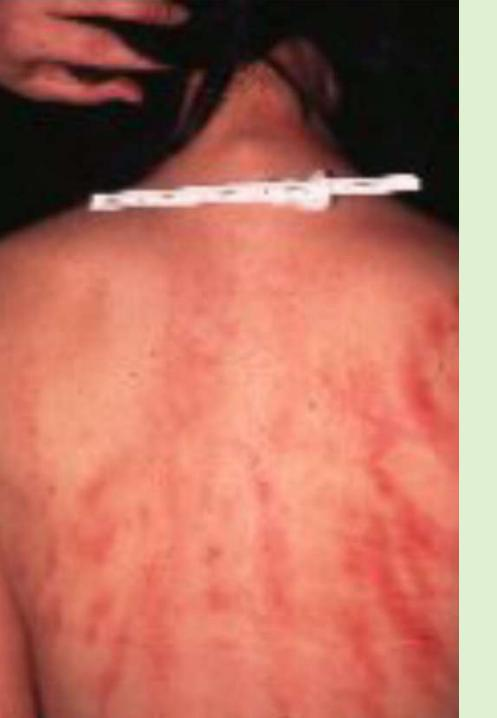

اكتب باللغة العربية تقرير

DECONTAMINATION METHODS?

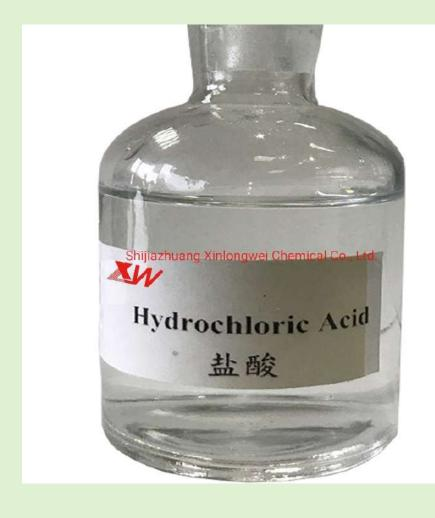

DECONTAMINATION METHODS?



- Write 2drugs affect the liver
- What is the meaning of "STAT" in toxins history
- Drug affect the eyes
- Glasgow coma scale is Eye opening .. Motor response.. Verbal response
- Contraindication of gastric lavage:
- <u>Ethanol is antidote of methanol by</u> decrease the conversion of methanol into the more toxic format and alcohol dehydrogenase inhibitor

- Antivenum of snacks bites The available in Jordan is a polyvalent one and if No local & no systemic manifestations (dry bite or nonvenomous snake (Nothing, just observation)
- In paracetamol poisoning Most effective when initiated within 8 hr of ingestion
- In co poisoning .. Hyperbaric oxygen (100% oxygen at 3 atmosphere pressure) will reduce the half life of COHb to 23 minutes. It may also prevent the neurological sequel. It is indicated in:
- (Pregnancy, Coma, Myocardial ischemia or arrhythmia)(not all cases)

Wareed forensic & toxicology exams 2 exams

Group c — wareed Done by: Moath Daher, Nasser Assem, Basil Hussam & Tariq Abu Alnadi

Station 1 Write a report in Arabic about this wound

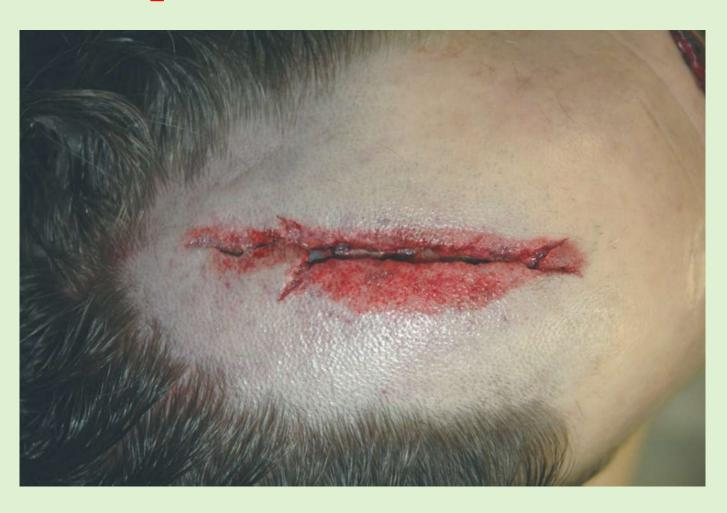

Station 2:

- Q1) Write a death certificate in Arabic
- (An old farmer went to the hospital complaining from hip pain, hematuria etc. An Xray showed he has renal stones. Further CT investigations were +ve for bladder cancer. A few days later, the patient became dyspneic (among other Sx) and died

• Q2) Mention 2 differences between cadaveric spasms and rigor mortis

What age is this female? How did u know? Can she give consent?

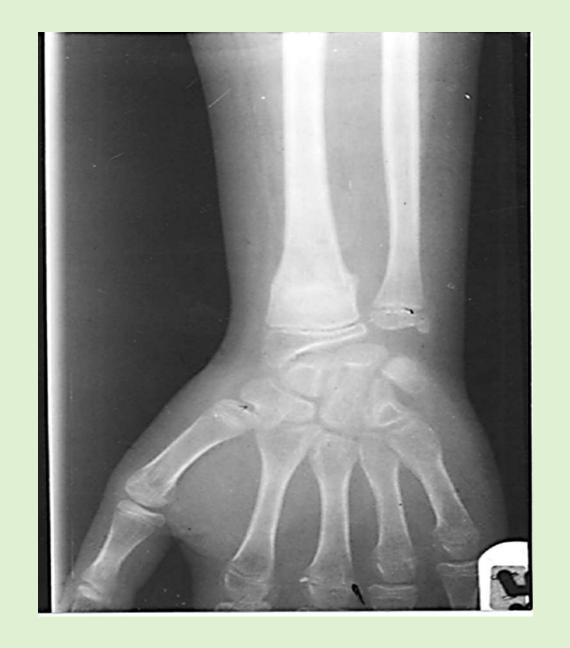

(the doctor) gives a wrong explanation about the picture Example: This wound is from a rifled weapon.

and ask you

Do you agree with the type of weapon?

How did you Know?

What range?

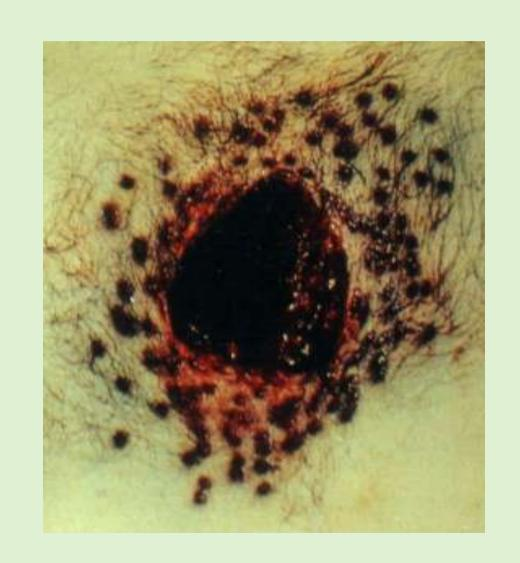

describe these pics is the third picture drowning and why?

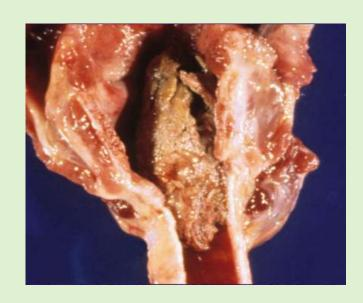

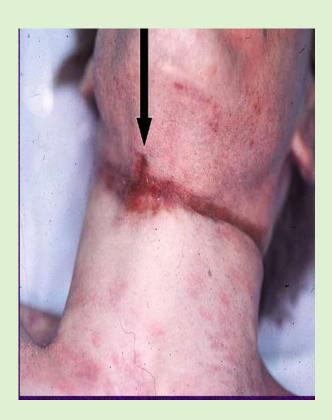

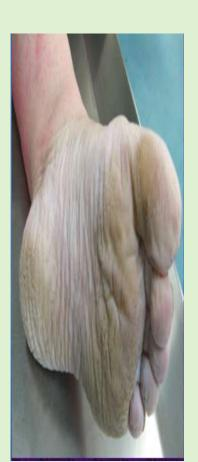

Station 6 Fill the blank

Abortifacient pills: followed, some 36 to 48 hours later, by abortion withinof pregnancy.	to induce
Characteristics of hanging (ligature mark),	
Shaken baby syndrome characterized by,,	
Most common type of hymen is	

- 1) Why is criminal abortion dangerous?
- 2) What are the disadvantages of visual identification
- 3)True or False, and explain why
 Heart failure is an indication for criminal abortion
 Annular ligament has medicolegal importance

MCQ

3 stations 9 questions e:

A-Pralidoxome is effective when given early

- B-parlidoxime is given for carbamates
- C- opi causes reversible inhibition of CHE

2. One of the following is true

A- NAC competes with paracetmol in enzymes binding sites

B- NAC is given orally and IV

C-NAC stops the production of Paractemol metabolites

• 3. which of the following is true about methanol

A- ethanol is antidote

B-4MP is antidote

C- main toxic effects are mediated via metabolites

D- all of the above

4. Regarding Scorpion antivenom

A-Given in local and systemic manifestations

B- given only in life threatining manifestation

5. This man is bitten by:

A- viper snake

B- elapid snake

c- this effect is vasculotoxic

6. gut dialysis is:

A-Repeated doses of activated charcoal

B- same as hemodialysis

C- emesis + gastric lavage

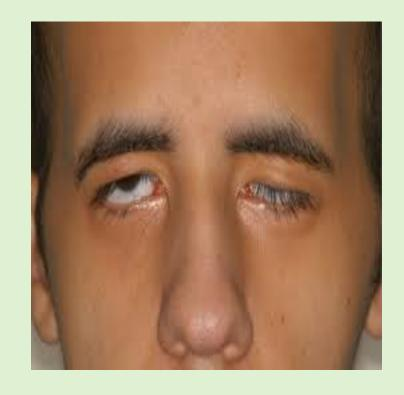

7. What GI decontamination is done following ingestion of this substance:

A- gastric lavage only

B- emesis + gastric lavage

C-AC



8. Which of the following poisons cause this pattern of

hypostasis

A- CO only

B- HCN only

C-HCN+CO

D- CO + HCN + Met-hemoglobin producers



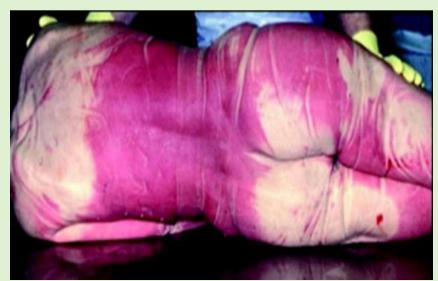

9. Coma cocktail consists of:

A- Naloxone-Dextrose-thiamine

B- Naltrexone- dextrose- thiamine

Wareed forensic & toxicology exams

Group one - wareed

Done by: Walid Azayzeh, Salah Saed, Yoused Tarawneh and Laith Najada

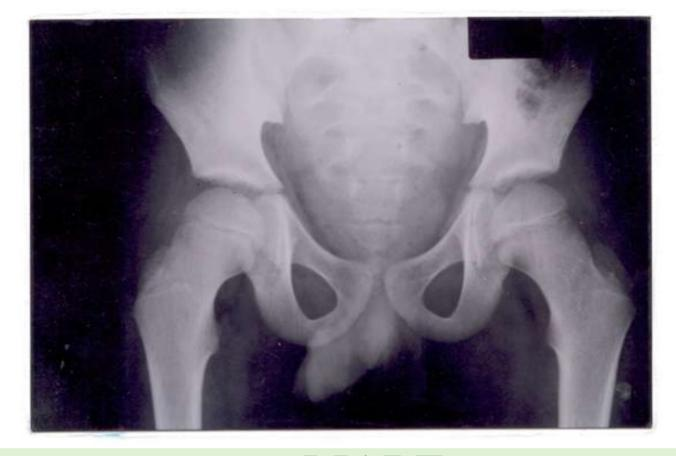

Picture A MALE

Who is older? And why?

Which type of court?

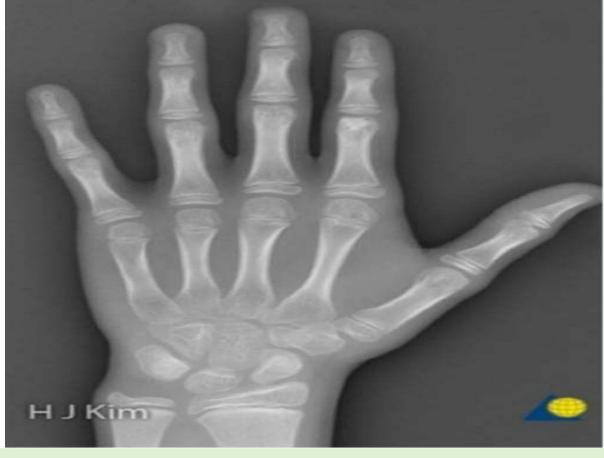

Picture B FEMALE

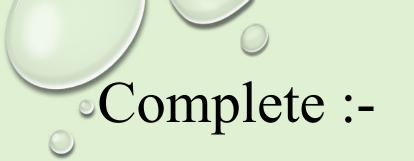

- 2) Medical classification of wound/.....
- 3) MEDICOLEGAL IMPORTANCE OF HYMEN

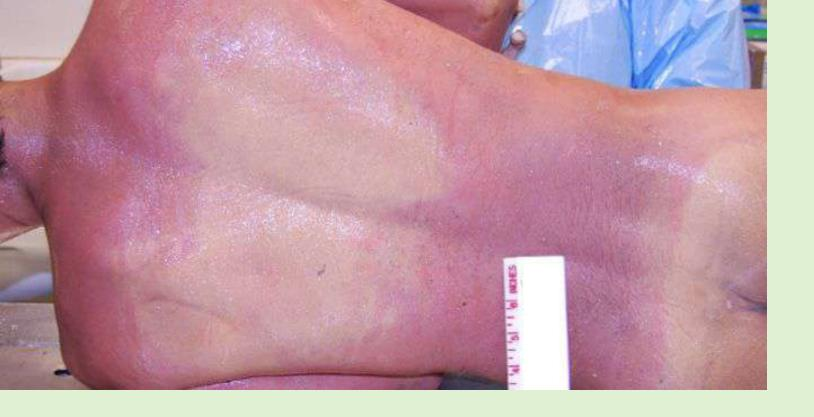

Name of this picture?

Importance?

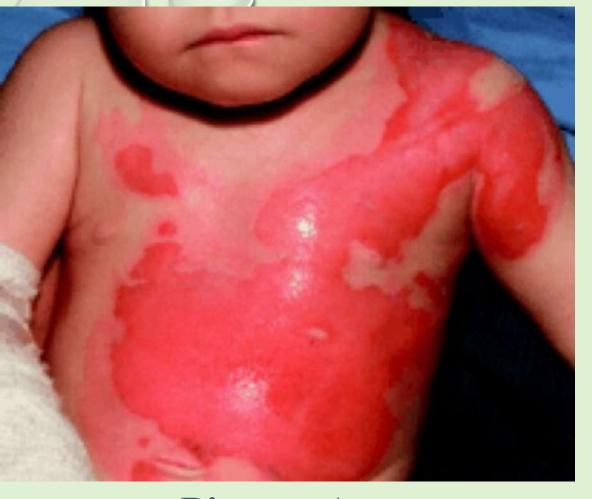

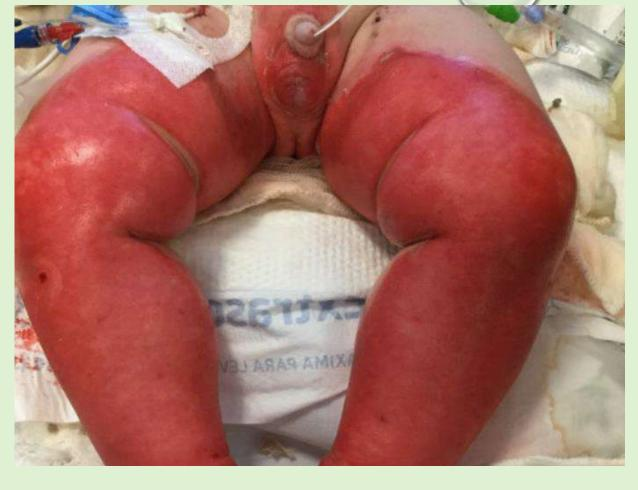

Picture A Picture B

Which type of picture is child abuse? And why?

•A 33 year old pregnant women, was admitted to the hospital due to uterine bleeding with history of hemophilia and 4 month of pregnancy, her blood pressure was 90/60 with dilation of cervical os. They give her multiple blood transfusion but they fail to save her life.

•Write a death certificate



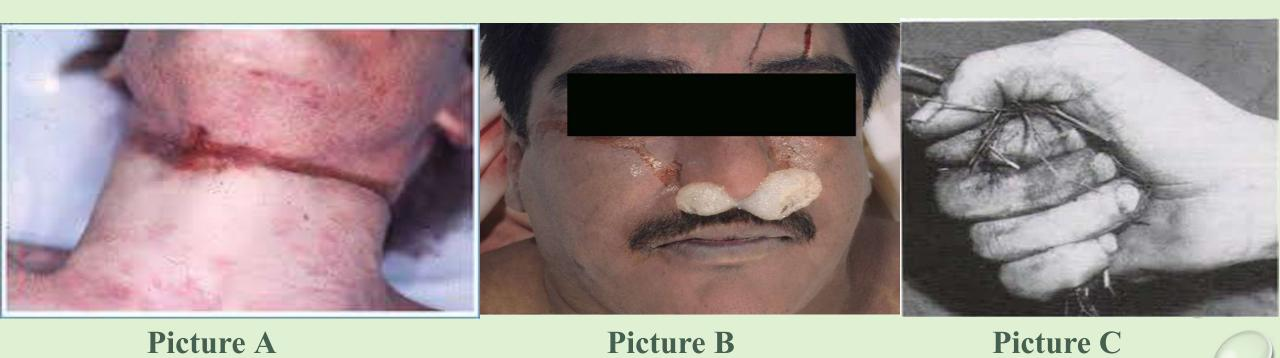

Q2) Name of these pictures?



تقريبا شبه هاي الصورة

Write a Report in ARABIC

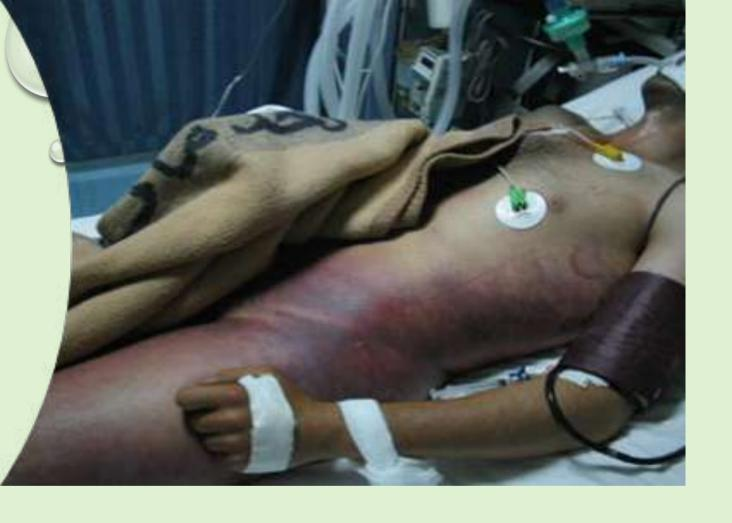

هذا السؤال كان اجابته VIPERIDAE , CAUSING VASCULITIS

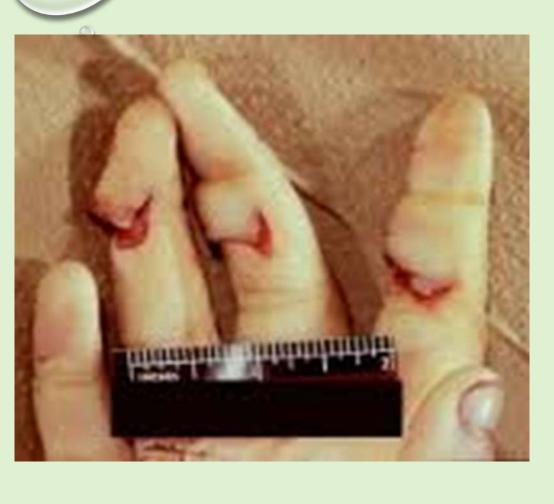

What is the type of this wound?

a- Fabricated wound

b- Defensive wound

c- Self-inflicted wound

d- Firearm wound



Hypothermia can occur in which of the following?

- a- Aspirin
- **b- Ethanol**
- **c- Atropine**
- d- Amphetamine
- e- cocaine

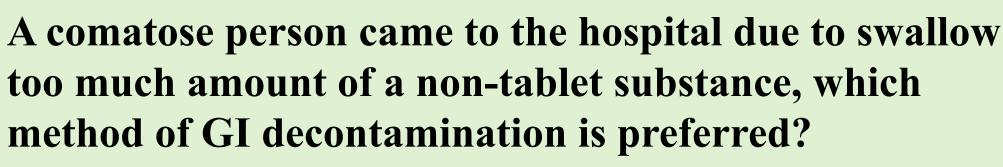

- a- Emesis only
- b- Emesis and gastric lavage
- c- Emesis, gastric lavage, and activated charcoal
- d- Activated charcoal only
- e- All the answers are false



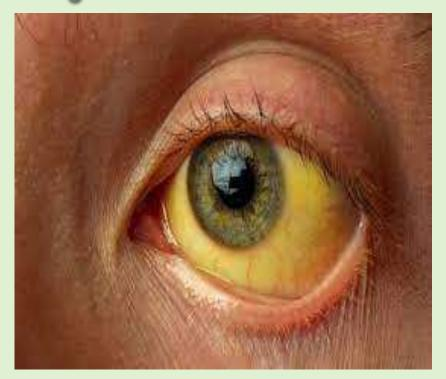

A patient came to the hospital with yellowish discoloration of the sclera after he swallowed 10g of paracetamol, what is the time interval of the patient stage?

a- 0.5 to 24h

b- 24 to 48h

c- 72 to 96h

d- 4 days to 2 weeks



Antidote to scorpion sting is given to?

- a- Anyone came to hospital after the sting
- **b-Clinical overt cases**
- c- Female only
- d- Child only
- e- Not given at all

Serotonin forensic & toxicology exams 6 exams

Group A serotonin

Done by: Hashem Al-Tarawneh And Noor Al_Huda
Al Karaki

Station One:

1-Write Death Certificate For, IN ARABIC:

5 month age female neonate was presented with cyanosis and abrasions, bruises around her mouth and the interior surface of lips and buccal mucosa and frenulum rupture:

لا تُكتب شهادة الوفاة و يجب عرض الحالة على قسم الطب الشرعي لاشتباه-حدوث سوء معاملة للطفلة نظرا لوجود كدمات و سحجات حول و داخل الفم و Frenulum قطع في نسيج

Which Is a pathognomonic /sure sign of Child Abuse / unexplained soft tissue injury

2-Mention NAC mechanisms:

- 1-It increases the synthesis of glutathione.
- 2- Increases other route of metabolism of acetaminophen and reducing the amount of NAPQI formed. Create other way to eliminate NAPQI as urine and sweat
- 3- Glutathione substitute: The sulfur group of NAC can also bind and detoxify NAPQI

Station TWO:

1- Mention 4 Differential Diagnosis of CO

Toxicity:

- 1-Influenza
- **2Foor Poisoning**
- 3-MI

2-Write a Primary Report For this Wound:

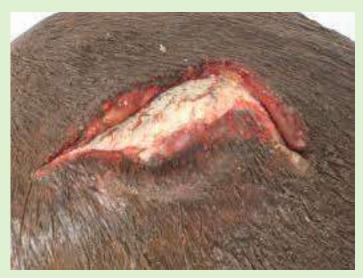

مش نفس الجرح , موقعه كان على الصدر , و لكن نفس الشكل

نوع الجرح: قطعي متهتم, كان على الصدر, عدد واحد, نحتاج الى مسطرة لقياس بعد كل ضلع (غير منتظم)

اداة صلبة راضة لها طرف حاد

قد يكون هناك كسور في الضلوع, تهتك في الانسجة . و نزيف

. يلزمنا جراحة استكشافية و صورة اشعة عادية مضاد حيوي, كمادات, مطعوم كزاز اقل من 20 يوم ما لم يترك مضاعفات

Station THREE: Who Is Older And WHY?!

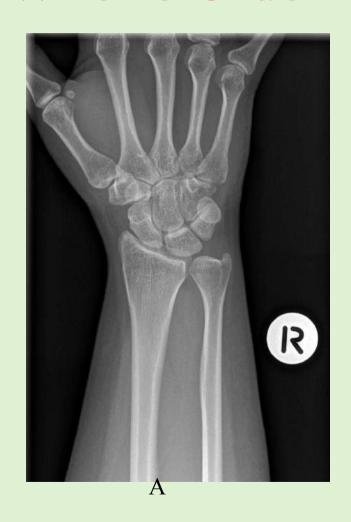

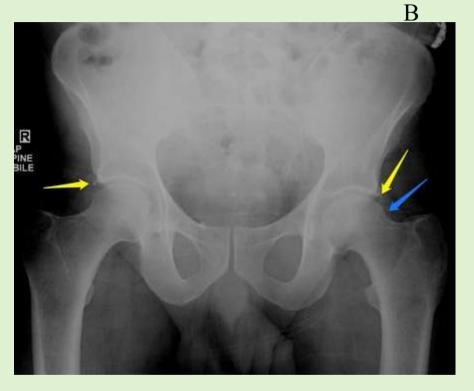

The one with the wrist as he has his metacarpal growth plates fused(above 18) and wrist grow plates also fused(above 20)

while in the pelvis picture the patient is under 15 as the acetabula(three bone) growth plate is not fused yet.

Station FOUR

Is this case Homicidal OR suicidal AND WHY!? What is the name of this case?

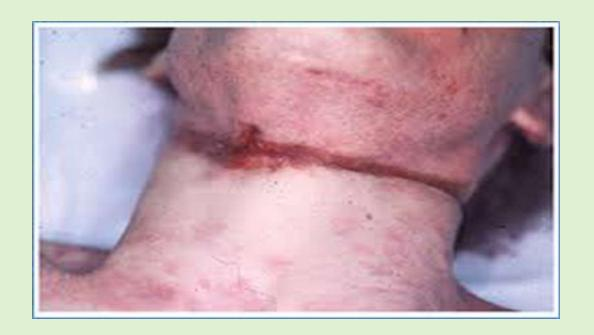

HOMICIDAL,

Due To the pattern of the ligature, Horizontal, Symmetrical and Transverse, With Sign of resistance at lower neck

It is called: Ligature Mark

DESCRIBE Station FIVE

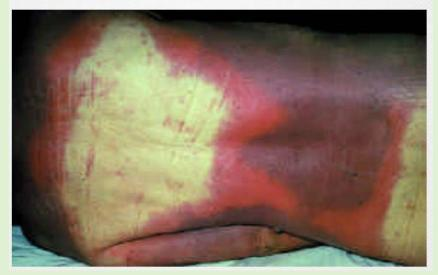

A

Hypostasis, Sure Sign of Death It is a blood intravasated due to stop of circulation, Bluish discoloration at dependence area and absence at pressure area (scapular area).

Give an evidence of death position, Time passed after death, cause of death. It appears after 2 hours and fix after 6-8 hours

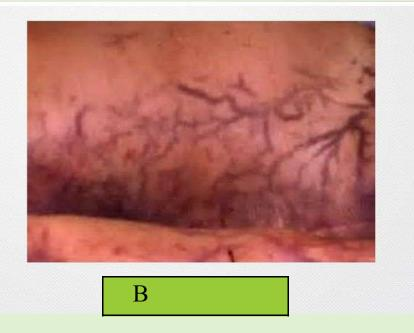

Marbling sign / Arborization-Sure sign of death,

Appears after 4 days (summer) / One week (winter) after death.

Due to Greenish discoloration of vessel.

Putrefaction Sign

Inlet of HVB (piece of skin)

- A piece of skin showing:
 - Loss of substance
 - Surrounded by burning
- Distance: near range firing
- Causes of death:
 - Acute massive hemorrhage
 - Shock
 - Injuries specific to the site

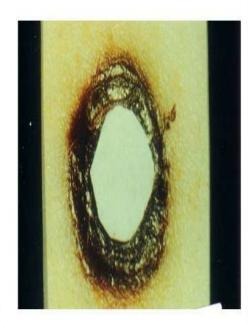

Station SIX

Plain X-ray of the skull

- Lateral view showing multiple radio-opaque shadows of retained shots (pellets)
- Distance: (cannot be determined from X-ray)
- Causes of death:
 - Severe acute hemorrhage
 - Shock
 - Brain laceration

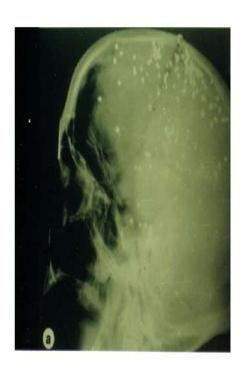

Station SEVEN

Chose ONE ANSWER!

1-A patient presented to the ER with Organic phosphate, Blood pressure 40/70, RR:30, in general Unstable vital sign! (what is the first line (treatment

A-Gastric Lavage B – ABC C-Atropine D-Oximes E-Atropine and Oximes

ANSWER: B

2-All are contraindicated to have gastric lavage except:

A-Hyperthermia B- foreign body ingestion C- coma D-Convulsion E-Corrosive

ANSWER: A

Station EIGHT

1-Same To Child Sexual Abuse (
Recent Sodomy) at the end of lecture (I can't add it here, it isn't approved) The Question Was Describe the picture :

Child with Recent Sodomy act ,red constricted anal orifice surrounded by edema , superficial (not complete Sodomy)

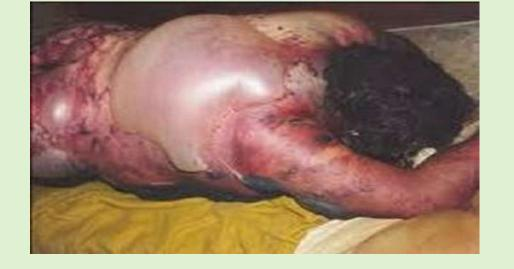

Describe:

Sure Sign if death, after 4
Days Summer / One Week
Winter: The gases
accumulate under the skin
putrefactive bullae.

Station NINE

- 1-Complete the Sentences:
- 1- Clinical Classification of Wound?

Blunt And Sharp

2-First Neurological manifestation of COBRA?

Paralysis

3-Two Ocular Manifestations of Methanol Toxicity?

Loss Of visual acuity ,Irreversible blindness and Nystagmus

- 4-Chronic Neurological complications of alcohol Toxicity?
- * Pachymeningitis hemorrhagica (chronic subdural hematoma).
- * Wernicke-Korsakoff syndrome.
- * Bilateral and symmetrical visual impairment

2-Descripe

The Case Shows Cadaveric spasm, which is contraction of certain group of voluntary muscle in case of sever neurological stimulation at time of death, it is replaced by rigor mortis



Station TEN

1-A child was stung by a scorpion and an incision with mouth evacuation was done by his father, he presented to the ER room with a fever (40c):

1- Mention 4 important investigations to do:

CBC, Serum electrolytes, ABG, Serum enzymes, muscle enzymes

2-Mention the expected cardiac manifestations: Tachyarrhythmia's & hypertension.

Heart failure, hypotension, and circulatory collapse.

Cardiomyopathy & toxic myocarditis.

ECG changes: Depressed S-T segment & inverted T-wave (injury pattern).

2-Hyperbaric O2, it is used in all CO toxicity cases? And WHY!?

No ,We use it in Serious cases : pregnancy , Coma , Neurological symptoms , Heart Ischemia and arrhythmia So Usually we resort to putting the patient in the air and giving him 100% oxygen, and he/she will be stable once the carboxy-Hb less than 15%

Group B serotonin

Done by: Mahmoud Otoom & Ekram Jaafreh

write 3 toxins with odor and write treatement for one of them Cyanide
Organo phosphorus oximes + atropine
alchohol

2. Mechanism of NAC action

I-It increases the synthesis of glutathione.

II- Increases other route of metabolism of acetaminophen and reducing the amount of NAPQI formed. Create other way to eliminate nabqi as urine and sweat

III- Glutathion substitute: The sulfur group of NAC can also bind and detoxify NAPOI

3. Picture of frenulum, describe:

torn frenulum is sure sign of abuse (pathognomonic)

- 4. Mention Criteria for certification of brain stem death:
 - Patient must be in deep coma (not due to depressant drugs, metabolic, endocrine disorders or hypothermia).
 - The patient must be on mechanical ventilation due to absence or inadequate spontaneous respiration.
 - A firm diagnosis of the basic pathology must be available (e.g. head injury irreversible brain damage).
 - Rectal temperature must be above 35°C.
- 5. Define Molecular life: It is the time lapse between brain stem death and cellular death (molecular death).
- 6. Mli of brain death : organ transplant

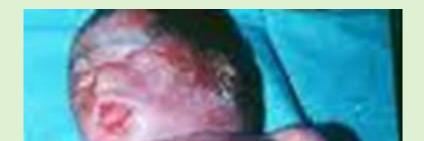

7 .This pic and describe it:
maceration, Dead fetus autolysis aseptic
Odor is rancid
Remove organs by pull

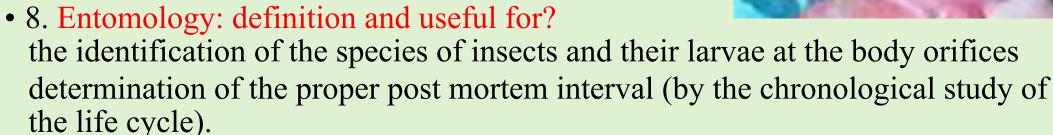

• 9 . Pic of firearm passing the body, transfixing

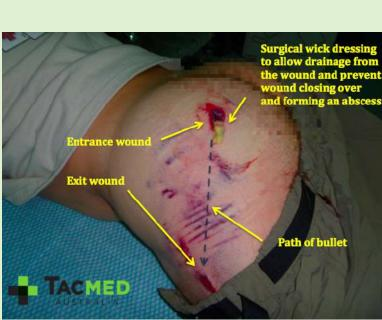

• 10. write death certificate for woman was having peptic ulcer that caused perforation then peritonitis then septicemia

- 11:Pupil size & reaction in
- Anticholinergic: Dialated non reactive
- Sympathomimetic:Dialated reactive
- cholinergic toxidromes: Constricted (pin pupil)

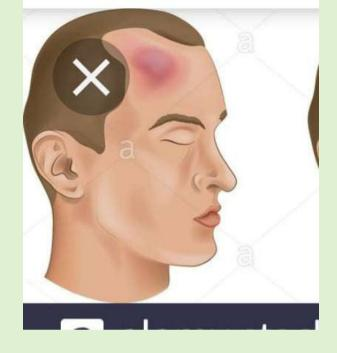

Write a report for this picture it was a picture for a man and ? it was so red in color



What's this and its example for ?

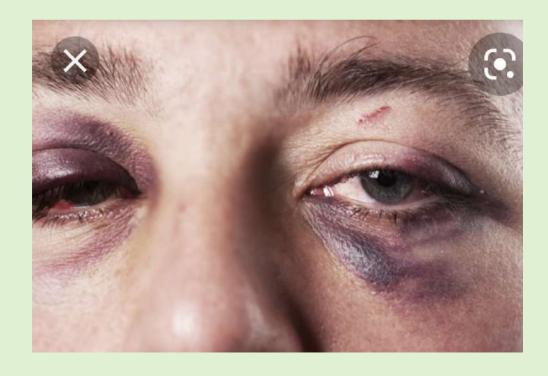

- Cause of death in dry drowning: laryngeal spasm then asphysia
 - Gorden classification for asphyxia(mention 4)
- 1. anemic, anoxic, stagnant, histotoxic
- causes of death when apply a pressure on neck
- 1. carotid sinus (vagal)
- 2: occlusion of trachea
- 3:anemia of brain
- 2: congestion of brain
- Indications of therapeutic abortion in slides
- why CO is a silent killer! Cz its colorless, odorless, tasteless and non irritant
 - MLI of alcohol poisoning: in slides

Hyperomogic gravidacum ic axample for 2 Theremoutic abortion

Indications of therapeutic abortion

A) Disease of mother:

- 1- Uncompensated heart diseases.
- 2- Uncontrolled hypertension.
- 3- Uncontrolled diabetes mellitus.
- 4- Chronic nephritis.
- 5- Cancer breast.
- B) Diseases of pregnancy: if medical treatment fails e.g. eclampsia, severe haemorrhage, hyperemesis gravidarum.

Medico-legal Aspect of alcohol poisoning

Road traffic accident

- Due to lack of coordination, concentration reduced visual perception & alertness to external clues.

Crimes

-Alcohol can be associated with a wide variety of crimes ranging from minor offences which are anti-social by nature, through traffic offences, minor assaults through to serious assaults and murder.

Trauma

- Alcohol causes muscle in-coordination, and this leads to ataxia and unstable gait. Patient is unable to control his movements and is liable to fall out during his walk. This makes him most liable for head injuries and other traumas.

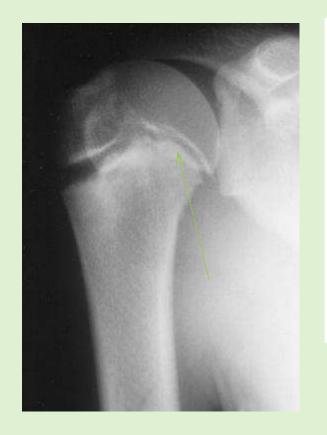

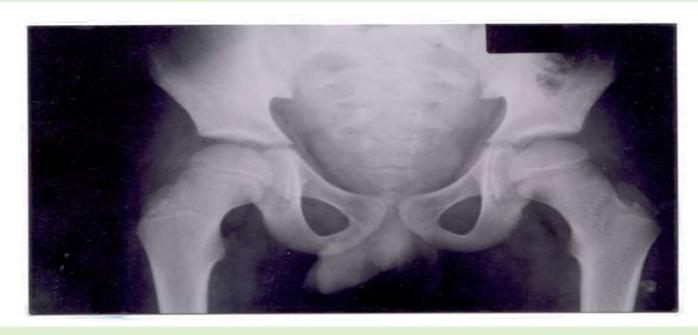

M: 6-15

F:4-13

This is a humerus

M : <20

F: <18

What is the age and you should write male and female even if the Dr. didn't mention

- 1. Hyperbaric o2 is indicated in CO2 poising in which circumstances?

 (Pregnancy, Coma, Myocardial ischemia or arrhythmia, Presence of neurological symptoms
- 2. Snakes are in 2 family mention them? Vipridie and elapidie
- The most common snake in Jordan is and is from which family and what is effect? Plastanian viber, vibride and vascolotoxic
- 4. The scorpion are dangerous in? In children less than 10 and elderly more than 60
- 5. The legal BAC limits in Jordan is ? 0.08
- 6. The cause of death in methanol toxicity is? Metabolic acidosis
- 7. Cyanide is example for ? Chemical asaphyxiant

Group C serotonin

Done by: Omar Yousef

1-correct about palastenia vipreda:

I remember the wronge: a-you don't have to give antidote in all cases, b-its not vasculotoxic

2-Types of vipers:

Vipreda: vasculotoxic, usually local effect,

Elipeda: epileptic, systemic effect usually

3- name the way of death in these cases: starting from left:

hanging, ligature strangulation, drawning (not sure sign of death)

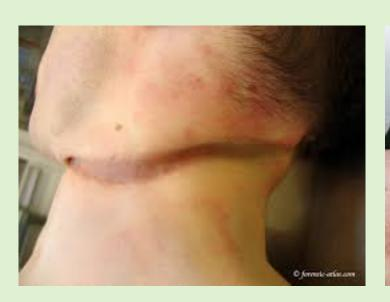

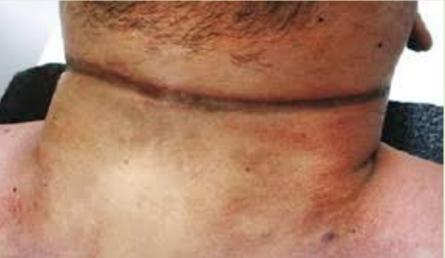

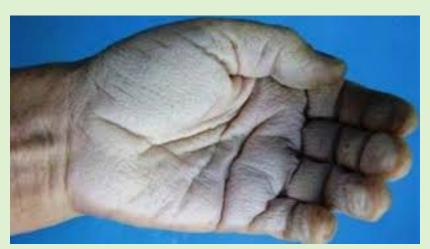

What is the antidote of paracetamol and its way of action:

- N-acetylcystien :
- I-It increases the synthesis of glutathione.
- II- Increases other route of metabolism of acetaminophen and reducing the amount of NAPQI formed.
- III- Glutathion substitute: The sulfur group of NAC can also bind and detoxify NAPQI

What are the abortifacient drugs and the time it needs to induce abortion?

• mifepristone (anti progesterone) followed, some 36 to 48 hours later, by misoprostol (prostaglandin: stimulate uterine contraction), to induce abortion within nine weeks of pregnancy.

Is this injury for this pullet or not, why, and what is the distance of firing?

No its not as this is an injury from sporting gun (not automatic) and this pullet is for automatic gun, the distance: 2-4 meters

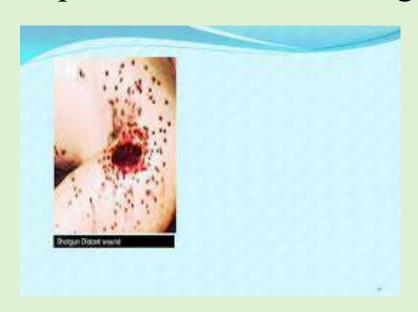



Guy raped girl, what is her age? Can she give consent for sex?

She is less than 14, no she cant give consent, as she is less than 18 (lateral epicondyl and ulna not ossified)

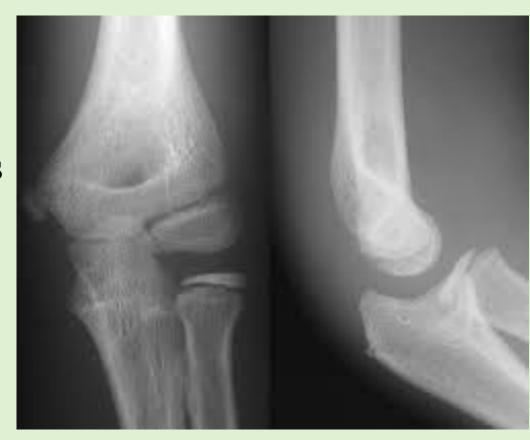

4 ways to determain death time?

- Hypostasis
- Putrifaction
- Coolness
- Rigor mortis

Co binds to 3 thing, what are they?

- Carbon monoxide combines to hemoglobin
- CO binds to myoglobin
- CO can bind to cytochrome oxidase

What is the significance of barr body? (or picture of barr body)

• Determination of sex (found in females, inactive chromosome)

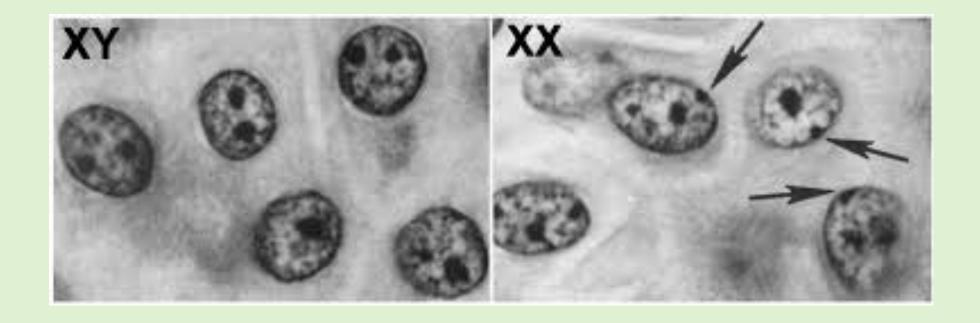

Group D serotonin

Done by: Malak al tamimi

• Mention 4 difference between AM and PM wounds?

	AM wound	PM wound
Hemorrhage	Profuse	Very small or absent
Wound edge	Retracted, swollen with gapping	no
Blood clot	Present, firm	Absent, if present soft
Vital reactions	Shows signs of inflammation	No vital reactions

Mention 4 characters of fabricated wounds?

Trivial nature, **superficial**, **parallel**, and **within the reach of fabricator hand** e.g. on the face on the front of the trunk, on the arm. They are usually present in safe part of the body.

The wounds usually have the **same depth** through out its length. The skin is usually bared, so that no corresponding tear or bloodstains are found in the clothes.

• Write a Primary Medicolegal Report for this wound

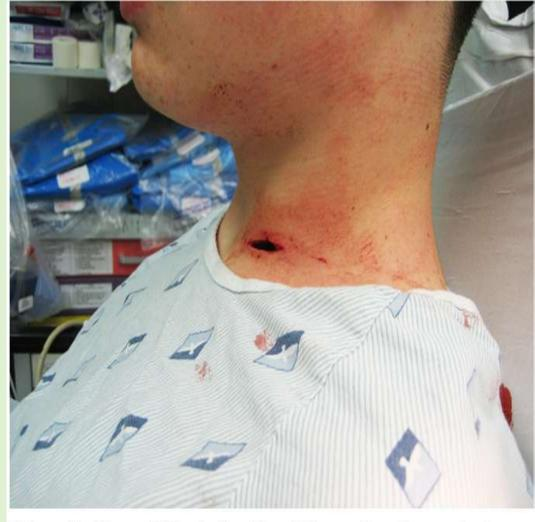

Figure 1 View of the left cide of the nationt's need at

جرح طعني /2 سم /المكان في الرقبة /العدد واحد	الجرح
الة حادة	الاداة
اصابات طعنية وتهتك بالاعضاء الداخلية الرئتين او الاحشاء في الرقبة الغدة الدرقية ،نزيف داخلي	الإصابات المشتبه فى مصاحبتها للإصابة الأصلية
اشعة عادية	الفحوص المطلوبة
مسكن،مضاد حيوي ،جراحة استكشافية	العلاج
اكثرمن عشرين يوما و قد يترك عاهة مستديمة	الوقت اللازم للثيفاء

- What do you call loss of finger injury? Amputation
- **Example of Irritant gases?** ammonia, chlorine, and sulphur dioxide
- CO is silent killer true or false and why? True, is a clear, odorless, tasteless and non irritating gas. Cause rapid loss of conscious
- Why is criminal abortion followed by complications? carried out by untrained midwives +The operation usually isn't performed in a hospital supervised by a specialist+no proper disinfecting precautions are followed.
- Disadvantages of ethanol antidote in methanol toxicity? CNS depressant, difficult dose adjustment
- **Disulfram is an inhibitory of ____ enzyme ?** Irreversibly and specifically blocks aldehyde dehydrogenase

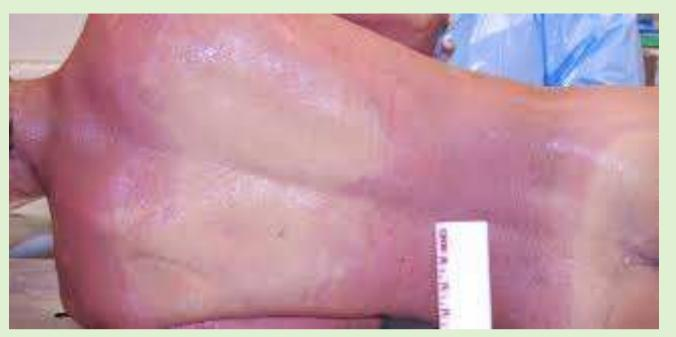

Mention the medicolegal importance of what you can see and can you think of another deferential diagnosis?

It is caused by gravitation and settling of the blood into the lax capillaries of the skin as they become dilated after cessation of circulation. Hypostasis is absent at pressure points in the shoulders, against supporting surface.

- 1-Sure sign of death.
- 2- Can help in determination of time passed since death, from the extent of bluish discolouration.
- 3- It can help in determination of the position of the body after death
- 4. It can give idea about the cause of death:
- In hanging: hypostasis occurs in legs, feet and distal parts of arms. While in drowning it occurs in head and neck.
- **5.**Colour of hypostasis depends on state of oxygenation at death and may indicate the cause of death:
- In Co poisoning Cherry Pink//In cyanide poisoning deep blue pink//In asphyxia Dark blue//In haemorrhage ill-defined or absent//In methaemoglobinaemia Brownish.
- **6**.In forensic autopsy work, it is important to differentiate between organ hypostasis (e.g. in lungs, intestine, heart) from antemortem lesions

A male was accused of rape will he be executed or not and why? The xray pictures below are taken for the male's hand and the female's pelvis.

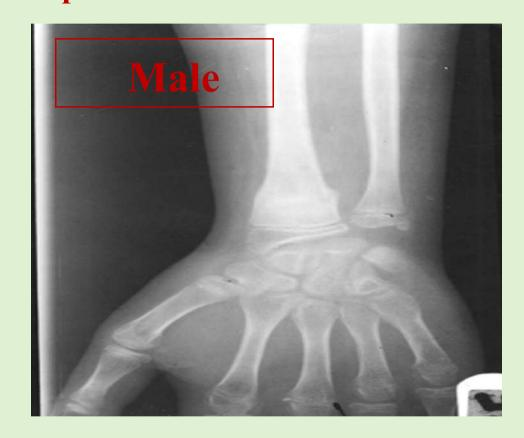

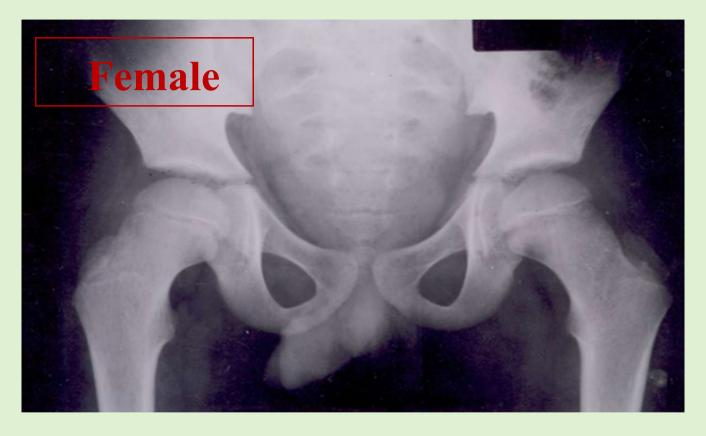

Answer: No ,he can't be executed because he's less than 18 years old (since the phalanges aren't fused yet)

• A 48 year old doctor came to the hospital with 38c fever, loss of smell and taste, dyspnea, chest pain, chest x-ray revealed ground glass appearance of the lungs, patient died 4 days on ventilation Write a death certificate.

سبب الوفاه:توفق في التنفس

- الحاله المرضيه :التهاب رئوي -كورونا

الاعراض المصاحبه :ضيق بالتنفس فقدان الشم والتذوق وازرقاق وحمامة

What types of wound is this ?and how do you know?

Firearm wound in the shoulder/ Automatic pistol /has an inlet and exit /from near distance

p.s the photo in our exam was taken from the lateral view and showing two openings inlet and exit

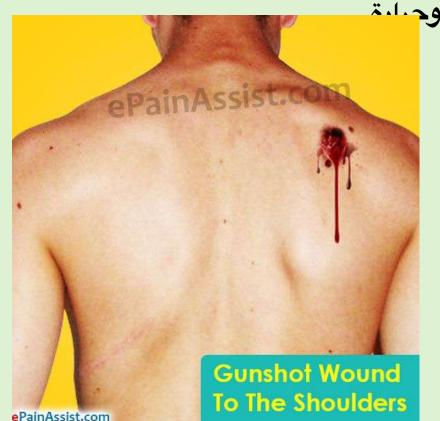

• Which one A or B is considered sure sign of drowning and why?

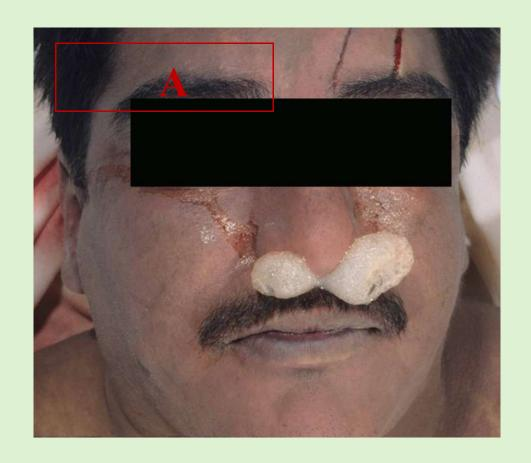

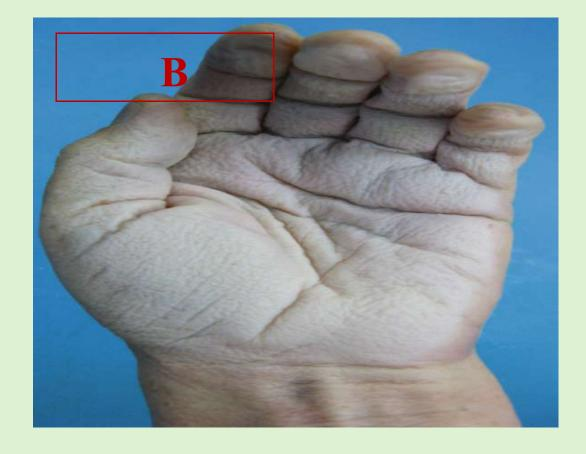

Answer: **A**Froth in drowning is Fine – White – Odorless _ increased, a mix of water and sputum with saliva
But washerwoman **B** not always a sure sign it maybe caused by soaking the hand under water for a long time

Regarding scorpion sting choose correct answers

- 1- Repetitive axonal firing
- 2- Antivenom only indicated in sever cases
- 3-myocarditis is common
- 4-envenomation is done by stinging

Answer: 1+3+4

Choose correct answer

Cobra is paralytic, vasculotoxic, neurotoxic

Answer: paralytic

- Rifles are _____ present in _____ used for _____
- It is a number of parallel but spiral lands (projecting ridges) and grooves (depressed spirals between the lands)
- in the interior of the barrel from the breech to the muzzle.Rifled guns
- Increase distance of firing.+Increase power of penetration.+Gyroscopic steadiness.
- it can identify the weapon and they are called Primary rifle mark

- Shaken baby syndrome characterized by all of the following except?
- 1. retinal hemorrhage
- 2. subdural hemorrhage
- 3. subarachnoid hemorrhage
- 4. Depressed occipital fracture

Answer: 4

- Contraindications of gastric lavage?
- 5. Children less than 1 year old
- 6. Comatose patients
- 7. Corrosives
- 8. Convulsions
- Is this statement true or false if wrong explain? Atropine toxicity is known by drying bronchial secretions.

False, treating insecticide toxicity by atropine is stopped by the cessation of wheezing and crepitations in the lungs

• Oxime can be used instead of Atropine > False

Group E serotonin Done by: obada abuali





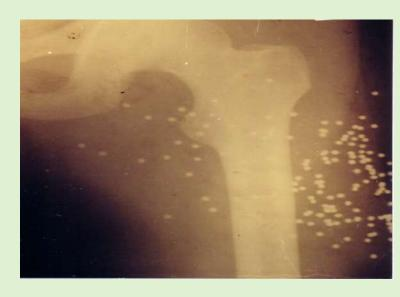

A 1

A 2

В

- 2 samples were found at the crime scene, and answer the questions:
- 1/ describe the characters of A1 & A2 samples
 - A: empty cartridge of non automatic sporting gun, non rifled
 - B: empty cartridge of automatic pistol, short neck & jacketed
- 2/ describe image B? what is the distance of firing? what is possible causes of death? And caused by (A1 OR A2)?

Showing multiple radio-opaque shadows of retained shots (pellets)

Distance: (cannot be determined from *X-ray*)

Causes of death:

Severe acute hemorrhage Shock Fat embolism

caused by A1

patient has wound and diagnosed as a shock .BP 90/60 ,HR 45; cyanosis . undergoing resuscitation . It failed and he died in arabic , write a death certificate for this patient

سبب الوفاة: هبوط حاد في الدورة الدموية الحالة المرضية: جرح نازف ادى الى صدمة نزفية الاعراض المصاحبة: ازرقاق و هبوط في الضغط الدموي و تباطؤ ضربات القل

describe what you see

Putrefaction

The skin becomes dark green to black with peeling of epidermis (from ruptured bullae)

Eggs of flies hatch at the body orifices exposing larvae

After one week in summer (about 2 weeks in winter)



A)what is the type of disaster in the first image ?why? open ,because there is no previous booking for train trip so we can not know who ride on it

B)can the person in the second image vote on the Jordan election next week? Why? Yes, because the proximal part of femur ossified so he above 18



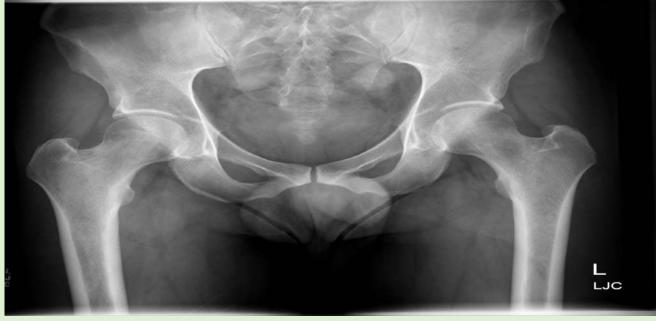

- A) Mention 4 poisoning have strong odour ??
- 2) Cyanide
- 3) Insecticide
- 4) Alcohol
- 5) Arsenic poisoning
 - B) Mention 4 ways help to defind the time of death ??
- 6) Cooling
- (Y) Hypostasis
- 8) Rigor mortis
- Decomposition

A)explain : (ethanol has a medicolegal importance)

Road traffic accident Due to lack of coordination, concentration reduced visual perception & alertness to external clues

trauma Patient is unable to control his movements and is liable to fall out during his walk

crimes associated with a wide variety of crimes ranging from minor offences to serious assaults and murder

B) Complete

Finger print consider as :alternating ridges and valleys in the palmar surface of hand and foot ,aid in identification ,or it is an impression evidence

Venomous snakes are classified into two major group: elapidea and viperidae

A)write a primary report in arabic for the case in picture?

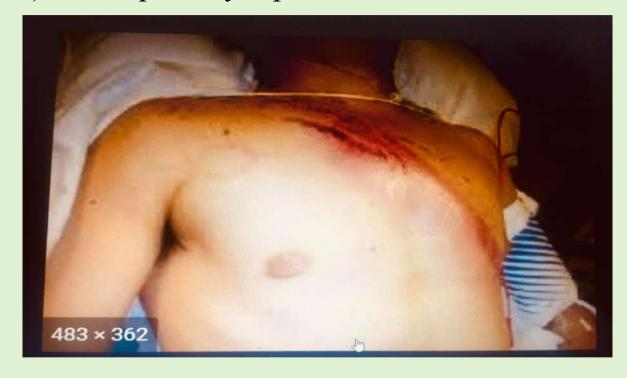

B) mention 2 antidote for methanol ?? Ethanol and 4-methylpyrazole

الجرح	جرح قطعي متهتك /مستعرض /في المنطقة القصيية من الصدر /بطول 12 سم تقريبا
الاداة	آله حادة ثقيلة
الإصابات المشتبه فى مصاحبتها للإصابة الأصلية	اشتباه تهتك في أنسجة الرئتين و كسور في الأضلاع و نزيف داخلي وتمزق للشرايين الرئيسية
الفحوص المطلوبة	أشعة عادية و اشعة مقطعية
العلاج	غرز-كمادات-مضاد حيوي / مضاد للتيتانوس و جراحة استكشافية
الوقت اللازم للشفاء	أكثر من عشرين يوما و قد يترك عاهة مستديمة

A)what is the mechanism of the N acetylcystein? what dose is used in cases of toxicity of paracetamol? What is the time prefers to give?

-It increases the synthesis of glutathione.

-Increases other route of metabolism of acetaminophen and reducing the amount of NAPQI formed.

Glutathion substitute: The sulfur group of NAC can also bind and detoxify NAPQI

doses used (140 mg/kg adult, child 70 mg/kg)every 4 hours for 3 days

Within 8-10 hours

b) From the picture (similar to image in exam), dose the drowning occur in previously alive person? Why?

Yes, from the cadaveric spasm



A)answer True or false and why ??

- 1) carbon monoxide has a danger effect on body: true, because it is a silent killer (Cause rapid loss of conscious
- 2) emesis indicated in ethanol poisning: fulse, because patient maybe under depressed mental and/or consciousness state
- B) mention 2 toxidromes caused by antidepressants serotonine & anticholinergic toxidromes

- A) Palestine Viper on Jordan consider : (vasculotoxic, nonvenomous)
- B)choose the correct answers about scorpions (red is correct)
- -vomiting common in scorpion sting
- -scorpion sting is common in Amman
- -the poison is vasculutoxic
- -its common to cause hyperthermia
- -acts by autonomic storm
- C) Mention three difference between postmortem suspention and hanging:
- _ Saliva may be seen dripping from the mouth
- _ laceration of intima and media in carotid artery
- _Petechial hemorrhage and ecchymosis of the subcutaneous tissue under the ligature

group F serotonin

Done by: mhmd jaber

Quiz + mini osce

Quiz done in the middle of the course

• in Arabic, write complete primary medical report for this injury.

جرح قطعي متهتك بطول يقارب 11 سم في جبهة الرأس و بشكل مستعرض اله حادة ثقيلة

يشتبه بتهتك الانسجة و الجلد و كسور في عظام الجمجمة و نزيف داخلي في الدماغ و حدوث ارتجاج طلب فحص اشعة مقطعية للرأس و فحص قاع العين

العلاج المطلوب:غيار و غرز ومضاد حيوي و يوضع تحت الملاحظة لدة 48 ساعة

الوقت المطلوب للعلاج يحدد بعد الملاحظة

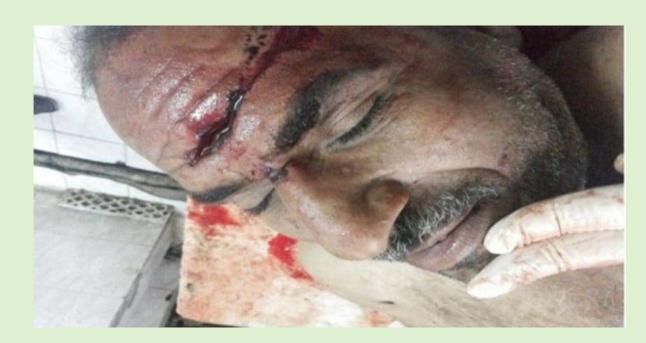

- In short, describe the clinical picture of toxicity from the possible exposure in picture a
- Give differential diagnosis of toxicity from picture b (give 4)
 - Mention antidote for both (just names)





- 1. The patient will suffer OP toxicity and will present with DUMBLES ,SLUDGE plus the CNS and nicotinic manifestations
- 2. Food poisoning, influenza, cerebrovascular accidents, ethanol intoxication
- 3. A atropine B 100% O2

What is the possible age?

What is the possible method may used in identification of this victim?

Possibly more than 21 YO

The patient medical records, x-ray shows prosthesis implantation in knee joint which can be followed by serial number and the owner

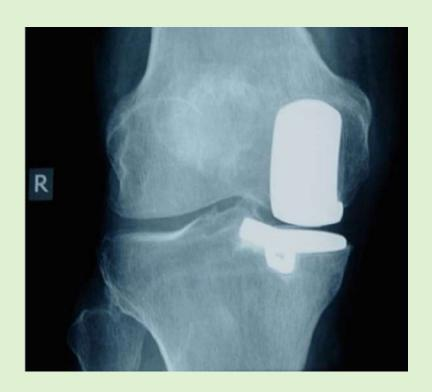

• A victim found dead in car accident scene .police couldn't define his features from severe mutilation. police found a driving license in his document but the medicolegal expert claimed that the license don't belong to the victim, from this x-ray of victim wrist, this claim is true or not & why?

The driving license not belonging to the victim, the legal age for obtaining it is 18 YO, x-ray shows no fusion at growth plates of radius and ulna (which predict age less than 20) & also no fusion in phalanx which confirm that age is under 18, so victim isn't allowed to have a license, more investigation should be done

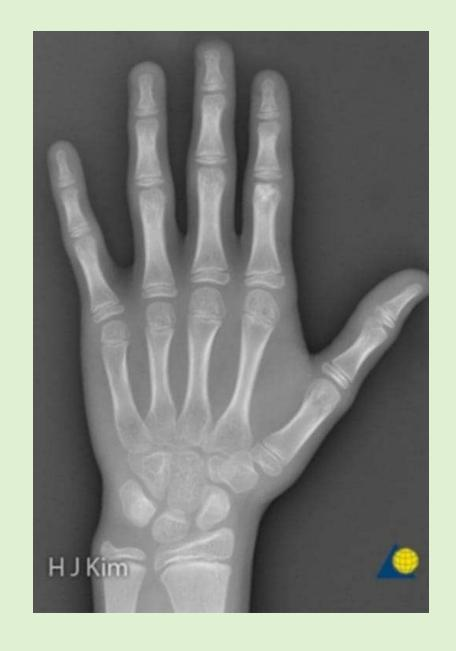

• Complete: sure external signs of drowning are & froth from nostrils, cadaveric spasm

• All are true about ante mortem bruises except :

Swelling is present

Present only on bony prominence

Undergoes color changes

Shows cellular reactions

Café coronary syndrome is type of

Chocking

Strangulation

Smothering

Traumatic asphyxia

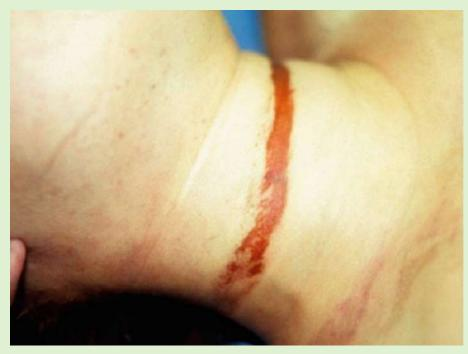

The case is mostly

- 1. Hanging
- 2. Strangulation
- 3. Smothering
- 4. Throttling

Mini osce exam #station 1

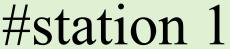





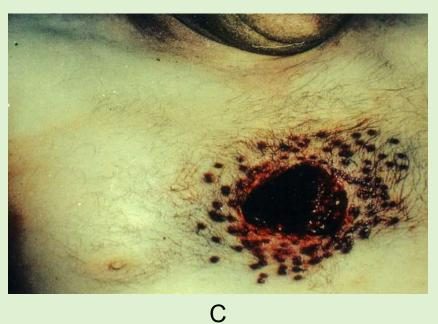

2 samples were found at the crime scene, and answer the questions:

1/ describe the characters of A & B samples

A: empty cartridge of automatic pistol, short neck & jacketed

B: empty cartridge of non automatic sporting gun, non rifled

2/ what is the type of this wound? is it an inlet or exit and why? what is the distance of firing and why? what is possible causes of death?

- fire arm wound injury
- -inlet because showing regular inverted opening with the assosiations here is the pellets
- -distance about 2-4 meters, because central hole with dispersion
- -injury to vital organs, hemmorhage and shock
- 3/ is it caused by A or B, specify the causative weapon? caused by b, sporting gun

a patient was diagnosed by bladder cancer, he was presented with hematuria and dysuria and stones in the bladder were found, he is on chemotherapy for 6 months, yet he came to the ER with severe dyspnea and cyanosis, died after 2 days.

in arabic, write a death certificate for this patient

سبب الوفاة: توقف في التنفس الحالة المرضية: انتشار سرطاني الى الرئتين من سرطان في المثانة الأعراض المصاحبة: ضيق تنفس حاد و ازرقاق

1/ mention 2 differences between hypostasis & bruises (check the slides)

	Sure sign of death	Traumatic A.M. sign	
	In most dependent parts	Site of trauma	
2/	One color	Color changes	m and venous air embolism

Arterial air embolism	Venous air embolism	
Less common	Common	Incidence
Stab in chest communicating a	* Open injuries (neck, chest)	causes
bronchus with pulmonary vein	* During blood transfusion	
	* Others: criminal abortion,	
	insufflation.	
Puncture of Lt. ventricle under water air comes out. beaded coronary & cerebral arteries.	Puncture of right ventricle under water air comes out	P.M. picture

1/ choose the correct answer:

Daboia palaestinae is (Viperidae, elapidae)

- 2/ choose the correct answers about scorpions (red is correct)
- -scorpion stings in not common in jordan
- -scorpion sting is common in irbid
- -the poison is vasculutoxic
- -its common to cause hyperthermia
- -acts by autonomic storm
- 3/ do you give antivenom for all snake bites and why?
 no, dry bite & non toxic snake bite dont require antivenom

1/fill in: in picture 1, a refers to bruise caused by knife handle and the type of b is stab wound of one sided blade

2/ write a primary report in arabic for the case in picture 2 (in the exam was similar to the picture below)

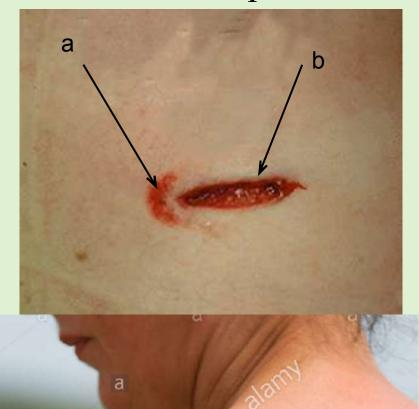

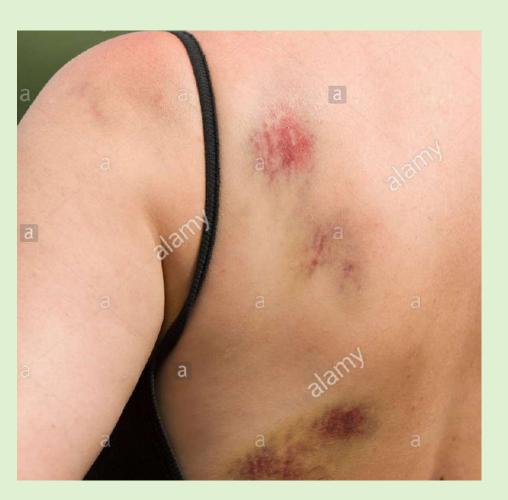

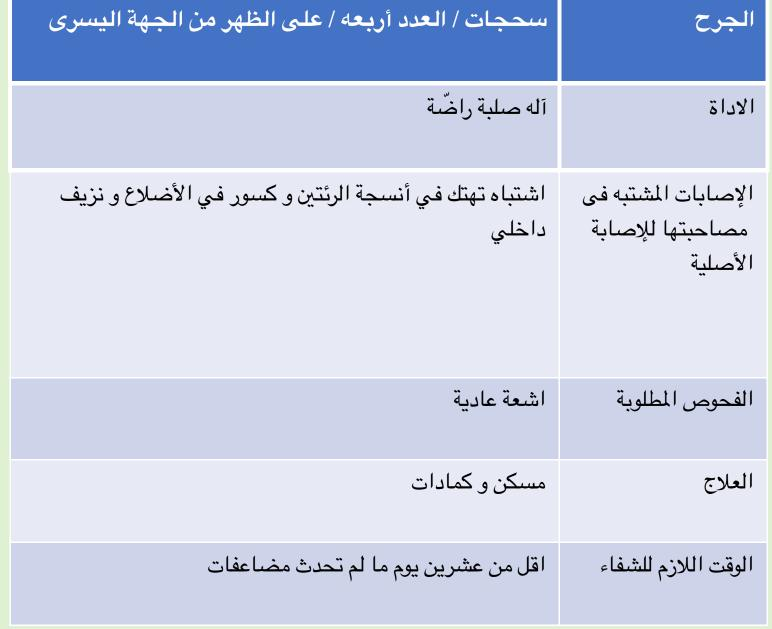

1/ mention 4 screening investigations for drug abuse

ELISA

Enzyme multiple immunoassay technique (EMIT) EMIT :VIVA (DADE BEH

Fluorescent Polarizing Immunoassay (FPIA)

Thin Layer Chromatography (TLC)

2/ mention 4 contraindications for emesis corrosives, child (infants), comattose, convulsions

3/ mention 2 toxidromes caused by antidepressants serotonine & anticholinergic toxidromes

- 1/ a) what is the mechanism of N-acetylcysteine? what dose is used in cases of toxicity of paracetamol?
- -It increases the synthesis of glutathione.
- -Increases other route of metabolism of acetaminophen and reducing the amount of NAPQI formed.
- Glutathion substitute: The sulfur group of NAC can also bind and detoxify NAPQI
- * doses used (140 mg/kg adult, child 70 mg/kg)every 4 hours for 3 days.
- 2/ A) why CO is called silent killer? because tasteless oderless non irritant gas
- b) why CO is more dangerous in pregnant women? because it has higher affinity to fetal Hb than adult Hb

1/ does this picture considered child abuse or not and why?

yes, unusual tear in soft tissue (frenulum) which cannot be caused except by severe blow tho the mouth

2/ fill in : abortificient pills contain 1- mifepristone (anti progesterone) and 2- misoprostol (prostaglandin)

3/ what is the cause of death in judicial hanging? fracture in atlanto-occipital joint

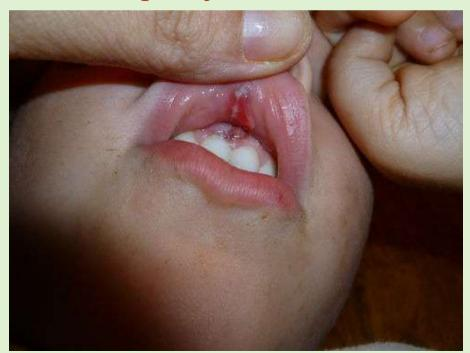

1/ what personal identification methods you can use from picture 1?

dental print, frontal sinus print

2/ what is the estimated age in picture 2? explain in details

between 6 & 15 years, under 15 years (under puberty) as no fusion of the acetabular bones, and more than 6 years as there's fusion of the ischial and pubic rami

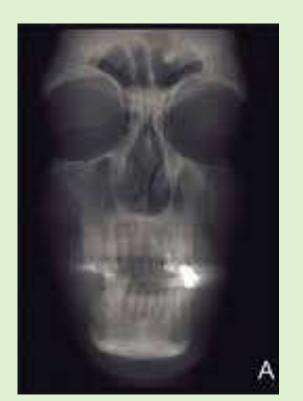

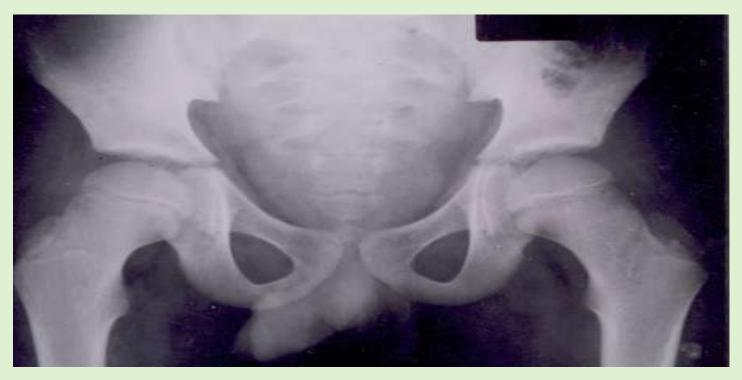

1/what is the molecular life definition and its medicolegal importance?

- -It is the time lapse between brain stem death and cellular death (molecular death)
- -allows organ donation from recently dead bodies
- 2/ what is the medicolegal importance of diatoms?
- -Sure signs of drowning,
- Could still be identified in putrefied bodies,
- Could give an evidence of the site of drowning (fresh or salt water species).

3/ cyanide is a chemical asphyxiant

Past year questions

تنسيق: عبدالله حطّاب

Group A3 exam

21/3/2019

کا صورة (۱ x ray not ossified greater trochanter) صورة

Age less than 17Juvinile courtNot given driving licence

صورة مزارع برش مبيد حشري (2 organophosphorus poisoningantidote: atropine and oxime شهادة وفاة (3 Stap wound in chestsevere hemorrhagehypotention

تقرير طبي اول (4 جروح طعنية عدد ٦ في منطقة اعلى الظهر ٣ في اليمين وواحد في المنتصف واثنين على الجهة اليسرى الاصابات المشتبهة كسور بالاصلاع ونزيف داخلي وتهتك الرئة والقلب

الأداة المسببة: آلة صلبة حادة الفحوصات المطلوبة صورة عادية للصدر وجراحة استكشافية الاجراءات الطبية: غرز + مضاد حيوية + تغيير الضماد المدة المتوقعة للعلاج اكثر من ٢٠ يوم وقد يترك عاهة مستديمة

مطلوب: signs of drawning ٥ صور sure sign of أسماءهم واي وحدة منهم death اللي همة /cadaveric spasm / wriklling (goosing of skin)/ froth at nostril

6)mcq:
A) trauma to testis--->>

B) All the following are found by digital examination of passive sodomy?

- 6)mcq:
- A) trauma to testis--->
 heart rate decrease to 45

B) All the following are found by digital examination of passive sodomy? Answer connical of funnel shape (because we see this finding by inspection not digital examination)

7) A) mention four screaning test of poisoning →

B) four containdication of induce emisis:

7) A) mention four screaning test of poisoning -->answer : ELISA/ EMIT/ TLC /FPIA

B) four containdication of induce emisis: coma/convulsion/corrhosive/child

Group A2 exam

20/2/2019

قتل واحد... في اي محكمة بتحاكم و ليش

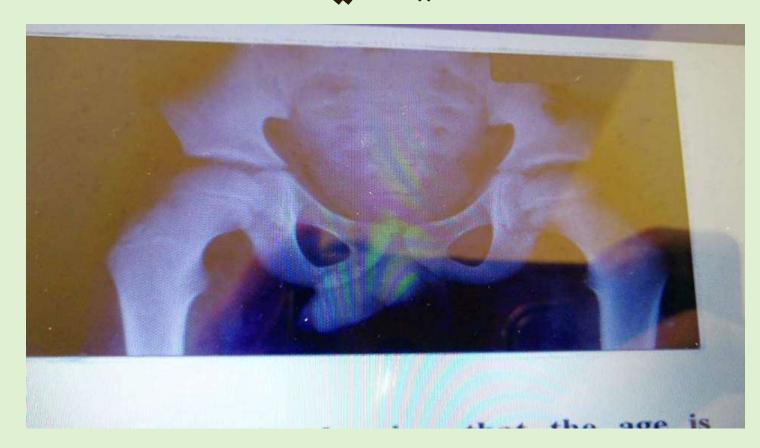

hanging strangulation فروقات ۲ بین

hanging strangulation فروقات ۲ بین

Hanging	Strangulation
Incomplete	Complete
Oblique	Transvers
High	Low
Asymmetrical	Symmetrical

hypostasis Bruise اکتب ۳ فروقات بین

hypostasis Bruise اکتب ۳ فروقات بین

hypostasis	Bruise
Post mortam	antemortam
Over most gravity dependant areas	Anywhere in the bodie
Unified color (bluish purple)	Varing color
Intravascular (blood can be washed away after incision, no WBC infiltration)	Extravascular blood (blood is firmly clotted with infeltration)

N-acetylcystaiene استخدامته و الية العمل و ال

N-acetylcystaiene استخدامته و الية العمل و ال

antidote for acetaminophen works primarily via refilling hepatic glutathione stores

<u>Dosage</u>: 140 mg /kg loading ,followed by 70 mg / Kg every 4 hrs. for 17 doses

Route of administration: Oral

<u>Dosage</u>: 150 mg /kg over 1 hr ,followed by 50 mg / Kg over 4 hrs. followed by 100 mg /Kg over 16 hrs.

Route of administration: IV

abortion لل legal precautions اکتب ٤

- 1)Consent of the woman and her husband.
- 2)Written reports <u>from two specialists</u>, should state that the continuation of pregnancy endangers her life.
- 3)performed only in a hospital.
- 4) performed only by a specialist i.e. obstetrician.
- _5)Reports and details of all what was done should be kept in the files of the hospital.

abortion لل legal precautions اکتب ٤

- 1)Consent of the woman and her husband.
- 2)Written reports **from two specialists**, should state that the continuation of pregnancy endangers her life.
- 3)performed only in a hospital.
- 4)performed only by a specialist i.e. obstetrician.
- _5)Reports and details of all what was done should be kept in the files of the hospital.

organ اللي بصير فيها stage ايش ال transplantation

Brain stem death

organ اللي بصير فيها stage ايش ال transplantation

Brain stem death

3 شروط لل brain stem death

- -deep coma
- -on mechanical ventilation due to absence or inadequate respiration.
- -diagnosis of the pathology
- -Rectal temperature must be above 35°C.
- -All the brain stem reflexes must be absent like pupil reflex

3 شروط لل brain stem death

- -deep coma
- -on mechanical ventilation due to absence or inadequate respiration.
- -diagnosis of the pathology
- -Rectal temperature must be above 35°C.
- -All the brain stem reflexes must be absent like pupil reflex

اكتب ٣ اسباب بتادي للوفاة في asphyxia و السبب اللي بادي للوفاة في judicial hanging

اكتب السباب بتادي للوفاة في asphyxia و السبب اللي بادي للوفاة في judicial hanging

In Asphyxia

- -Occlusion of air passages
- -Venous congestion of brain
- -Brain anaemia : pessure on carotid a.

In judicial hanging: fracture dislocation at atlanto-occipital region

ضعدائرة

Contraction of group of voluntary muscle?

Cadeveric spasm

All of the following is characteristics of contused wound except ...?

Less incidence of sepsis

- mention 2 of characters of fabricated wound :

- (.....) not need in carbamate toxicity becaues its (.....)

- mention 2 of characters of fabricated wound :

Regular and irregular at the same time Superficial

In safe areas

No tearing in the cloths

- (.....) not need in carbamate toxicity becaues its (.....)

Oximes, reversible choline esterase inhibitor

- Mechanism of action of drastic purgative in abortion

-D & C in which trimester do (.....)

- Mechanism of action of drastic purgative in abortion effect on the intestines leading to pelvic congestion and reflex uterine contraction.

-D & C in which trimester do (.....)

1st trimester

اكتبتقريرطبيعنهالصورة

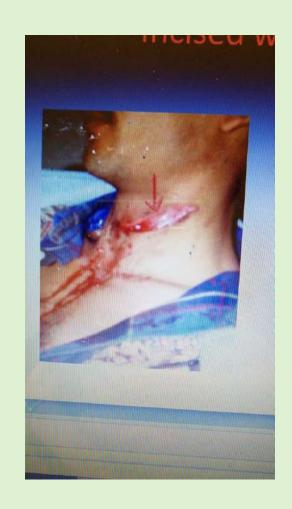

اكتبتقريرطبيعنهالصورة

جرح قطعي على الحانب الايسر من الرقبة على علو 5 سم من الكتف و الجزء الامامي مائل للأسفل, طول الجرح 6 سم

اداة: صلبة حادة

المضاعفات المتوقعة: تهتك بالانسحة و انقطاع بالاوعية الدموية و انقطاع بالاعصاب و كسور بعظام الرقبة و اصابة بالحبل الشوكي

الفحوصات: اشعة سينية واشعة مقطعية

العلاج: قطب و مصل مضاض للكزاز و مضاض حيوي وغيار

مدة الشفاء: اكثر من 20 يوم

اكتبشهادة وفاة لوحدة كان عندها peptic ulcer perforation و صار 9 peritonitis 9 septicemia

السؤال على الثلاث صور هذول A2 و A1 اوصف-و اسباب الوفاة distance و حدد ال x ray اوصف ال-مين اللي سبب اللي في صورة الأشعة ١ولا ٢ -

A1 A 2





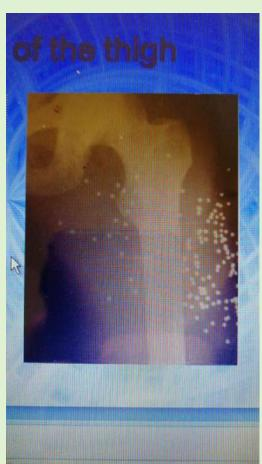

A2

- -Empty cartridge
- -Short (no neck)
- -Automatic pistol (the base is grooved)

A1

- -Non rifled (sporting gun)
- -Non automatic
- -Loaded cartridge

Xray: Showing multiple radio-opaque shadows of retained shots (pellets)

Distance: (cannot be determined from X-ray)

Causes of death: Severe acute hemorrhage Shock Fat embolism

اللي سبب اللي في صورة

A1





السؤال على الثلاث صور هذول A2 و A1 اوصف-و اسباب الوفاة distance و حدد ال x ray اوصف ال-مين اللي سبب اللي في صورة الأشعة ١ولا ٢ -

Α



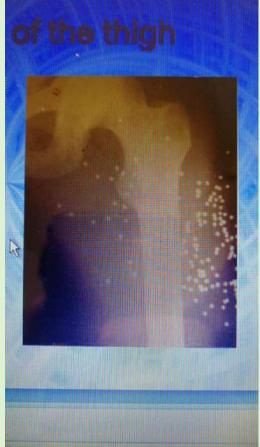

صورتين وحدة فيها محاولات انتحار و hypostasis على الايد و وحدة فيها rigor mortis وطلبت توصف الصورتين و انت شو شايف

Group A1 exam

24/1/2019

• #Station 1 :

A-Pelvis X-ray, "no union of the inferior ramus of the pubic bone and the superior ramus of the ischium", identify the age..

B- what is the M/L importance for the Diatoms

. #Station 2: وصف لصورتين Pic 1: fabricated wound, or suicidal trial وفيها اول محاولات جروح حوالين الجرح الاصلي يعني، حكت انه wrist الصوره كانت ل fabricated كت بعتبره صح suicide لانه جروح منتظمه وخطوط مستقيمه. والي حكا Pic 2: rigor mortis

#Station 3 : death certificate,
Death after "successful surgery", obese woman, DM,
dyspnea after 48 hours.
وأشياء ثانيه انه سكري ،DVT المرض ،والحاله ...

تقرير بالعربي

تقرير طبي ل سحجات طبعيه: 4 Station 4:

#Station 5:

-The deference between (suicidal and homicidal) Cut throat. In a Table

-Toxidorme for Antidepressants.

anticholinergic serotonin

•

#Station 6:
X-ray for spiral fracture and baby cheek.
Child abuse of not? Why?

. #Station 7:

MCQ

- -not used in brain death diagnosis (Flat EEG)
- death time if rectal temperature 31 in winter. (4 hours)

- . #Station 8:
 - -M/L importance for cloths

#Station 9:

وصورة ل طلقتين فاضيات.. وبدك ... exit صوره مبين فيها وصورة ل طلقتين فاضيات.. وبدك ... exit صورة ل طلقتين فاضيات.. وبدك ... وتوصف صورة ال و كم المسافه ؟ واي نوع منهم exit وال exit وتوصف صورة ال المسافه ؟ والي نوع منهم المي سبب الوفاة injury هو الي سبب هاي ال

#Station 10:

-Skull with frontal sutures for adult (identify the race)

-Skull for baby with opened frontal fontanelle. (identify the age)

#Station 10:

-Skull with frontal sutures for adult (identify the race)

Negroid

-Skull for baby with opened frontal fontanelle. (identify the age)

Less than 18 mounth

Group A2 exam

15/11/2018

Qs: female was raped. Identify the age and why? Can she give sexual consent?

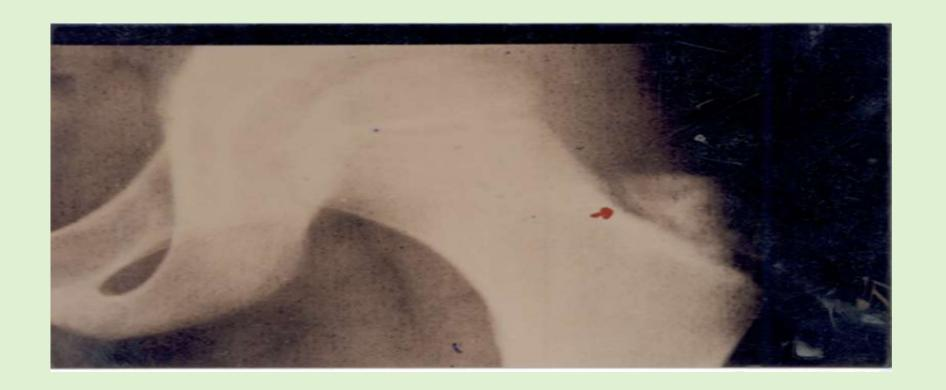

• Qs: female was raped. Identify the age and why? Can she give sexual consent?

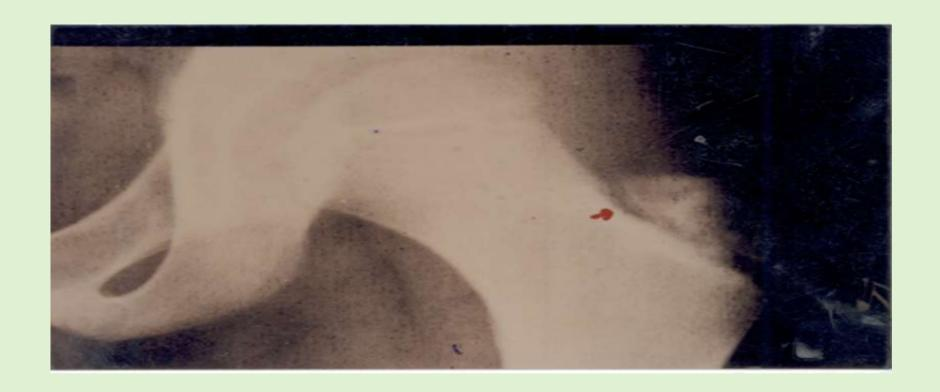

15 years old can't give consent

. (......) not used in carbamate p. Bc of r......

True or false:
contusion gives an idea about the site of violence

True or false :
Arterial air embolism ; opening bt pulmonary artery and bronchus (.....)

(.....)

Not seen in suicidal hanging:

30yo pregnant female came to er due to severe intrauterine bleeding know to have haemophilia .. she died .. etc write death certificate

(Oximes) not used in carbamate p. Bc of reversible cholinergic inhibitory effect ..

True or false: contusion gives an idea about the site of violence (True)

True or false:

Arterial air embolism; opening bt pulmonary artery and bronchus (Fulse, palmonary Vain not artery)

Not seen in suicidal hanging: cervical fracture

30yo pregnant female came to er due to severe intrauterine bleeding know to have haemophilia .. she died .. etc write death certificate

2ry drowning; causes of death

Physical signs of child abuse

2ry drowning; causes of death Inhalation pnumonitis
Broncho-pnumonia
Pulmonary edema

Physical signs of child abuse

Enumerate contraindications of gastric lavage:
.....

Cadevaric spasm Vs rigor Mortis in a table

- Enumerate contraindications of gastric lavage
- Corrosive
- . Uncontrolled convulsions
- petroleum products without endotrachael intubation
- time exceeded 6 hours (except for salicylates)

Cadevaric spasm Vs rigor Mortis

Typical hanging Vs strangulation

Pupil size & reaction in Anticholinergic Sympathomimetic cholinergic toxidromes

```
Pm changes (من خلالها نعرف وقت الموت)
(....., .....)
```

Typical hanging Vs strangulation

Pupil size & reaction in Anticholinergic Dialated non reactive

Sympathomimetic
Dialated reactive
cholinergic toxidromes
Constricted (pin pupil)

Pm changes (من خلالها نعرف وقت الموت)

(Cooling, hypostasis, rigidity, putrefaction)

Write a report

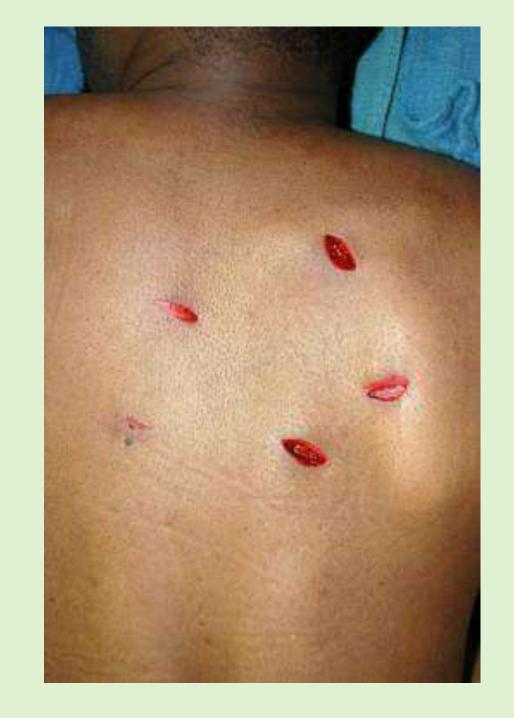

. 1) describe A1+A2

2) regarding the x-ray: describe the injury + distance (and why) + which one (a1/a2) is responsible for this type of injury



Group A3 exam

18/10/2018

Mention the characters of fabricated wounds

- mention 3 poisons that have odor

• • • • •

• • • • •

.

- mention 4 screening tests for poison
- medicolegal importance of clothes
- 2 pictures of skulls identify the race and the other identify the age

Mention the characters of fabricated wounds

mention 3 poisons that have odor
Cyanide
Organo phosphorus
Phenol
alchohol

- mention 4 screening tests for poison
- medicolegal importance of clothes
- 2 pictures of skulls identify the race and the other identify the age

تقرير طبي لجرح رضى فوق الحاجب (الطفل اسود فمش مبين انه رضىي)

-2 x-rays one is spiral fracture and the other is rib fractures with callus formation Is it child abuse? Explain Picture of gunshot in the shoulder and 2 other pictures of rifled and non-tifled empty cartridges. Identify the wound + inlet and outlet + distance + causes of death + which bullet caused the wound

Mention 2 toxidromes caused by antidepressants: serotonine and anticholinergic toxidromes

Multiple choice all of the following are seen in shaken bab syndrome except:

- 1-extradural hemorrhage
- 2-subdural hemorrhage
- 3-subarachnoid hemorrhage
- 4-depressed comminuted fracture in skull
- 5- retinal hemorrhage

الجواب 4

Death certificate child with fever started 7 days ago Came with dyspnea cyanosis و كمان اشيي Radiological findings pathcy radio-opacities او هيك اشيي He died despite starting antibiotics Cause of death in judicial hanging

fracture dislocation at atlanto-occipital region

2 simulations of rigor mortis and differentiate between them

2 differences between carbamate and parathion carbamate reversable, not treatable with oxime only atropine Parathion Irreversable, treatable with oxime and atropine

4 contraindication for emesis

Group A4 exam

19/9/2018

 4 Contraindicated for emesis coma/convulsion/corrhosive/ child صورة رصاصة ،وخرطوشة ، و صورة اصابة وسؤال وصف للاصابة بالصورة ،و اسماء الصور 1+2, ومين من الصورتين بتعمل الاصابة المعروضة

بالصورة الثالثة •

ووصف الاصابة ،وتحديد المسافة ، و ليه هي تعتبر مدخل! للمقذوف مش مخرج

! مع ذكر اسباب الوفاة المكنة من الاصابة

```
Firearm injury
Shots

السافة 2-4م، الي بتعملها
shots / from sporting gun

/
اسباب الوفاة الي ممكنة
shock / rupter of heart and lung
اليش مدخل، اسبابها بالسلايد
```

تقرير الوفاة

حدا عنده اعراض دیس یوریا ، و..الخ وطلع معاه کانسر بلادر ، وصار معاه ضیق تنفس فجأة ،وتوفی , اکتب تقریر الوفاة بالعربی

الجواب .. توقف بالتنفس ، نتيجة ورم ثانوي بالرئة ،ناتج عن الاولي بالمثانة

ligature starngulation ، وصف لجرح

سؤالين صح وخطأ الأول

histotoxic anoxia by mechanichal? False

التاني

Inserting substance in viginal .. to make uterus contraction considered systemic method?

False, local

دوائر

- Testicular hit make the pulse rate ? 45beat/min (vagul stimulation)
- Beliverdine contusion occure in ? 9th day (مش متأكدة من الجواب)

صورة رصاصة ،و بصمة اصبع بدها وصف للجزء المعروض الي بالبصمة و وصف للرصاصة كانت من مسدس اتوماتيك, و فاضية (الرصاصة مستخدمة) و المسدس من النوع ال rifeld

صورة لجروح دفاعية ،وبدنا تقرير عن الجروح •

صورة اكس ري ،وحدد العمر ،الصورة • For greater trochanter

كم العمر ، الجواب تحت ال17 بقدر يوخذ رخصه! لا لأي محكمة بتحول! للاحداث juvenile court

• 3 حالات تعمل stimulation of rigor mortis!

• Cold/heat
Stiffing + cadiveric spasm
وبده الفروقات بينهم

Medicolegale importance of diatom

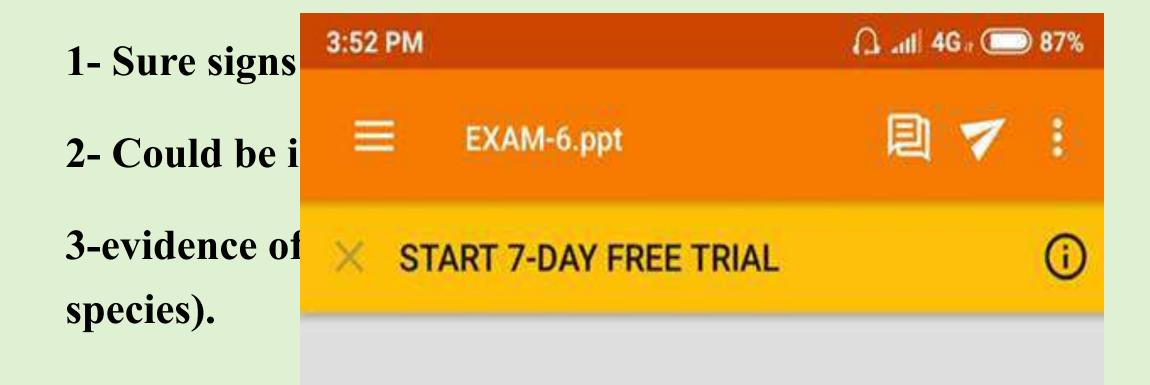

السوال ال2

Station 2

1- All of these are early post-mortem changes except

- Hypostasis
 - Cooling
- Adipocere formation
 - Rigor mortis

2- What are the factors affecting rate of putrefaction?

السؤال ال2 وال3 اجى

Station 7

 1- 3 character of fabricated wound
 2- post immersion syndrome wich
namedif victim survived it danger
life by causing
3- charchter of diatom
4 Not essential in treating
carbamtes toxicity because carbamate

Type of wound? Couse of it? Distance?

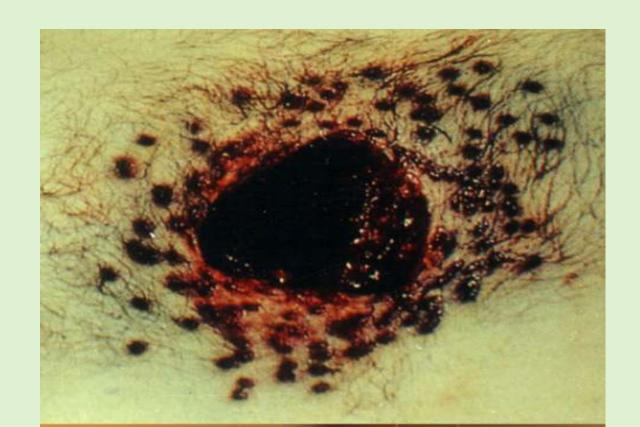

Past year

1-age ? Identify ? 2- can has driving license ?

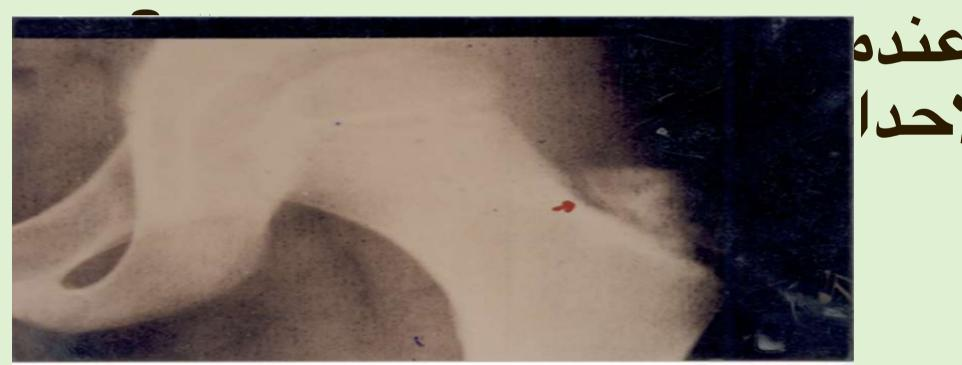

. Mention three condition similar to rigor mortis and diffranite between it

- . A- three type of drug use in abortion and there mechanism
- B- mention 4 criteria to improve brain death

Type of wound? Couse of it? Distance?

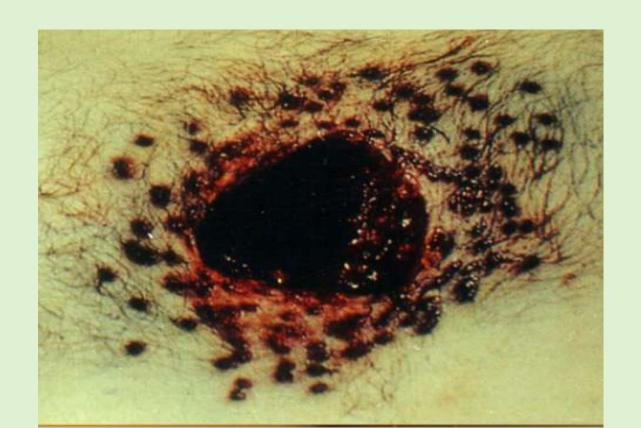

4

• 1- in bruises ..belverdin see after wich days?

2- if you hit person in his testicular area his pulse will be?

. Is this pic suggest child abuse and identify your answer?

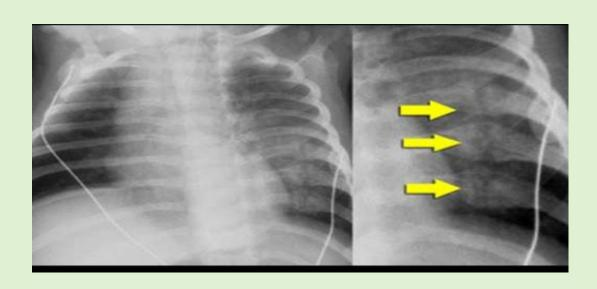

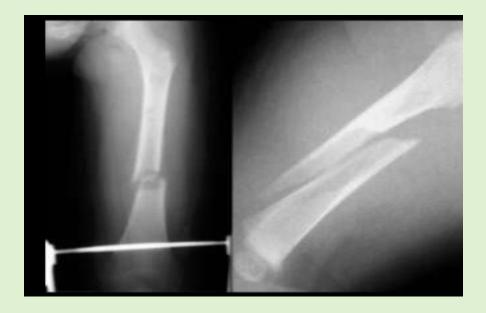

•	1- 3 character of fabricated wound
•	2- post immersion syndrome wich namedif victim survived it danger life by causing
	3- charchter of diatom

Type of asphyxia? And identify your answer?

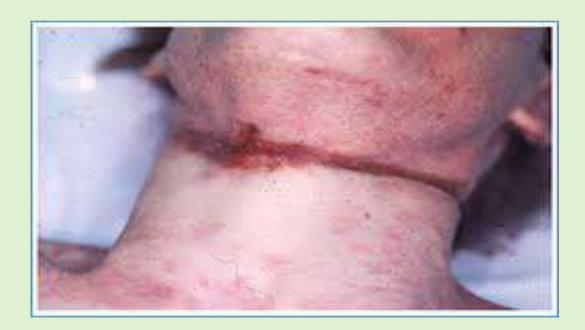

كتابة تقرير طبي

10

كتابة شبهادة وفاه ؟

Patient come with sudden and acute chest pain and die she had previous diagnosis with hypertension and IHD

Write death certificate

11

Tabulate 3 differences Between:

A- Hypostasis and bruises?

Differentiation between hymoetacic and bruices.

municipale annimence.				
Hypostasis	Bruise			
Postmortem	Occur inn living	Incidence		
Dependent	Anywhere	Site		
intact	Accompanied by abrasions	Skin		
None	Swelling + color change			
Color disappear	Color not disappear	Pressure		
The blood is intravascular washable and fluidy.	The blood is extravascular not washable and clotted.	Blood		
Absent	There is cellular infiltration	Cell infiltration		

Station 4

	A	Complete the following:
A.		Acetaminophen Metabolized in the liver
		to by Which causing
		liver cell necrosis throughand
		•••••
	B.	Post immersion syndrome which named
		if the victim survived it may
	en	danger life by causingor
		or

14

B- Enumerate three findings that diagnose brain stem death.

15

Criteria for certification of brain stem death:

This is a clinical diagnosis (EEG is not required):

- Patient must be in deep coma (not due to depressant drugs, metabolic, endocrine disorders or hypothermia).
- The patient must be on mechanical ventilation due to absence or inadequate spontaneous respiration.
- A firm diagnosis of the basic pathology must be available (e.g. head injury irreversible brain damage).
- Rectal temperature must be above 35°C.

- 5. All the brain stem reflexes must be absent:
- Pupils fixed and usually dilated (no light reflex).
- No corneal reflex.
- No gag reflex or response to tracheal suctioning.
- No vestibulo-ocular reflex (cold-caloric test).
- No motor response within the cranial nerve distribution after adequate stimulation of any somatic area.

No respiratory movements when the patient is disconnected from the ventilator.



16 I.Anticholinergic toxidrome Characterictics

- -altered mental status (hallucinations, agitation, coma)
- -large pupils
- tachycardia, high temperature
- --dry flushed skin
- -decreased bowel sounds
- -urinary retention

Common Causes

- -Anticholinergic plants (e.g., Jimson weed, Atropa beladona)-
- -Atropine
- -Antihistamines (Benadryl- Diphenhydramine, Gravol Dimenhydrinate)
- -cyclic Antidepressants

III.Cholinergic toxidrome

Characterictics

- -lacrimation, salivation
- -bradycardia
- -respiratory secretions
- -hypoxia
- -diaphoresis
- -increased bowel sounds
- -vomiting
- -diarrhea and urinary incontinence
- -fasciculations may occur and muscle weakness can result in respiratory failure

Common Causes

18 IV.Sympathomimetic toxidrome

Characterictics

- -agitated delirium is common
- -large pupils
- -elevated vital signs
- -tachycardia
- -hypertension
- · -hyperthermia
- -diaphoresis (unless severely dehydrated)
 - -bowel sounds present
 - *Note: This toxidrome is usually differentiated from the anticholinergic toxidrome by the presence of marked diaphoresis (instead of dry skin). Also bowel sounds are not decreased + pallor.

19 2. Abortifacient drugs

- **Drugs acting directly on the uterus (Ecbolics):**
- They cause contraction of the uterine muscle and expulsion of the fetus e.g. ergot, quinine, lead, pituitary extract.
- Drugs acting reflexly on the uterus (Drastic purgative) through their effect on the intestines leading to pelvic congestion and reflex uterine contraction. e.g. purgatives as jalap, castor oil, croton oil.
- Protoplasmic poisons acting on the ovum or the fetus leading to its death e.g. metals as lead, antimony, arsenic, mercury.
 - **Prostaglandins:**
- The mechanism of its action is through dilatation of the cervix producing uterine contraction.
- Hormones e.g. contraceptives.



Group d 22\9\2019

Which permenant teeth apear at 6 years? 1st molar

hypertension فجأه و ماتت و لقوا عندها chest pain و حدة اكلت وبعدها صار عندها

& IHD

: اكتب شهادة وفاة

: الاجابه النوذجيه كانت كالتالي

هبوط في وظائف الدورة الدموية

بسبب جلطة قلبية

نتجت عن ارتفاع في ضغط الدم

? lacerated wound ممكن يشبه ال cut wound و

Why

يلي بالصورتين اجو ذكر

حرفي

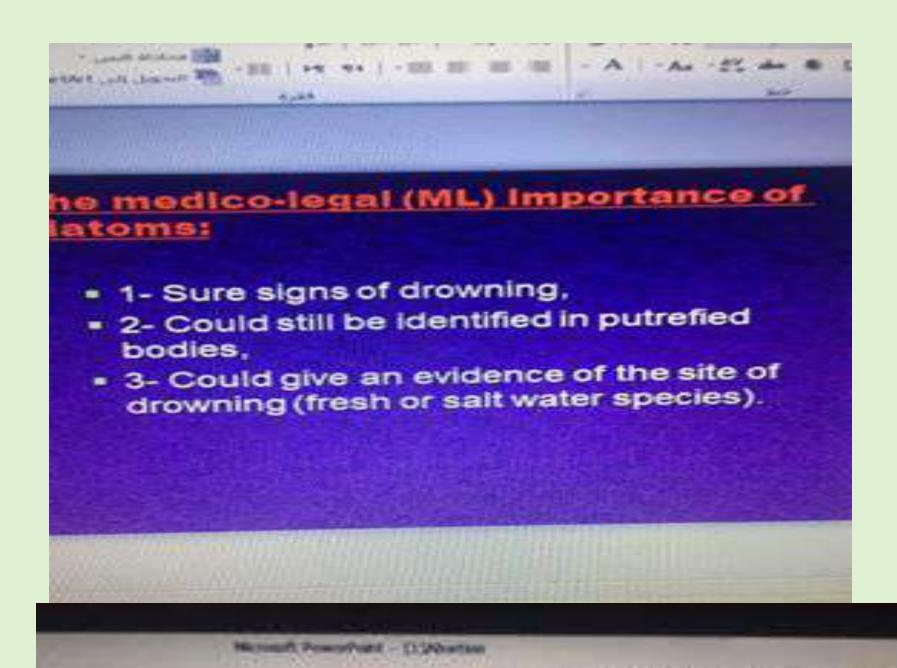

Legal precautions before therapeutic abortion:

- A written consent of the woman and her husband should be obtained.
- Written reports from two specialists should include the woman's condition and should state that the continuation of pregnancy endangers her life.
- The operation should be performed only in a hospital.
- The operation should be performed only by a specialist i.e. obstetrician.
- Reports and details of all what was done should be kept in the files of the hospital.



جروب ج 16\10\2019

Done by : mohammad rabai

Group C exam (mini osci)

Forensic medicine — 17 / 10/2019

- (Q) امارً الفراغ : :1- two signs of fabricated wound
- 2- (.....)is not used in the treatment of carpamate because it's (.....)
- 3- CO is produced by (.....) and called the (.....) killer
- 4- the medico legal importance in sodomy examination:
- 5- cyanide cause (.....) anoxia

5- Histotoxic

- 1- regular & irregular, safe area in reach of .hand, false history, ... 2- OXIME, reversible cholinesterase inhibitor
- 3- incomplete consumption, silent 4- maybe arrested during the act, women alleged husband sodomy for divorce, against passive partner will esp: children

(Q) Child abuse or not, Why??

MOUTH INJURIES

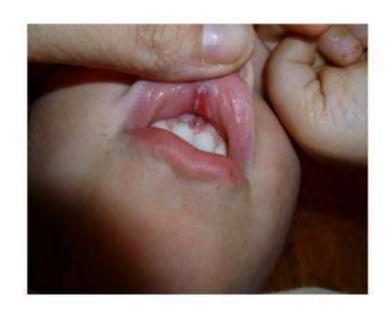

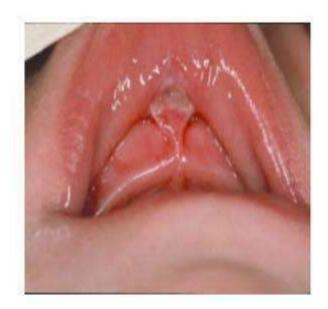

Torn Frenulum is pathognomonic sign of deliberate child abuse.

Yes its child abuse, Torn Frenulum is pathognomonic sign of deliberate child abuse &its unusual site for injury

(Q) Comment on pictures below from the scene:



1- car drift can imprinted as a contusion on victim & we can know the type of car by tier imprinting on street & may indicate speeding & may indicate under control driver (under effect of alcohol or drugs) &

2- foot shoe printed by blood on floor in crime scene, we can know the type of shoe & the size of foot & height of person by distant between tow shoes, there is a bullet indicate firing crime &

(Q) two differences bet ::

- hypostasis & bruises
- venous & arterial air embolism

					Bruise	Hypostasis
		Venous air embolism	Arterial air embolism	Incidence	Occur in living	Postmortem
	Incidence	Common	Less common	Site	Anywhere	Dependent
	causes	Open injuries (neck, chest);	Stab in chest communicating a bronchus with pulmonary vein	Skin	Accompanied by abrasions	intact
		During blood transfusion;			Swelling + color change	None
		Criminal abortion; Insuflation.		Pressure	Color not disappear	Color disappear
	P.M. picture	Puncture of right ventricle under water → air comes out	Puncture of Lt. ventricle under water → air comes out. beaded coronary & cerebral arteries.	Blood	The blood is extra-vascular (not washable and clotted)	The blood is intra-vascular (washable and fluidy)
				Cell infiltration	There is cellular infiltration	Absent

(Q) A- Describe A1 & A2 ?

B- Describe the x-ray, distant of firing, cause of death

C-which A1 or A2 cause the picture?



A1: Non rifled (sporting gun), Non automatic , Multiple missile firing (shots or pellets) & A2: Empty cartridge, Short (no neck), Automatic, rifled. 2multiple radio-opaque shadows of retained shots (pellets) Distance: (cannot be determined from X-ray) Causes of death: Severe acute hemorrhage Shock Fat embolism 3- A1

(Q) MCQ

- 1- What is a sure signs of drowning
- 2- Which of those are not immediate cause of death in criminal abortion

•1- Septic instrumentation is not immediate cause

2- Sure external signs:

A-Froth:

(Fine - White - Odorless _ increase)

B-Cadaveric spasm

of the hands on weeds, mud, sand, etc.

(Q) Any court will be punished for his crime? why?

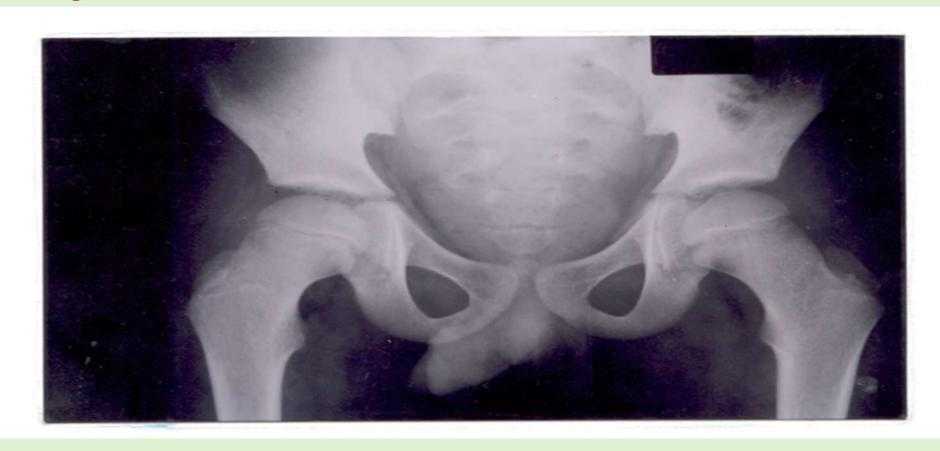

Juvenile court, because he is



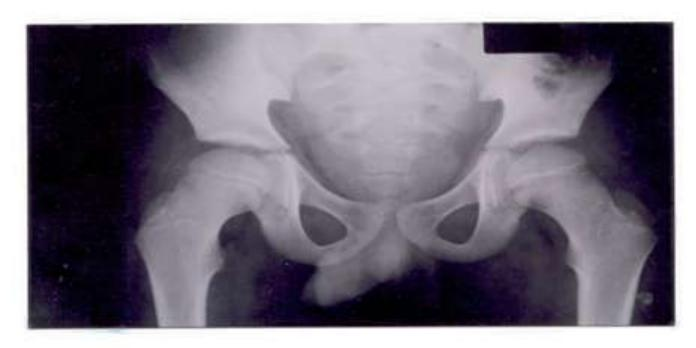

X-ray of pelvis showing that the age is above 6 years due to union of the inferior ramus of pubis with the superior ramus of ischium, and below puberty due to nonunion of the 3 bones (pubis, ischium and iliac bones) together at the acetabulum

(Q)

- A- N-acetylcysteine mechanism & Doses?
- **B-** causes of death in asphyxia ?
- C- cause of death in judicial hanging?

A- inhibition of prostaglandin, doses in pictures:below

N- Acetylcysteine (Mucomyst)

<u>Dosage</u>: 140 mg /kg loading ,followed by 70 mg / Kg every 4 hrs. for 17 doses

Route of administration: Oral

Side effects: Nausea, vomiting

N.B. Most effective if given within 8 hr of ingestion



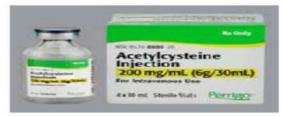

N- Acetylcysteine (Acetadote)

<u>Dosage</u>: 150 mg/kg over 1 hr, followed by 50 mg/ Kg over 4 hrs. followed by 100 mg/Kg over 16 hrs.

Route of administration: IV

Side effects: Anaphylactoid reactions (most commonly with loading dose)

CONTINUO: B-

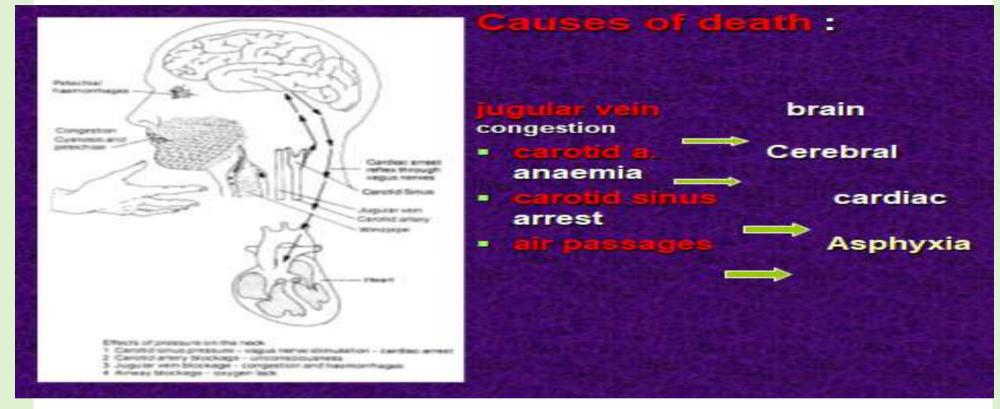

C- fracture dislocation of cervical spine

(Q) Write a Death certificate:

DM & Hypertension , falling suddenly on street , no sign of violence , multiple coronary blood thrombus ...

وظائف القلب والأوعية الدموية وذلك نتيجة جلطات متعددة في الشرايين التاجية للقلب وذلك نتيجة اصابته المزمنة بارتفاع ضغط

(Q) Write a wound



جرح قطعي مستعرض طوله 3 سم على الجهة اليمنى للوجه طرفه الوحشي يصل منتصف الأذن اليمنى الالة المسببة هي الة حادة, يشتبه بكسور بعظام الوجه و ... نزيف و تهتك بعضلات الوجه يعالج بخياطة الجرح و ضمادات وغيار و مصل مضاد ... التيتانوس ... التيتانوس

.. يلزمه صورة اشعة عادية لعظام الوجه و صورة مقطعية مدة الشفاء أقل من 20 يوم اذا لم تحدث مضاعفات & ويبقى . تحت الملاحظة 48 ساعة

Group B exam (mini osci)

Forensic medicine – 14/11/2019

لجنة الطب والجراحة

Done by: firas rabee

محاضرات الدكتور ايمن Wound:

سؤال خمس جروح اعطى نوعهم و الاداة المسببة

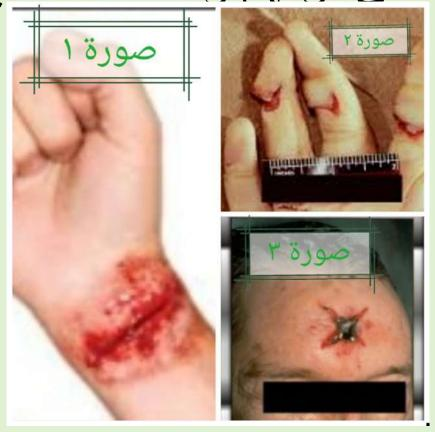

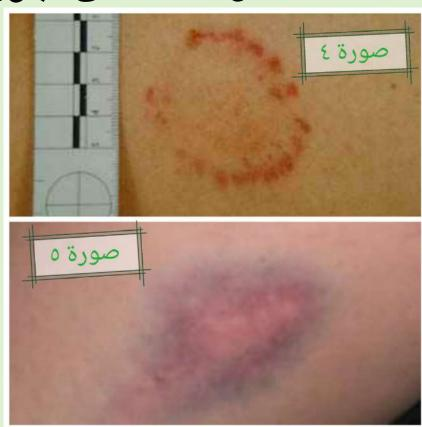

wound

- :
- 1) cut wound in wrist : suicidal : sharp instrument
- 2) defense wound : cut wound : sharp instrument
- 3) firearm injury : contact skin above bone : cruciate injury: firearm
- 4) bite abrasion : teeth
- 5)contusion (bruises): blunt object

Asphyxia

- 1)Diatom: sure sign of drowning
- help us to identify the site of drowning
- 2) type of asphyxia affect the neck from external :
- hanging, manual strangulation, ligature
- Strangulation
- 3)post immersion syndrom which name
- If victim survive it danger life by causing
- drowning Secondary
- 1-)inhalation pneumonitis 2-)bronchopneumonia
- 3-)pulmonary edema

Death report

السبب الرئيسي للوفاة: توقف حاد في الوظائف التنفسية نتيجة ورم ثانوي في الرئة • نتيجة ورم اولي في المثانة البولية

Wound report

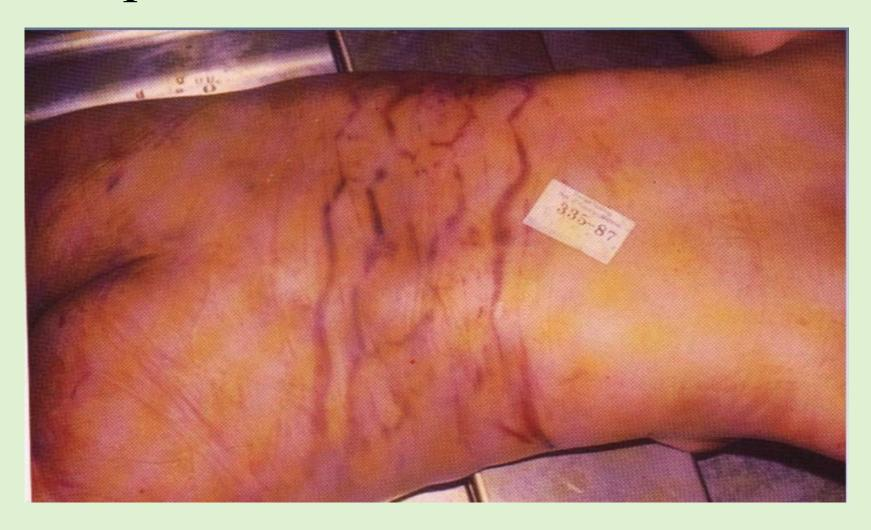

Post mortem changes

- Mention 2 situation simulate the rigor mortis and differentiate between them
- 1) cadaveric spasm: one group of muscle
- Voluntary muscle, anti mortem, after sever stimulation, contraction,
- Rigor mortis: all muscle in the body, voluntart and involuntary muscle, post mortem, after primary flaccidity, stifness
- 2) Cold stifness
- 3) Heat stifness

•

Post mortem

- 2 -) mcq:
- Not used in brain death diagnosis (flat EEG)
- Death time if rectal temperature 31 in winter(4 hours)

المهلاتوضيادرة

- 1) insecticide
- 2) methanol
- 3) N acetylcystine
- 4) sulforic acid
- A) contraindication of emesis
- B) blindness
- C) metabolic acidosis
- D) 8 hours
- E) choline estrase
- •1>e, 2>b and c,3>d, 4>a

Firearm



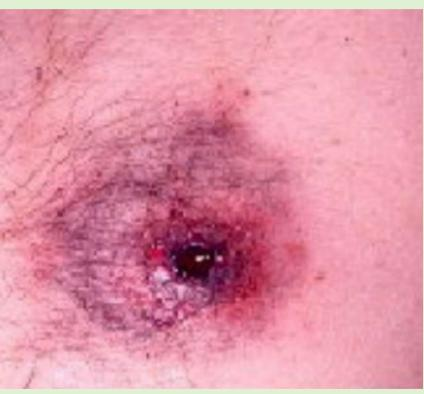

Firearm

- A1) shot gun, non rifle, non automatic
- A2) rifle, short, automatic
- Inlet of rifled gun, small rounded inverted with association
- Distance : close rang
- Cause of death :1 hemorrhage
- 2 shock
- 3 according to site

كانت صورة وحدة فيها two findidng السؤال و الجواب في السلايد اللي بعده

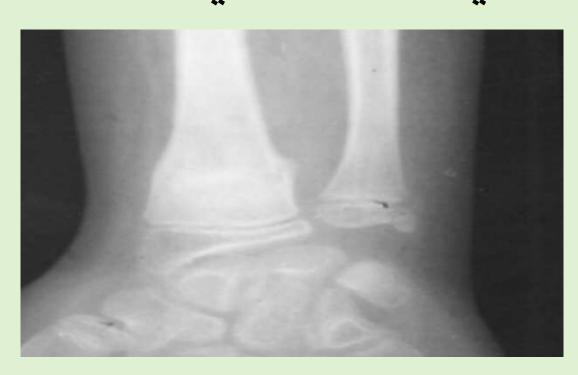

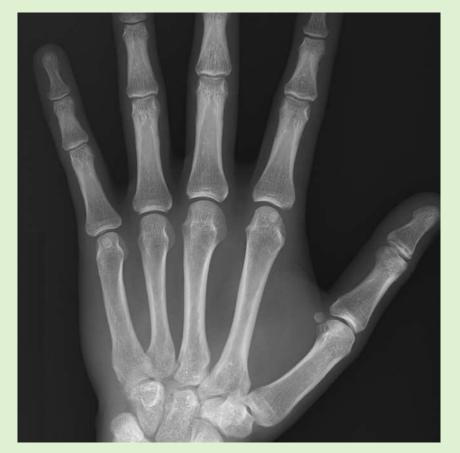

الدكتور ميلاد ID

- •X ray of hand to female
- •Showing 1-)non union ossification center in distal end of radius an ulna (the age below 18 because she female)
- •2-) union of metacarpals and phalanges

- 1-)the female can give her consent ?why?
- No, because she lower than 18 years
- •2-) you executed the person who raped her? Why? No because she above 15 years

ID

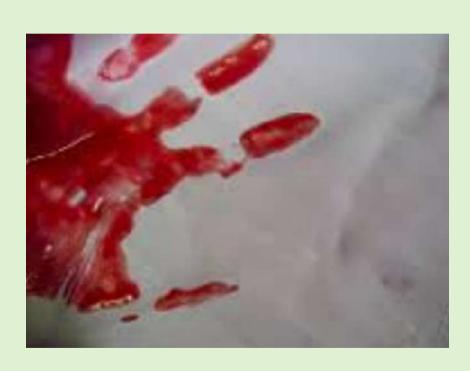

- •Is the picture latent
- •print ?why?
- •False because we didn't use any special measurement to see the print

ID

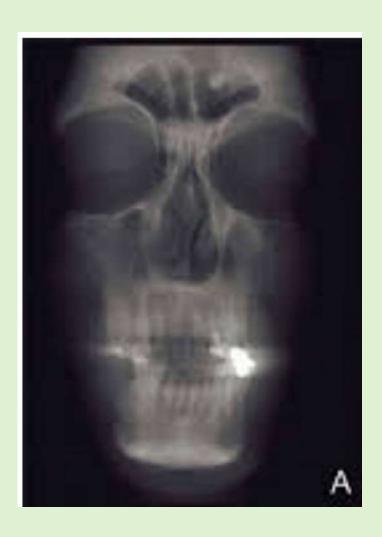

- •Mention two individual print from picture?
- •1-) Frontal sinus print
- •2-) Dental print

organophosphorus

- •Mention two different between parathion and campmate
- •1-) parathion: irreversible cholin esterase inhibitor
- treated by oximes
- •
- •

- •2-) campmate : reversible cholin
- •esterase inhibitor
- Not treated by oximes

Abortion

Legal precautions before therapeutic abortion:

- A written consent of the woman and her husband should be obtained.
- Written reports from two specialists should include the woman's condition and should state that the continuation of pregnancy endangers her life.
- The operation should be performed only in a hospital.
- 4) The operation should be performed only by a specialist i.e. obstetrician.
- Reports and details of all what was done should be kept in the files of the hospital.

Mini osce GROUP A

- Definition of brain stem death, criteria of certification, medicolegal importance:
- 1-irreversible cessation of brain stem functions.
- 2- *Patient must be in deep coma
- * The patient must be on mechanical ventilation
- * A firm diagnosis of the basic pathology must be available
- * Rectal temperature must be above 35°C
- 3- organ transplantation

- Choose the correct answer:
- 1- bridging can differentiate between : cut and lacerated wounds

- 2- not sure sign of death: rapid cooling of the body
- 3- first permanent tooth to erupt : 1st molar

• 4- causes of post-immersion syndrome except : asphyxia

• Death certificate for pregnant women had sever uterine hemorrhage she also had hemophilia .

•

Station 4:

• Pictures of inlet and outlet for bullet injury in the abdomen she asked if we can know the distance and why?

- identification :
- •1- age
- •2- court

- •Complete:
- •Cut wound look like lacerated one in (axilla or groin)
- •Lacerated look like cut in (scalp)

• Wound report

Station 7

Acetaminophen: dosage

Station 8

4 differences between postmortem strangulation and hanging

• Differential diagnosis of co poisoning (4)



MCQ 2020

Done by : abrar sarairah Yara makawi

1-The following are true regarding hypostasis except:

- a)Sure sign of death.
- b)Give idea about the position of the body at death.
- c)Could give idea about if the body position has changed after death.
- d)May help in estimation the cause of death.
- e)Help in estimation time of death after 3 days of death.

2-The following may cause death of organophosphate intoxicated victims except.

a)peripheral respiratory failure.

- b)Central respiratory failure.
- c)Dehydration.
- d)Dysrhythmia.
- e)Crush syndrome.

3-The following are considered as conditions of true consent in rape except.

- a)Sane.
- b)Full conscious.
- c)No fraud.
- d)No thread.
- e)Above 16 years old.

4-In non rifled weapons, crenated (rat-hole) lesions are seen at a distance of:

- a) 15 cm 2 m.
- b)0 15m.
- c)2 4m.
- d)More than 4 m.
- e)Contact firing.

5-Regarding the age of 15,the following are true except:

- a) The age of fusion of medial epicondyle of humerus.
- b) The age of marriage of girls IN Jordan.
- c) No execution of criminal if he is below 15.
- d)In rape of female less than 15, the assailant will be executed.
- e)Persistance of Y shaped suture in acetabulum.

6- Manual strangulation is called:

- a)Hanging.
- b)Throttling.
- c)Smothering.
- d)Stagnant asphyxia.
- e)Crushing asphyxia.

7- Carbon monoxide is silent killer as it is characterized by the following except:

- a)Odorless.
- b)Non irritant.
- c)Tasteless.
- d) Easily detected.
- e)Cause rapid loss of conscious.

8-Rectal temperature does nit appreciably fall till what time after death:

- a)15-30 minutes.
- b)30-60 minutes.
- c)60-120 minutes.
- d)90-120 minutes.
- e)120-150 minutes.

9-Emesis is contraindicated in the following conditions except:

- a)Comatosed.
- b)Epilepsy.
- c)Corrosives.
- d)Hydrocarbons.
- e)Salicylates.

10-Odourless fine foam from a cadaver suggests:

- a)Putrefaction.
- b)Hanging.
- c)Antemortem drowning.
- d)Postmortem submersion.
- e)All given answers are correct.

11-Briding tissues in wound are present in:

- a)Cut wound.
- b)Stab wound.
- c)All blunt force injuries
- d)Lacerated wound.
- e) All sharp force injures.

12-The following could differentiate between rigor mortis and cadaveric spasm except:

- a)Both occurs in all victims.
- b)The type of affected muscles.
- c) The nature/mechanism of the process.
- d)Time of appearance.
- e)Circumstances of death.

13-Physiological antidotes act by?

- a)Destroying the poison.
- b)Antagonizing poison after absorption.
- c)Preventing the absorption.
- d)Excreting the poison.
- e)Metabolizing the poison.

14-The main line of treatment of acute ethanol intoxication is:

- a)Methanol.
- b)Sodium bicarbonate.
- c)GIT decontamination.
- d)Supportive treatment.
- e)Antidote therapy.

15-In the estimation of age of a person more than 25 years old, the following are true except:

- a)Fusion of skull sutures could be used.
- b)Gustafson's formula could be helpful.
- c)Less accurate estimate is obtained.
- d)Wide rane of years is used.
- e)Iiiac cert fusion is helpful.

16-Criteria of moist burn (scald) od child abuse doesn't include:

- a)Stripped pattern.
- b)Clear cut line of immersion.
- c)Burns in unlikely sites.
- d)Involvement od body creases.
- e)Usually bilateral in lower limbs.

17-Person died from a stab wound in the aorta, in winter. His rectal temperature was 13 °C. The post-mortem interval is:

- a)2 hours.
- b)3 hours.
- c)4 hours.
- d)8 hours.
- e)10 hours.

18-To estimate the age of male around 21 years old, X-ray should be done on:

- a)Head of humans.
- b)Head of femur.
- c)Lower end of femur.
- d)IIiac crest.
- e)Wrist joint.