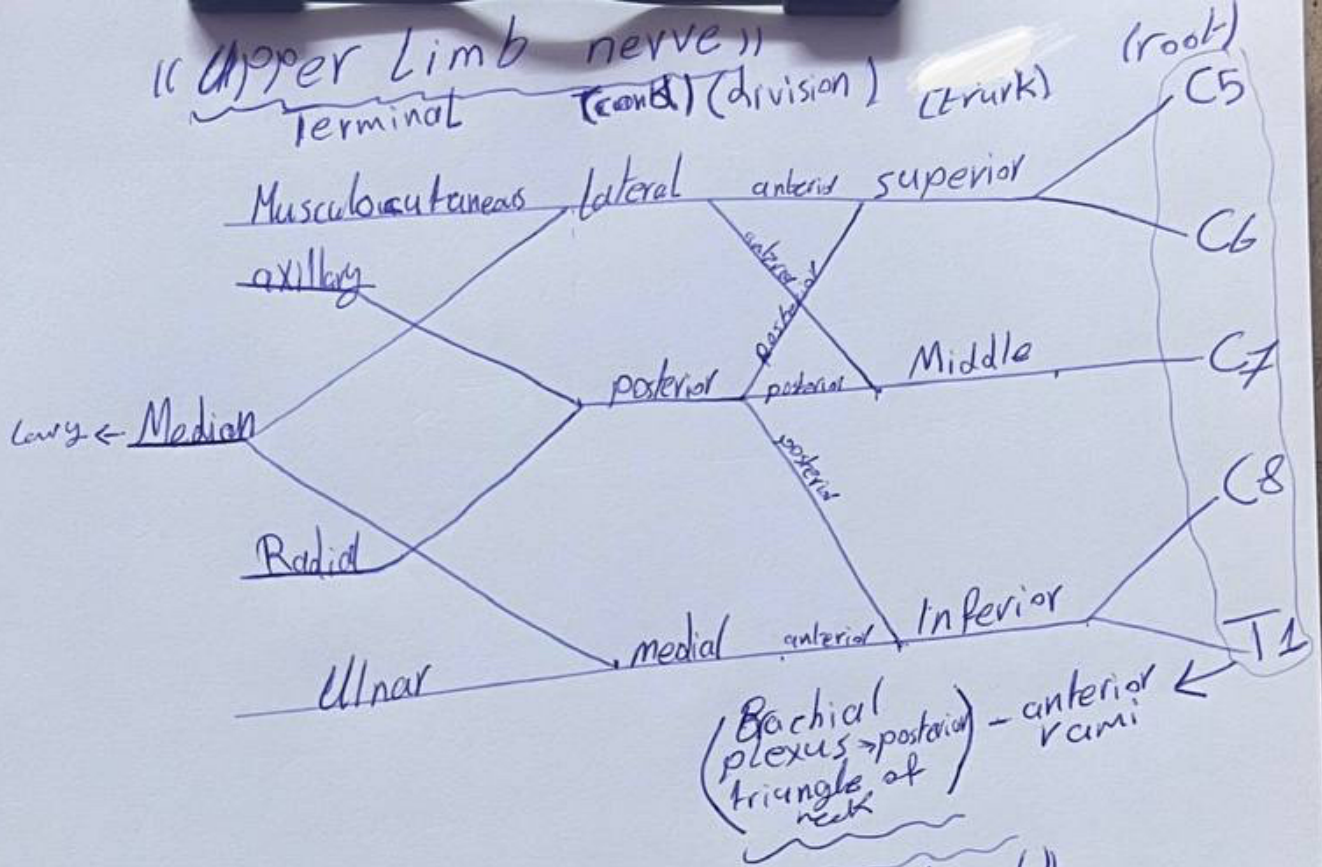
Arteries of the upper limb



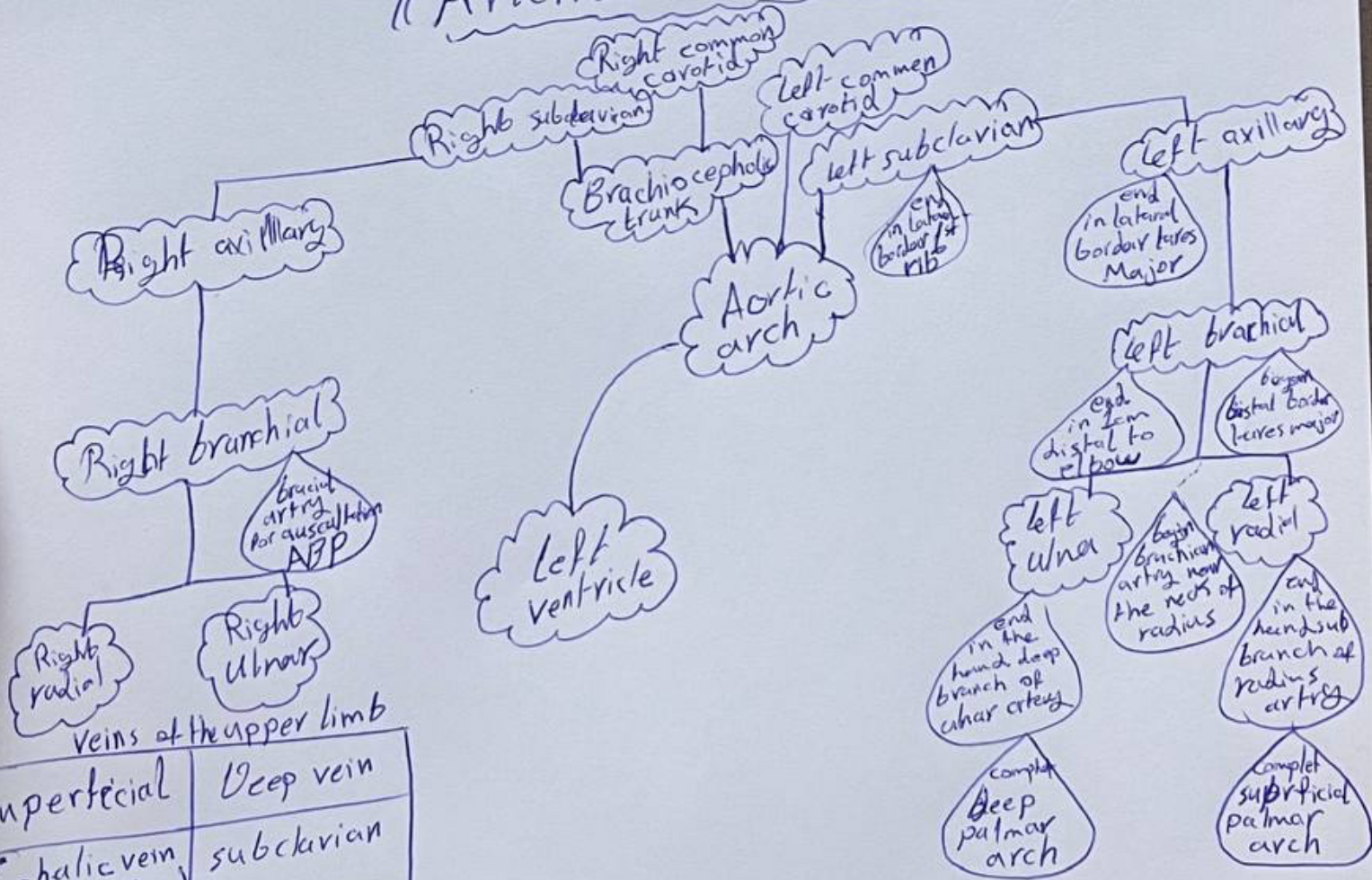

Veins of the upper limb

superficial	Deep vein
Cephalic vein (lateral to biceps)	subclavian
Basilic vein (medial to biceps)	Axillary
medial cubital (connecting 1 & 2) (front of elbow)	Brachial

(Nerve lower limb)



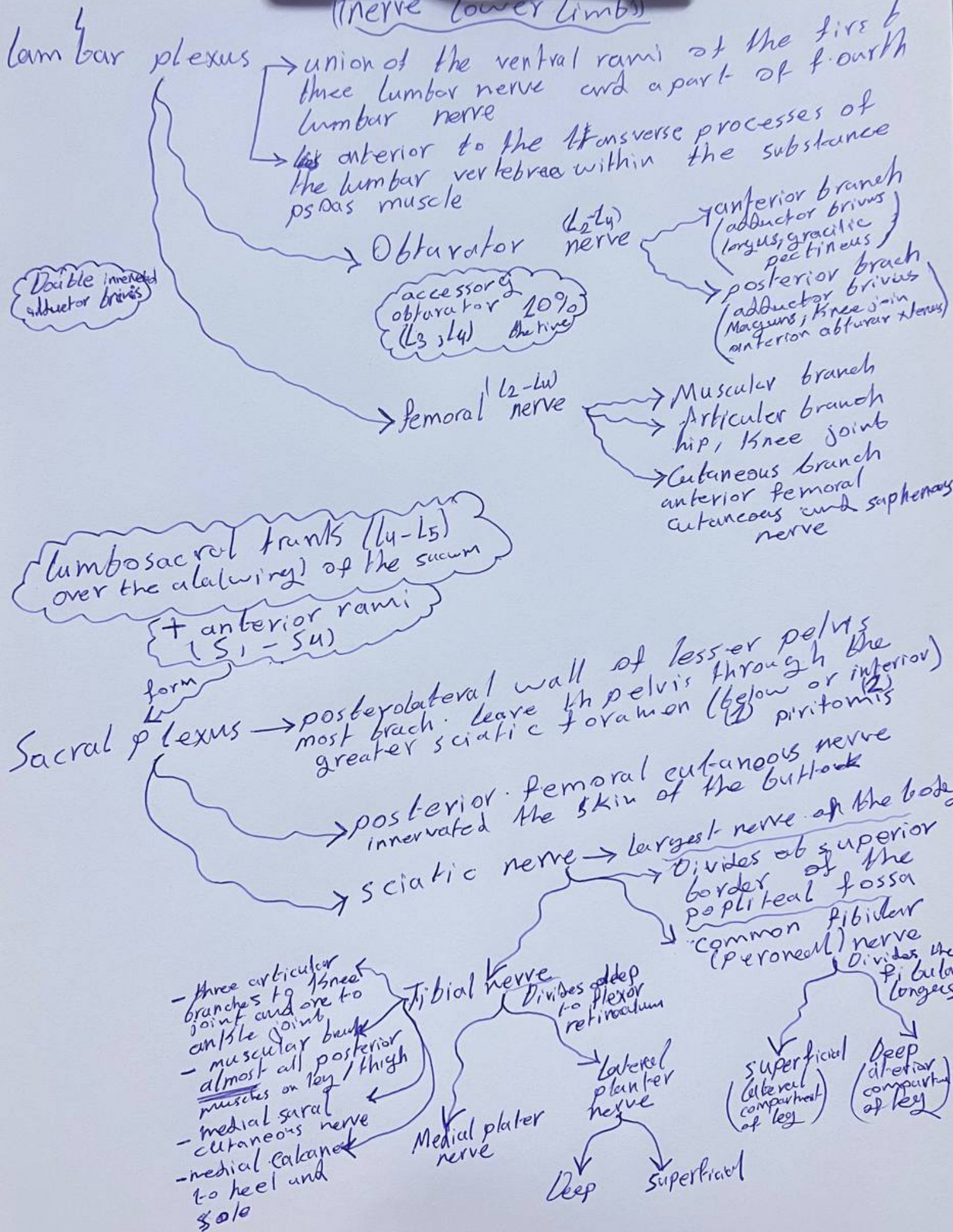

((Blood vessels of the lower limb))



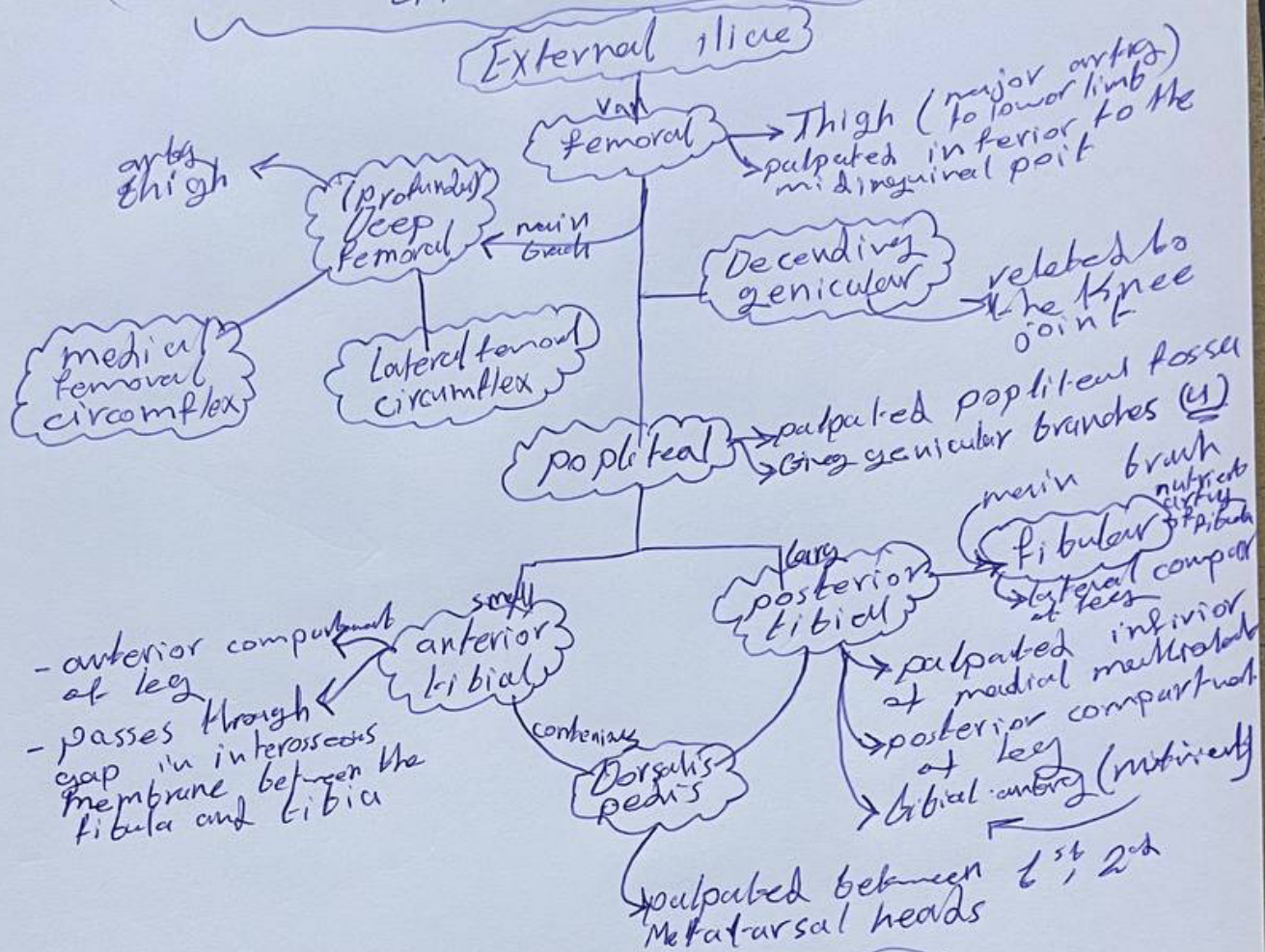

((Lower limb veins))

