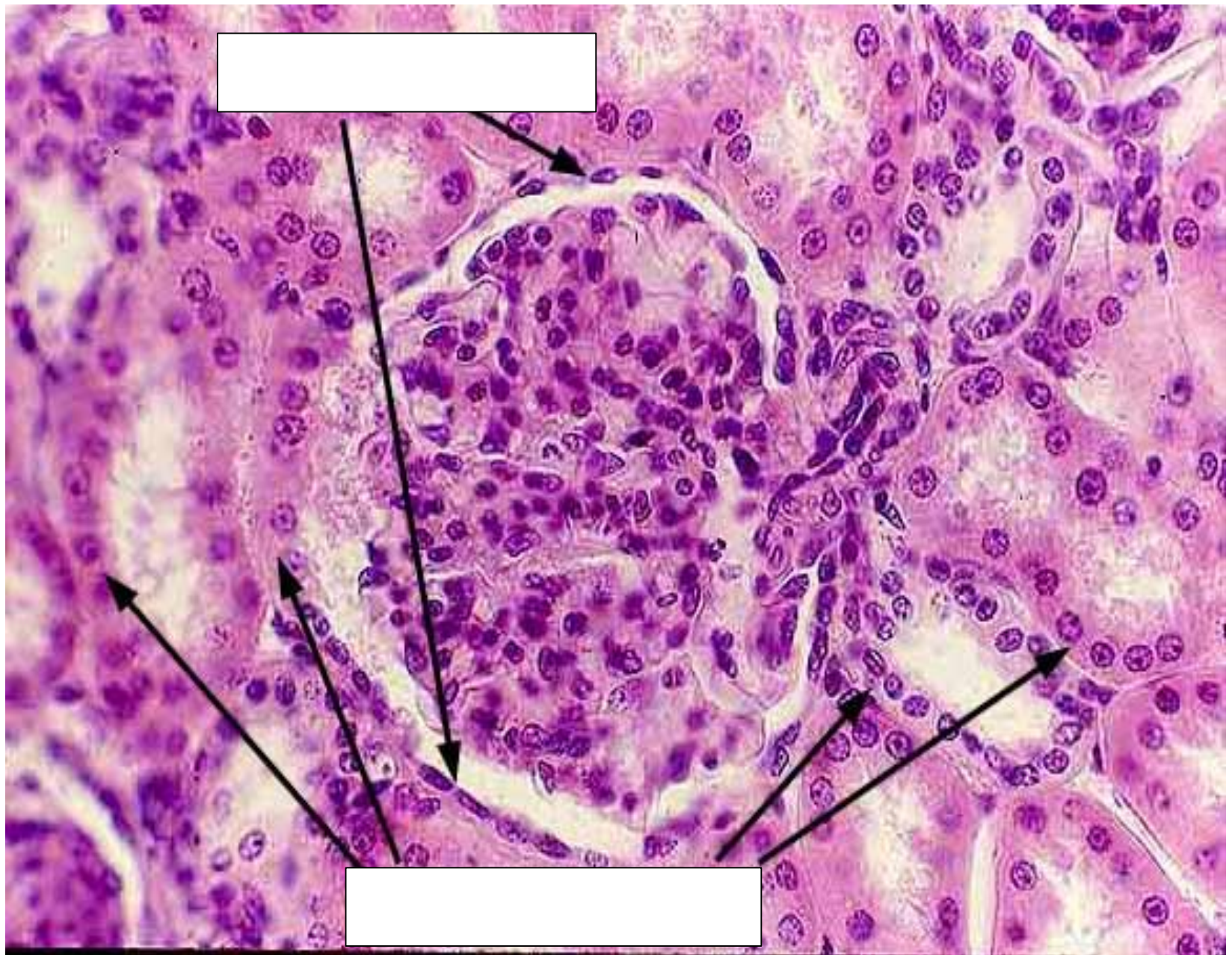
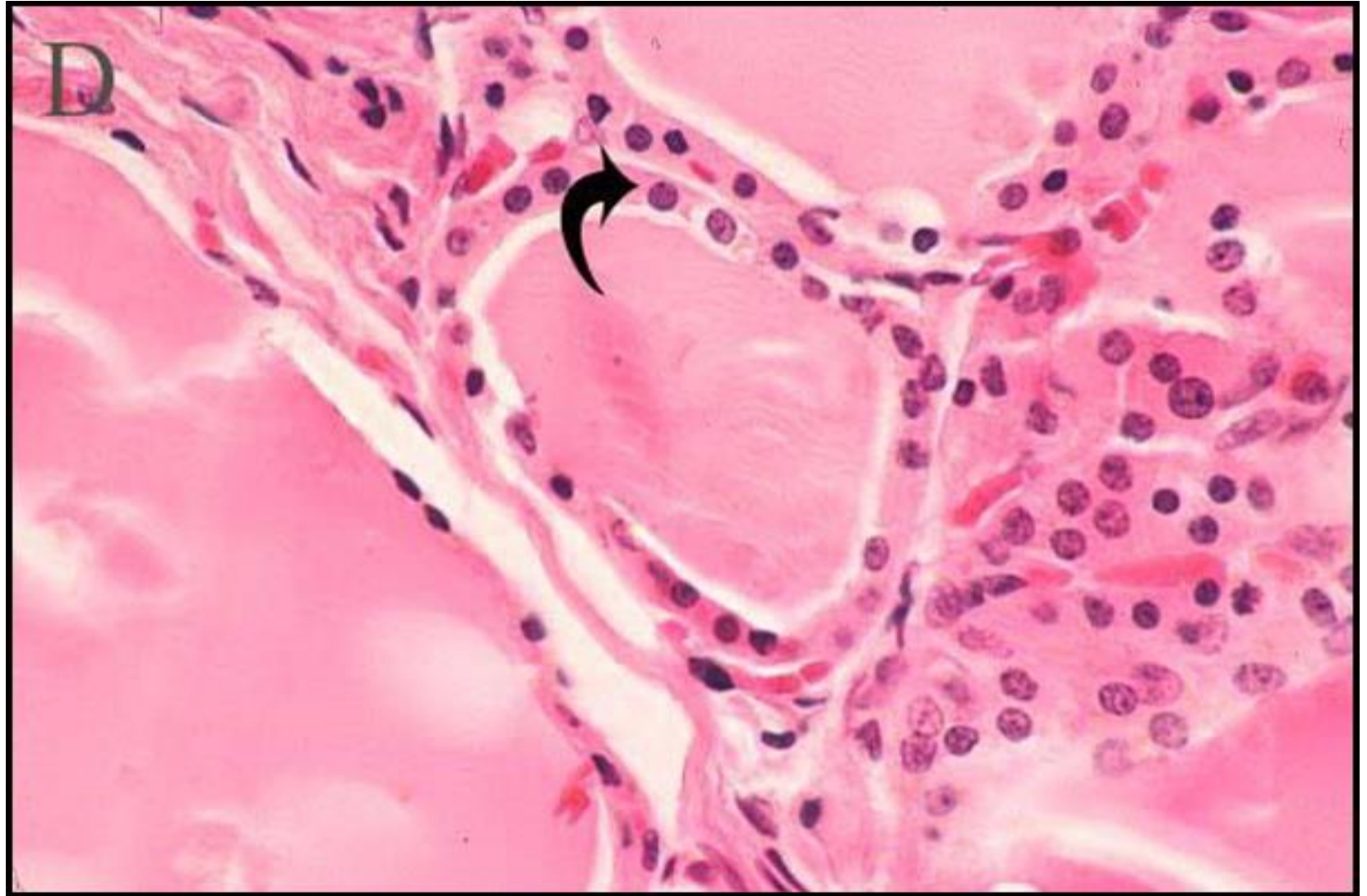
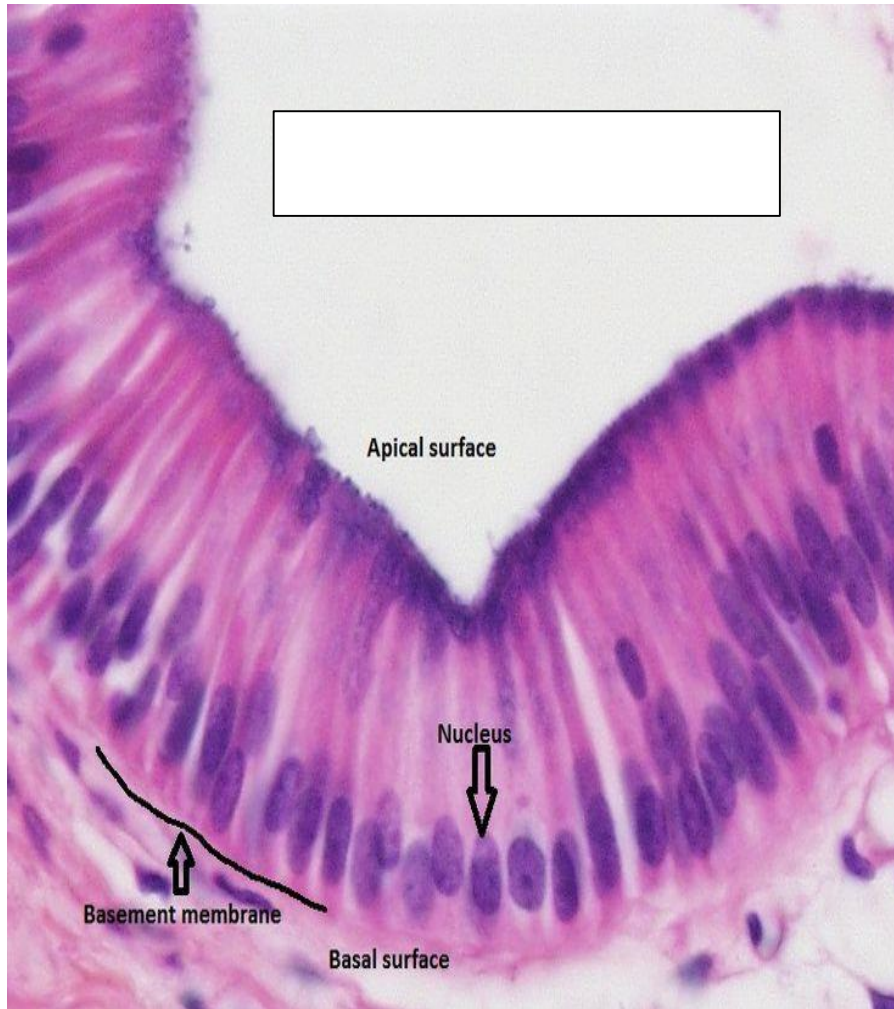
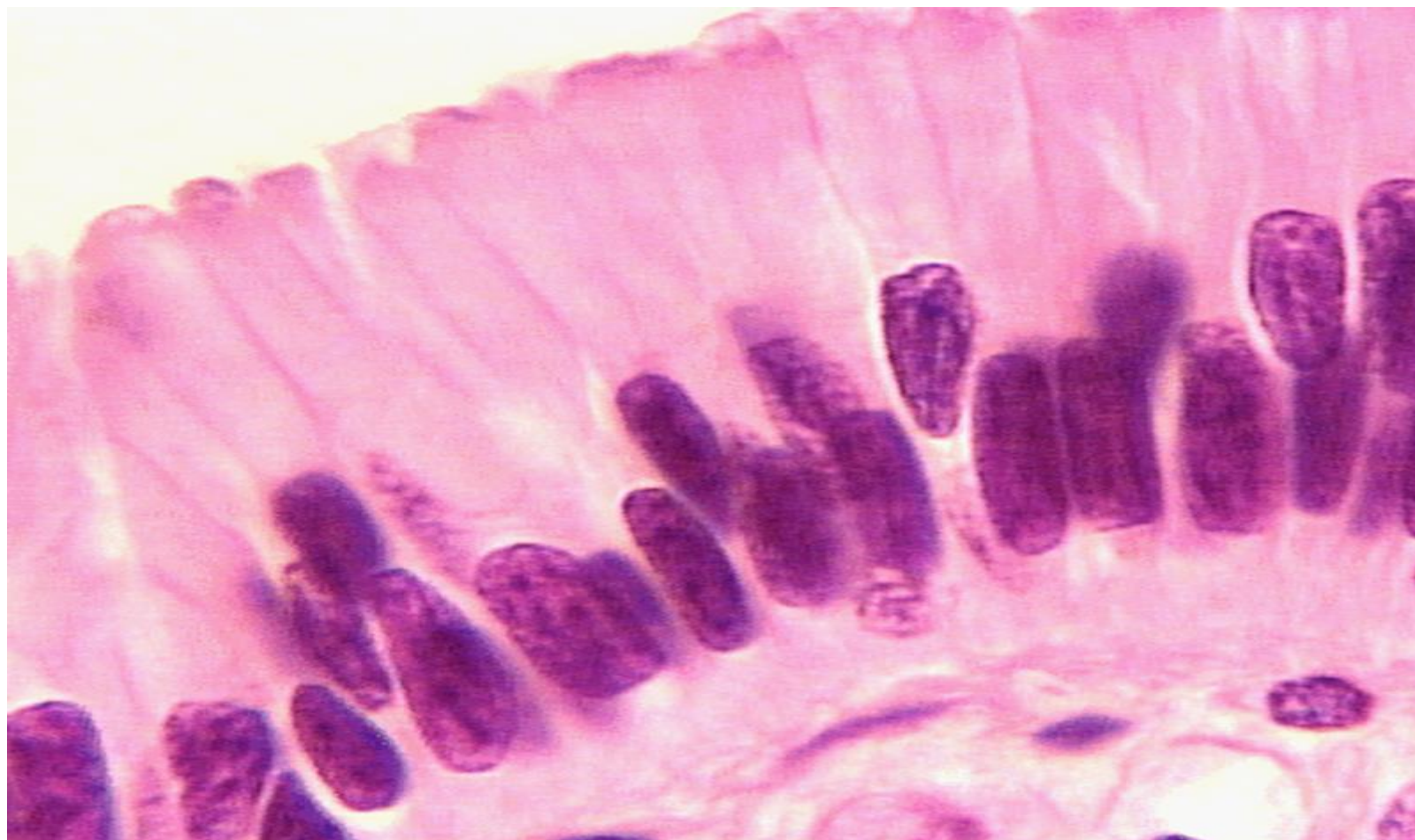
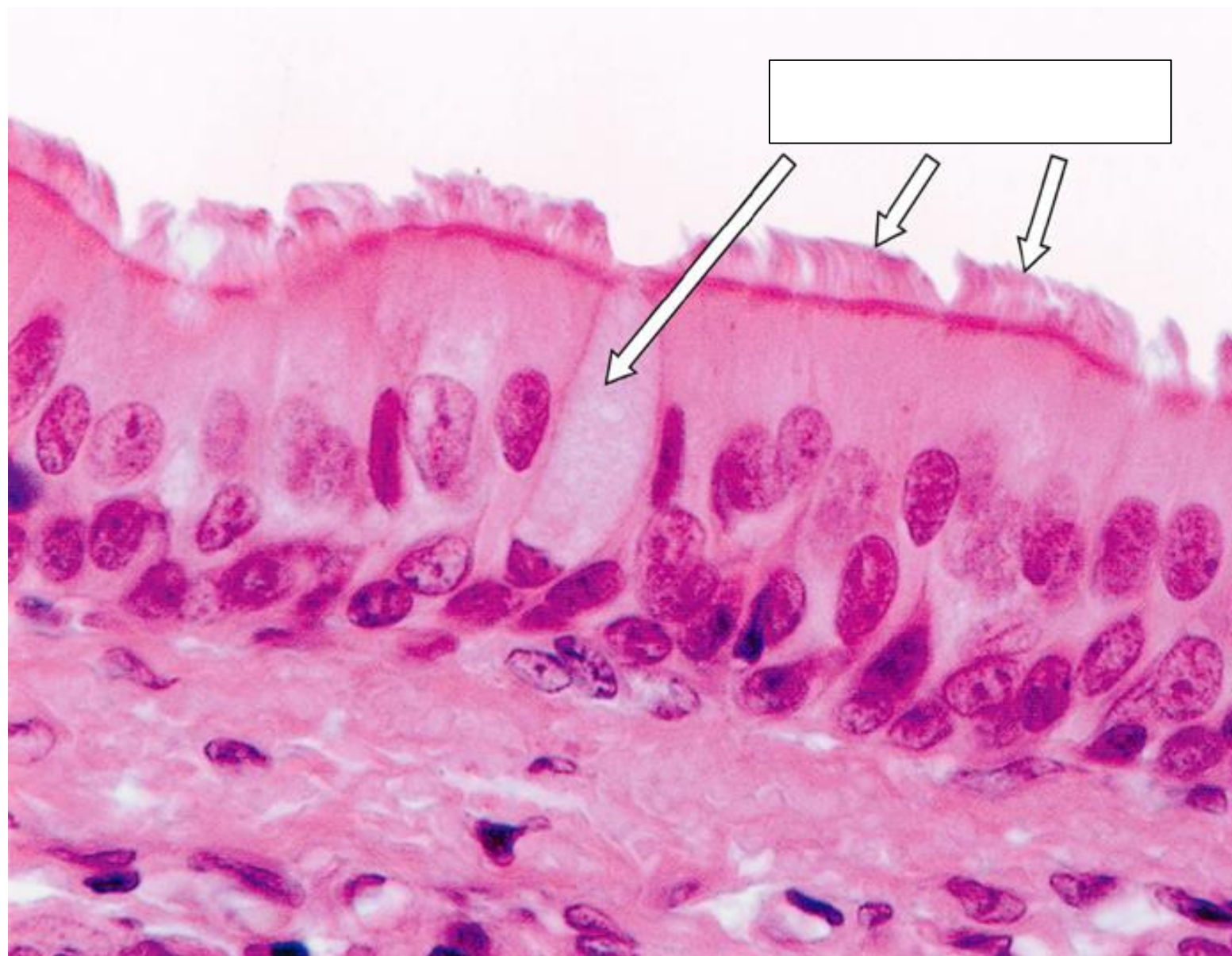




Epithelium



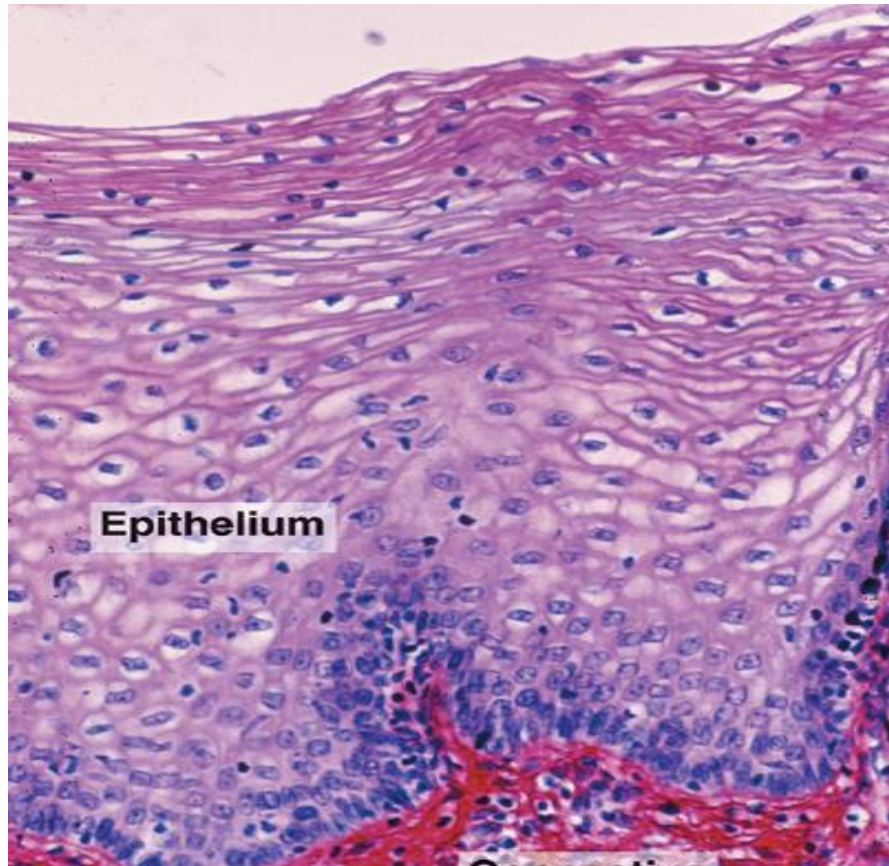

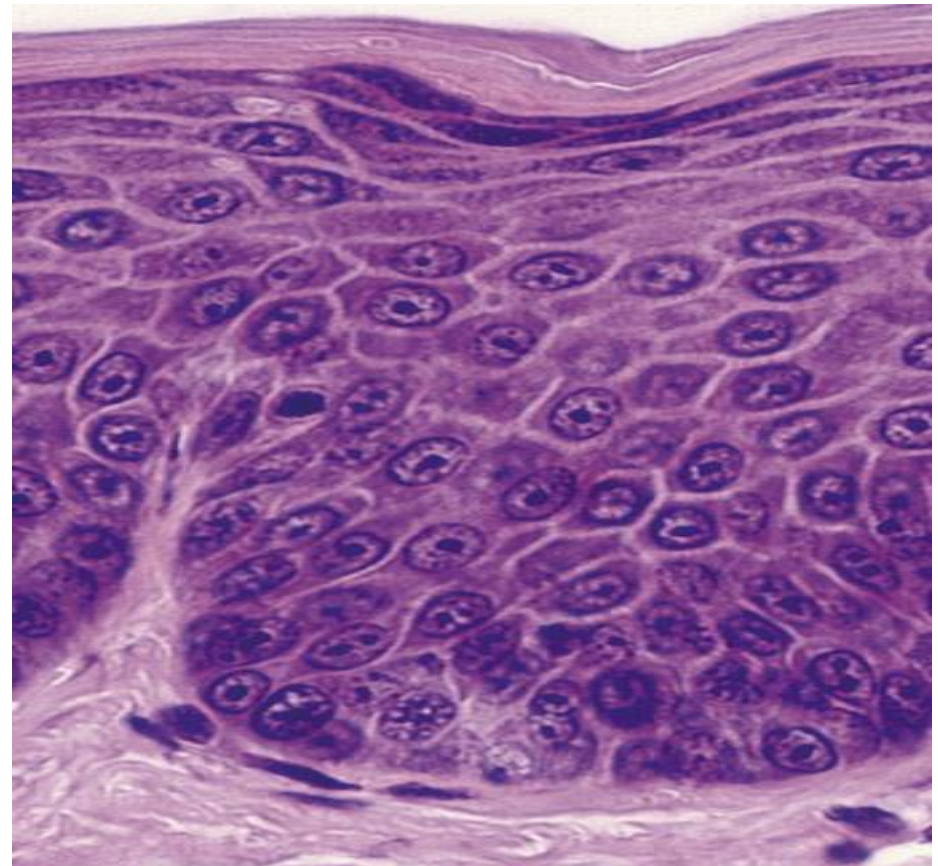

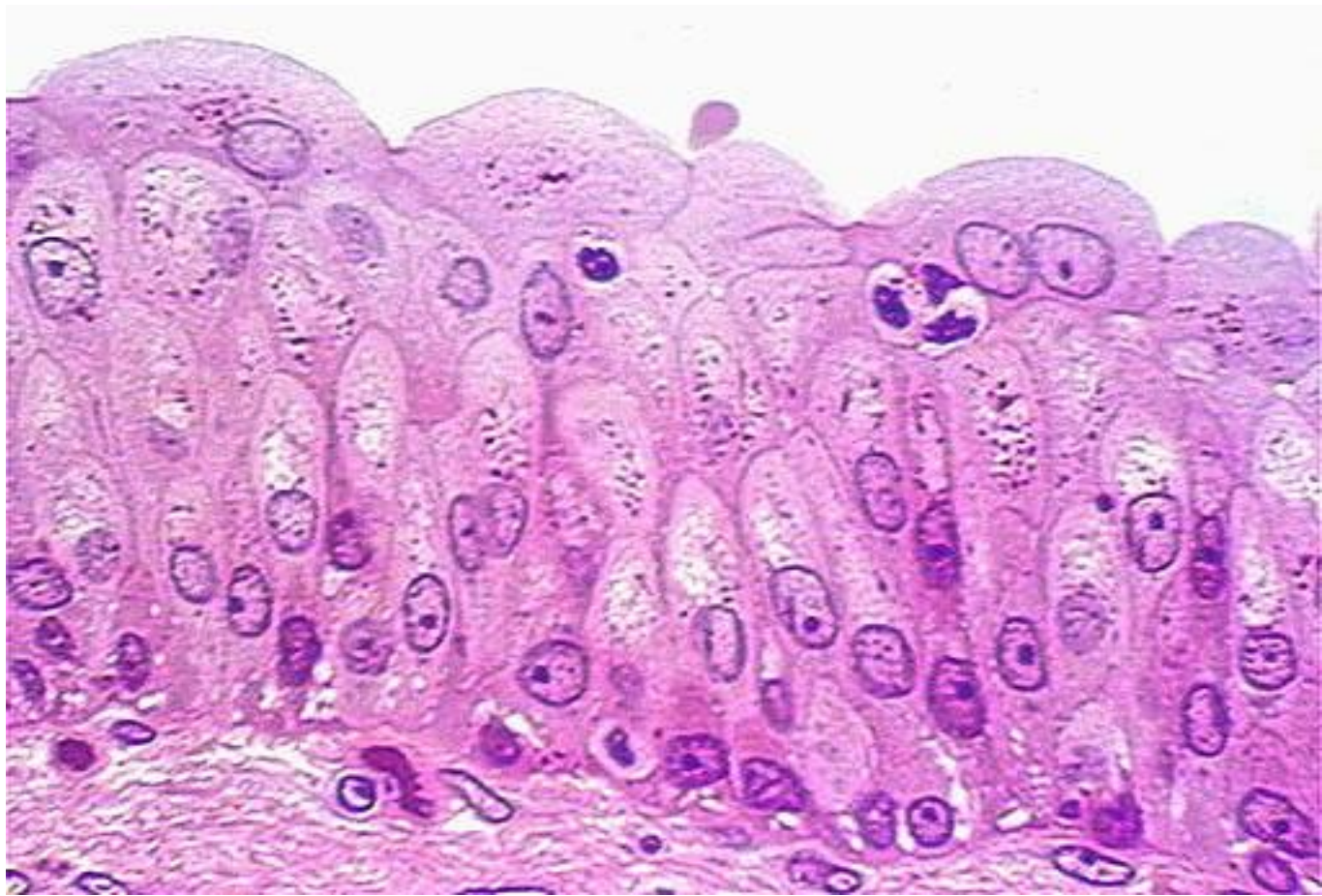

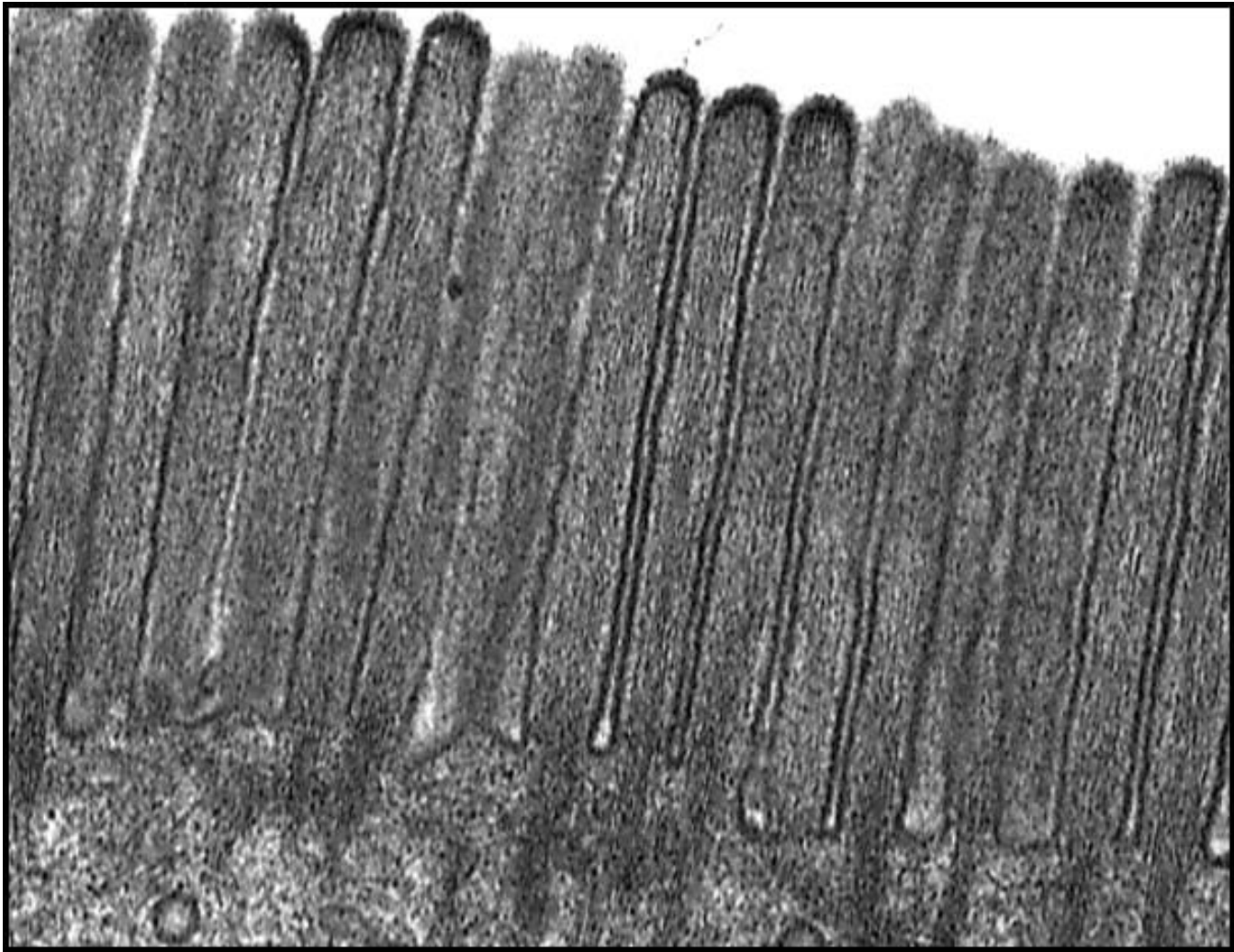

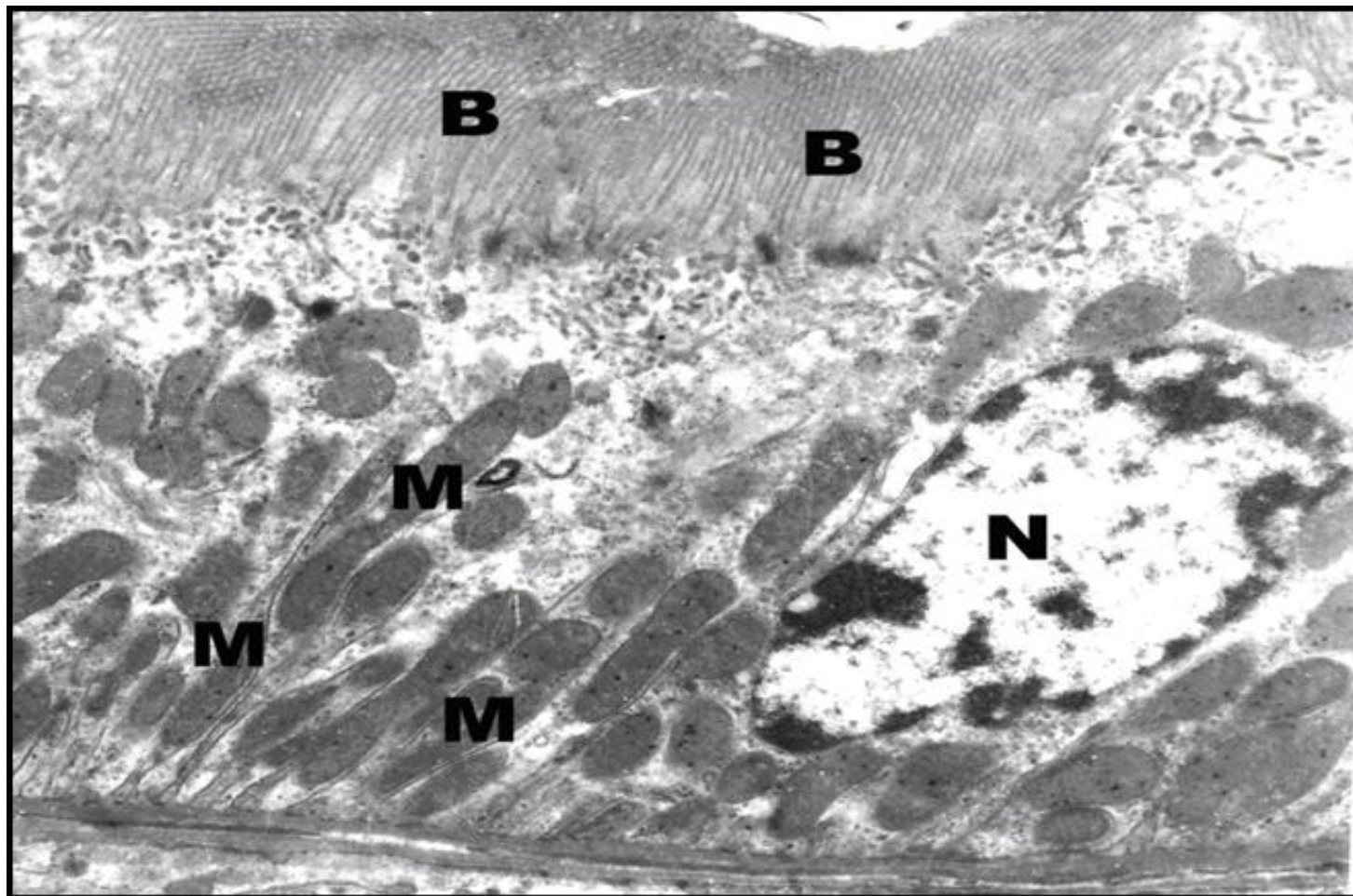

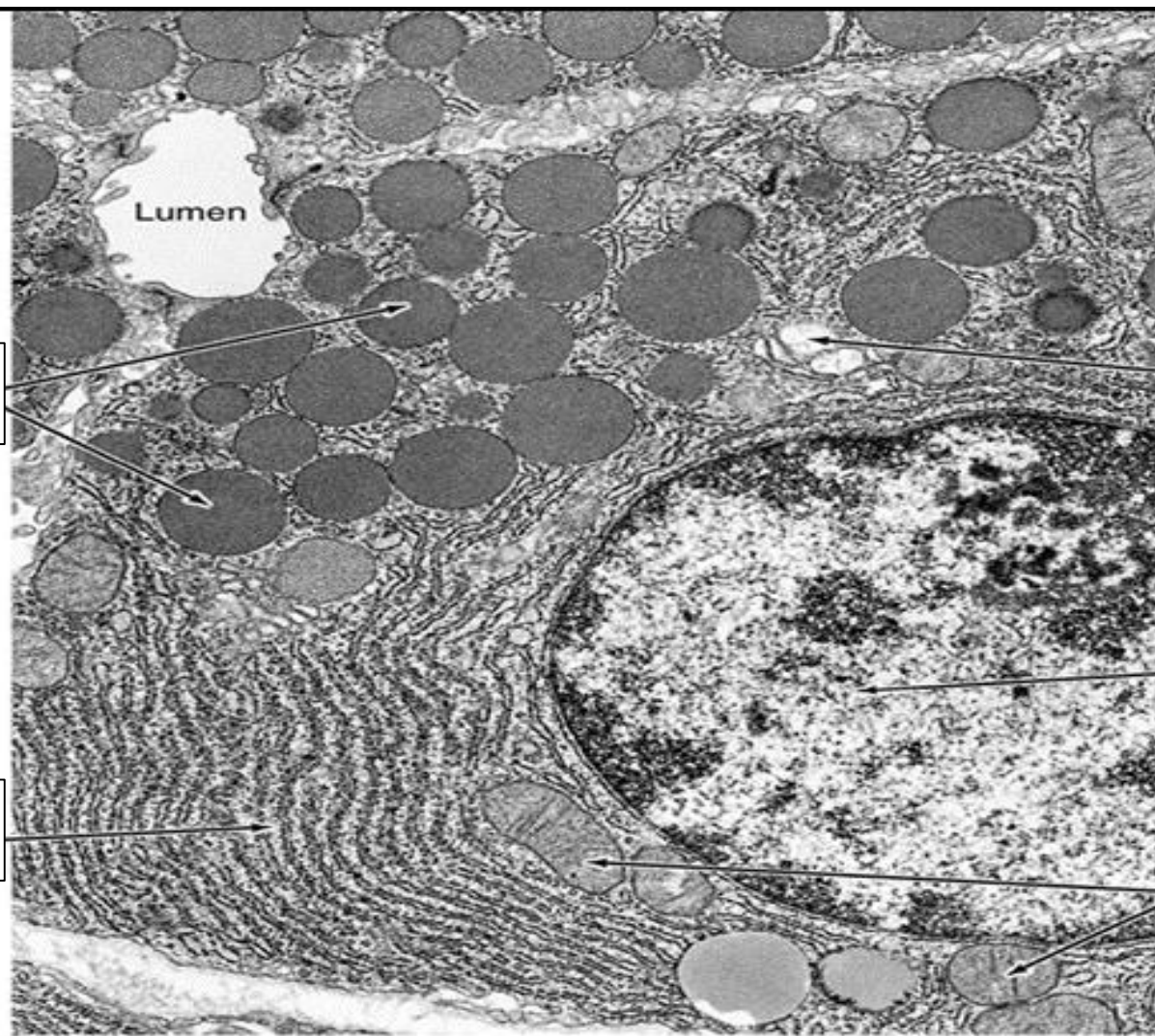

Lumen

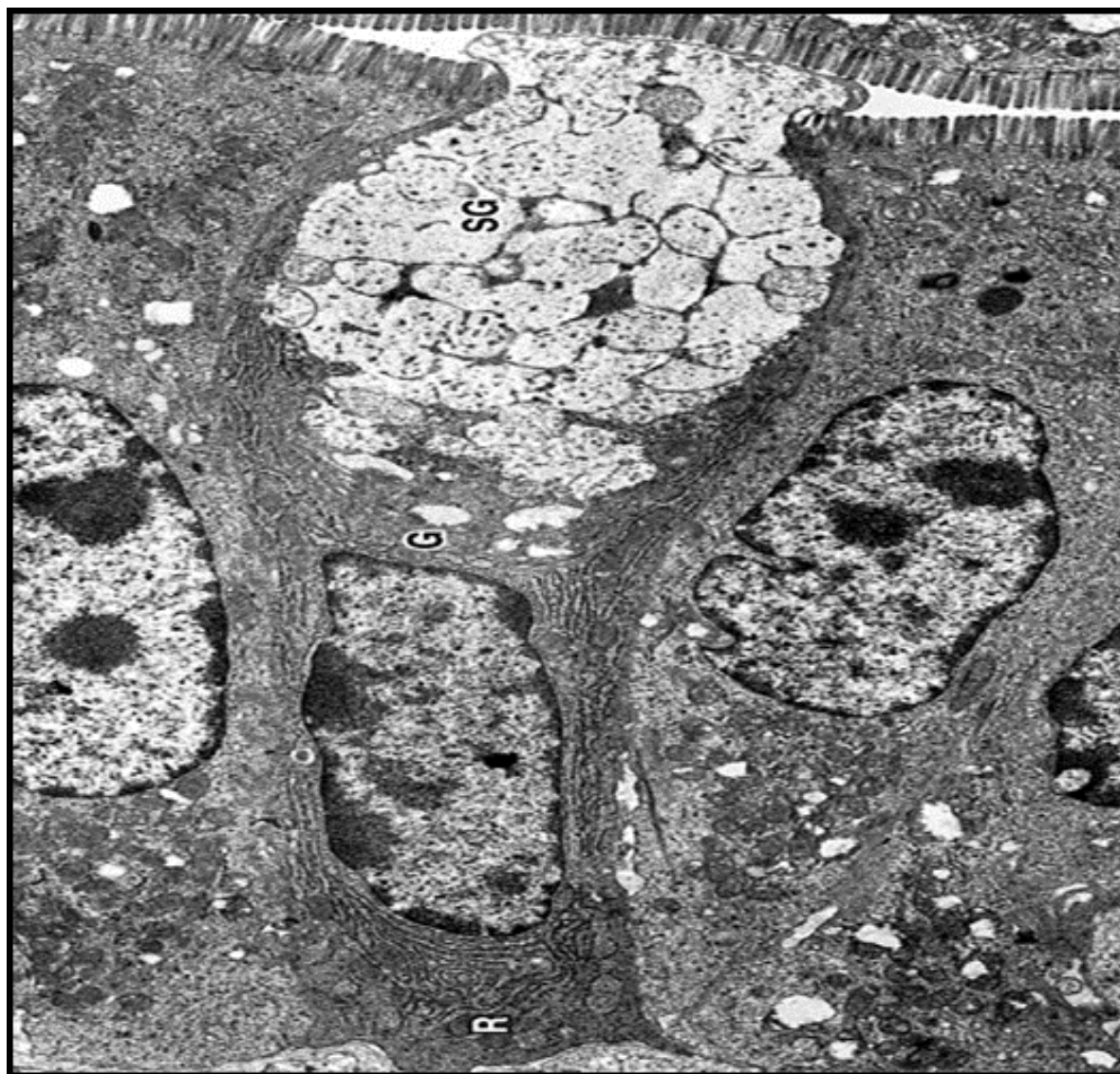

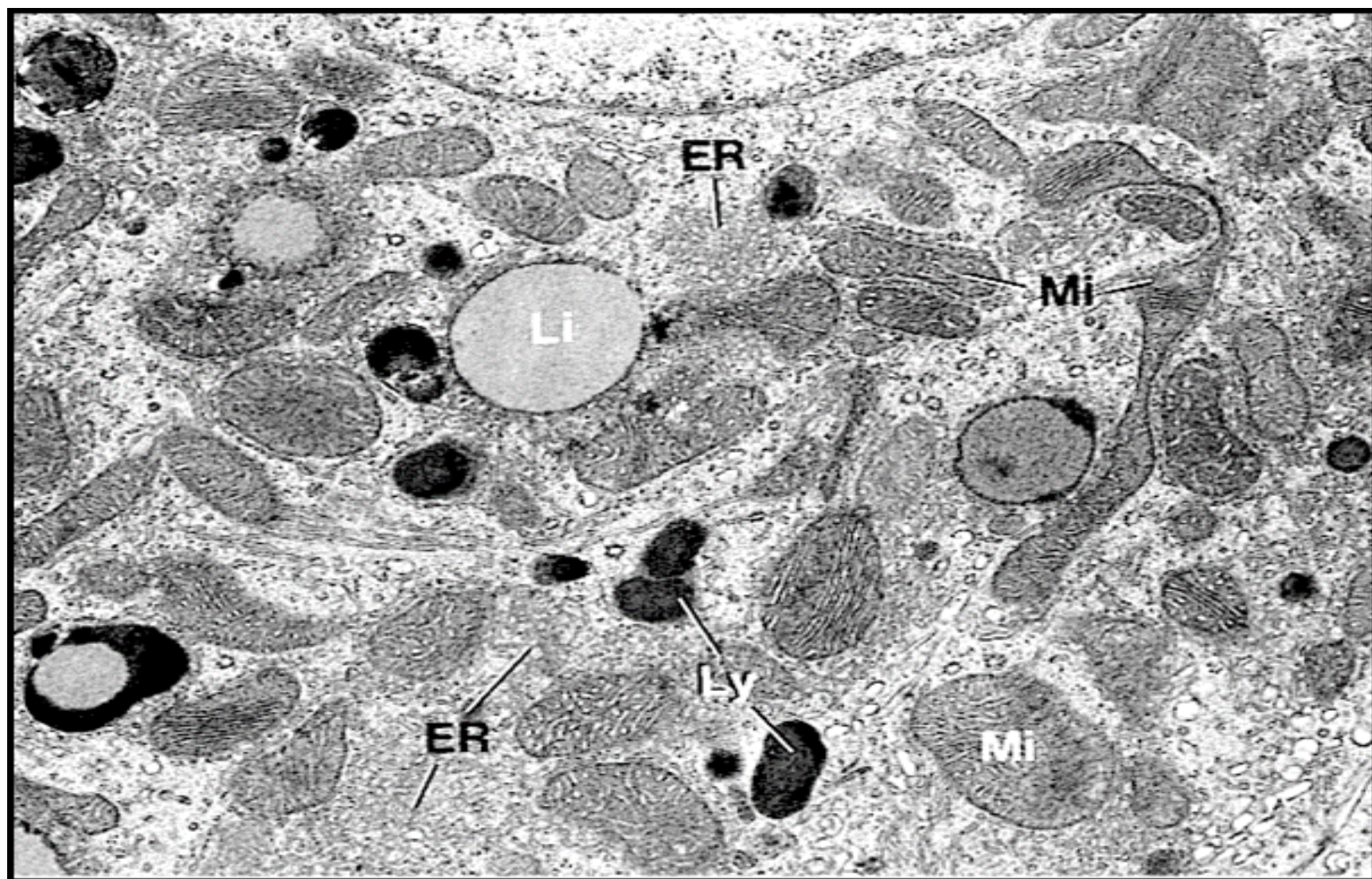

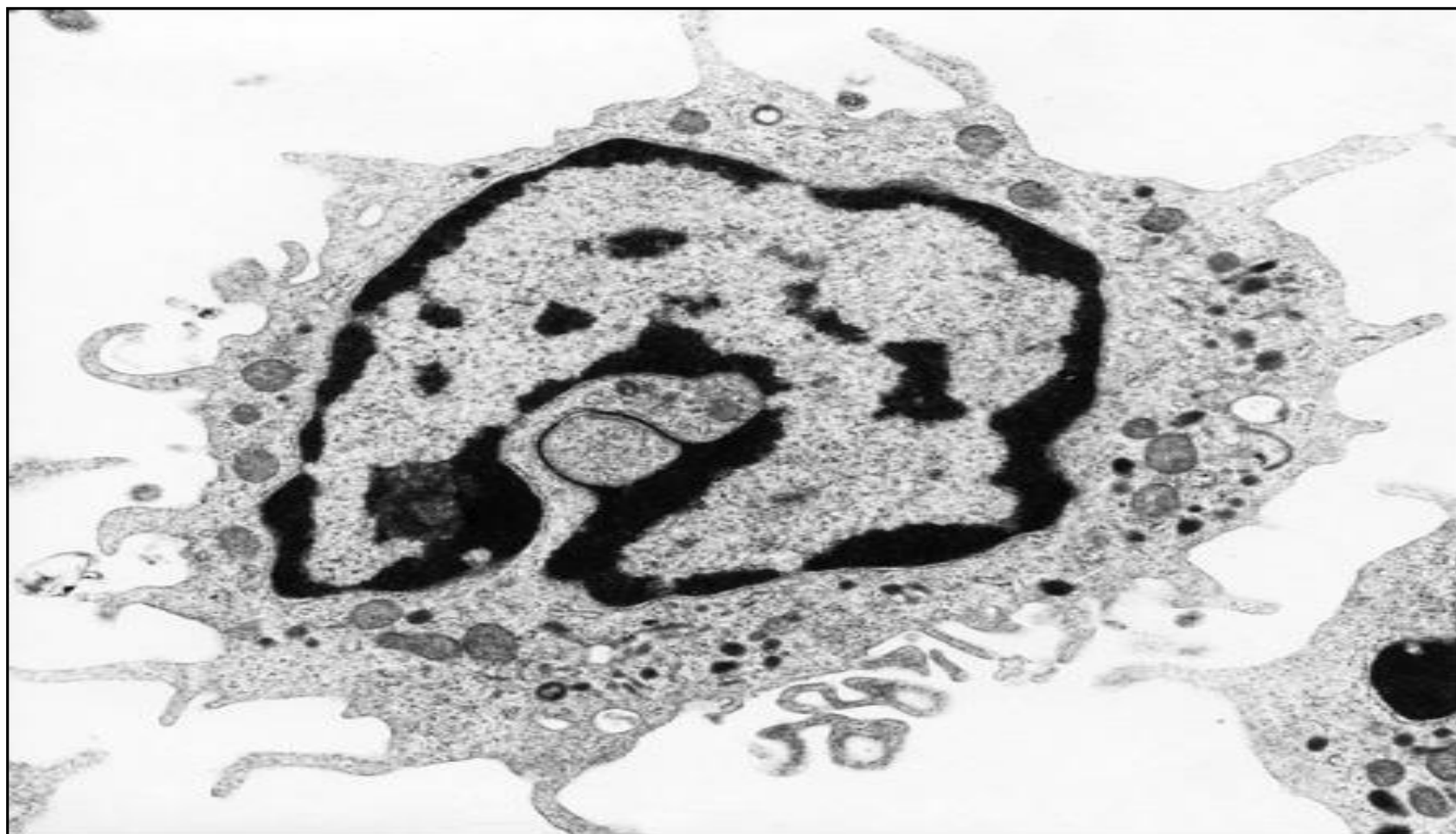

Source: Lichtman MA, Shafer MS, Felgar RE, Wang N:
Lichtman's Atlas of Hematology: <http://www.accessmedicine.com>
Copyright © The McGraw-Hill Companies, Inc. All rights reserved.

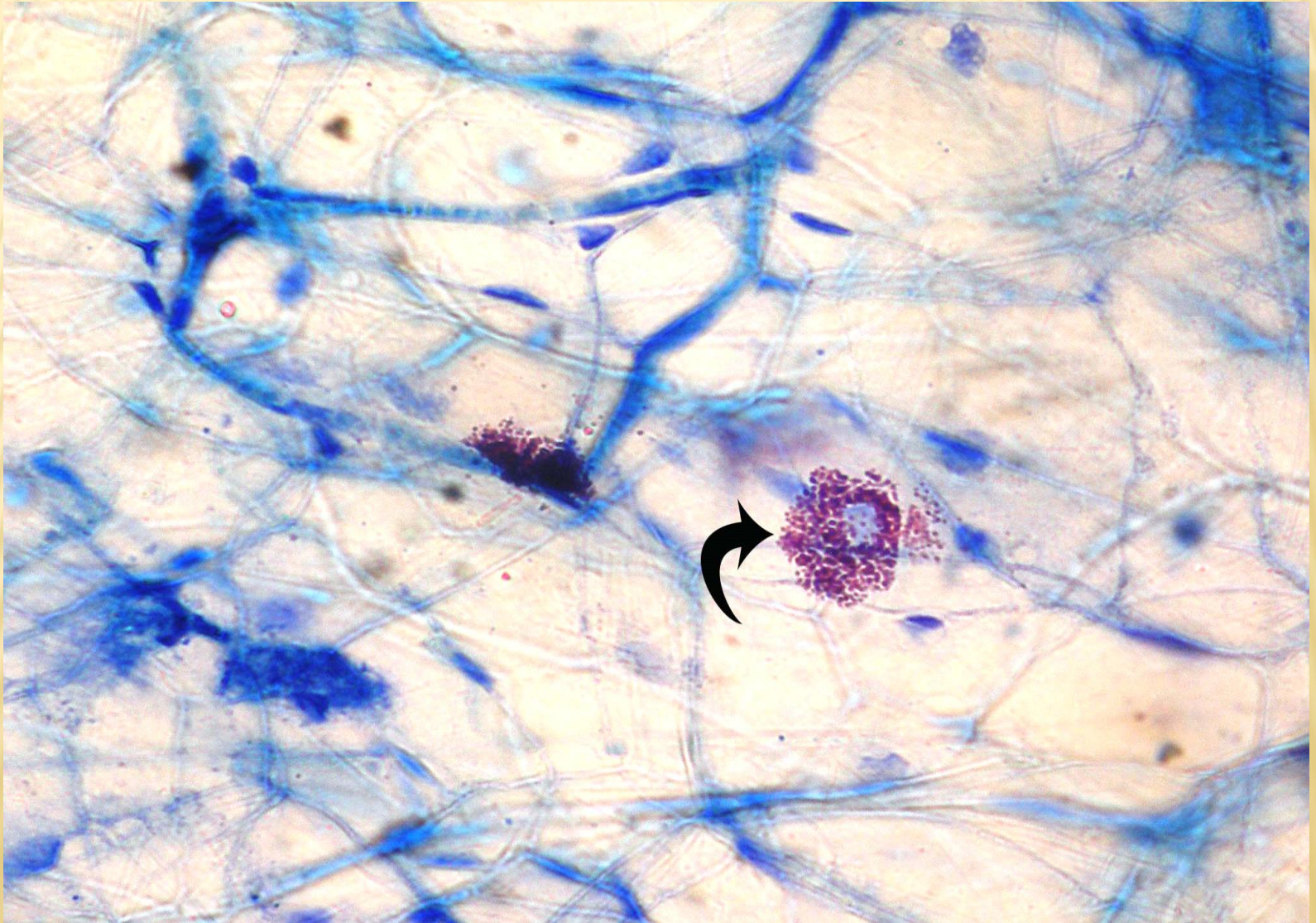

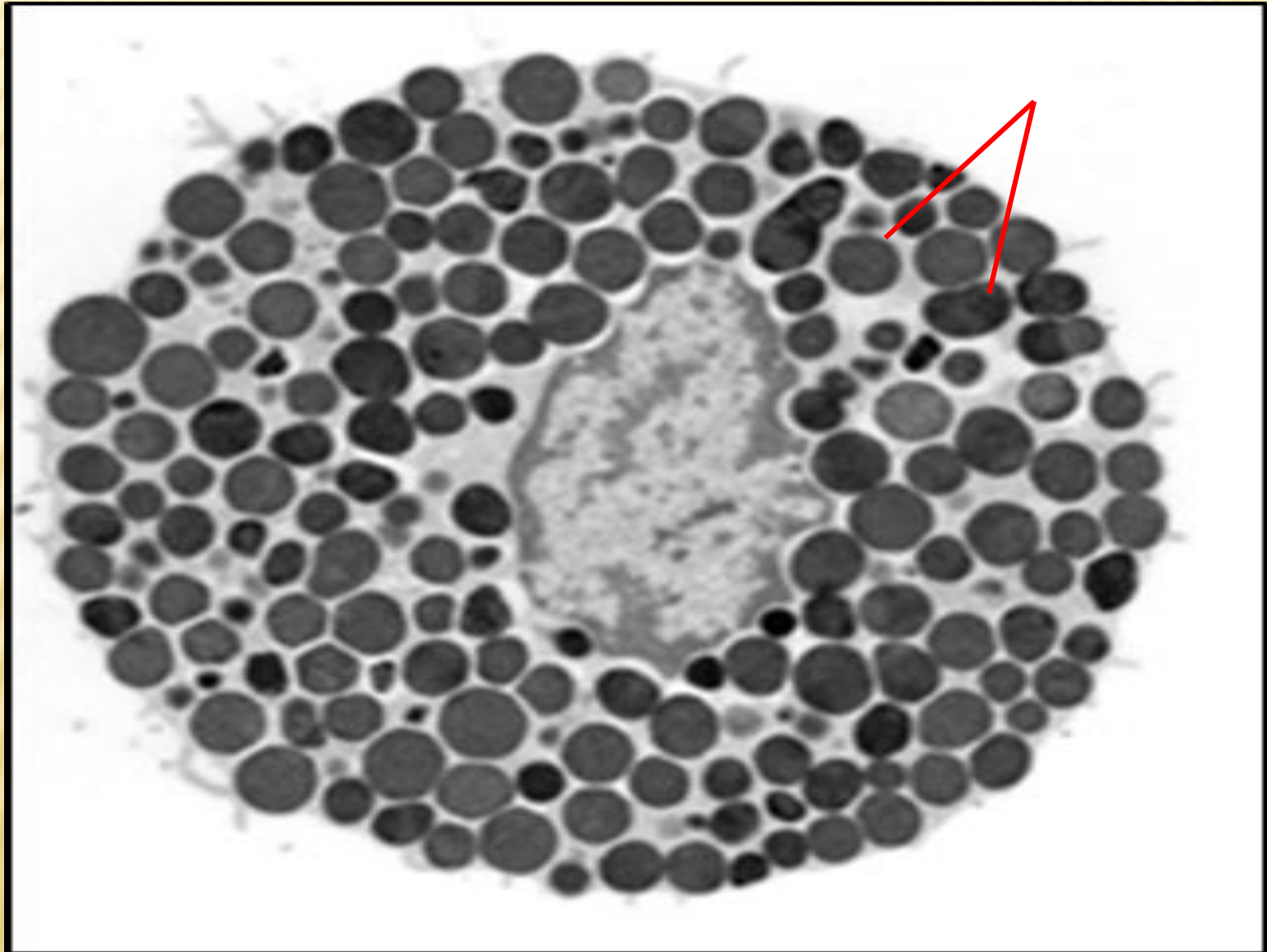

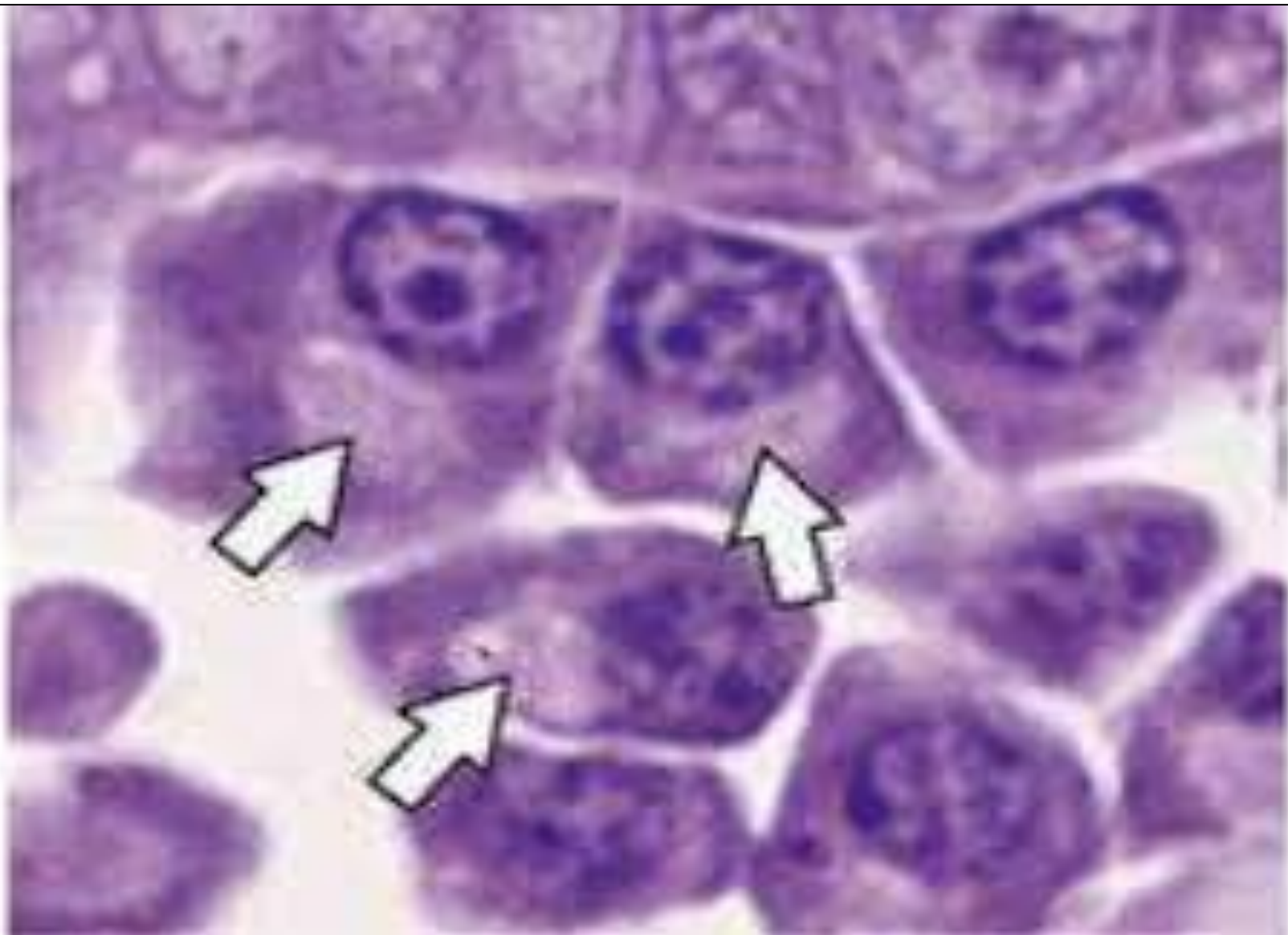

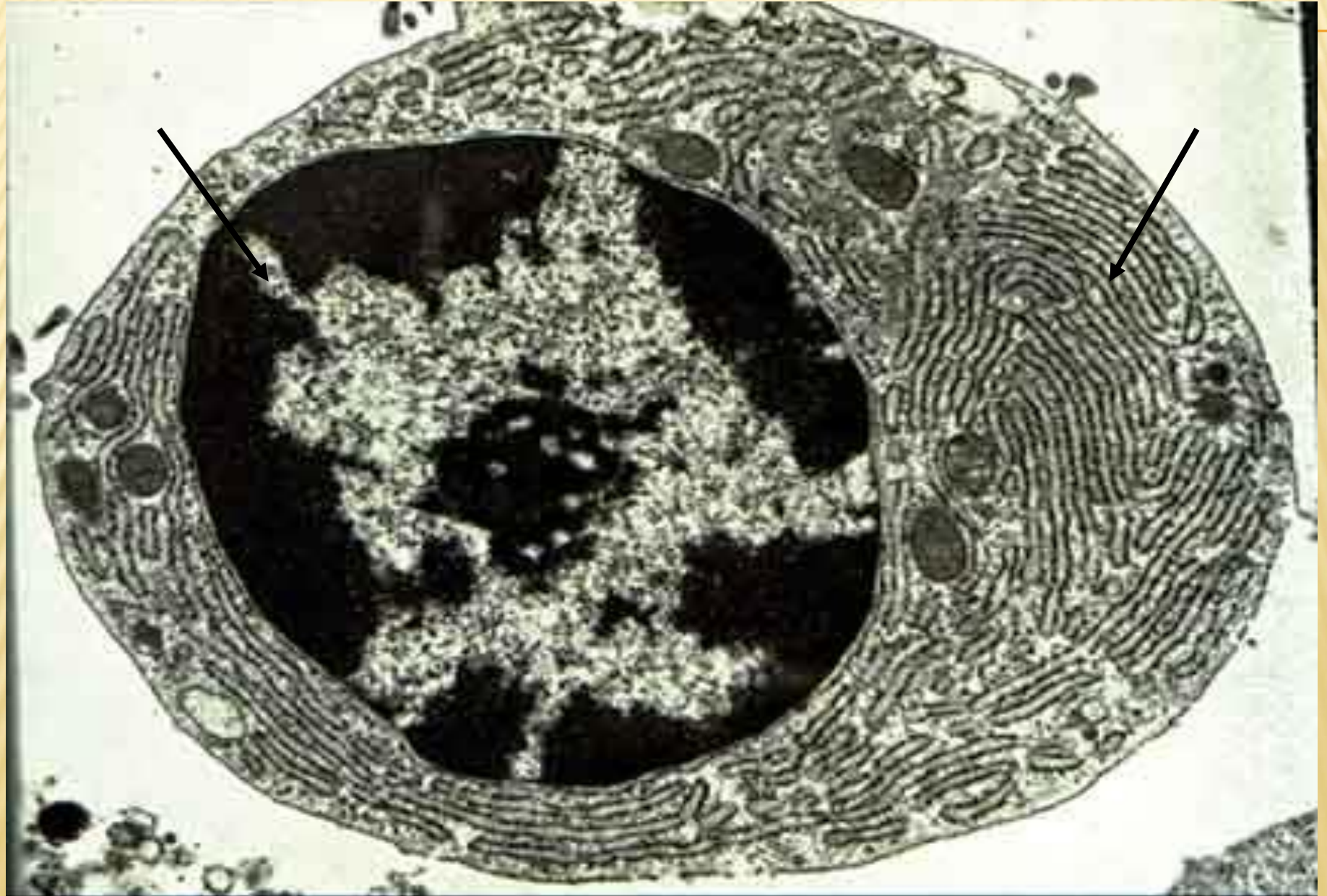

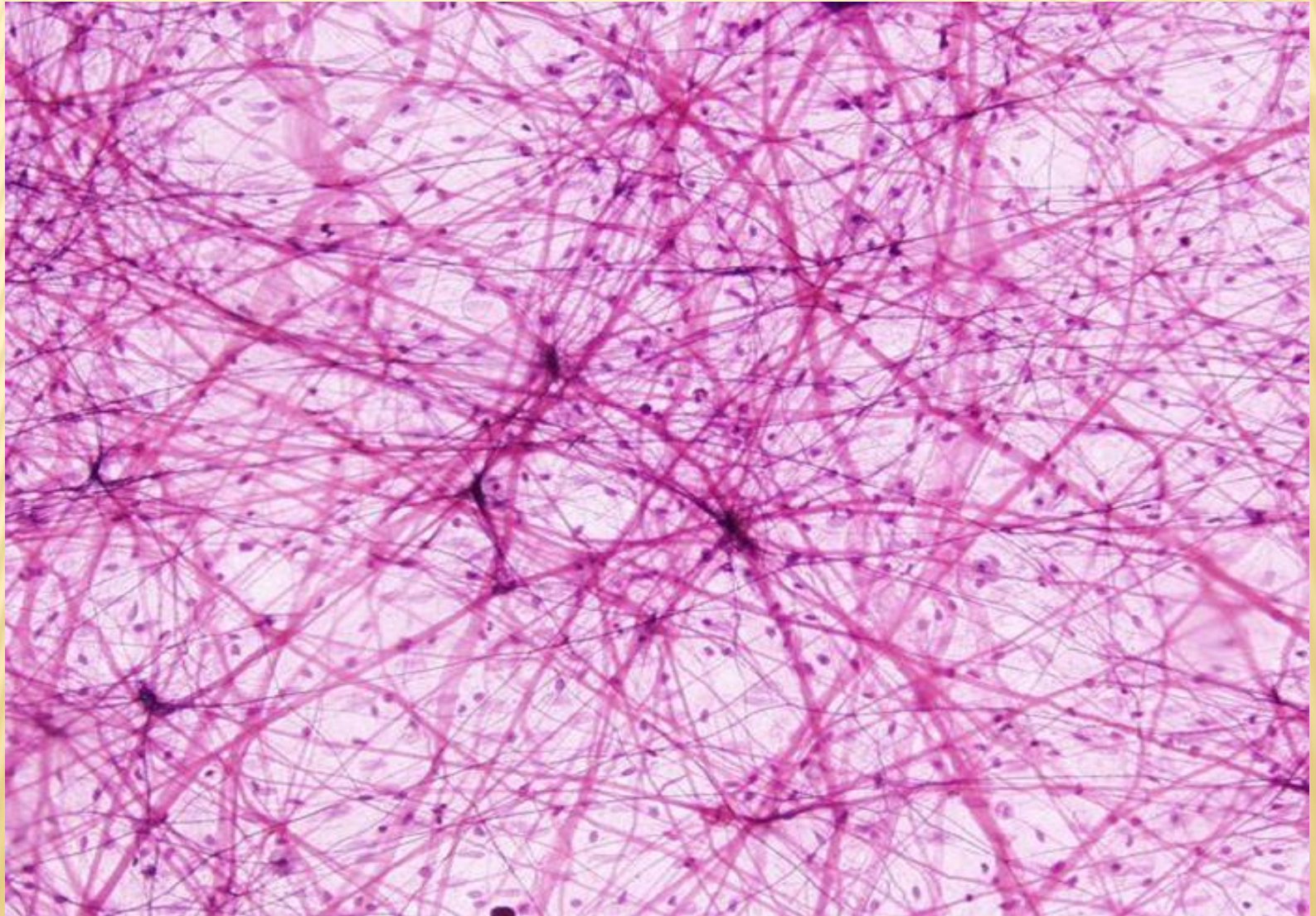

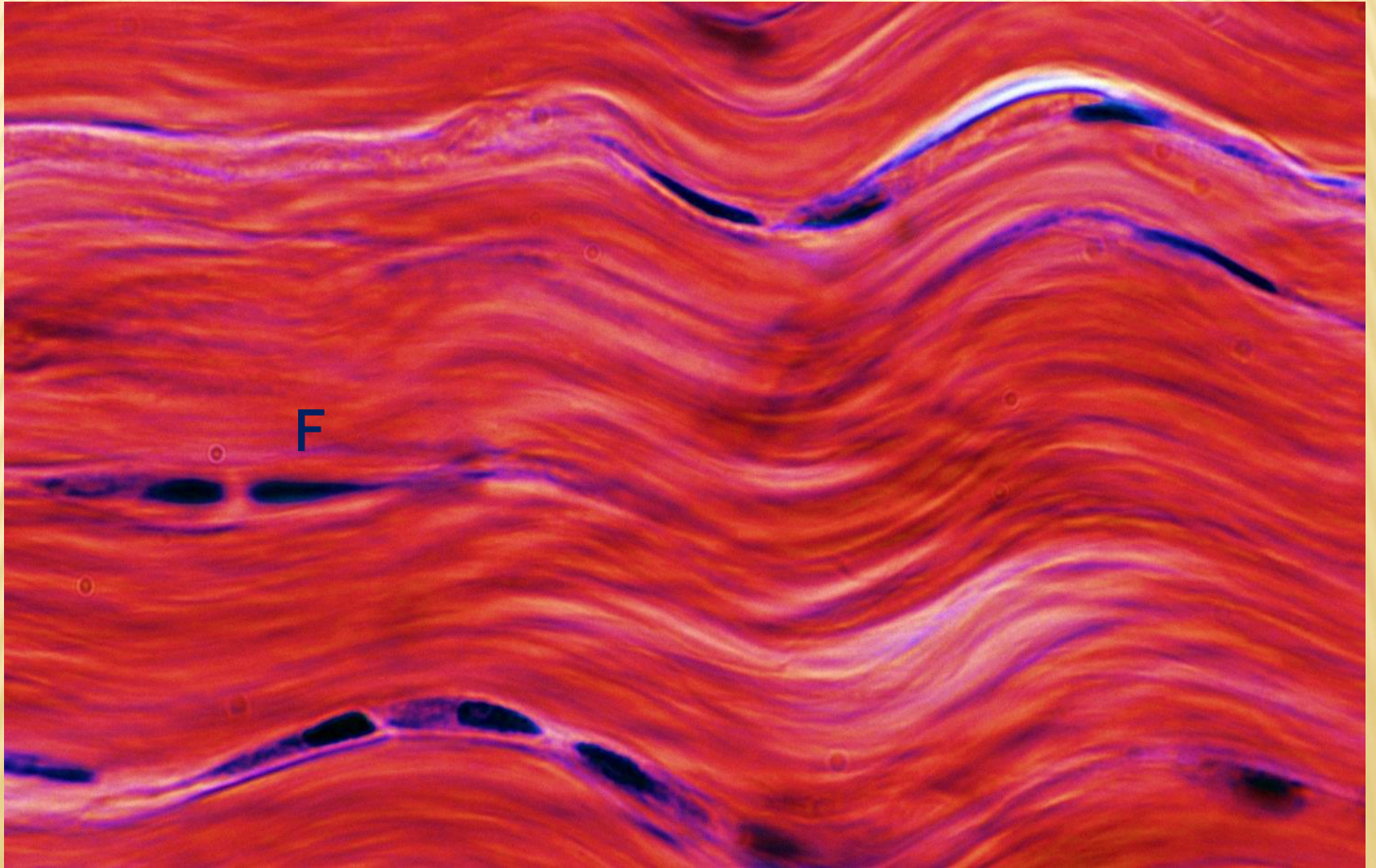

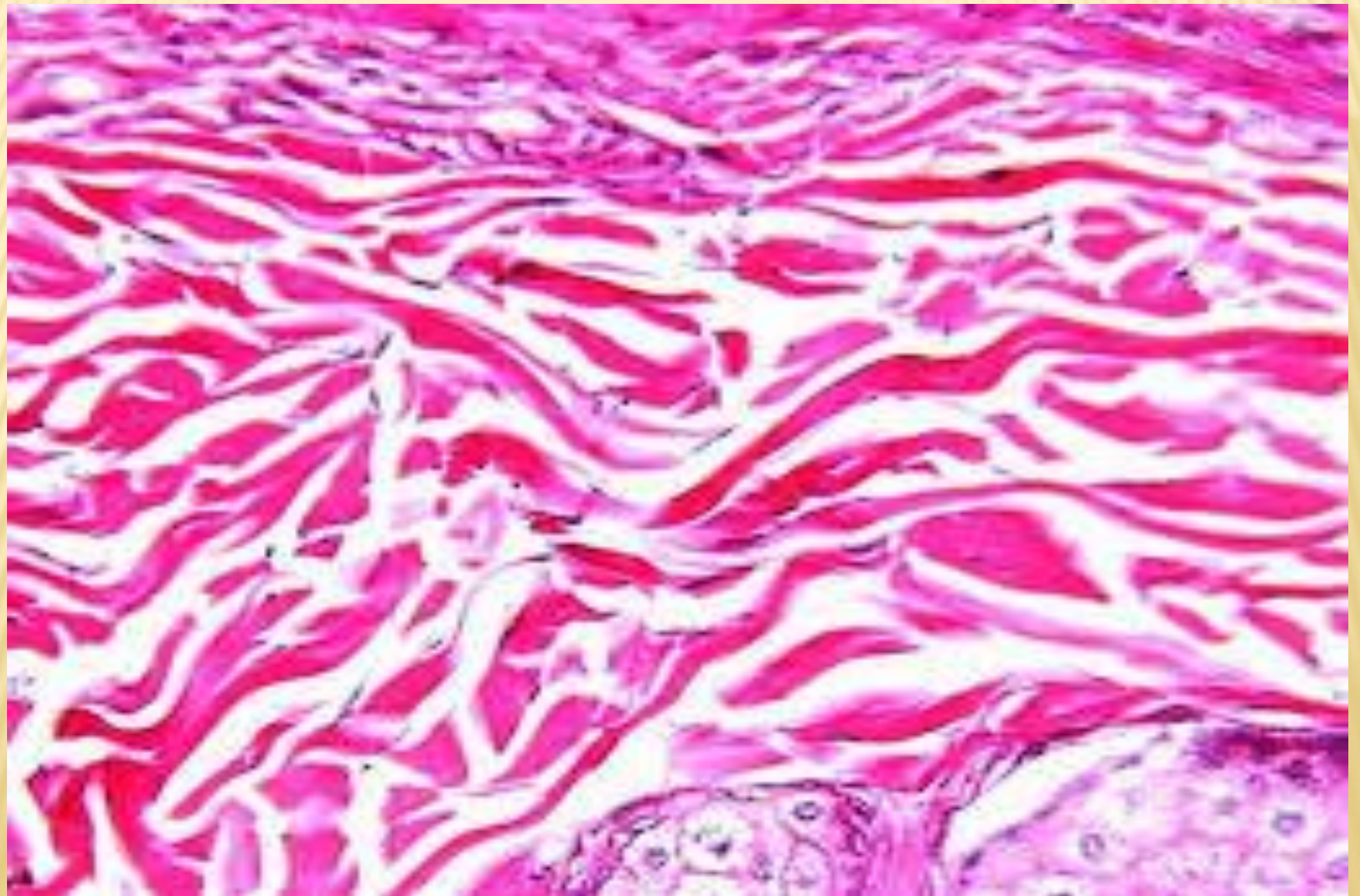

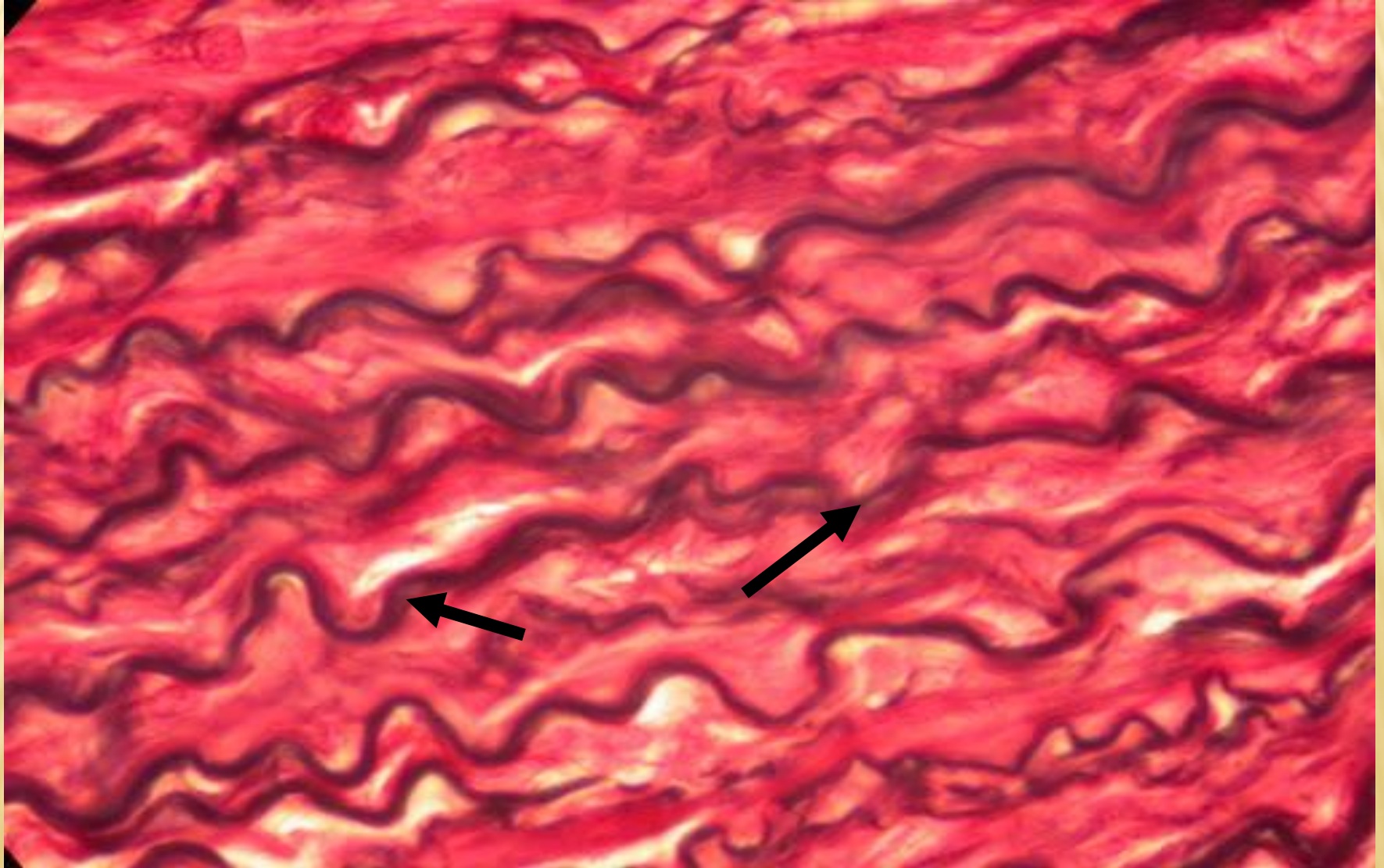

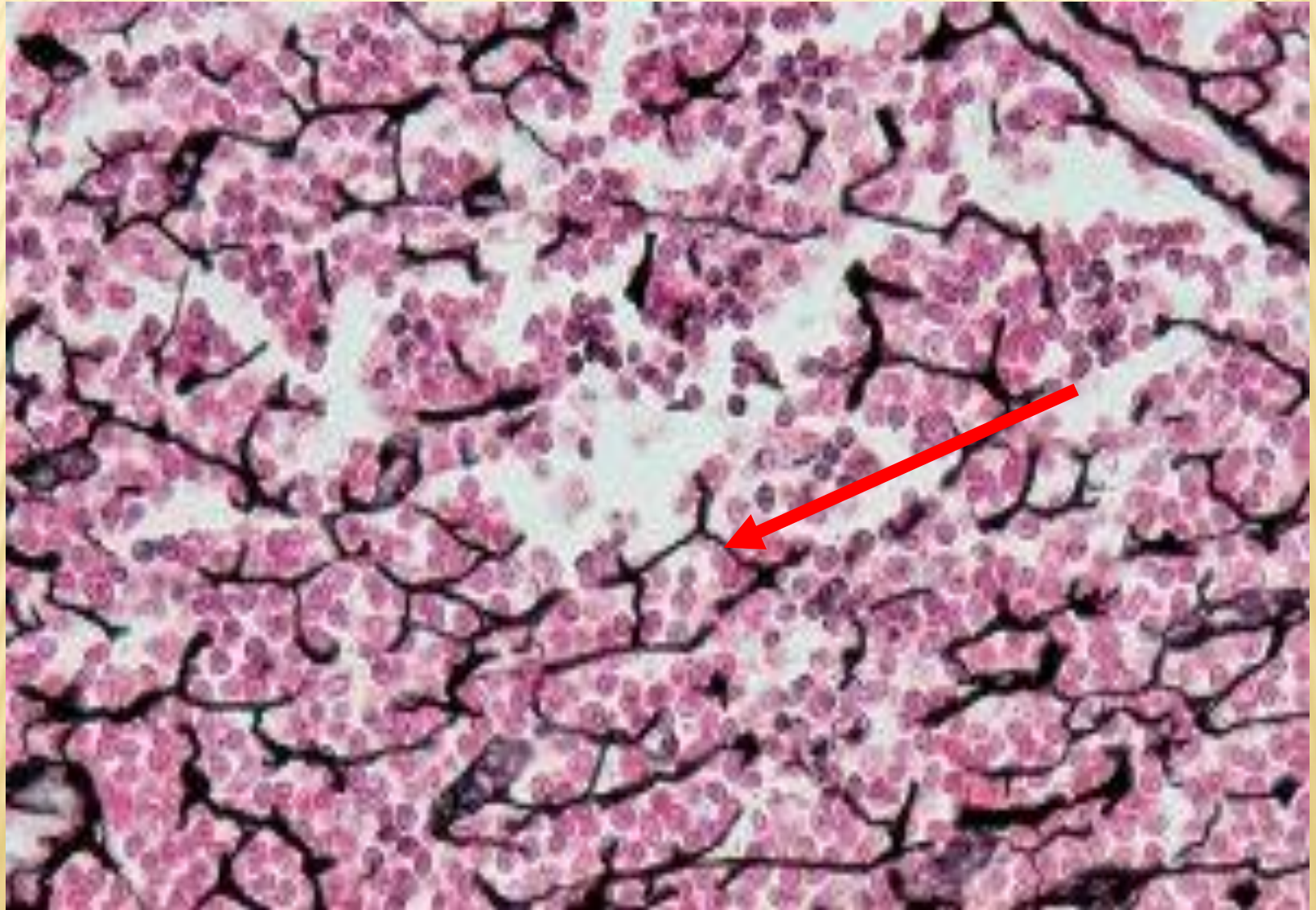

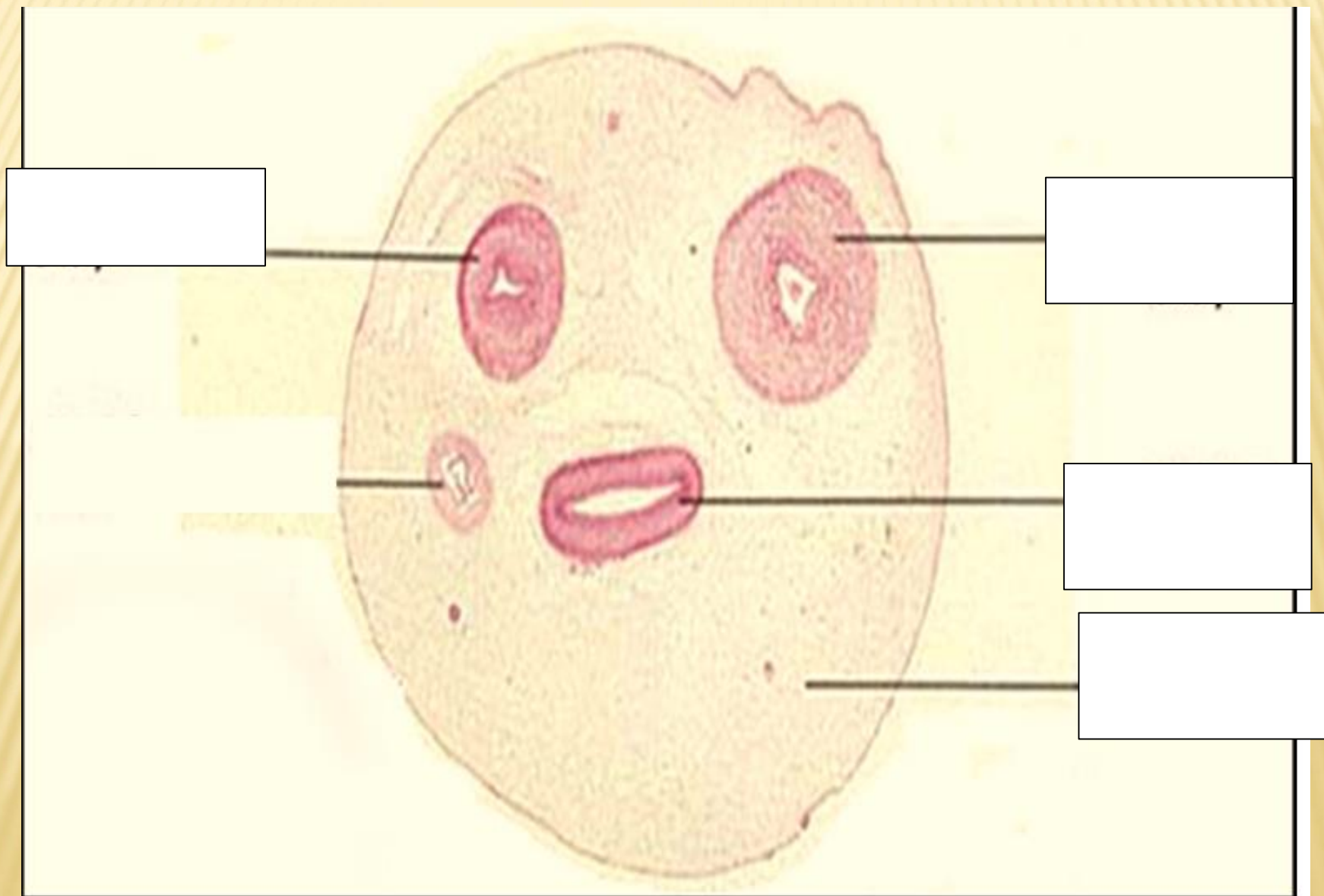

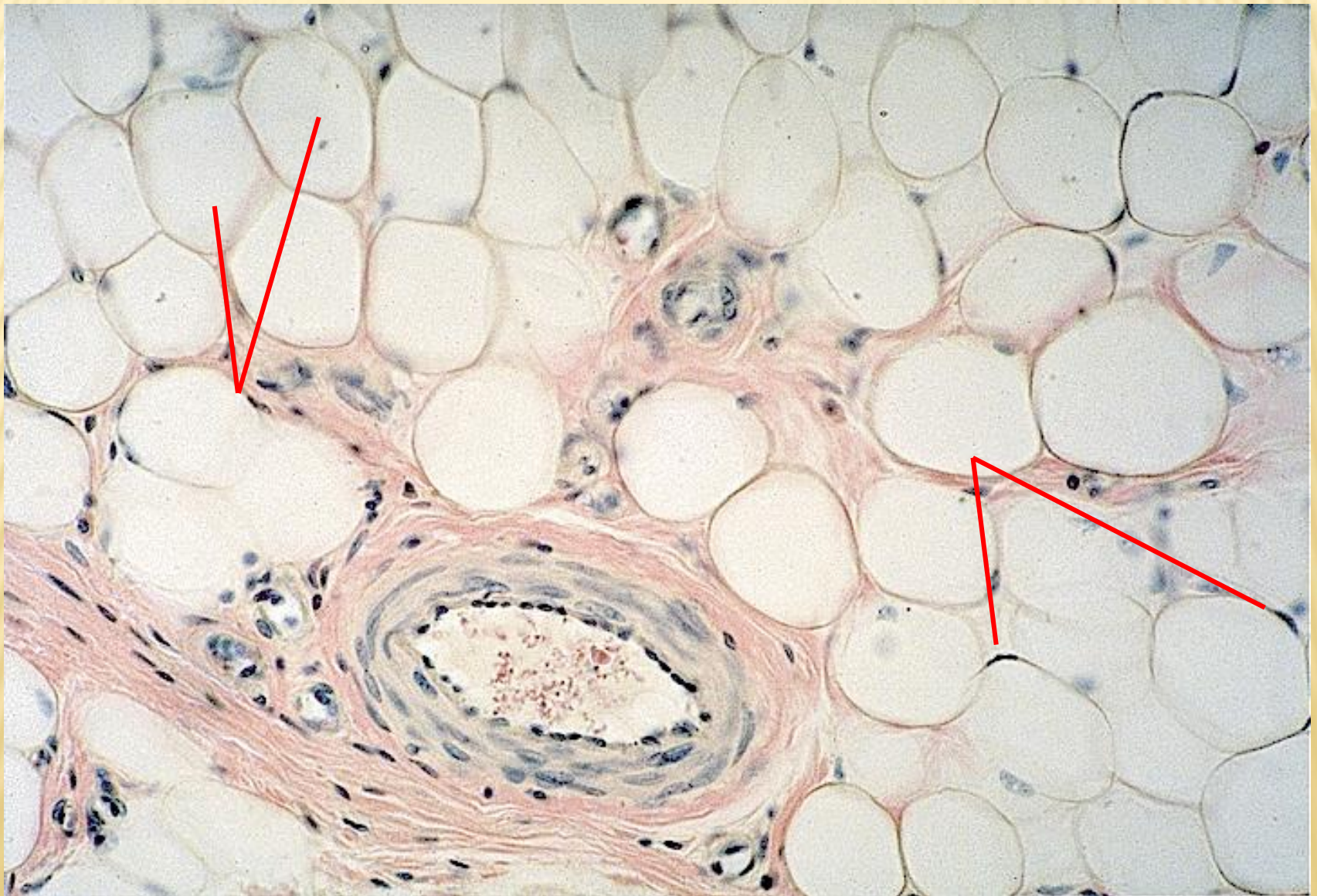

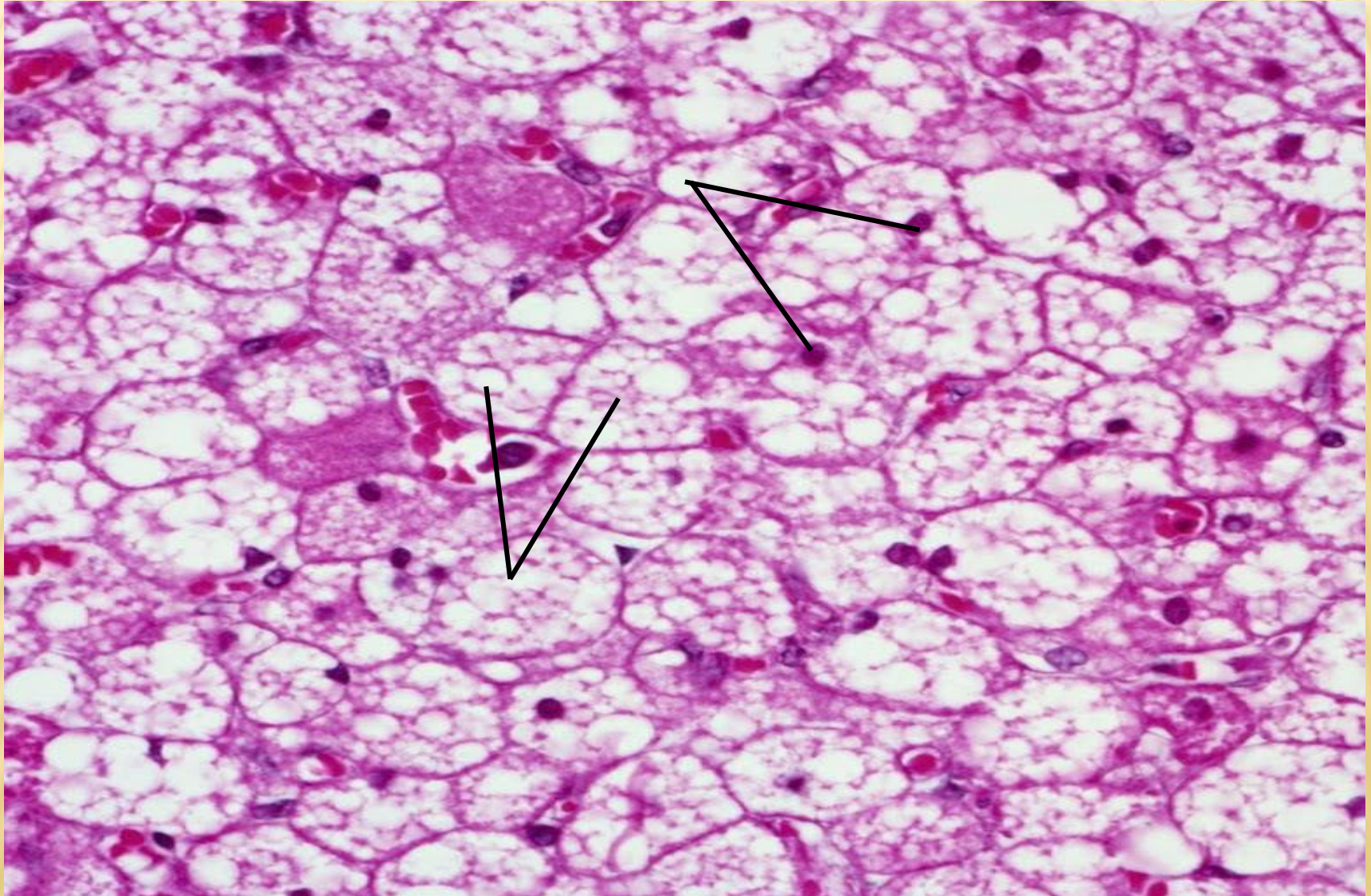

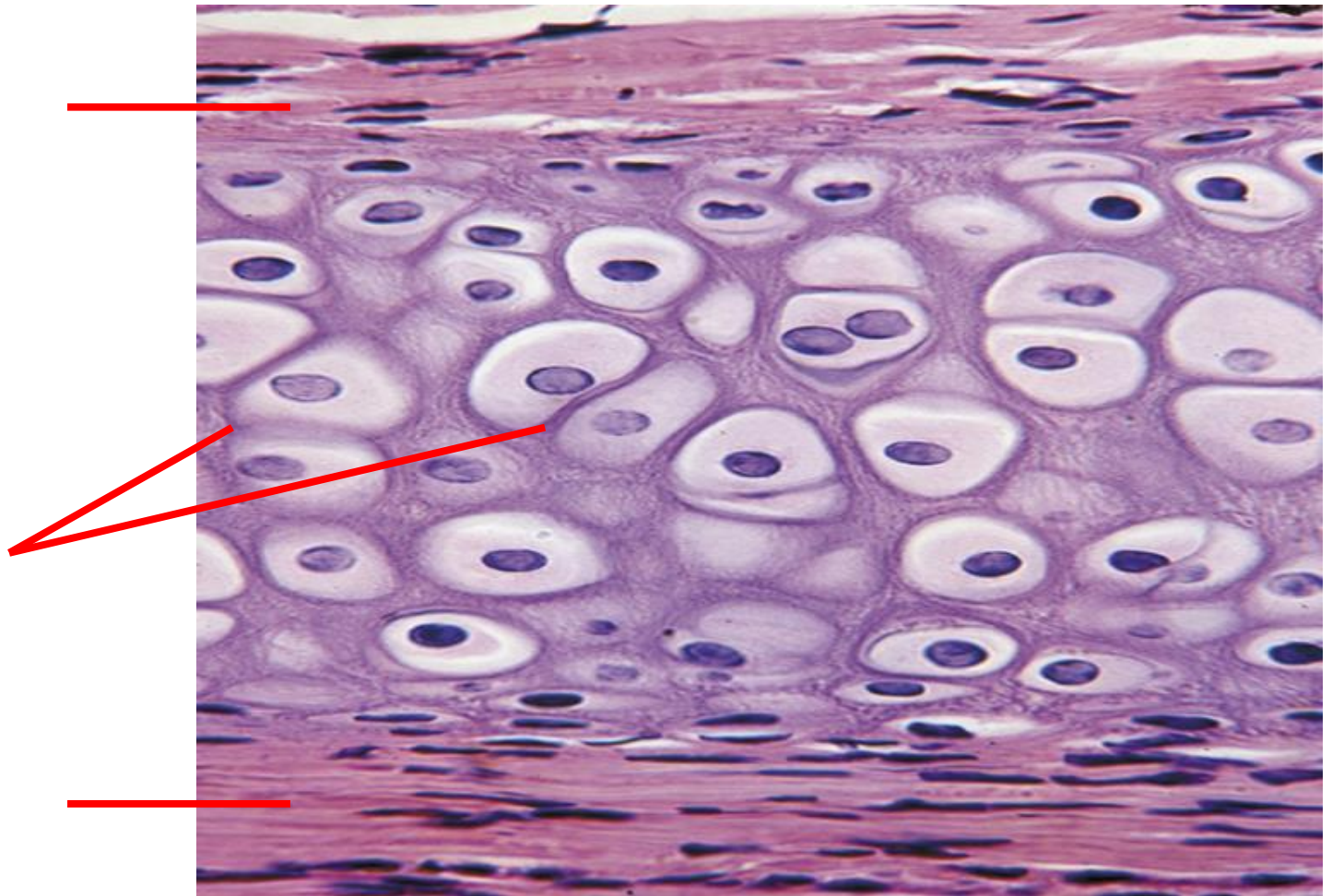

Skin



Skin

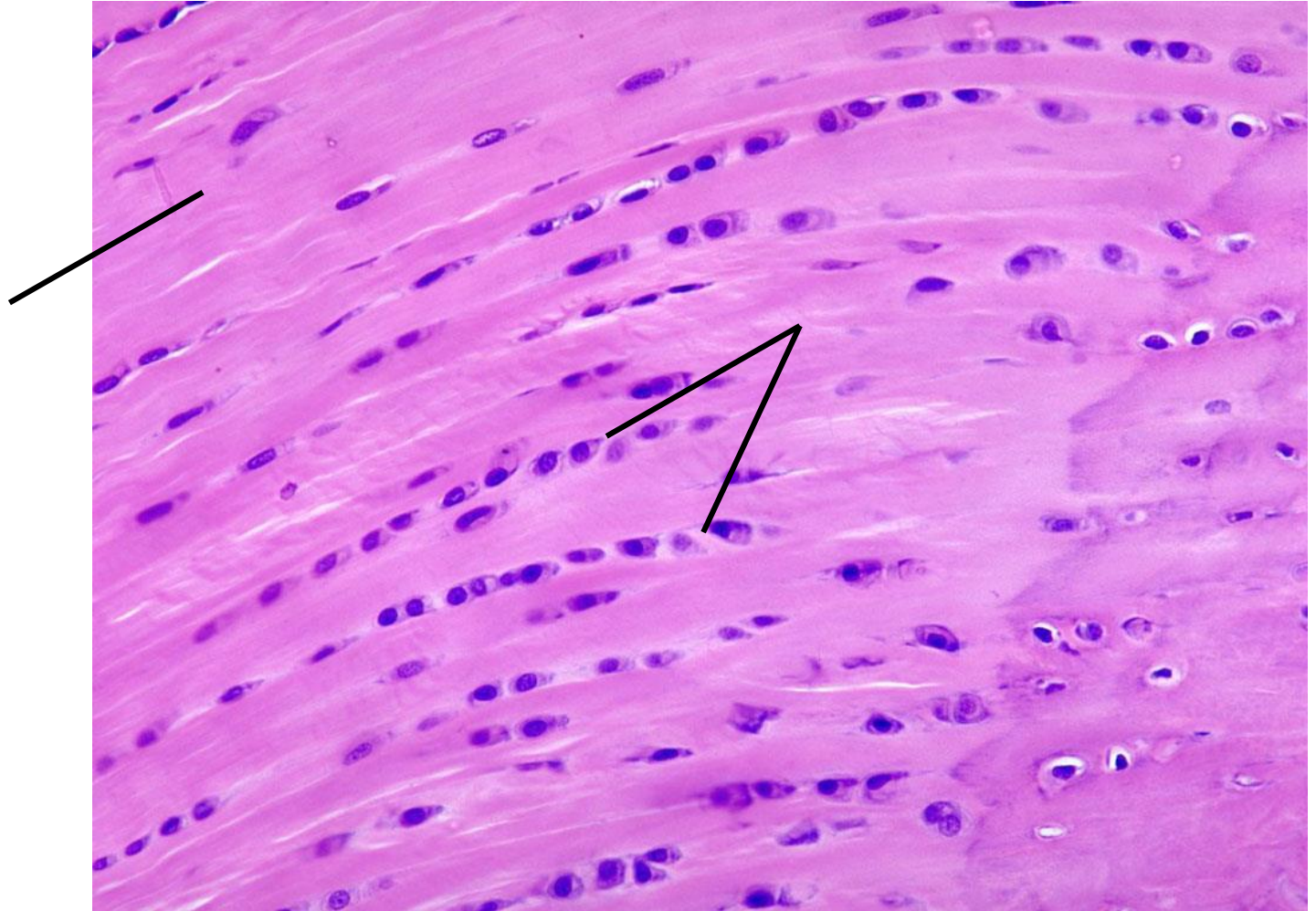

Slide 74 Bone

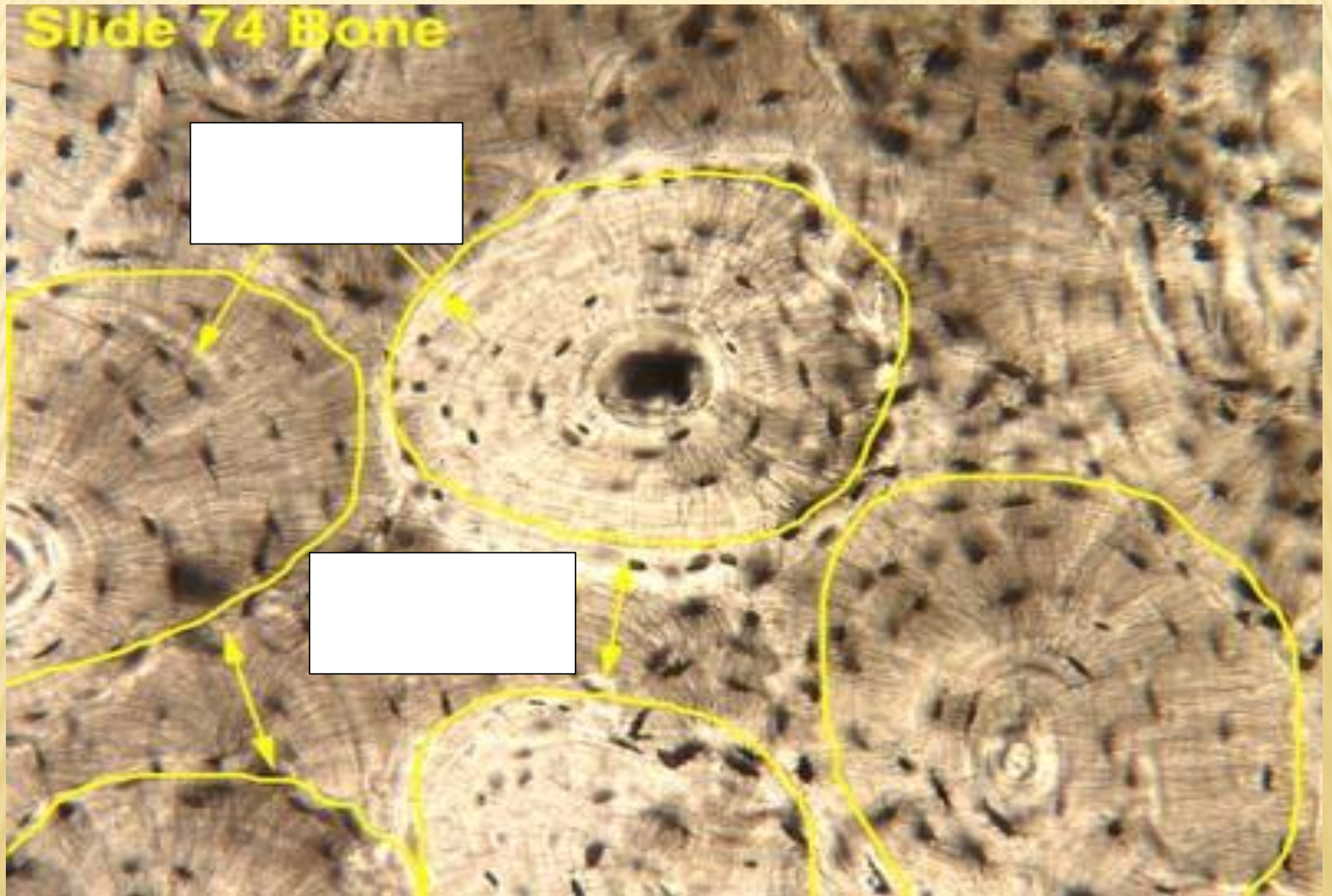

Slide 69





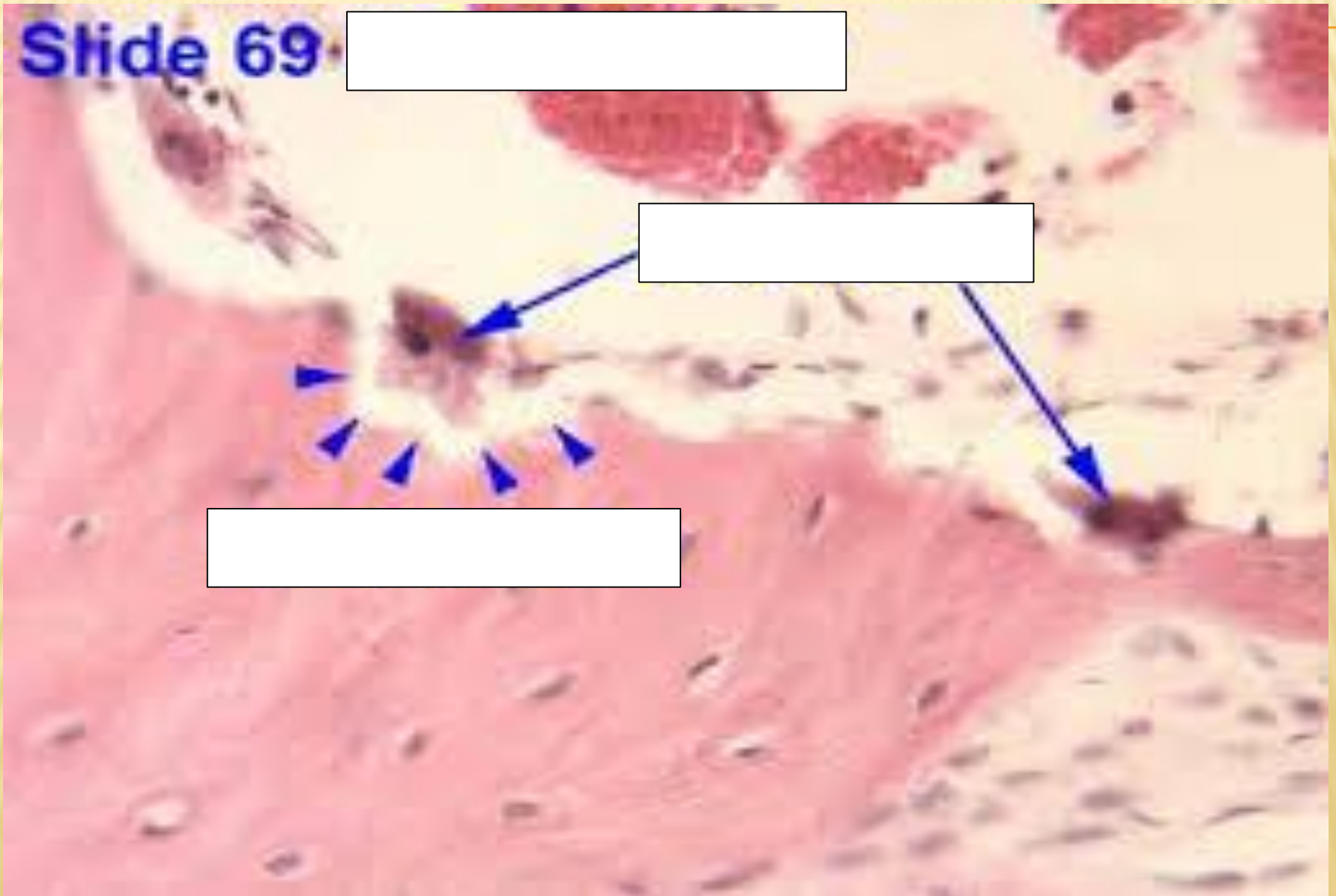

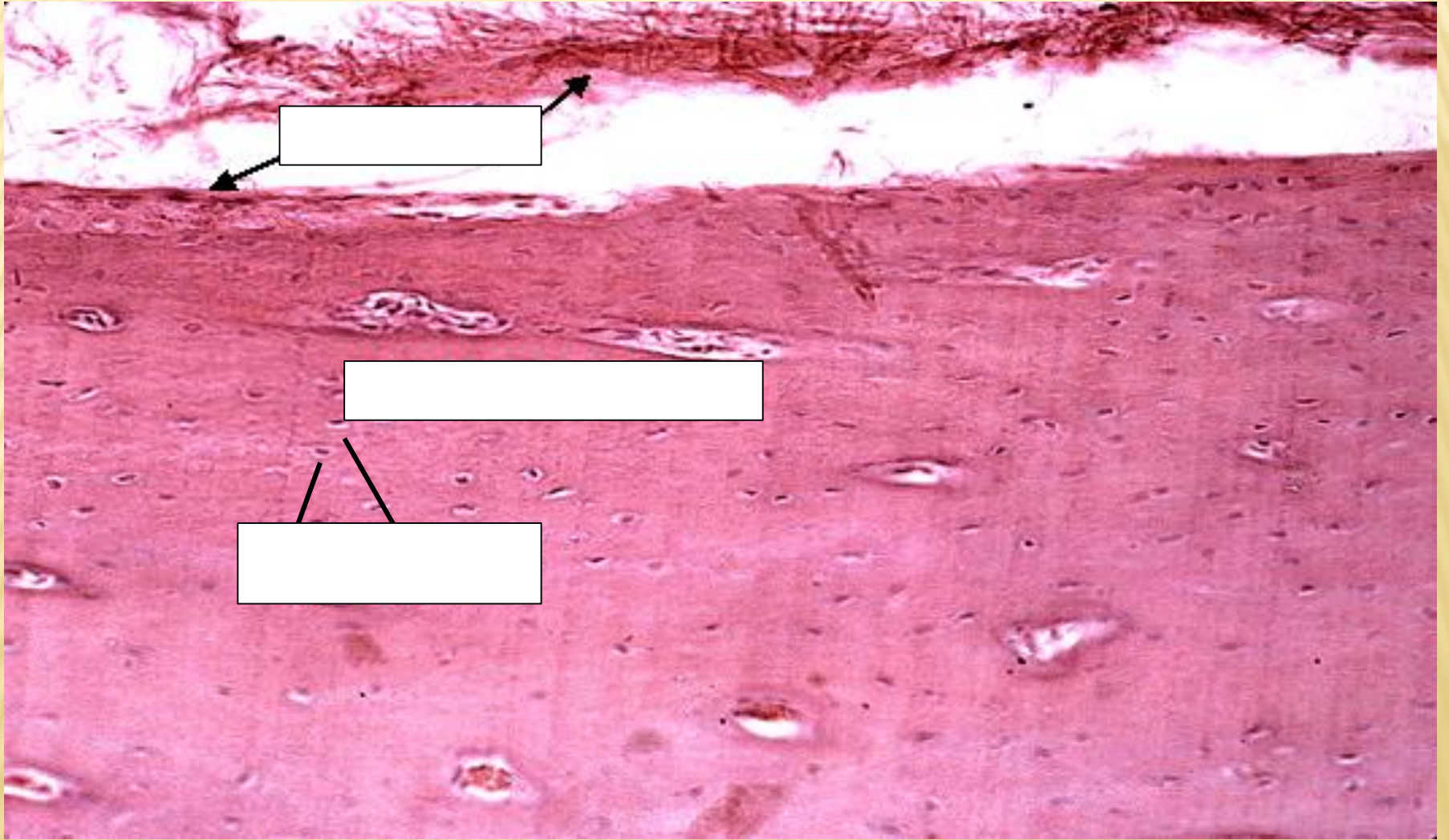

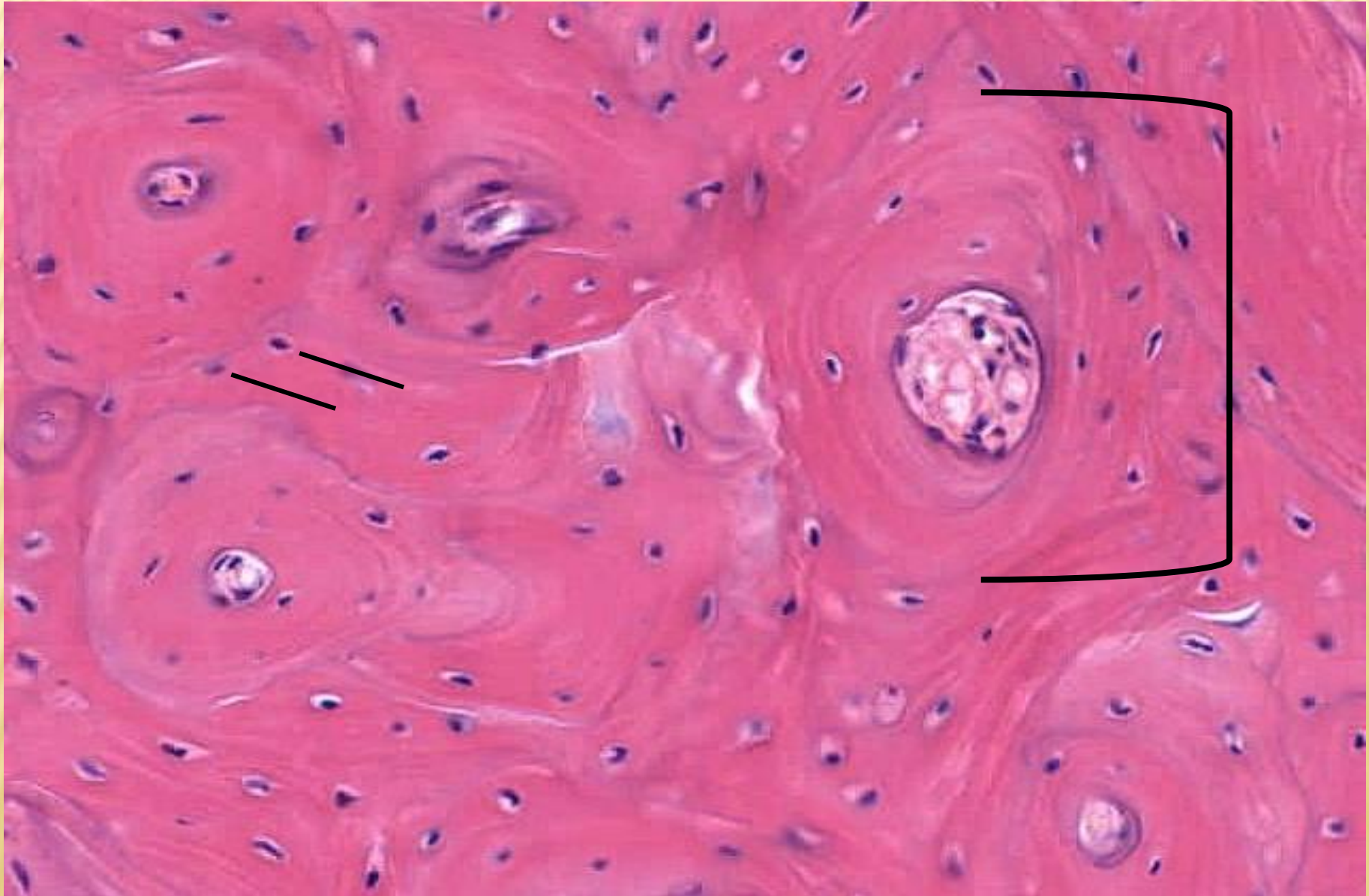

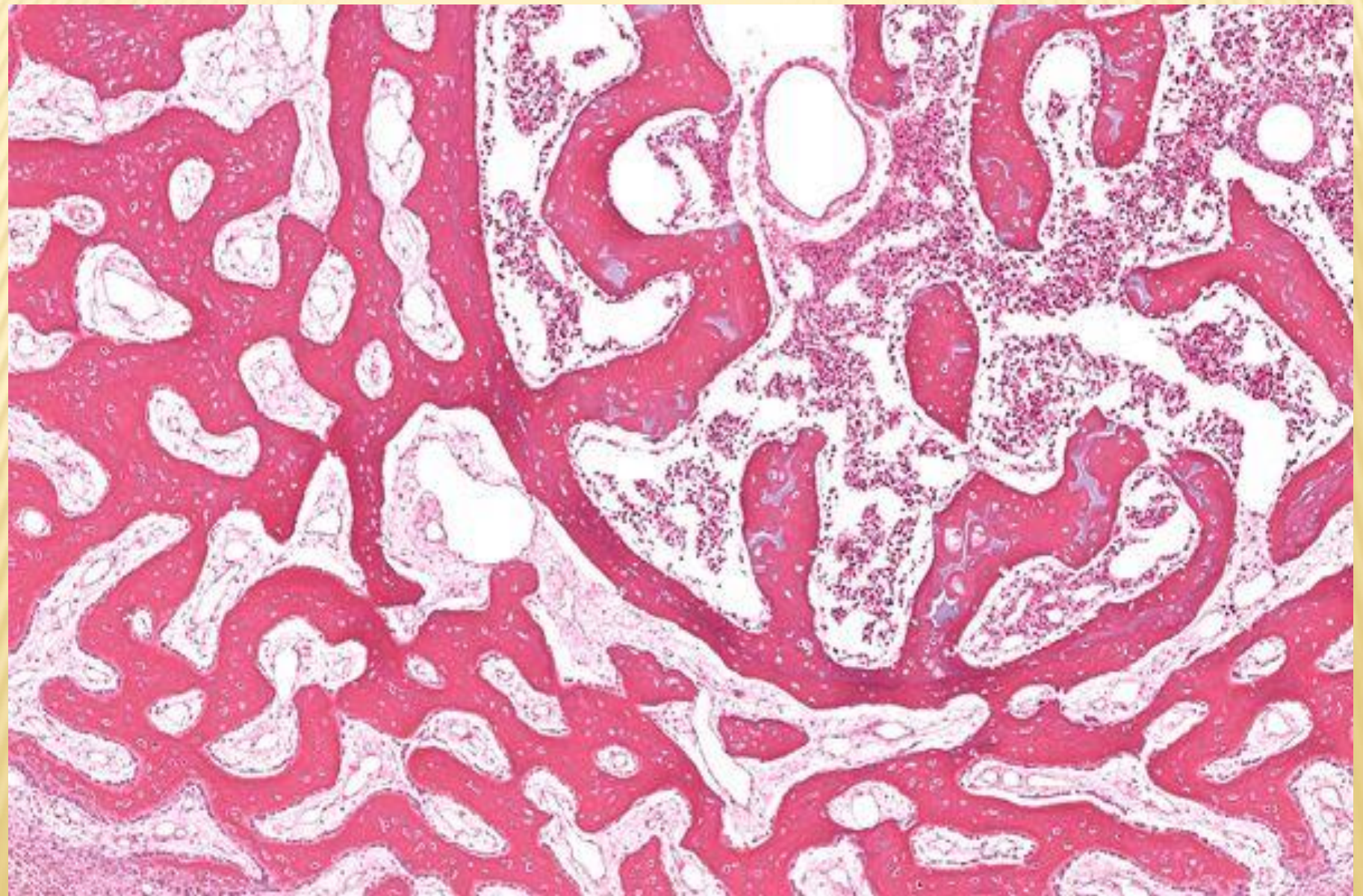

Slide 69



r





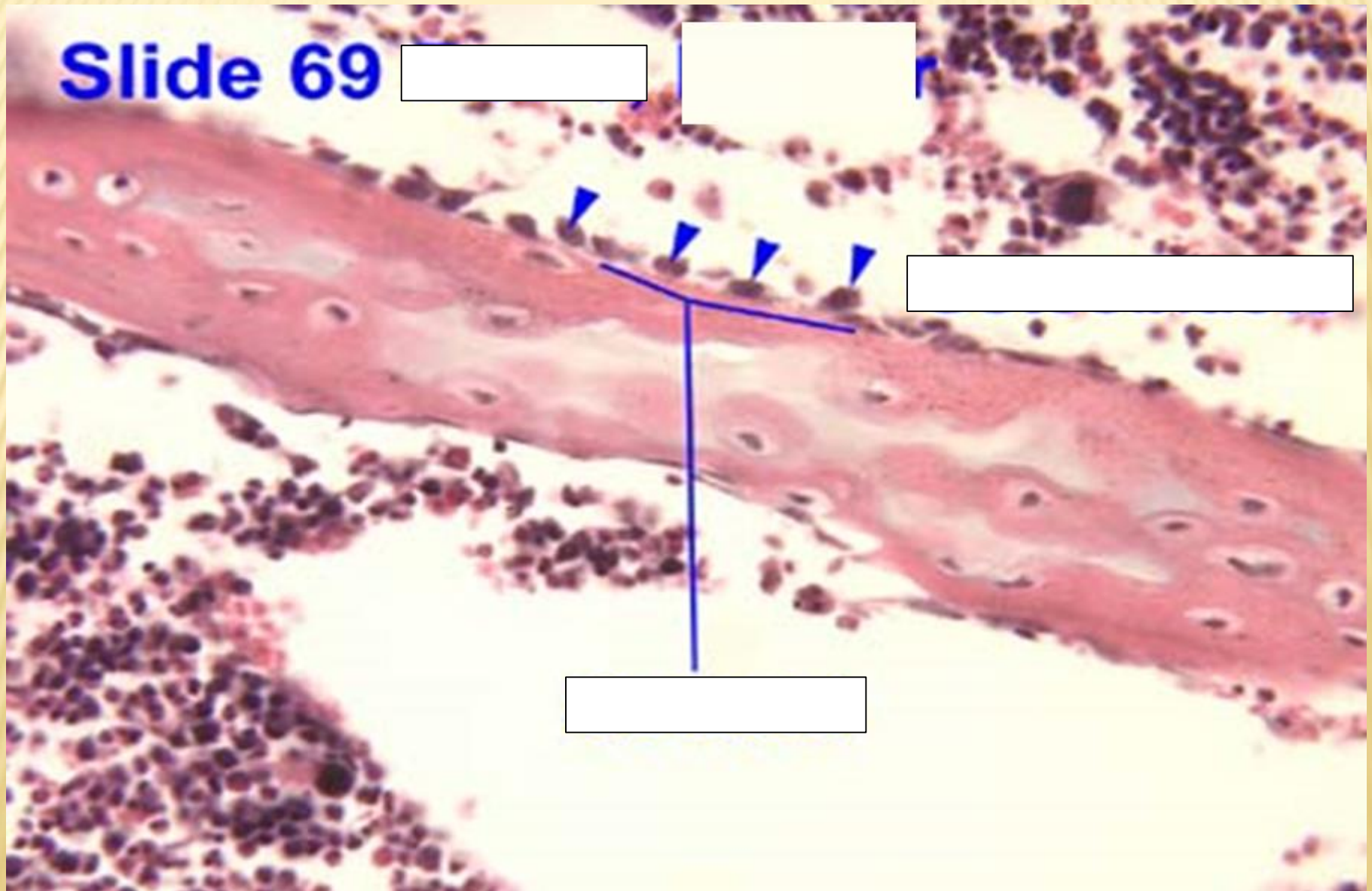

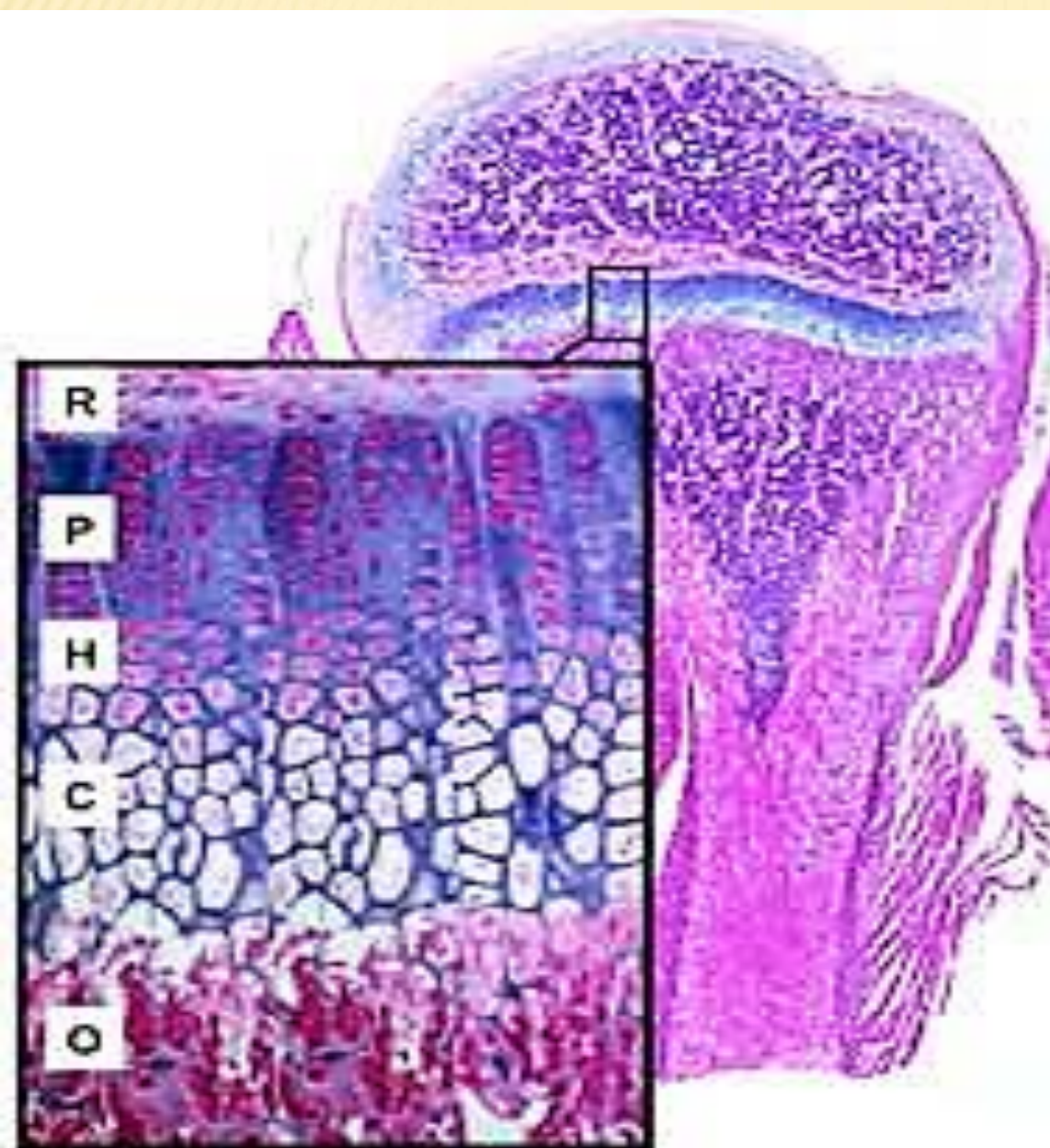

Endochondral ossification

