

وسهلا



أهلا

يُمنع أخذ السلايدات بدون
إذن المحرر واي اجراء
يخالف ذلك يقع تحت طائلة
المسؤولية القانونية
جميع المعلومات للاستخدام
التعليمي فقط

الأستاذ الدكتور يوسف حسين

كلية الطب - جامعة مؤتة - الأردن

دكتورة من جامعة كولونيا المانيا

Prof. Dr. Youssef Hussein Anatomy - YouTube

الواتس 00201224904207

dr_youssefhussein@yahoo.com

Development of Stomach

dr_youssefhussein@yahoo.com
الـيـوتـيـوب د. يـوسـف حـسـيـن

Prof. Dr. Youssef Hussein Anatomy - YouTube



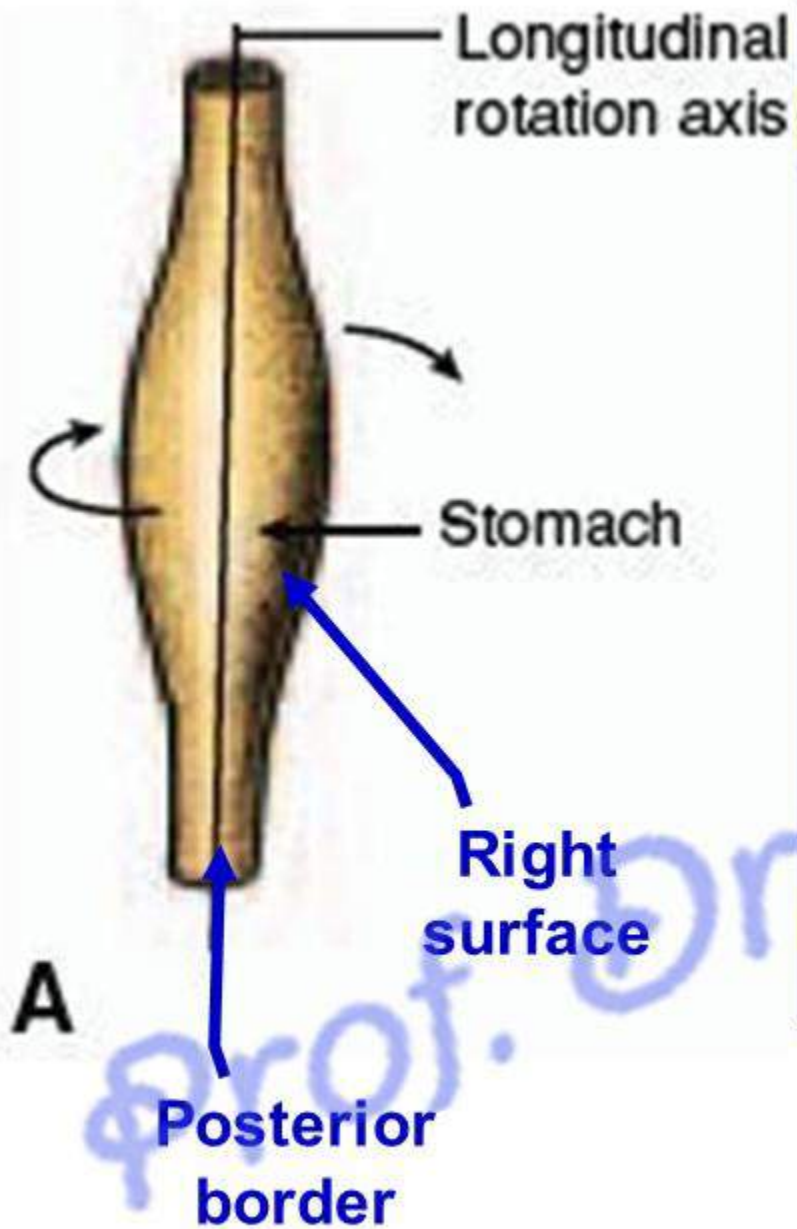

- It appears as a **fusiform dilatation** having **2 surfaces** (right and left) and **2 borders** (anterior and posterior).
- It is connected to anterior abdominal wall by **ventral mesogastrium** and posterior abdominal wall by **dorsal mesogastrium**

**** Changes during Development:**

- 1- **Posterior border** grows faster than anterior border and becomes convex forming **greater curvature**.
- 2- **Anterior** border grows slowly and becomes concave to form the **lesser curvature**.

dr_youssefhussein@yahoo.com

**** Rotation of the stomach:**

- The stomach **rotates 90° with clockwise** around the vertical axis.
- 1- The **greater** curvature is directed to the **left** and the **lesser** curvature to the **right**.
- 2- The **left** surface become **anterior** and **right** surfaces become **posterior**.
- 3- A small recess of the peritoneal cavity is formed behind the stomach forming the **lesser sac**.

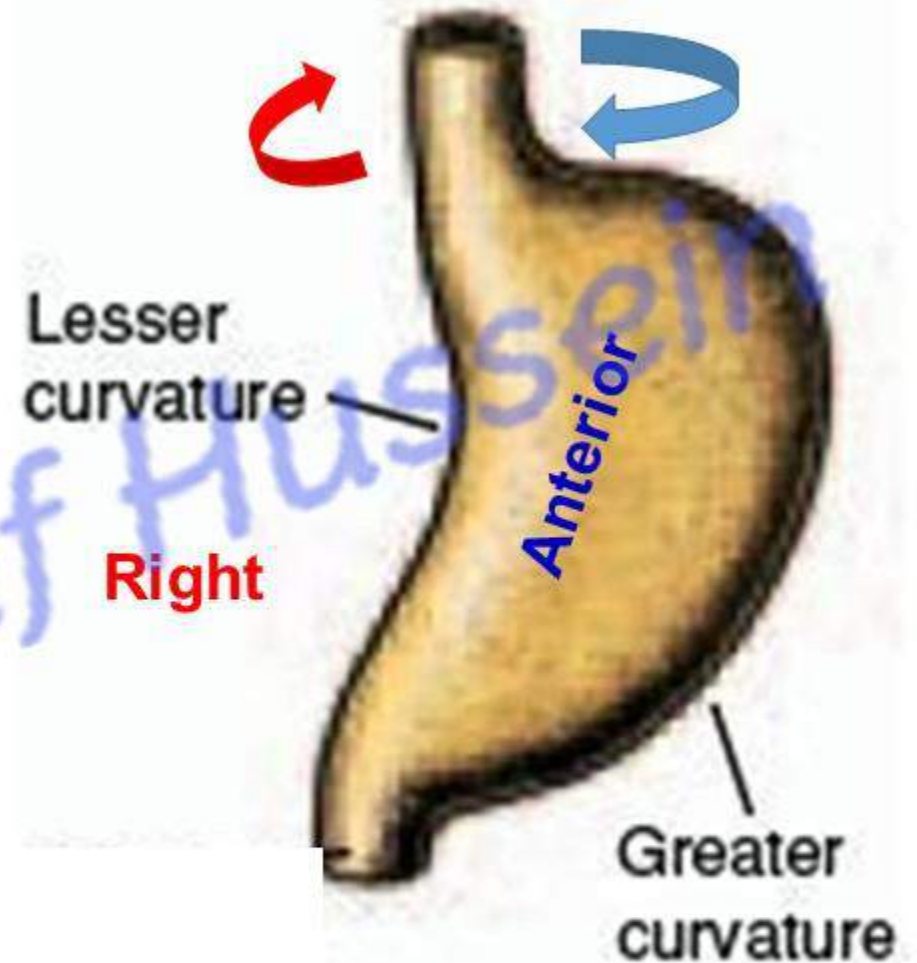

dr_youssefhussein@yahoo.com



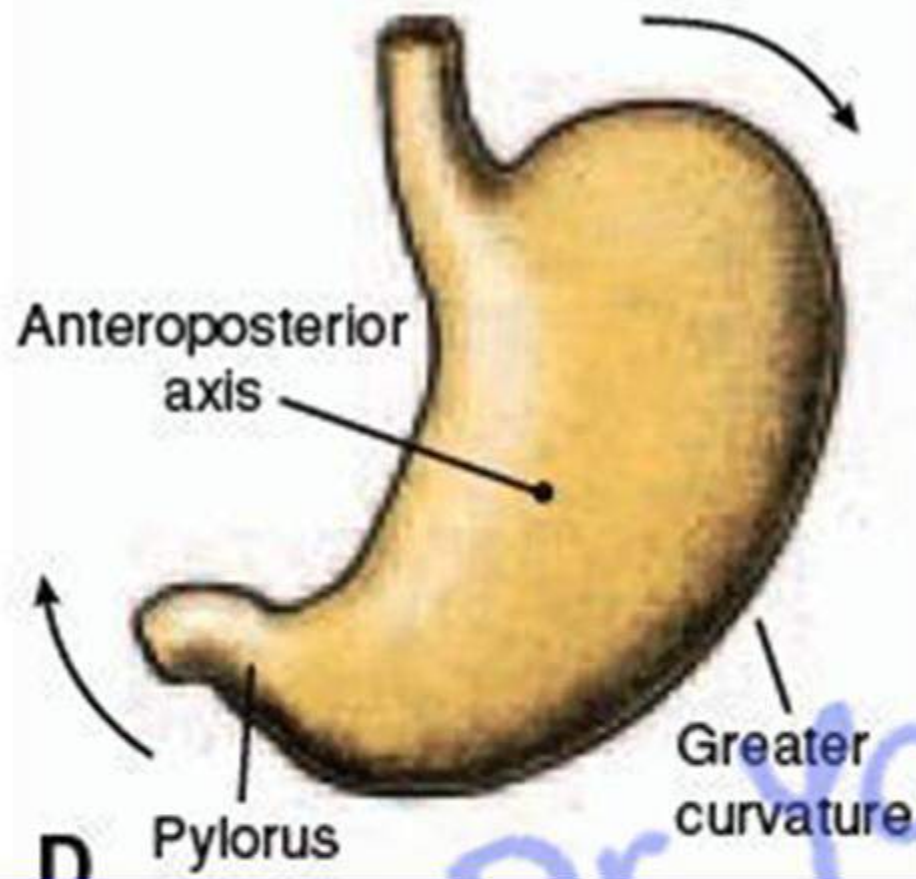

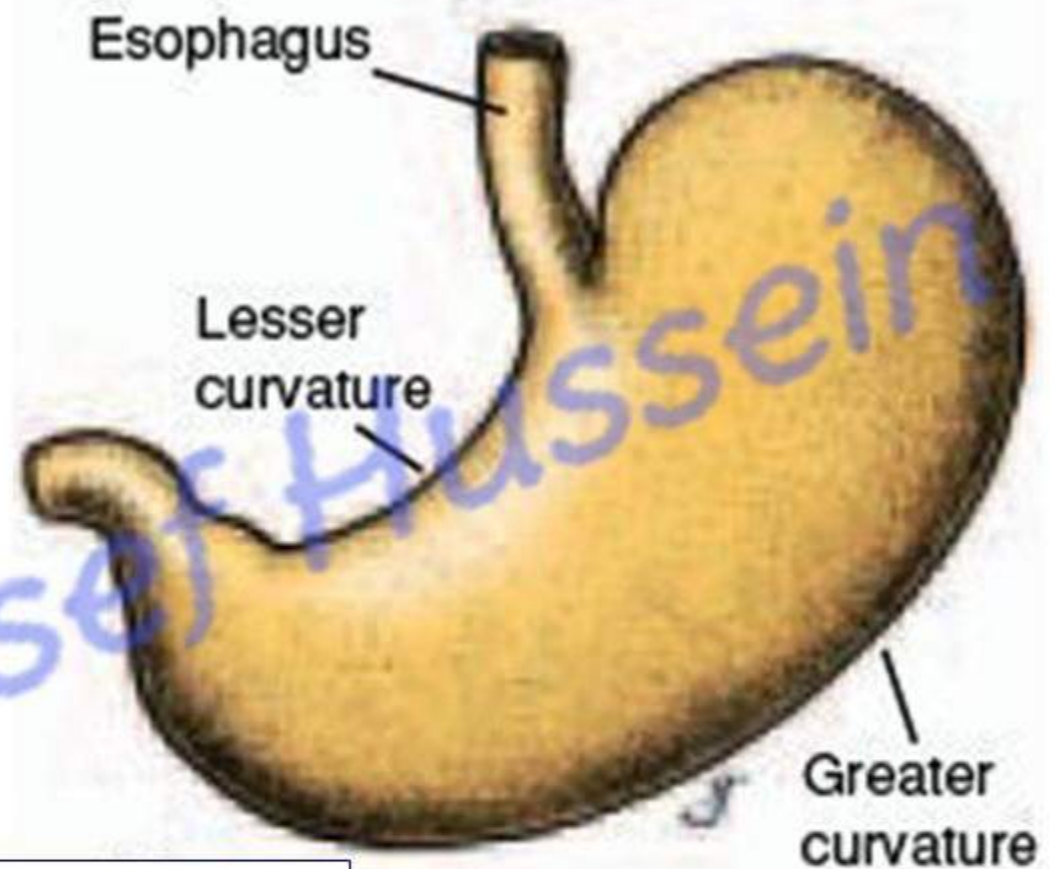

- Stomach **rotates with clockwise** around **anteroposterior axis** due to **Growth** of the **liver** pushes **cranial** end of the stomach to the **left** of the median and **caudal** end to the **right** of median plane.

Congenital pyloric stenosis



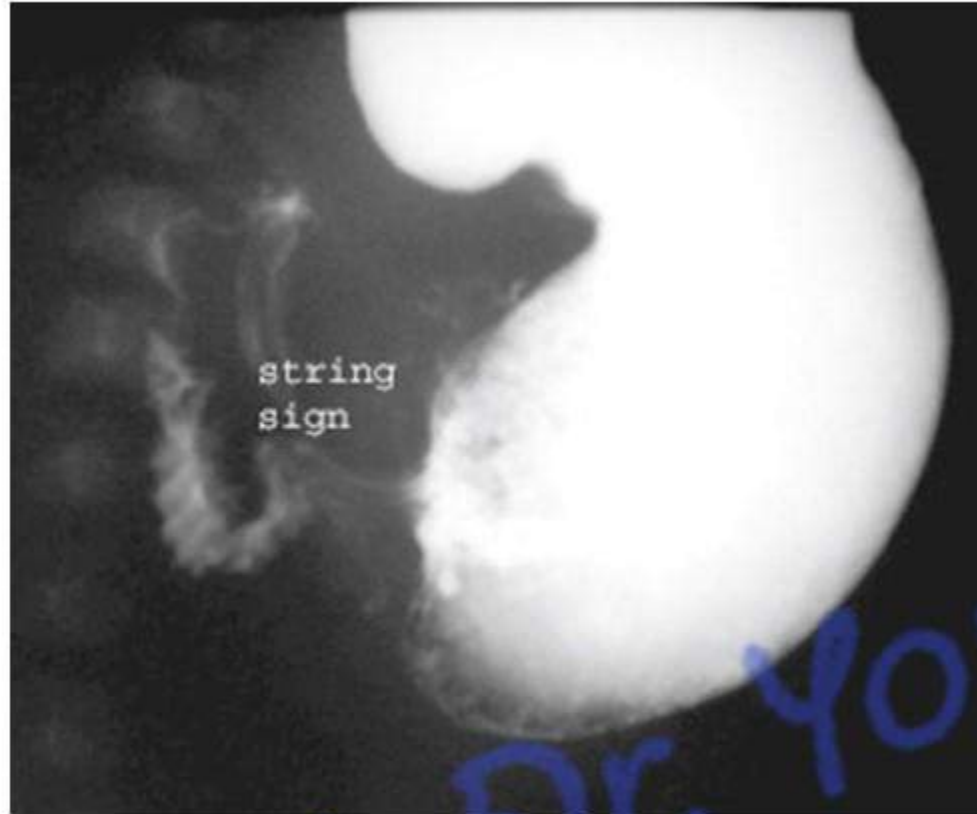

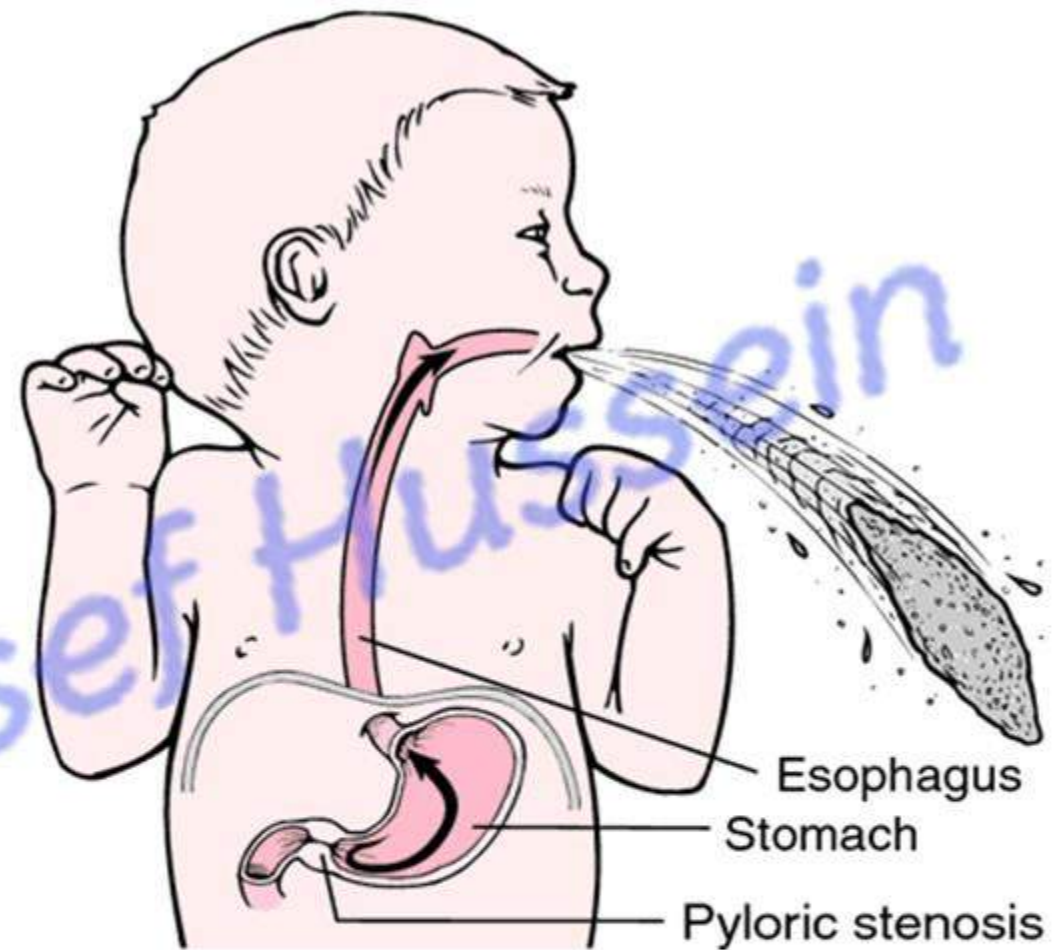

Congenital pyloric stenosis: due to excessive hypertrophy (**thickening of circular muscles**) of pylorus

- It leads to pyloric obstruction and projecting vomiting in the new born.

dr_youssefhussein@yahoo.com

Prof. Dr. Youssef Hussein Anatomy - YouTube



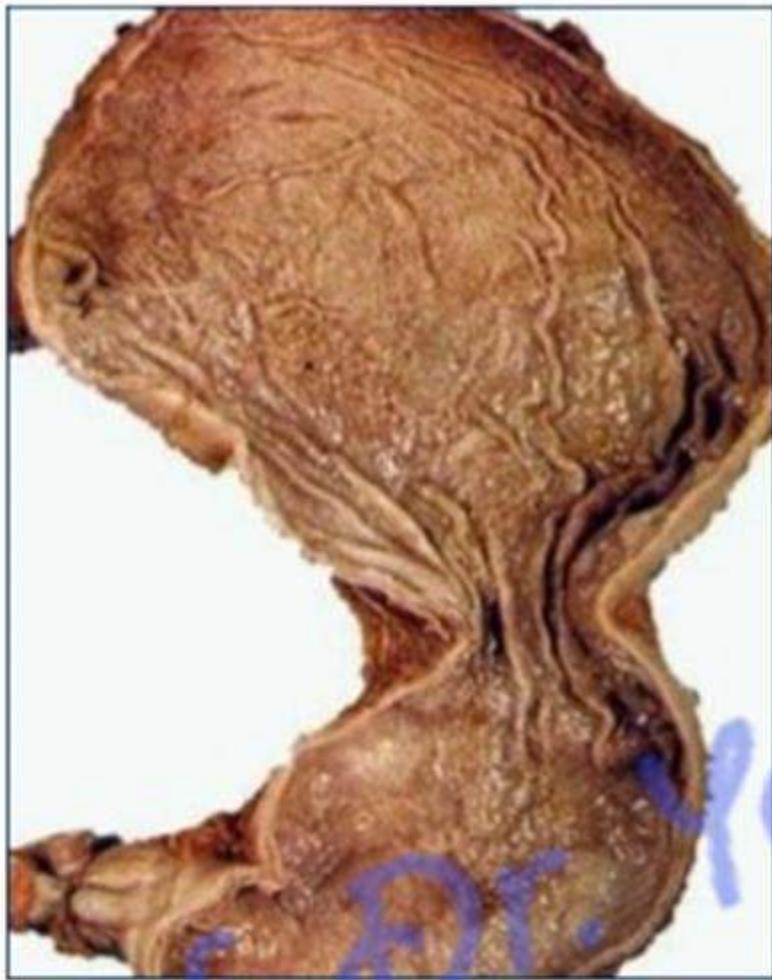

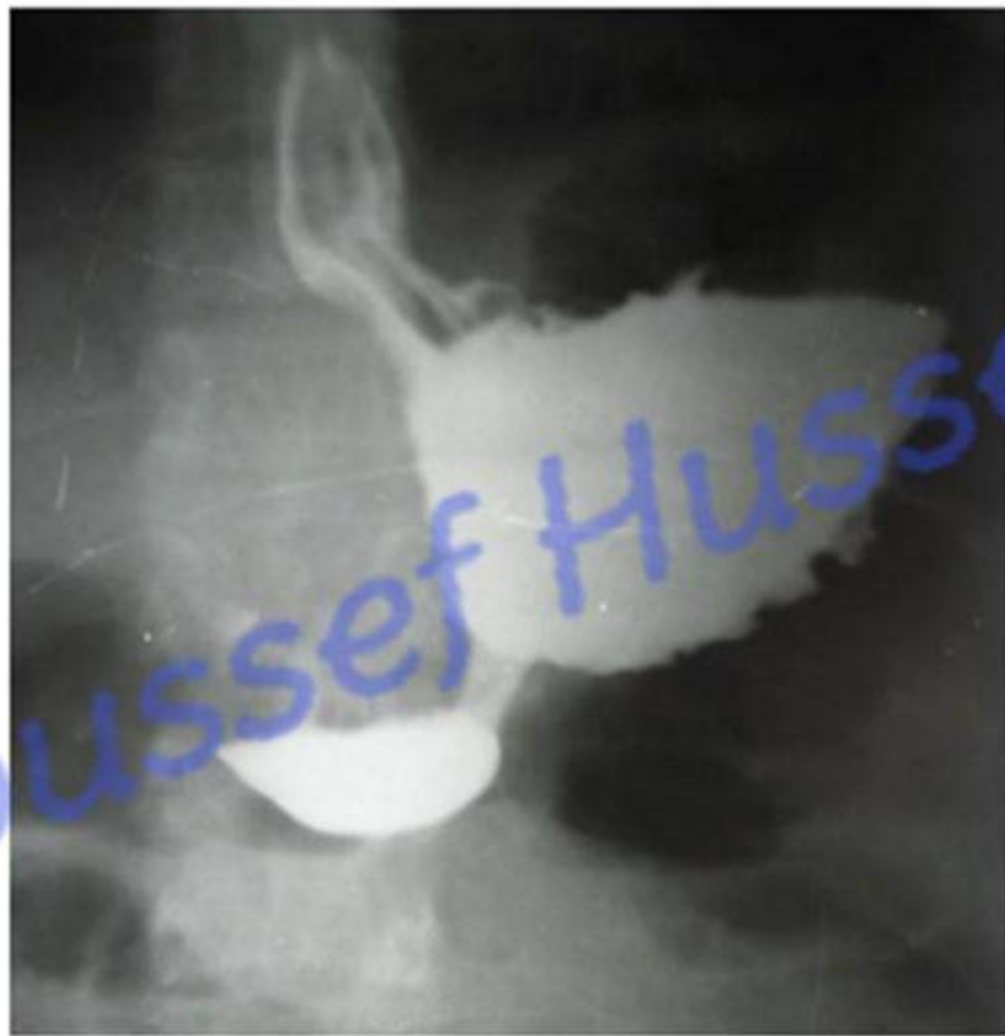

Hourglass stomach: due to abnormal constriction of the middle of the body of the stomach

dr_youssefhussein@yahoo.com

Prof. Dr. Youssef Hussein Anatomy - YouTube



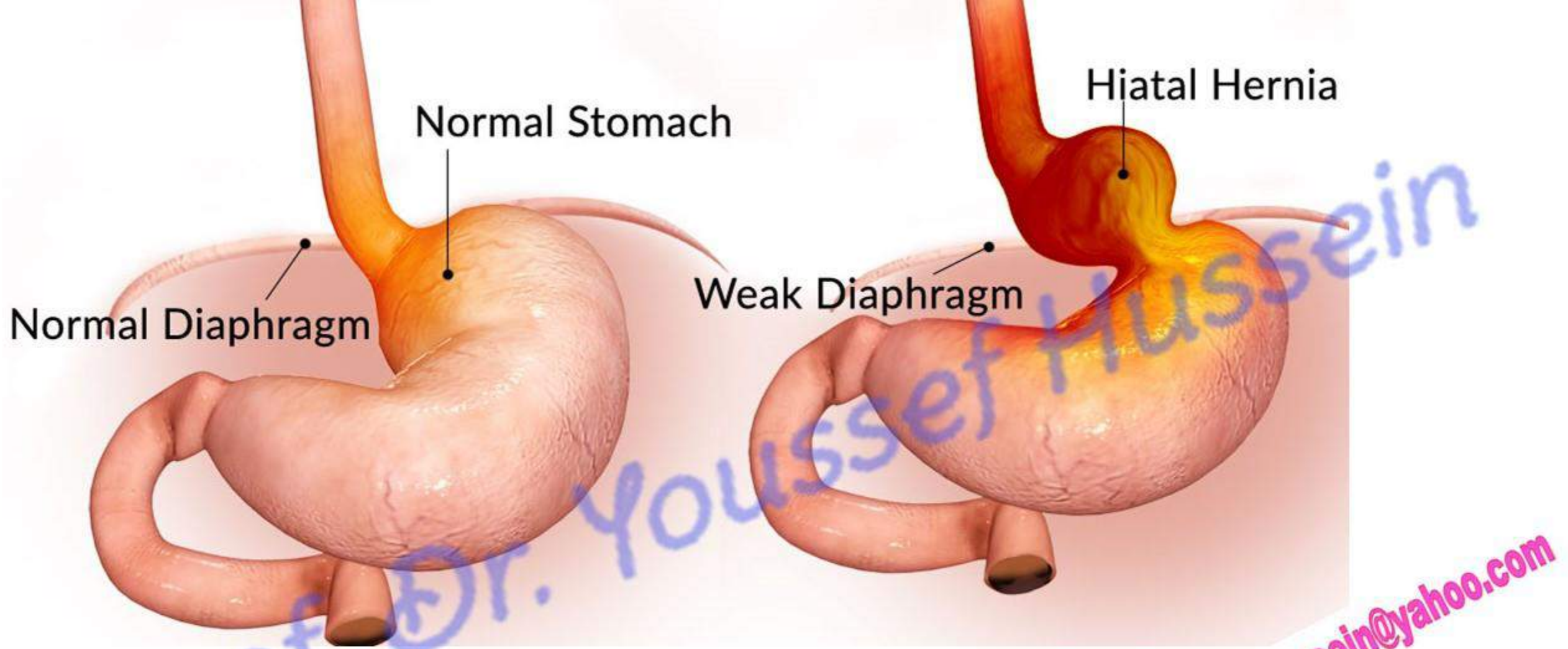

Congenital hiatus hernia, part of the stomach above the diaphragm due to short esophagus.

[Prof. Dr. Youssef Hussein Anatomy - YouTube](#)

dr_youssefhussein@yahoo.com

dr_youssefhussein@yahoo.com

Derivatives of Mesogastrium

dr_youssefhussein@yahoo.com

Prof. Dr. Youssef Hussein Anatomy - YouTube

**** Derivatives of ventral mesogastrium:**

- **Liver** grows between its 2 layers dividing it into:

A- Ventral part:

falciform ligament

connecting the liver to anterior body wall.

B- Dorsal part: lesser

omentum connecting

liver to lesser curvature of the stomach.



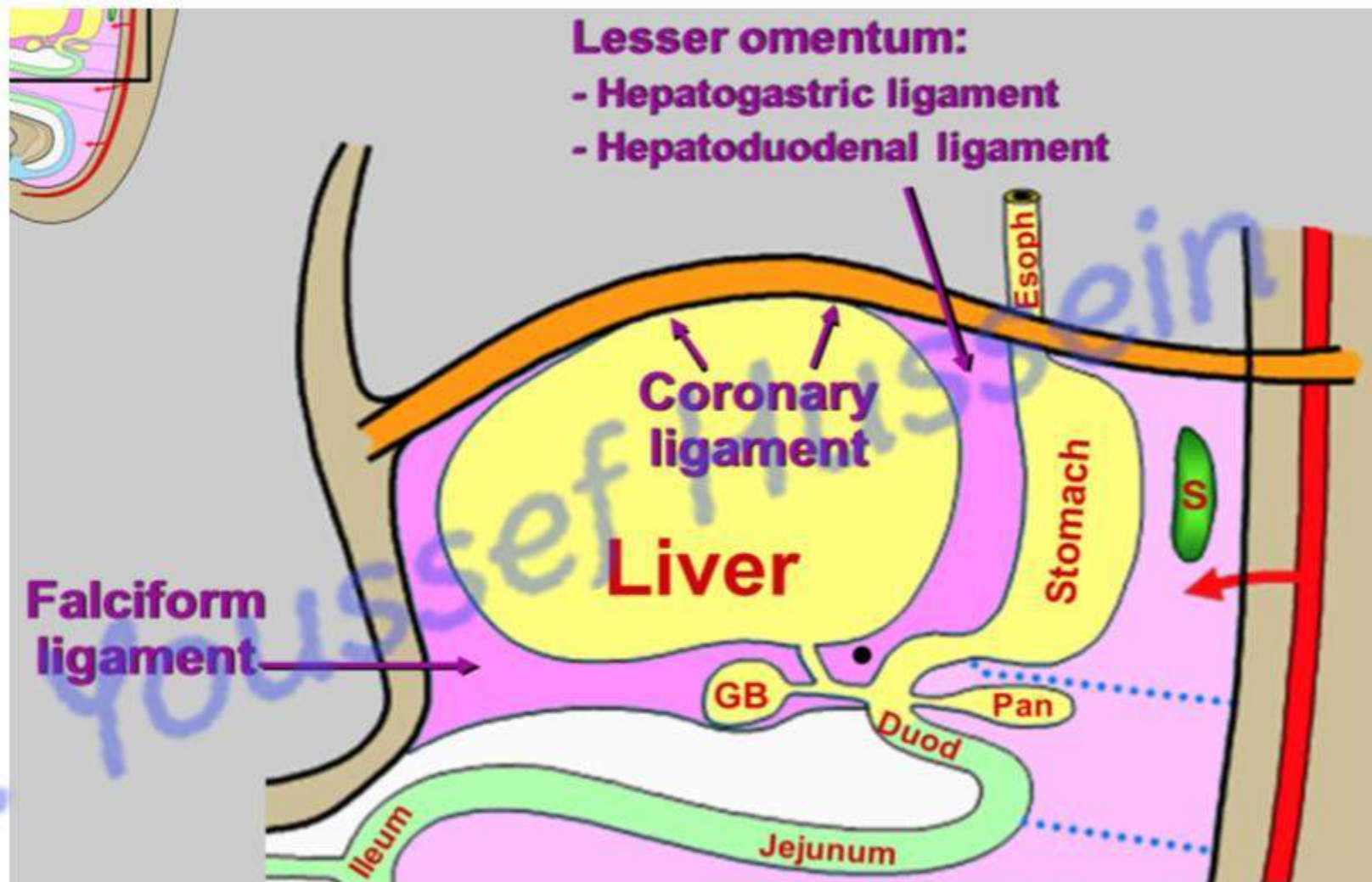

**** Derivatives of dorsal mesogastrium:**

1- Cranial part forms **gastrophrenic ligament** between fundus of stomach and diaphragm.

2- Middle part is divided by spleen into:

A- Ventral part: **gastrosplenic ligament** between stomach and spleen.

B- Dorsal part: **lienorenal ligament** between spleen and left kidney.

3- Caudal part forms **greater omentum**.

Derivatives of the Mesogastrium



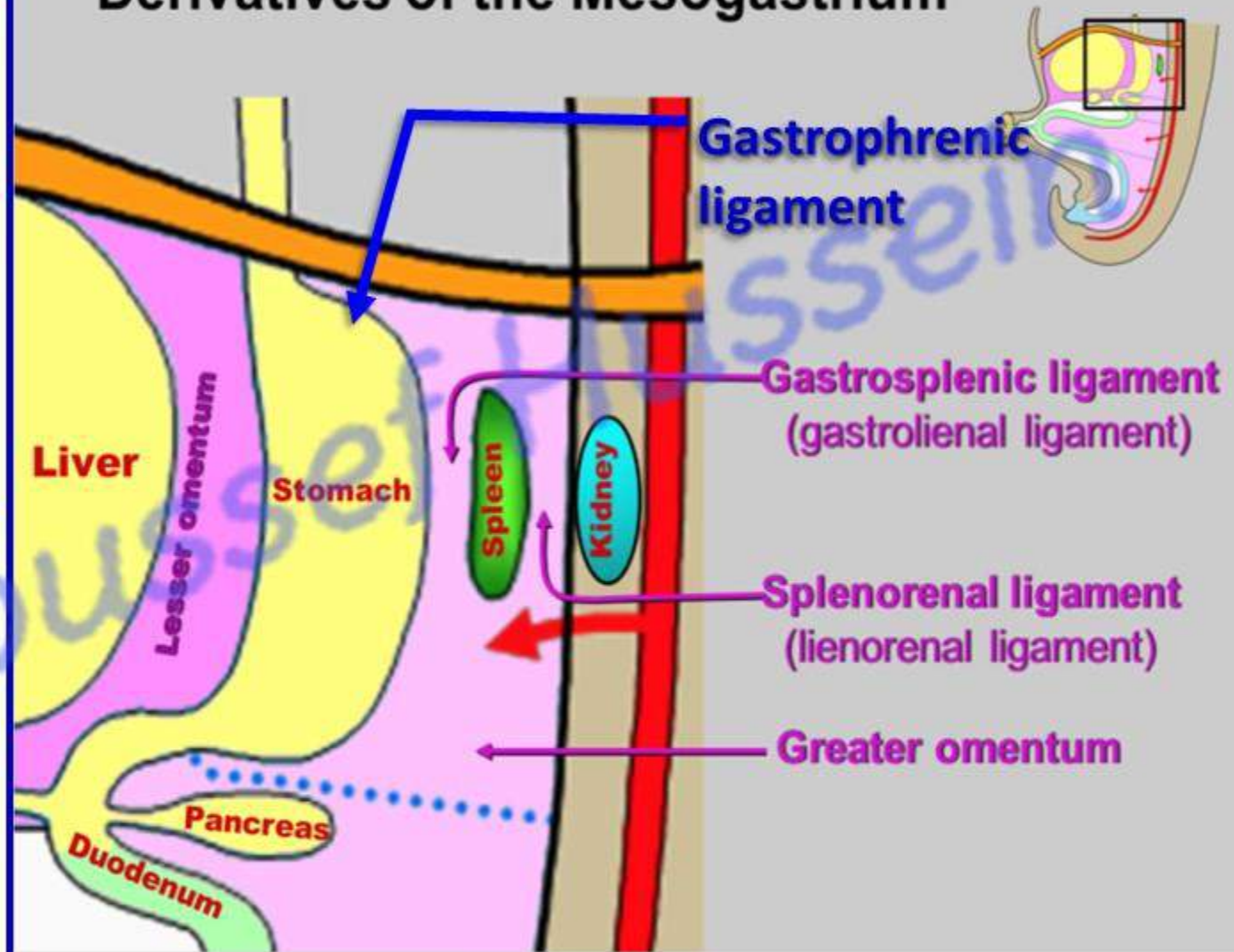

dr_youssefhussein@yahoo.com

Prof. Dr. Youssef Hussein Anatomy - YouTube

dr_youssefhussein@yahoo.com

Development of Pancreas

dr_youssefhussein@yahoo.com

[Prof. Dr. Youssef Hussein Anatomy - YouTube](#)

* The pancreas develops from 2 buds:

A- Ventral pancreatic bud arises from the proximal part of the **hepatic diverticulum** and extends between the 2 layers of the **ventral mesogastrium**.

B- Dorsal pancreatic bud arises from the dorsal wall of the duodenum **cranial to the hepatic diverticulum** and extends into the **dorsal mesogastrium**.

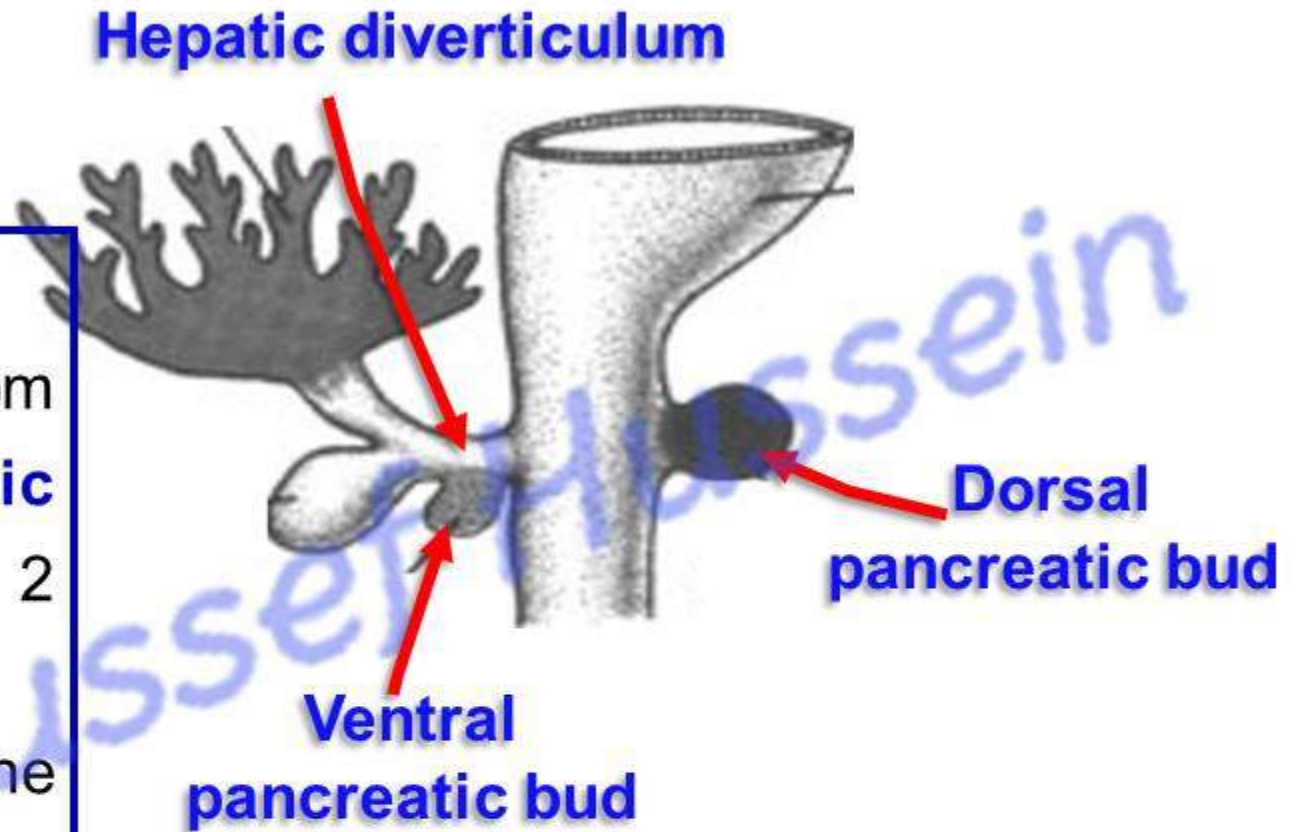

dr_youssefhussein@yahoo.com

Prof. Dr. Youssef Hussein Anatomy - YouTube

- As a results of unequal growth of the wall of the duodenum and Rotation of the stomach 90° (clockwise);

- Movement of the ventral pancreatic bud to become with the dorsal bud in the concavity of the duodenum.



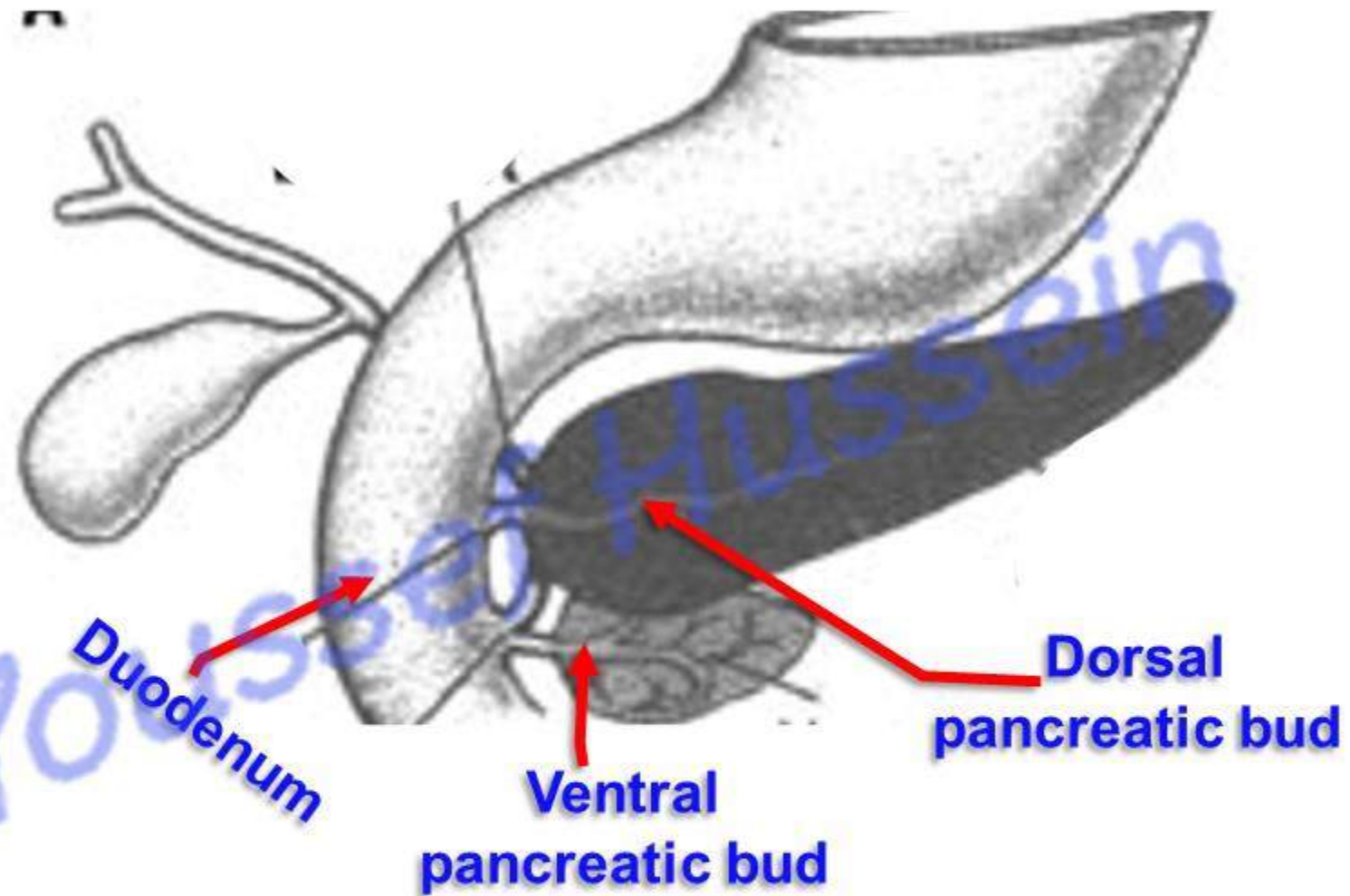

dr_youssefhussein@yahoo.com

Prof. Dr. Youssef Hussein Anatomy - YouTube



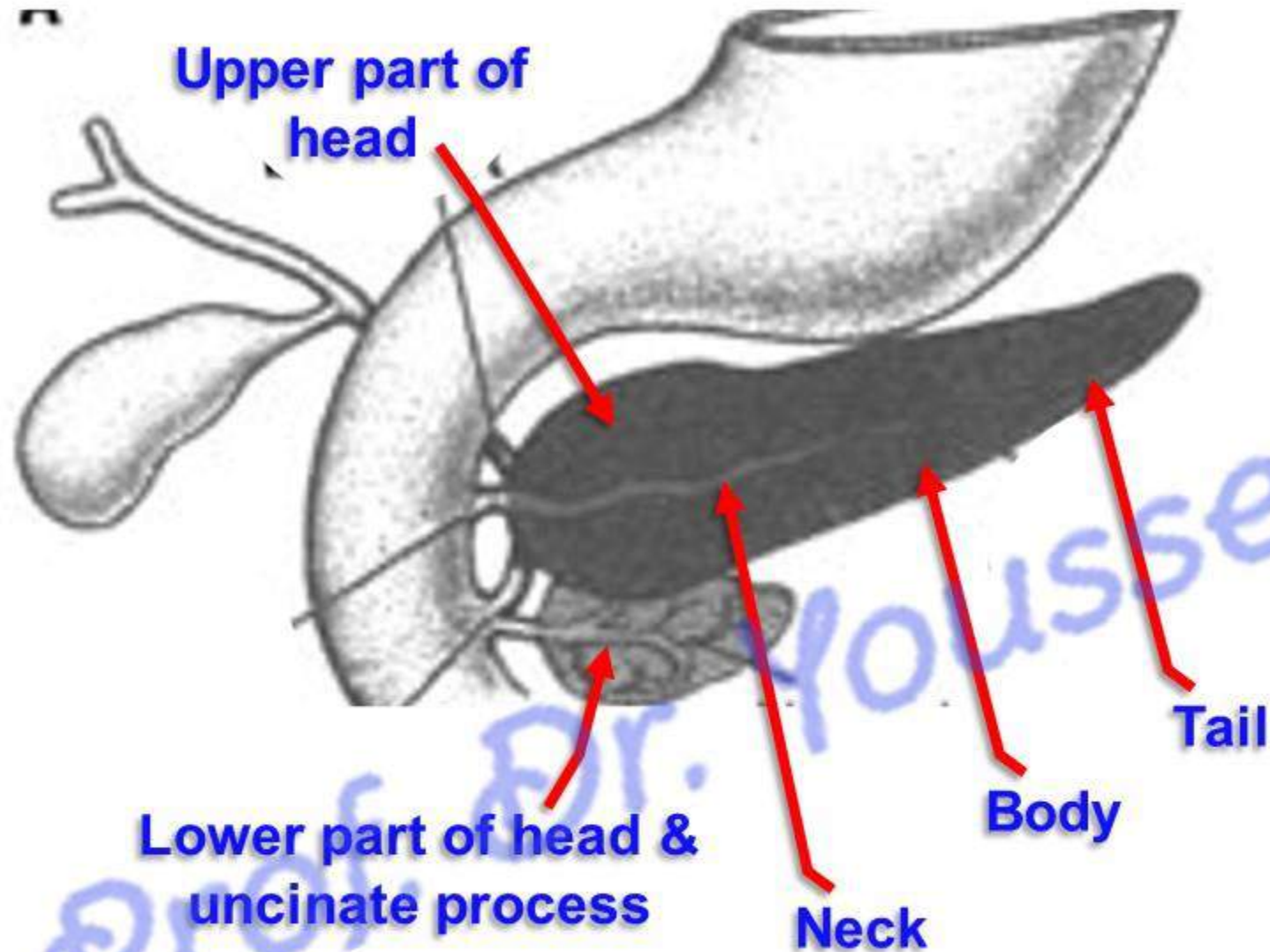

- **Dorsal pancreatic bud** gives rise to the upper part of the head, neck, body and tail.
- **Ventral pancreatic bud** forms the lower part of the head and its uncinate process.

dr_youssefhussein@yahoo.com

Minor duodenal papilla

** Development of pancreatic ducts:

a- Distal part of dorsal pancreatic duct unites with **ventral duct** and forms **main pancreatic duct (duct of Wirsung)**, joins CBD and forms **hepatopancreatic duct** which opens at **major duodenal papilla (Vater)**.

b- Proximal part of the dorsal pancreatic duct form **accessory pancreatic duct (Santorini's Duct)** and opens at the **minor duodenal papilla** (one inch above).

Major duodenal papilla

Common bile duct

Proximal part of Dorsal pancreatic duct



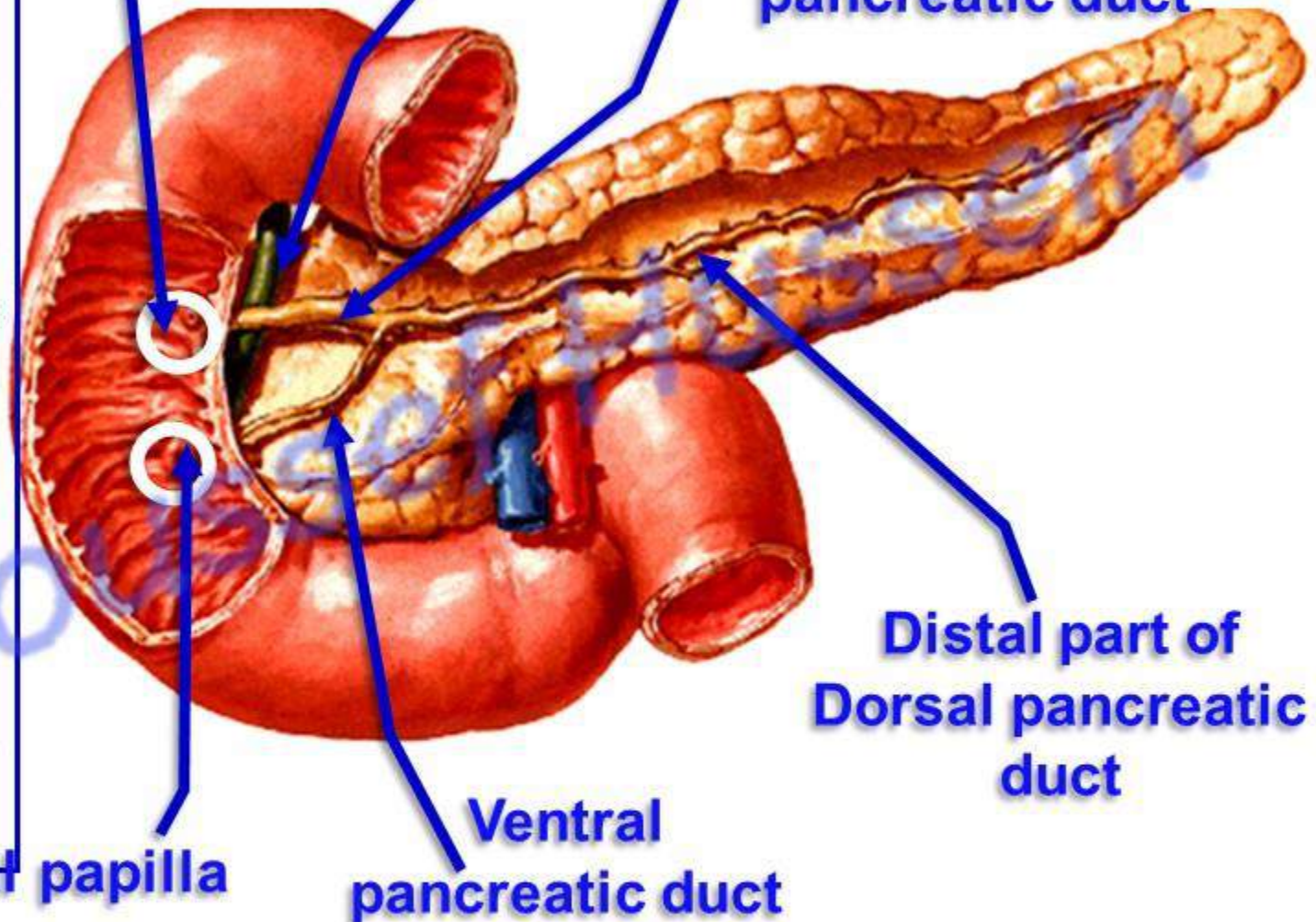

Distal part of Dorsal pancreatic duct

Ventral pancreatic duct

- Some acini becomes solidified and separated to form **islets of Langerhans** that secrete insulin.

[Prof. Dr. Youssef Hussein Anatomy - YouTube](#)

**** Congenital Anomalies of the pancreas**

- **Agensis:** Failure of formation of pancreatic buds is extremely rare
- **Hypogenesis:** incomplete development of the pancreatic buds.
- Failure of formation **islets of Langerhans**
 - **Type I diabetes mellitus (Inadequate of insulin)**

- **Ectopic pancreatic tissue**
- **Pancreatic divisum:** Failure of fusion of ventral pancreatic duct and distal part of dorsal pancreatic ducts together.
 - Upper part of head, body and tail drain in **minor duodenal papilla**
 - Lower part of head drains in **major duodenal papilla**.

Prof. Dr. Youssef Hussein Anatomy - YouTube

dr_youssefhussein@yahoo.com



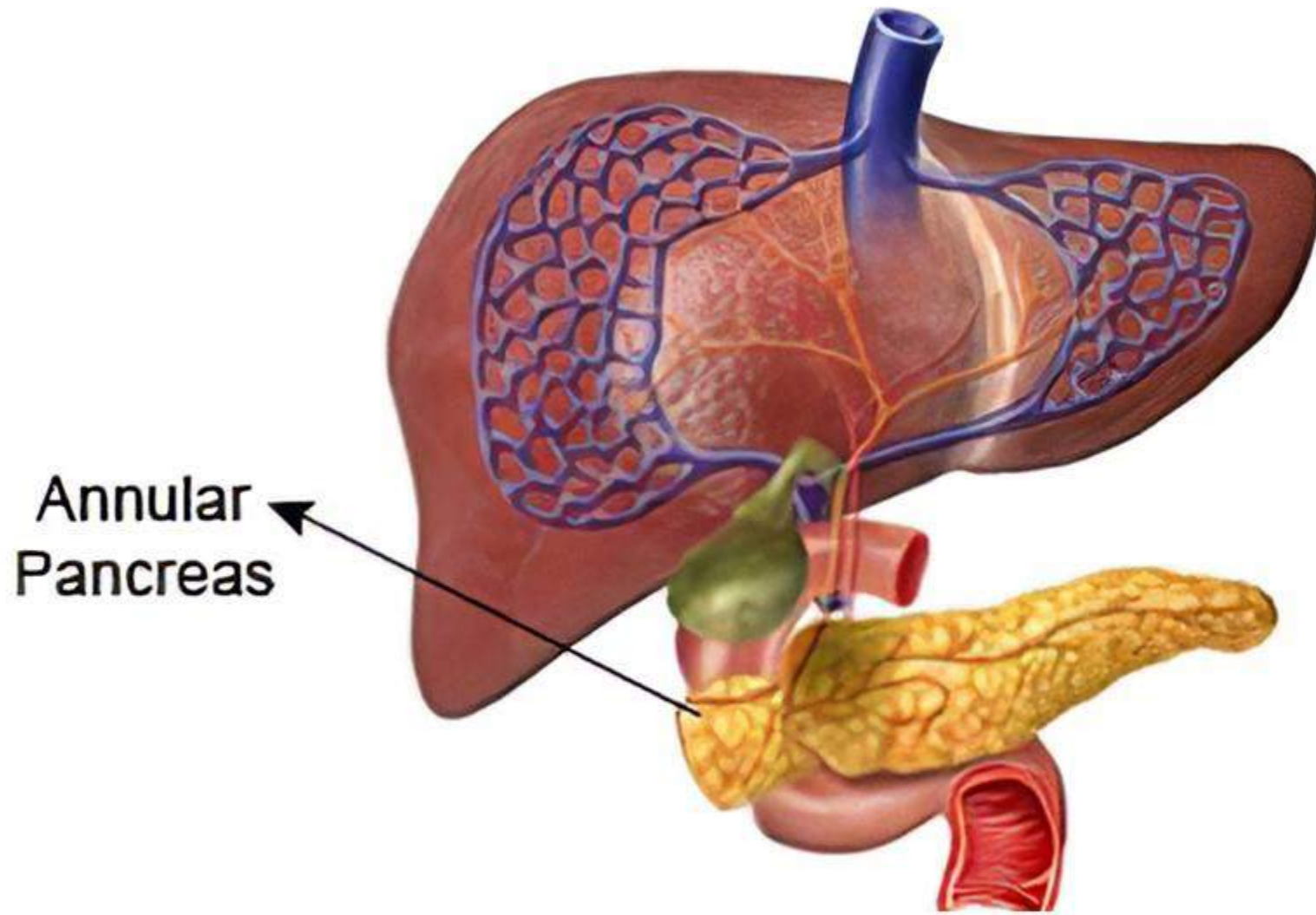

- **Annular pancreas:** a ring of pancreatic tissues surround duodenum due to **failure of rotation of the ventral pancreatic bud.**
- It may constrict the duodenum causing vomiting.

dr_youssefhussein@yahoo.com

[Prof. Dr. Youssef Hussein Anatomy - YouTube](#)

https://www.youtube.com/channel/UCVSNqbibj9UWYaJdd_cn0PQ

يُمنع أخذ السلايدات بدون
إذن المحرر و اي اجراء
يخالف ذلك يقع تحت طائلة
المسؤولية القانونية
جميع المعلومات للاستخدام
التعليمي فقط

الـيوتيوب د. يوسف حسين



Questions

<https://www.youtube.com/@ProfDrYoussefHusseinAnatomy/playlists>