## **Endocrine Histology**

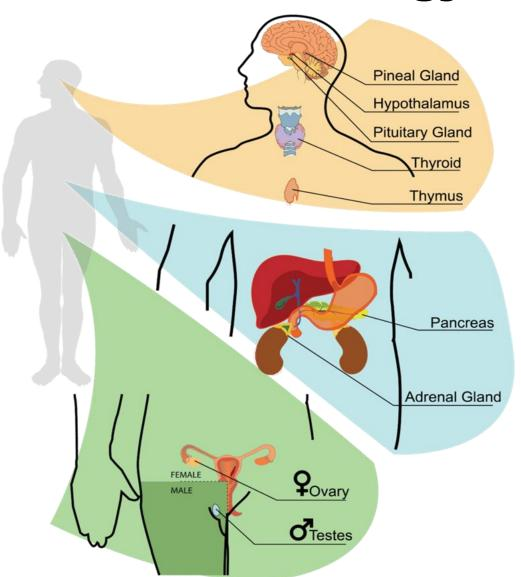

### **Glands**

1-Exocrine (has ducts): e.g.Salivary glands,

Secrete saliva in the mouth cavity through ducts.

#### **2-Endocrine(has no ducts):**

e.g. Thyroid ,pituitary glands. Secrete hormones directly into the blood.

**3-Mixed:** e.g. Pancreas ,Secretes digestive enzymes in the intestine & insulin hormone to the blood

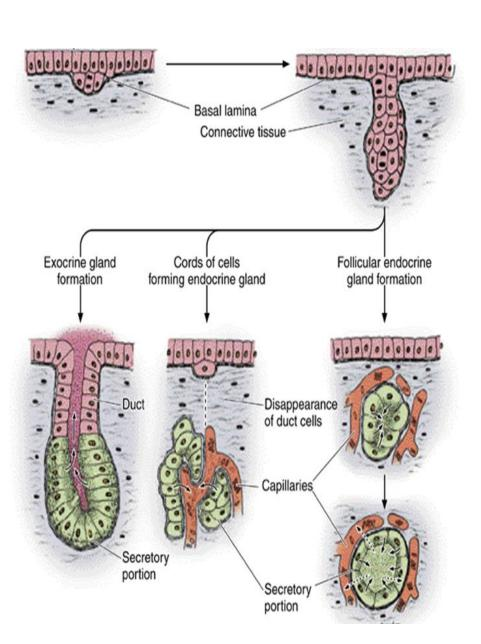

## The endocrine system

- The endocrine system provides connection from the hypothalamus of the brain to all the organs that maintain a constant temperature, maintain homeostasis, reproduction, or perform the basic actions and functions that are essential for life.
- ☐ The endocrine system is a control system of ductless <u>glands</u> that secrete hormones within specific organs.
- ☐ Hormones a small chemical act as "messengers," can enter the blood stream and cause an action at a distant location in the body.
- ☐ Hormones can be chemically classified into:
- 1. Protein: Hormones that are modified amino acids.
- 2. Steroids: Hormones that are lipids synthesized from cholesterol.

## **Patterns of Hormone Action**

#### **Target cells or tissue:**

#### Specific cells affected by a hormone

- Endocrine : circulated by blood todistant target cells
- Paracrine : Hormones that affectneighboring cells
- Autocrine: Hormones that act on the cells that secrete them
- Neuroendocrine
- Neurotransmitter

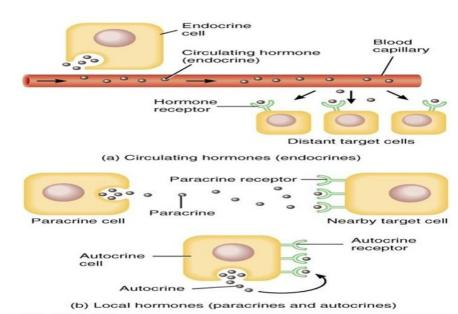

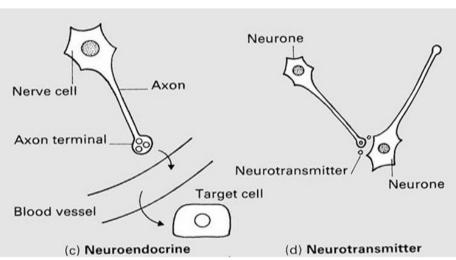

## **Introduction to the Endocrine System**

#### The endocrine system

## Principle glands:

- > Hypothalamus
- Pituitary gland
- Pineal body
- Thyroid gland & Parathyroid
- Suprarenal gland (adrenal)
- Pancreas
- Gonads (testis, ovary) + placenta

#### Local Hormones

- GIT (Diffuse neuroendocrine system)
- Neurotransmitter (nerve ending)

#### Others

Kidney (erythrop + renin), heart (ANF) Thymus (hormone stimulate T cell maturation) & adipose (leptin)

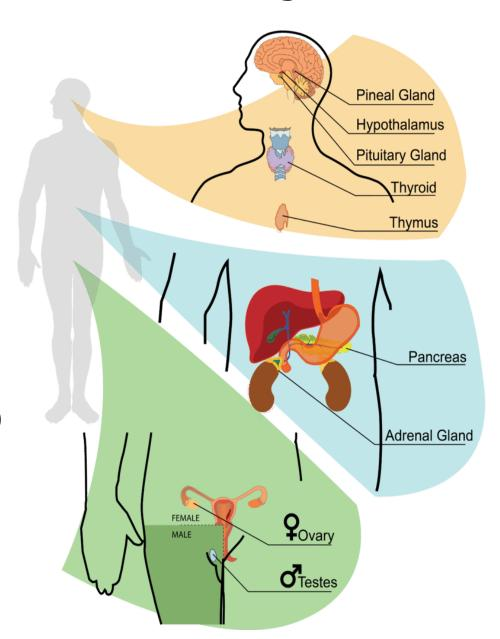

## **General histological structures**

#### **Protein secreting cells**

- Active nucleus with prominent nucleolus
- **Basophilic** cytoplasm
- ❖ Numerous ribosomes & rER
- Prominent golgi & numerous mitochondria
- Secretory granules (stored hormones)

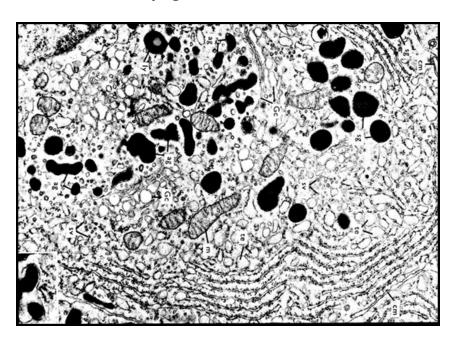

#### **Steroid secreting cells**

- Active nucleus prominent nucleolus
- > Acidophilic cytoplasm
- Numerous sER
- > numerous mitochondria
- Numerous lipid droplets (Not stored hormones)

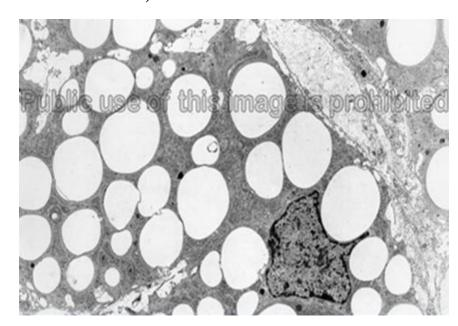

## Basic structure of endocrine glands

#### Cords

#### □ Stroma

CT inside the gland

- > CT capsule & C.T septa
- > Loose tissue

#### □ Parenchyma

- Plexus of blood vessels
- Cells (cords or follicles)

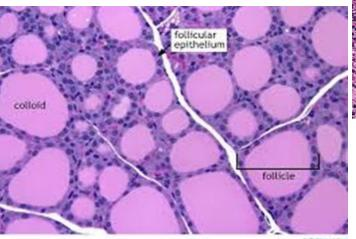

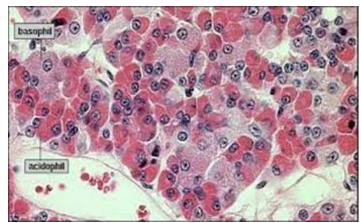

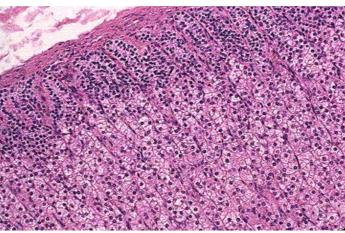

**Follicles** 

# Pituitary gland (Hypophysis Cerebri)

Site: The pituitary gland (hypophysis) is found in the inferior part of the brain and is connected to the bottom of the hypothalamus by a slender stalk called the infundibulum.

- ☐ The pituitary gland consists of **two major** regions:
- Anterior pituitary gland (anterior lobe or adenohypophysis)
- Posterior pituitary gland (posterior lobe or neurohypophysis).
- ☐ The Anterior pituitary is involved in sending hormones that control all other hormones of the body so referred to as the **master gland**

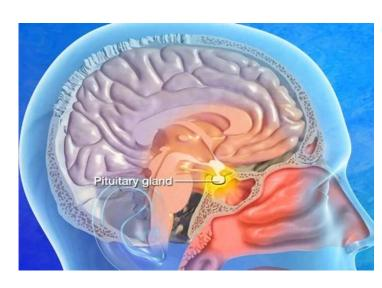

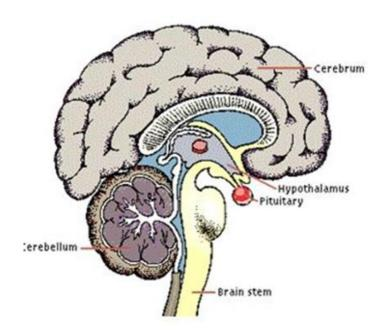

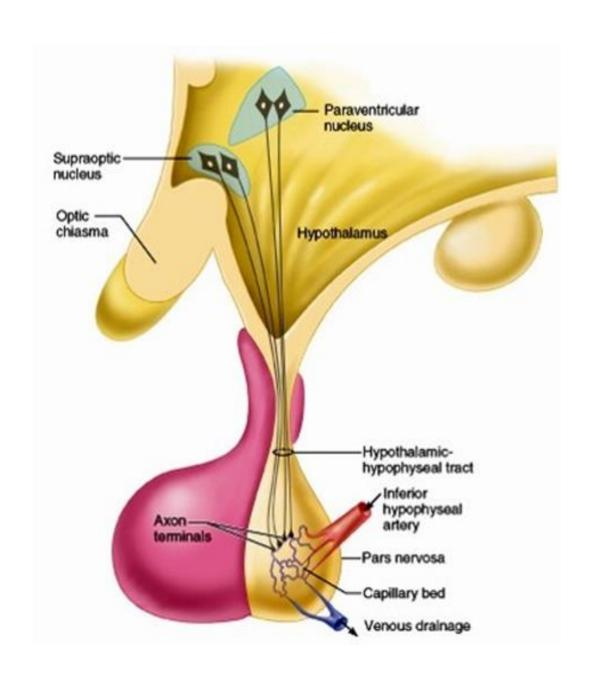

## **Pituitary gland**

Site: Lies in the sella turcica (bony cavity of sphenoid)

Covered by **diaphragma sellae** (fold of dura mater)

**Size**: 0.5 gm

**Stroma**: surrounded by a **thin connective tissue** capsule/ loose connective tissue between the capsule and the periosteum.

Parenchyma: it has a dense plexus of thinwalled veins + Cells

epithelial component:

adenohypophysis (anterior pituitary)

neural component:

Neurohypophysis (posterior pituitary).

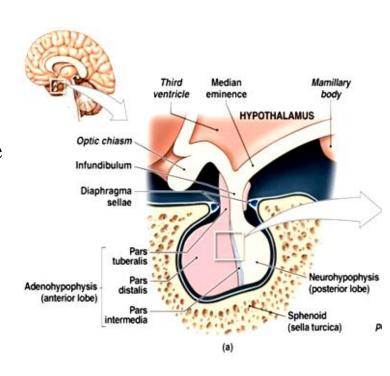

## **Development**

	Adenohypophysis (glandular part)	Neurohypophysis (nervous part)
Derived from	Oral ectoderm	Neural ectoderm  3 <sup>rd</sup> ventricle
	pinched off (Rathke's pouch)	in contact with the brain by neural stalk (infundibulum)
Stain	Dark	Pale
Consist of	Glandular epithelium in the form of irregular branching cords	Nerve fibers

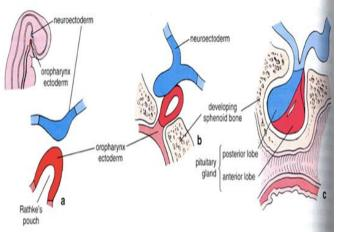

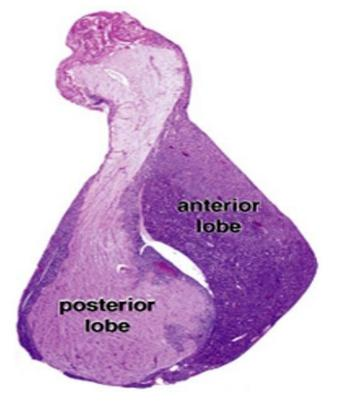

## **Adenohypophysis**

#### 1. Pars distalis

#### 2. Pars Tuberalis

- Highly vascular region containing the veins of the hypophyseal portal system and wraps the pituitary stalk (infundibulum).
- Principal cells of the pars tuberalis are chromophobes

#### 3- Pars Intermedia

- contains basophil and chromophobe cells surrounding colloid-filled cysts, the nature of the colloid is yet to be determined.
- In human/unclear function
- In animals / the basophilic cells produce melanocyte stimulating hormone (MSH)

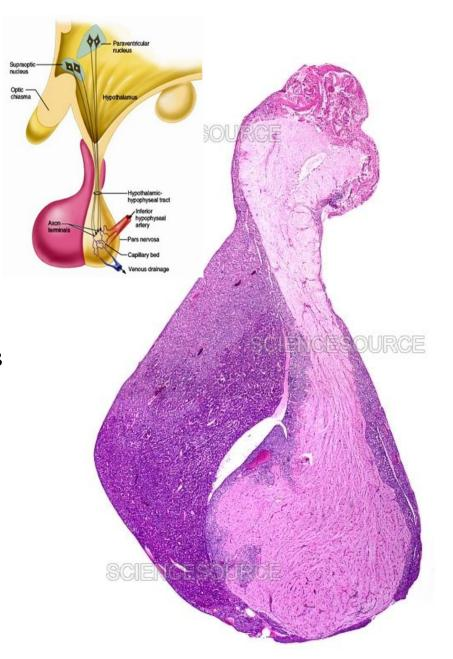

#### 1- Pars distalis

**Stroma**: CT capsule, reticular fibers.

**Parenchyma** 

**Fenestrated sinusoids** 

+ Cell cords of epithelial cells

Staining characteristics the cells are of

two types:

1- Chromophobes 52%

(which do **not stain intensely**).

2- Chromophils 48%

(having **densly** stained cytoplasmic **granules**)

- Basophils 11% (darkly stained)
- Acidophils 37% (pink stained)

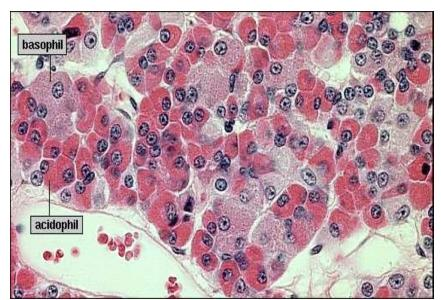

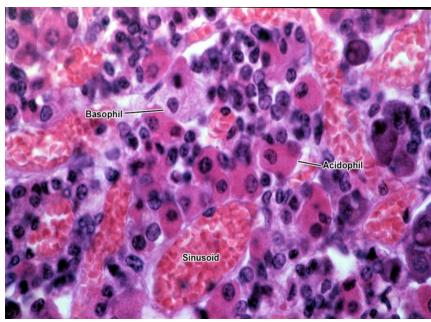

## **Cells of pars distalis**

### **Chromophils Chromophobes**

Function	Endocrine cells	Stem cells or exhausted chromophils Present mainly in pars tuberalis
Affinity for stain Size & shape Percentage	Great Large, polyhedral  48% 11% basophils, 37% acidophils	Weak Small, rounded 52%
Organelles Granules	Of protein secretion Contain granules	Few Degranulated cells or reserve cells

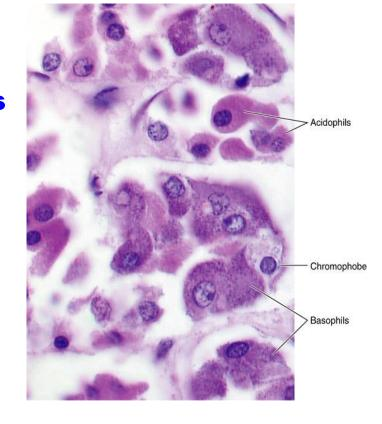

#### **Identification of the cells**

- > Routine stains
- > Special stain
- > Immuno-histochemistry
- > Transmission electron microscope

**Adenohypophysis hormones** 

Cells		%	Function
Chrom	ophobes	52%	degranulated cell, under- development cell (They are now thought to represent acidophil and basophilic cells in a <b>dormant</b> or recently <b>degranulated</b> stage)
			FSH
	Gonadotropic cells		LH
Basophils	Thyrotropic cells	11%	TSH
	Corticotropic cells		ACTH
Acidophils	Somatotropic cells		GH or somatotropic hormone (STH)
Mammotropic cells = Erdheim cells crinophagy	37%	Prolactin (PR) or lactogenic hormone (LTH)  Large in lactation & small in males & non pregnant	

## **Anterior pituitary (H&E stain)**

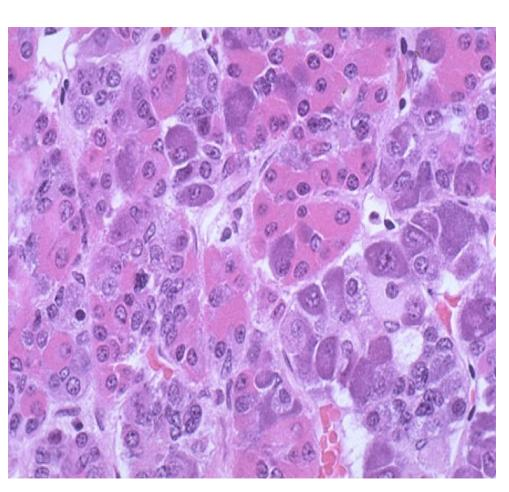

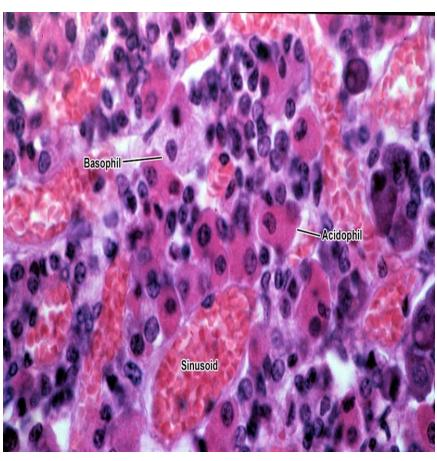

# Immunohistochemical localization of growth hormone

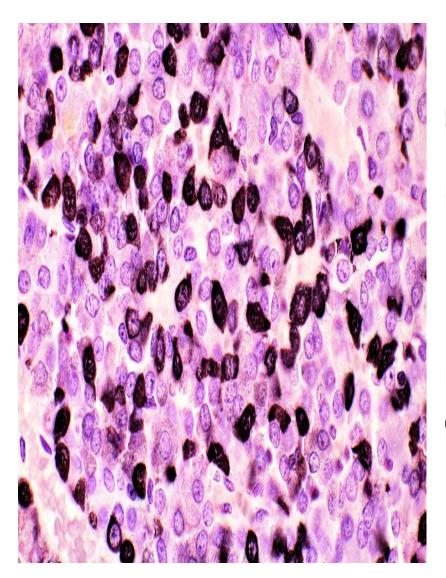

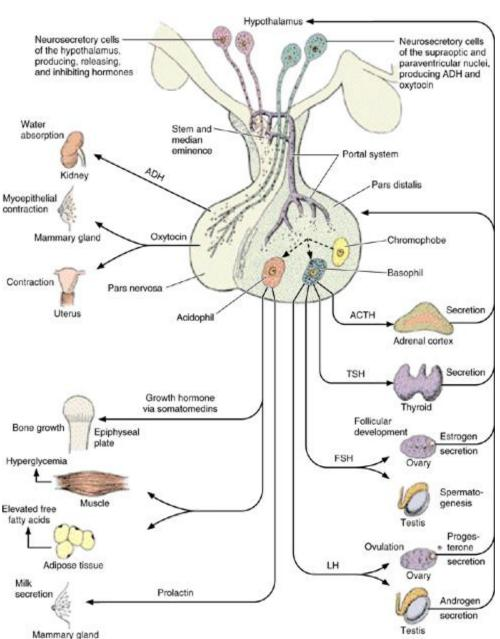

## 2- Pars intermedia

	In humans	In animals
Development	rudimentary	Well developed
Arrangement	cords	Layers and cysts
Cells	Cuboidal Faint basophilic	Cuboidal basophilic
Function	Non specific and unknown function	MSH (melanocytes- stimulating hormone)

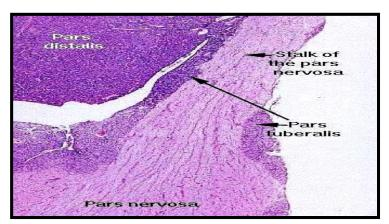

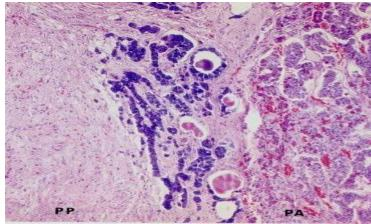

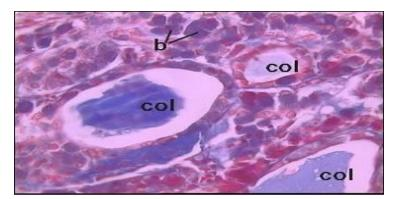

## **Neurohypophysis (Pars nervosa)**

#### Two parts

**Infundibulum,** a slender stalk of nerve tissue that suspends the pituitary gland from the base of the brain **pituitary stalk** 

The Pars Nervosa, is connected directly with the Hypothalamus of the brain by axons

#### components

#### 1- unmyelinated axons:

- of neurosecretory cells present in supraoptic
   and paraventricular nuclei of hypothalamus
- Transmit secretion through hypothalamohypophyseal tract.
- 2- Herring bodies: homogeneous red bodies stored in dilated terminal ends of these axons
- 3-Pituicytes: modified branched glial cells having supportive, nutritive and insulating function.
- 4-Rich blood capillary plexus

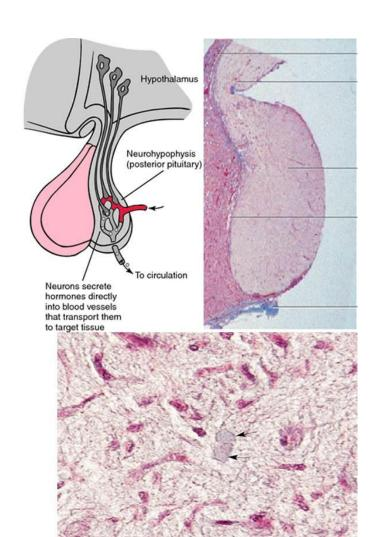

- Neuro-secretory cells forms Herring bodies i.e. granules/accumulations form a dilatation of the axon near the terminals/ contain either
- **Oxytocin** stimulate contraction of
- 1. Smooth muscle of uterus
- 2. Myoepithelial cells of mammary glands
- ❖ Antidiuretic hormone (ADH) (vasopressin) increasing reabsorption of water in renal tubule and causing the constriction of arterioles to increase blood pressure (Supraoptic nuclei)
- 1. Contraction of smooth muscle of BVs $\rightarrow \uparrow$  BP
- ↑ reabsorption of water from collecting tubules
   → hypertonic hypovolaemic urine
   (↓ ADH→ diabetes insipidus)

Pituicyte is a glial cell of the posterior pituitary.
They generally stain dark purple, They are similar to the astrocytes/glial cells of the CNS. irregular with processes / cytoplasm contain pigment granules / function: provides metabolic support of nerve fibres

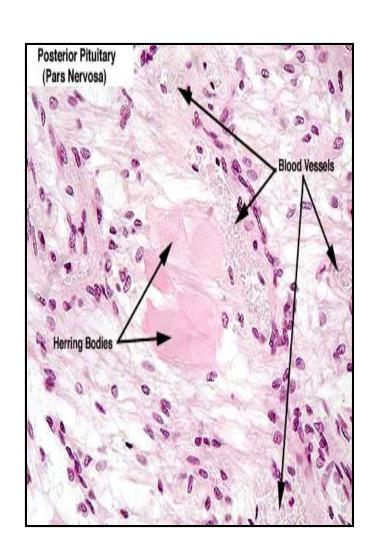

## **Blood supply of pituitary gland**

Releasing and inhibiting hormones
Pass to hypophyseal portal system to pars distalis

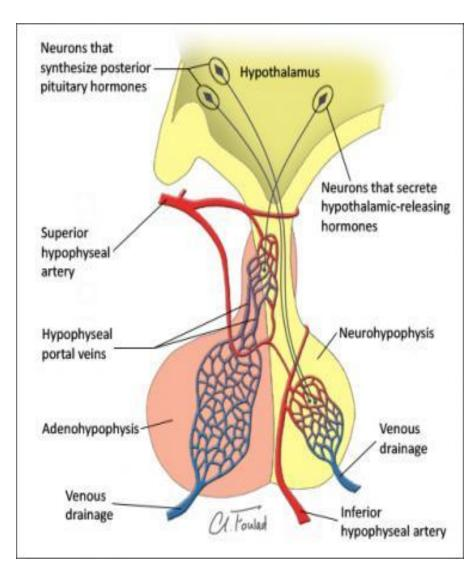

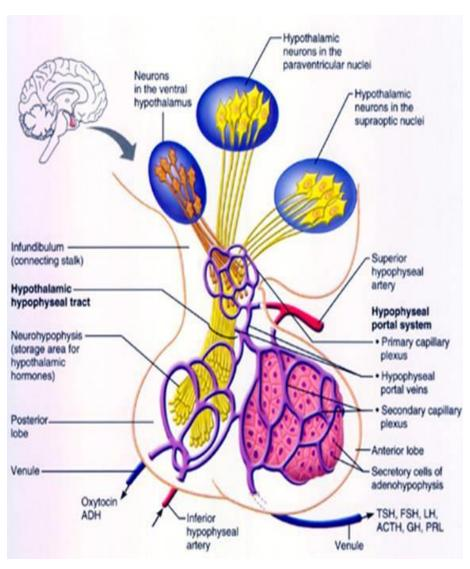

## Pineal body (Epiphysis cerebri)

- Small pine-cone shaped
- Rice grain in size

#### **Stroma:**

Pia mater → Septa (BVs & unmyelinated nerve fibers

### **Parenchyma:**

**Blood vessels +** Two types of branching cells

- 1. glial cells (astrocytes 5%), small dark nuclei
- 2. pinealocytes (95%), are large and lightly stained have larger, lighter and round nuclei secrete melatonin
- melatonin is involved in daily cycles or circadian rhythms. Levels are high at night as we grow sleepy & low at day light as we awake. The pineal body is directly light sensitive;

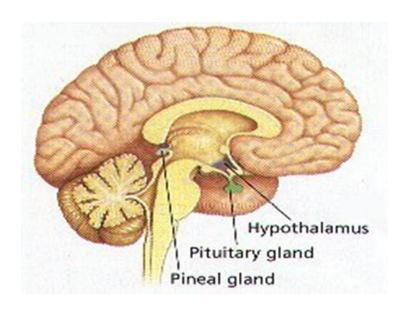

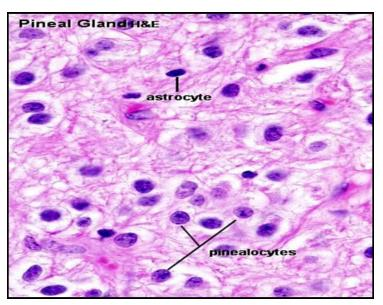

	Pinealocytes	Astrocytes (neuroglia)
Nuclei	large irregular with prominent nucleoli	elongated and denser
Cytoplasm	pale basophilic	Dark
Function	Melatonin secretion	Supportive & nutritive

## Pineal body with old age

- ↑ fibrosis
- † formation of calcified bodies
   (brain sand)

Brain Sand (areas of calcification) that are easily seen with the microscope. not a degenerative change; not pathological

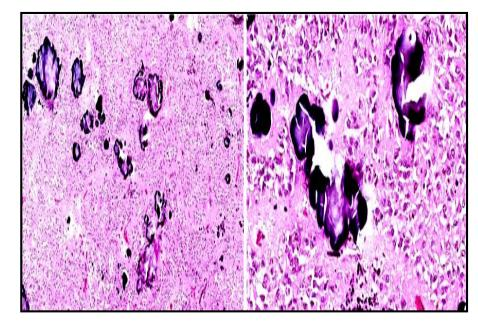

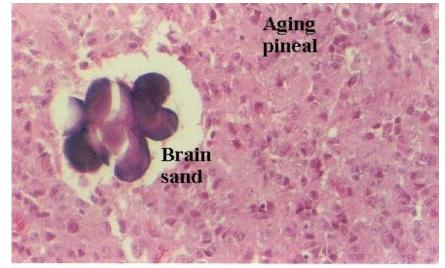

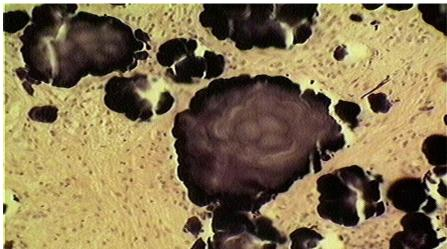

## **Thyroid gland**

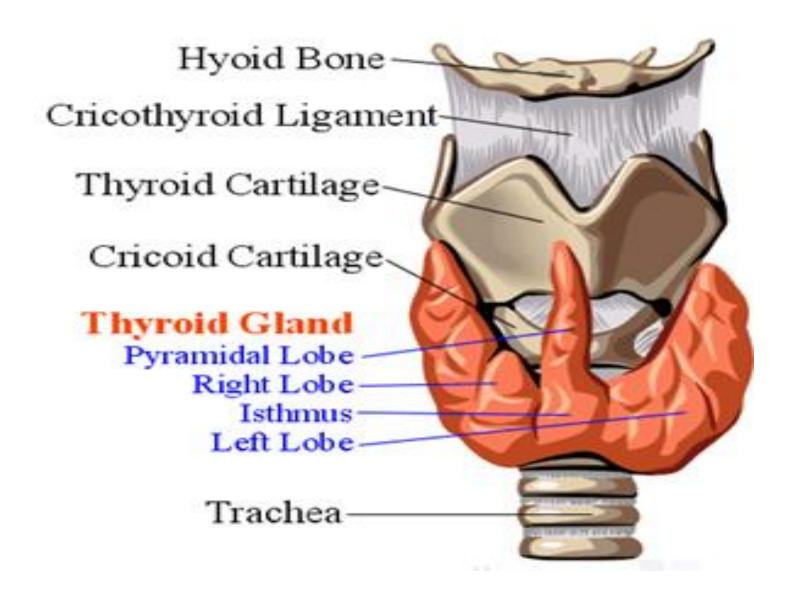

## Thyroid gland histology

#### **Stroma**

Thyroid gland is covered by a double capsule

- Outer: deep cervical fascia
- Inner: true CT capsule
   incomplete septa lobules
   surrounded by interlobular connective tissue
   + reticular fibers

## **Parenchyma**

1. Blood vessels

2. Follicles

Follicular cells

Parafollicular

Interfollicular cells

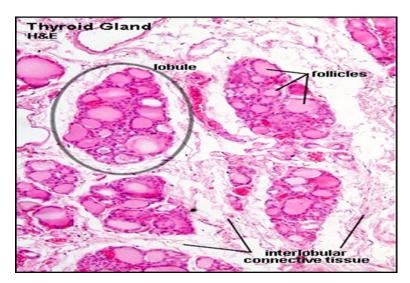

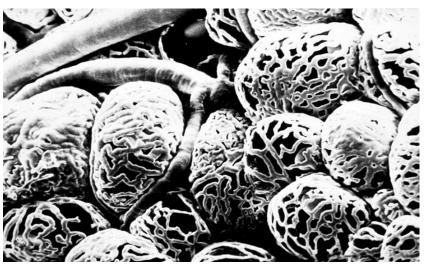

**Thyroid capillary beds SEM** 

## **Parenchyma**

- Follicles the structural and functional building block of the thyroid gland spherical in shape
- separated by scant interfollicular connective tissue.

#### Follicular epithelial cells

- □ Follicular cells: a simple cuboidal epithelium (variable depending on the functional state) secreting T3/T4
- Parafollicular cells (or "C cells")= clear cell parafollicular cells are scattered among follicular cells and in spaces between the spherical follicles, —large, pale stain and few in number, No direct contact with the follicular lumen, They are always situated within the basement membrane, which surrounds the entire follicle, secrete calcitonin.

#### **□** Interfollicular cells

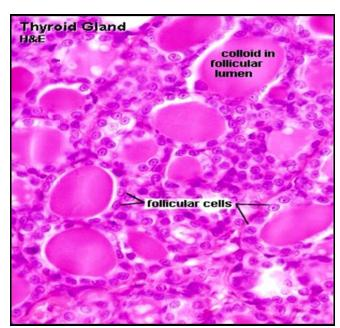

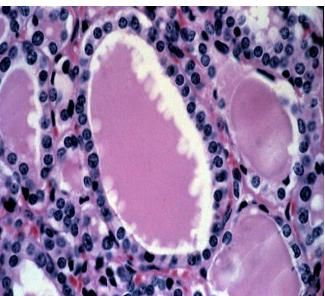

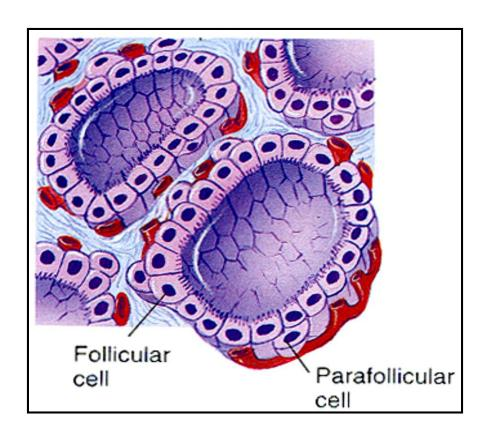

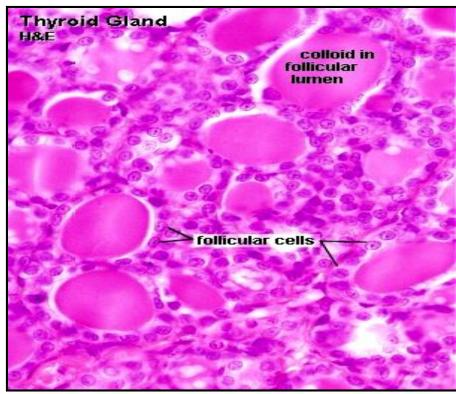

### **Parafollicular cells**

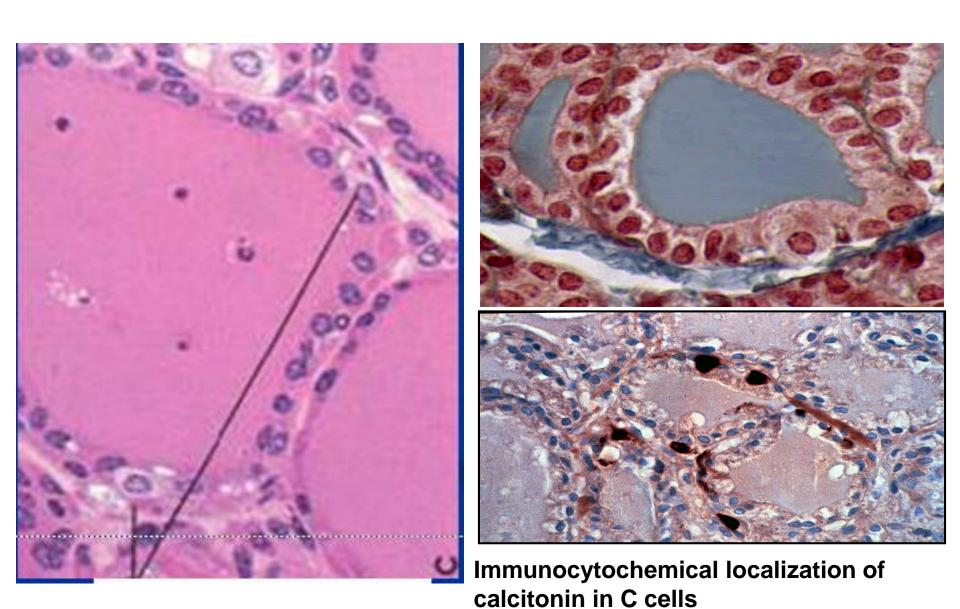

## Parafollicular cells

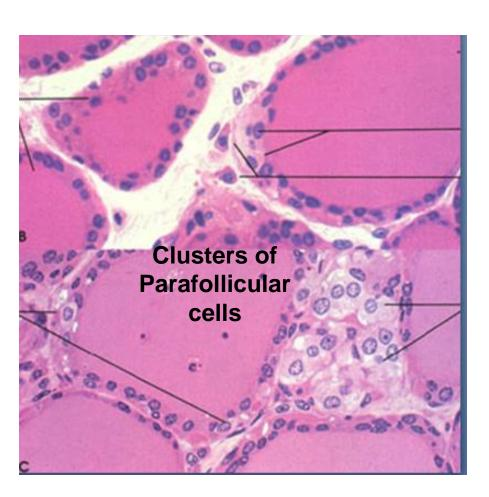

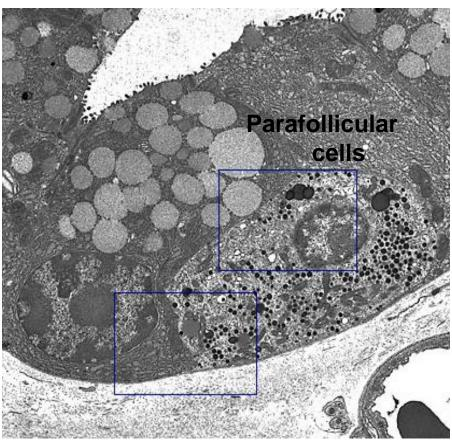

## Interfollicular cells

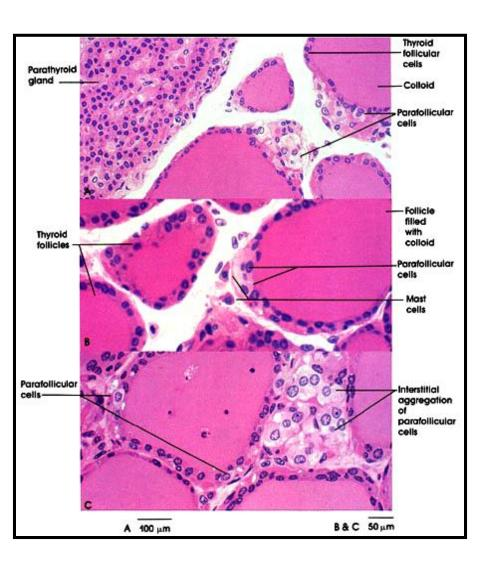

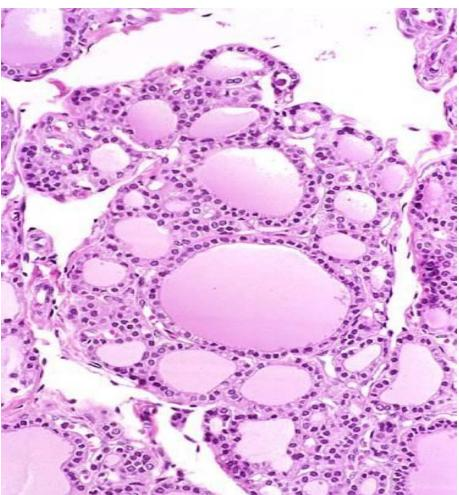

	Follicular cells	Parafollicular cells
Size	Smaller	larger
Number	numerous	Few
Extension	Reach the lumen	Do not
Stain	basophilic	pale
Secretion	•Stored extracellularly in the lumen •Secrete T3 &T4	•Stored intracellularly in small basal secretory granules •Secrete calcitonin
Lysosomes & phagosomes	abundant	Few in No

## Correlates EM structure of follicular cells to its function.

- > rER.
- Golgi apparatus
- **Exocytotic vesicles**

- > Microvillous border
- **Endocytotic vesicles.**
- **Lysosomes.**

- Synthesis of thyroglobulin.
- and form the vesicles.
- dischargeThyroglobulin into the lumen
- Follicular cells trap the iodide and liberate it as iodine in the follicular lumen
- Surface area
- iodination takes place extracellularly.
- reabsorb thyroglobulin.
- hydrolyse thyroglobulin to thyroxine
- thyroxine which is released into the fenestrated blood capillaries

# Follicular cells synthesis of T3 & T4

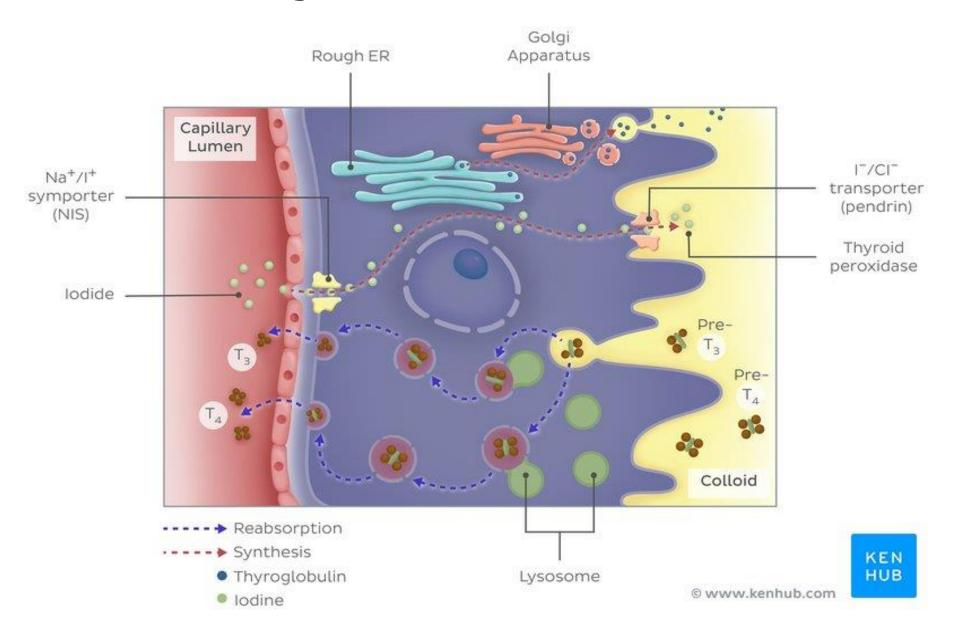

## **Functional states of thyroid follicles**

#### (hypoactive)

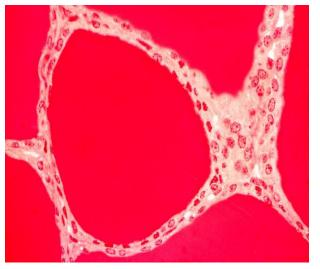

#### **Normal**

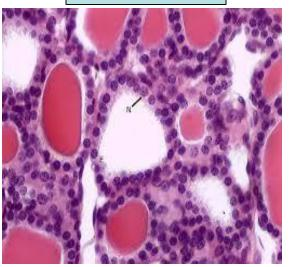

#### (hyperactive)

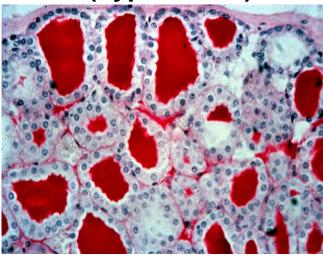

#### lodine deficiency goiter

Hypertrophy of thyroid gland

↓ iodine in diet →↓ T3

&T4 →↑ TSH

#### **Hypothyroidism**

In children → cretinism (dwarf & mental retardation)

In adults → myxedema

Hyperthyroidism (thyrotoxicosis)
Grave's disease or exophthalmic goiter

autoimmune disorder

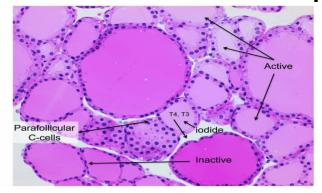

## **Parathyroid gland**

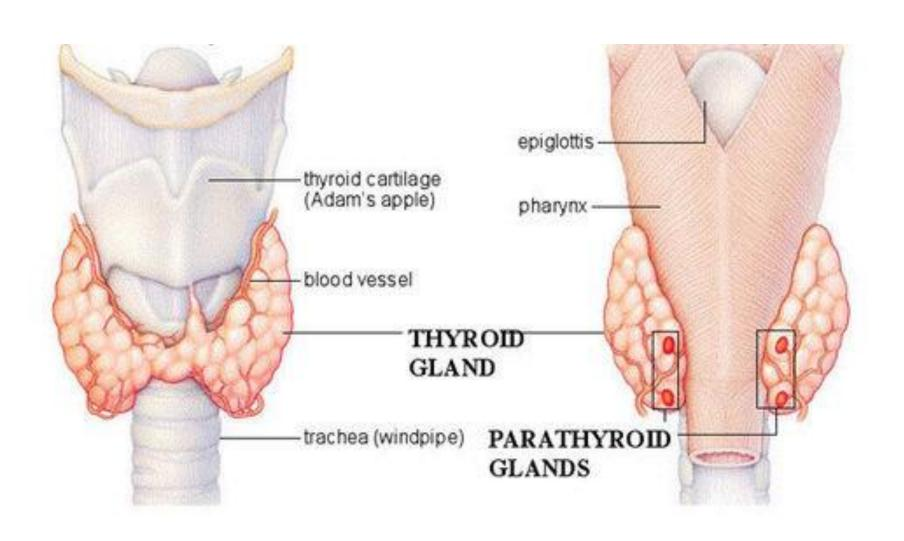

# **Parathyroid gland**

# **Stroma :** C.T. capsule + thin septa

 Each parathyroid gland is surrounded by a thin connective tissue capsule, delicate connective tissue septa with a considerable number of fat cells infiltrate the gland

### Parenchyma:

### Abundant capillaries +

Parenchymal cells are arranged in anastomosing cords contain **Two types of** cells arranged in cords separated by blood vessels

- Chief cells
- Oxyphil cells

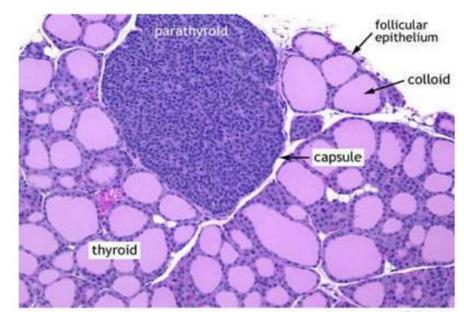

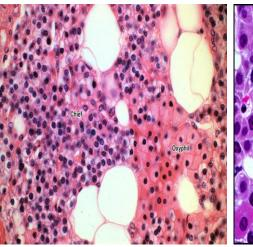

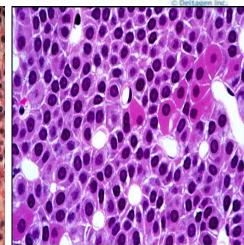

	Chief cells (principal)	Oxyphil cells	
size	Small polygonal	Large polygonal	
number	numerous	few	
Stain	Faint acidophilic	Deep acidophilic	
nucleus	Large vesicular	Small dense	
rER	more	sparse	
mitochondria	Moderate number	numerous	
Function	Parathyroid hormone († Blood Ca level)	unknown	

# Parathyroid gland with old age

- Fibrosis increase
- Increase number of fat cells

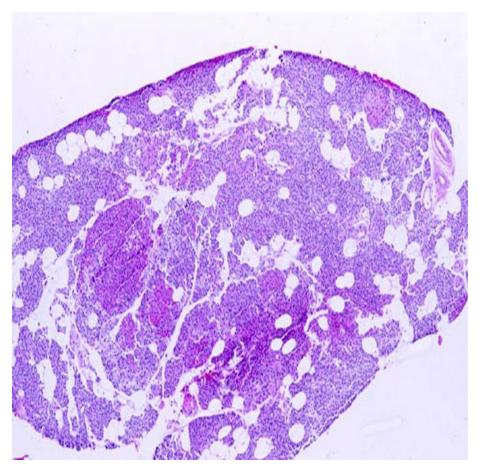

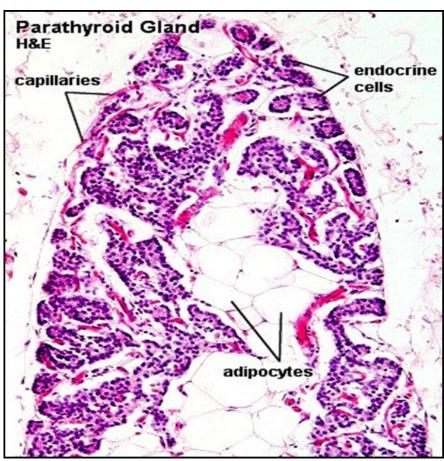

## Regulation of blood calcium level

- ↓ Blood Ca++ level  $\longrightarrow$  ↑ PTH  $\rightarrow$  ↑ Blood Ca ++ level through:
- 1. bone: ↑ osteoclasts
- 2. kidney: ↑ Ca ++reabsorption
- 3. intestine: ↑ Ca ++ ⇒ absorption
- ↓activity of osteoclast

### Hyperparathyroidism

- ↑ Parathyroid hormone →
- 1.bone fracture
- 2. Calcification of several organ

#### Hypoparathyroidism

- ↓ Parathyroid hormone →
- 1.bones become denser
- 2. excitability of nervous system  $\rightarrow$  tetany

# ADRENAL GLANDS or suprarenal gland

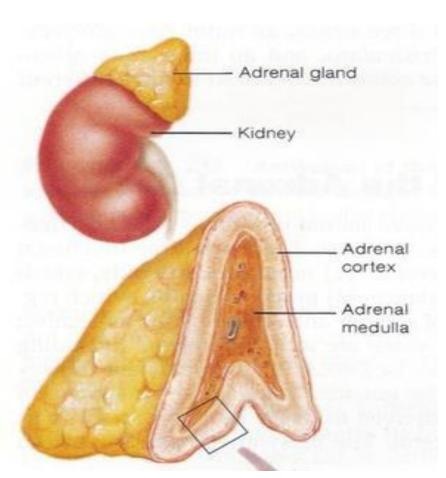

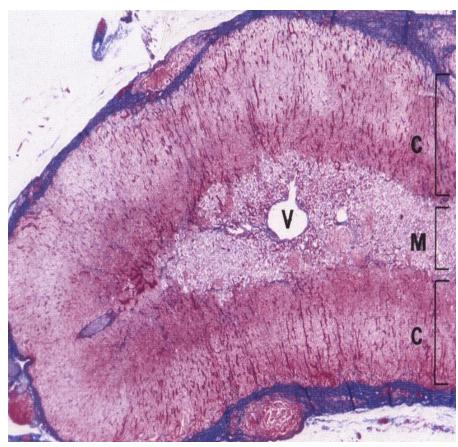

**Stroma**: The gland is surrounded by a **thick** connective tissue capsule.

- Vessels and nerves reach the medulla by way of connective tissue **trabeculae** which extend from the capsule towards the medulla.

Parenchyma: consist of

under cortex (the main part)

☐ inner **medulla 10%** 

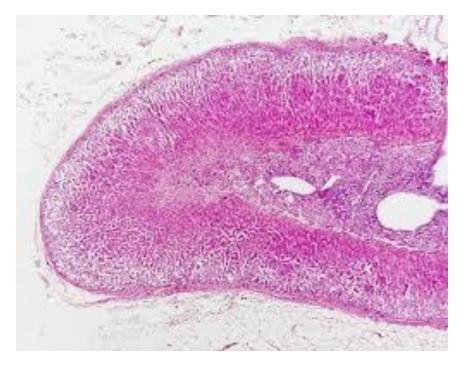

	Cortex	Medulla
Colour	Yellow	Reddish-brown
Position	Peripheral	Central
Origin	Coelomic mesoderm (mesodermal)	Neural crest (ectodermal)

## **Zones of the cortex**

- 1. zona glomerulosa (15%) small rounded cells groups (clusters) or curved columns. The smallest cells, their nuclei are dark and round, and the cytoplasm is light basophilic// not influenced by ACTH// mineralocorticoid
- **2- zona fasciculata** (65%) consists of radially arranged cell cords separated by fenestrated sinusoid capillaries. The nucleus is light and typically located centrally. The cytoplasm is also light and often has a characteristic foamy or spongy appearance
- (lipid droplets) spongiocytes// glucocorticoids
- 3- zona reticularis (7%).
- Outer cells: like zona fasciculata but with fewer lipid droplets
- ☐ Inner cells: two types:
- ➤ Dark cells: pyknotic nuclei, excess lipofucsin pigment suggesting cellular degeneration.
- Light cells: pale with pale staining nuclei

## **Zones of the cortex**

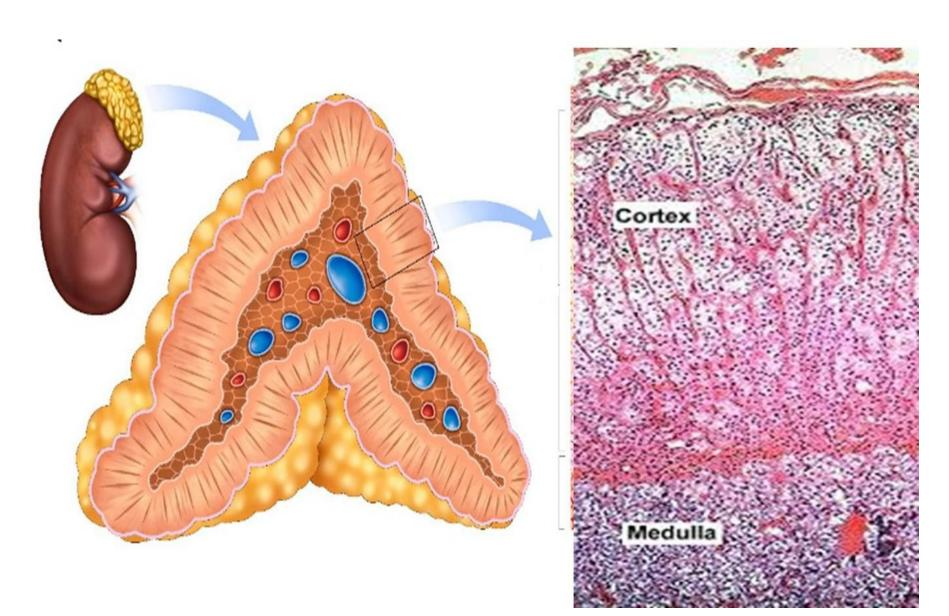

## **Zones of the cortex**

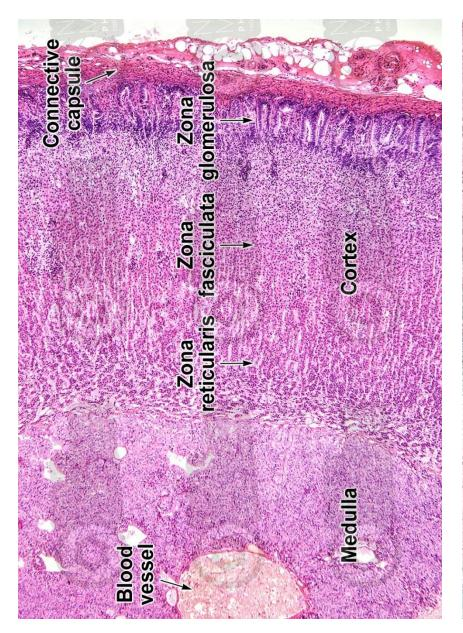

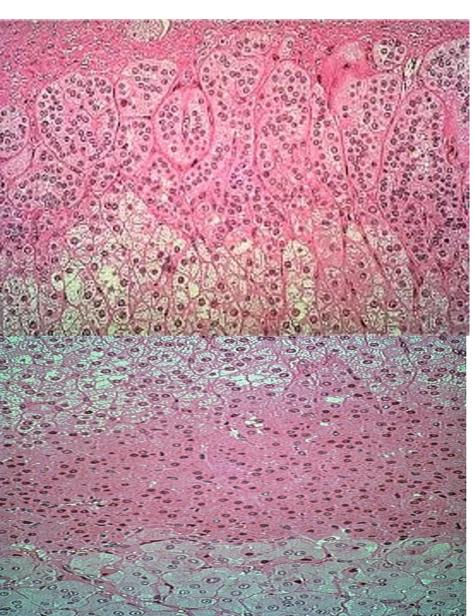

# Cells in adrenal cortex are steroid secreting cells

- > Extensive smooth ER
- > Mitochondria with
- tubular cristae
- Golgi apparatus
- > Lipid droplets
- Spongiocytes in zona fasiculata (highly vacuolated cells due to lipid droplets)

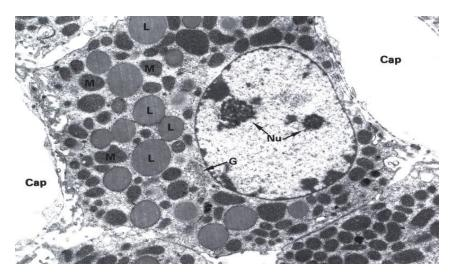

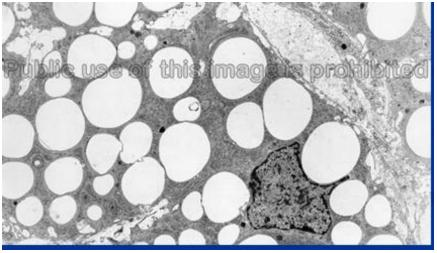

Cortex	Z. Glomerulosa	Z. Fasciculata = Spongiocytes	Z. Reticularis
% of volume	15%	65%	7%
Shape of cells Arrangement	Columnar or pyramidal cells Closely packed rounded or arched clusters	Polyhedral  Cords 1 or 2 cell thick	Polyhedral  Anastmosing Irregular cords
Cytoplasm (Acidophilic)	Slightly vacuolated	Numerous vacuoles (spongiocytes)	Less vacuoles
Lipid droplets	few	numerous	less
Function	Mineralocorticoids Aldosterone	Glucocorticoids = Cortisol	Sex hormones =Androgens

## Adrenal medulla

- Not sharply delimited from the cortex.

#### It includes 3 types of cells:

- 1- Chromaffin cells
- 2- Sympathetic ganglion cells
- 3- Lymphocyte like cells
- Cells are arranged in strands or small clusters with capillaries and venules, weakly basophilic.
- ➤ Chromaffin cells, granules of these cells can be stained with potassium bichromate.
- > Catecholamines adrenaline and noradrenaline
- Chromaffin cells are, like ganglion cells of the PNS, derived from neural crest cells.

connective tissue capsule (Cap)

Outer zona glomerulosa (G) mineralocor-ticoids.

The middle zona fasciculata (F) has linearly arranged cells that secrete glucocorticoids.

The inner zona retuclaris (R) cells form a cell network and secrete weak androgens.

inner medulla (M).

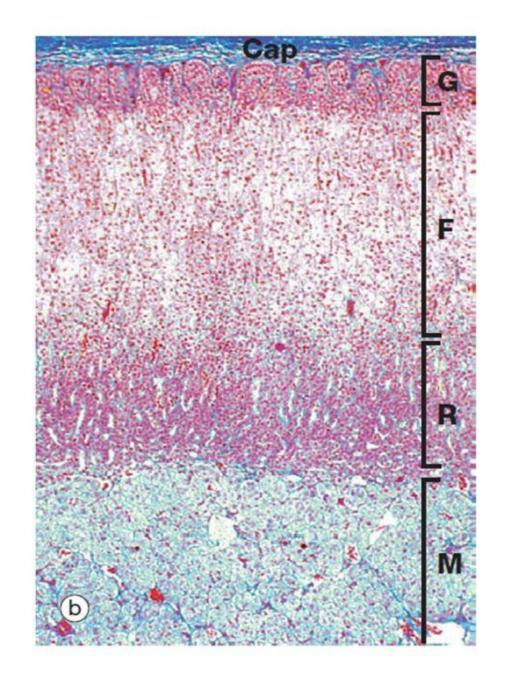

# Chromaffin cells epinephrine cells & nor epinephrine cells

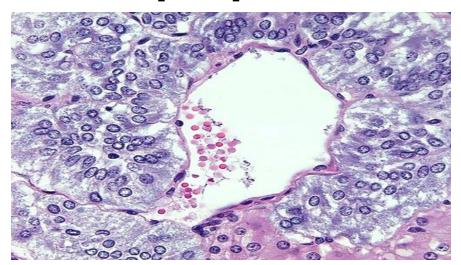

LM: large ovoid cells large spherical nuclei

- pale basophilic cytoplasm
- arranged in rounded groups or short cords intimately related to BVs

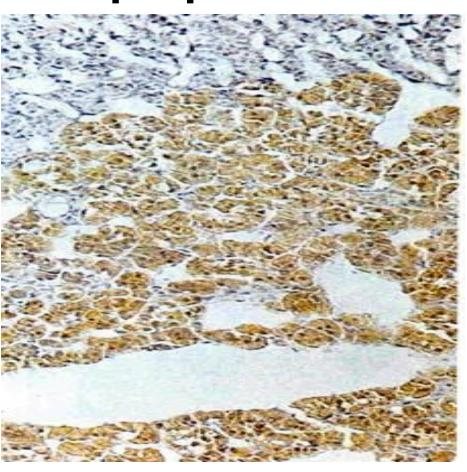

## **Chromaffin reaction**

# Granules of epinephrine & norepinephrine

Granules in:	Epinephrine-secreting cells	Norepinephrine- secreting cells
Size	Small	larger
Contents	Fill the granule	Do not
	protein synthesizing cells: rER mitochondria prominent Golgi membrane-limited electron- dense granules of either epinephrine or norepinephrine	0

## **Function of adrenal medulla**

- □ epinephrine and norepinephrine
   → vasoconstriction,
   hypertension, ↑ heart rate &
   metabolic rate
- ☐ Clinical hints of medulla
- Pheochromocytoma(tumour of chromaffin cells)
- ➤ → paroxysmal elevation of BP



# **Blood supply of adrenal gland**

- The adrenal glands are supplied by several arteries, these arteries can be divided into:
- Cortical arteries, arteries that irrigate the capsule; branching into capillaries that irrigate the gland cells of the cortex and that eventually reach the medullary capillaries;
- \* medullary arteries, which pass through the cortex and form an extensive capillary network in the medulla.
- The cells of the medulla are, thus, bathed with both arterial blood from the medullary arteries and venous blood originating from the capillaries of the cortex.
- Capillaries of the medulla, together with capillaries that supply the cortex, form the medullary veins, which join to constitute the adrenal or suprarenal vein

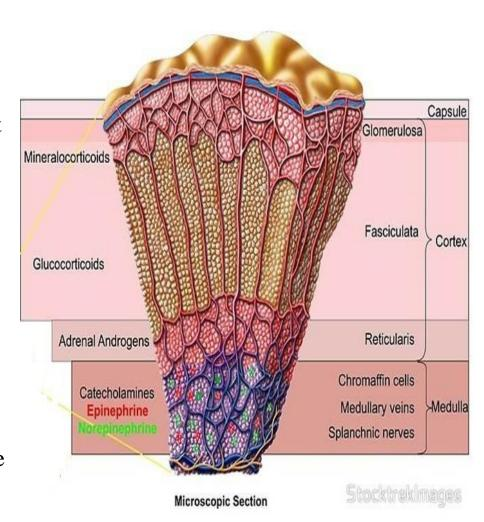

#### **Control of the Adrenal Cortex**

- ☐ The secretion of glucocorticoids is controlled initially through the release of corticotropin-releasing hormone in the median eminence, followed by secretion of adrenocorticotropic hormone (ACTH, corticotropin) by the pars distalis of the hypophysis
- ☐ Free glucocorticoids may then inhibit ACTH secretion. The degree of pituitary inhibition is proportionate to the concentration of circulating glucocorticoids; inhibition is exerted at both the pituitary and hypothalamic levels
- Aldosterone secretion is controlled primarily by renin-angiotensin and secondarily by ACTH.

#### ■ MEDICAL APPLICATION

- Because of the feedback mechanism of adrenal cortex control, patients who are treated with corticoids for long periods should never stop taking these hormones suddenly:
- secretion of ACTH in these patients is inhibited, and thus the cortex will not be induced to produce corticoids, causing a severe misbalance in the levels of sodium and potassium.

#### **Control of adrenal Medulla**

- ➤ The adrenal medullary cells are innervated by cholinergic endings of preganglionic sympathetic neurons.
- Epinephrine and norepinephrine are secreted in large quantities in response to intense emotional reactions, such as fright, that are part of an alarm reaction

(the fight-or-flight response).

- Secretion of these substances is mediated by the preganglionic fibers that innervate medullary cells.
- ➤ Glucocorticoids produced in the cortex, which reach the medulla through capillaries that bathe cells of the cortex, constitute another mechanism of control.

## **PANCREAS**

- exocrine and endocrine gland.
- The exocrine part produces about 1.5L of pancreatic juice every day.
- The endocrine part consists of the cells of the **islands of Langerhans**.
- The pancreas has **thin** capsule
- cellular composition of the islands
- - 70% beta-cells, insulin. Insulin stimulates
- - 20% alpha-cells, glucagon.
- - 5- 10 % delta-cells which secrete somatostatin

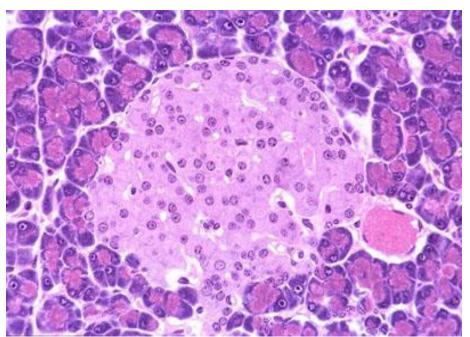

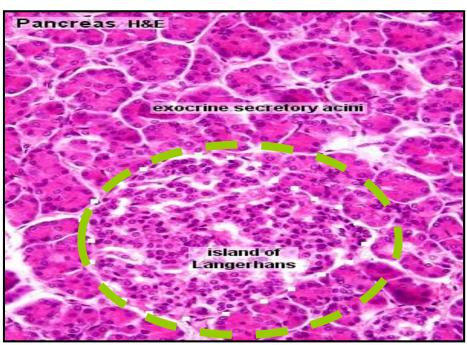

# Diffuse neuroendocrine system

- Apudocytes or APUD cells
- Classification according to staining activity
- 1. Argentaffin cells: ppt silver in absence of reducing agent
- 2. Argyrophilic cells: ppt silver in presence of reducing agent
- 3. Chromaffin like cells: bind K dichromate

## Mode of action

- 1. Endocrine  $\rightarrow$  target organ
- 2. Paracrine  $\rightarrow$  surrounding tissue
- 3. Autocrine  $\rightarrow$  themselves
- 4. Neuroendocrine → neurosecretion

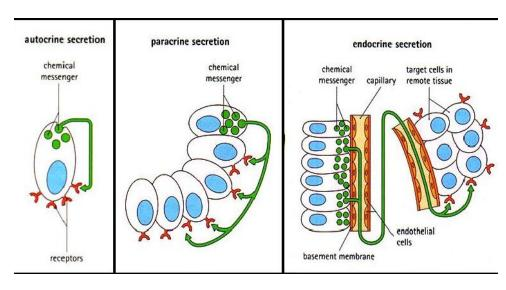

## **Distribution of APUD cells**

Neuroepithelial bodies

among tracheobronchial

epithelium.

#### 3. Other sites

- ➤ Myocardium: → cardiodilatins and atrial naturetic polypeptides
- ➤ **Hypothalamus:** supraoptic and paraventricular nuclei → oxytocin and vasopressin
- **Endocrine system:**

pinealocytes, parafollicular cells, chief cells, cells of islets of Langerhans and some adenohypophyseal and adrenal medullary chromaffin cells

# Microscopic features

## Two types:

- 1. Open type
- 2. Closed type
- Electrolucent cytoplasm
- Few small secretory granules at the base or vascular pole
- Small infranuclear Golgi
- Sparse rER

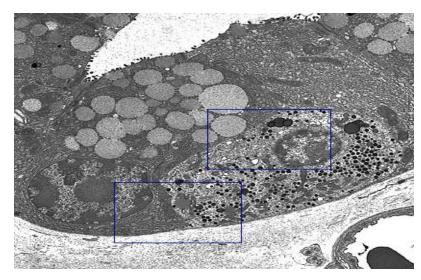

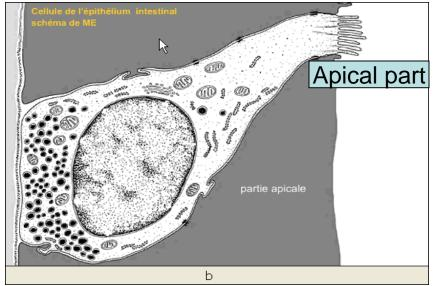

APUD of small intestine

## **Entero-endocrine cells**



