ORAL CAVITY & PALATE



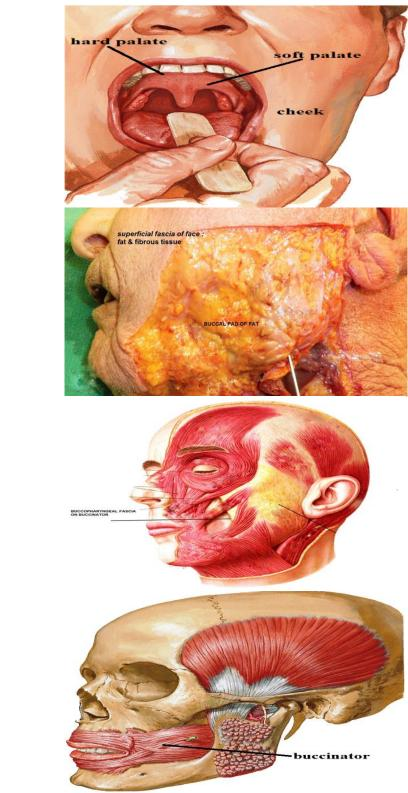

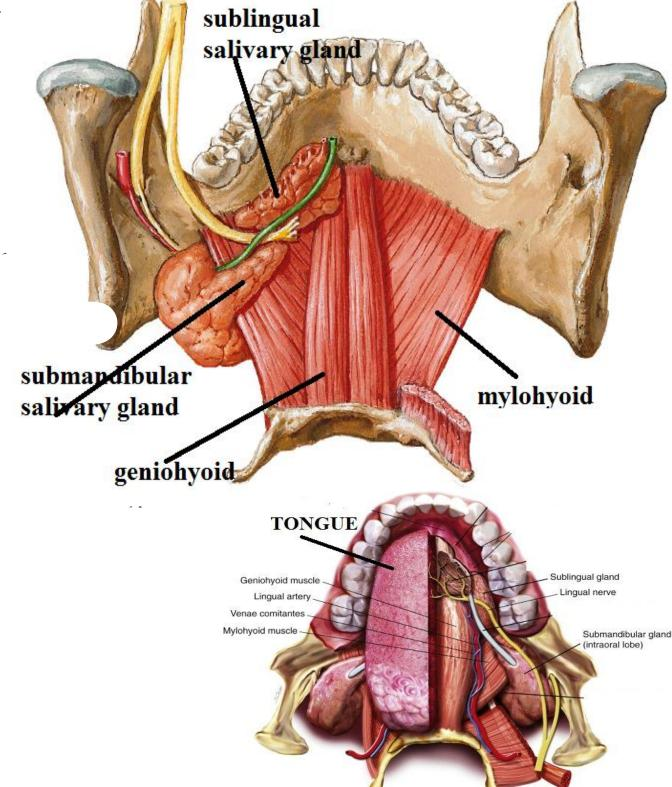

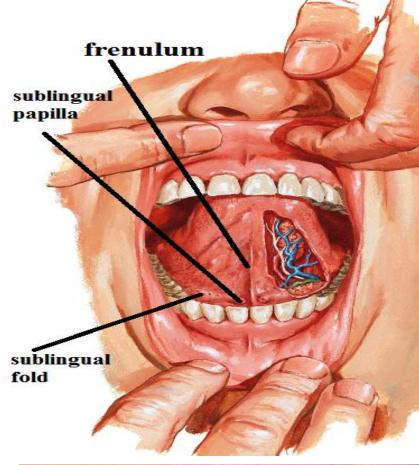

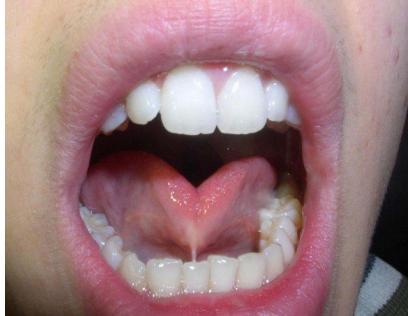

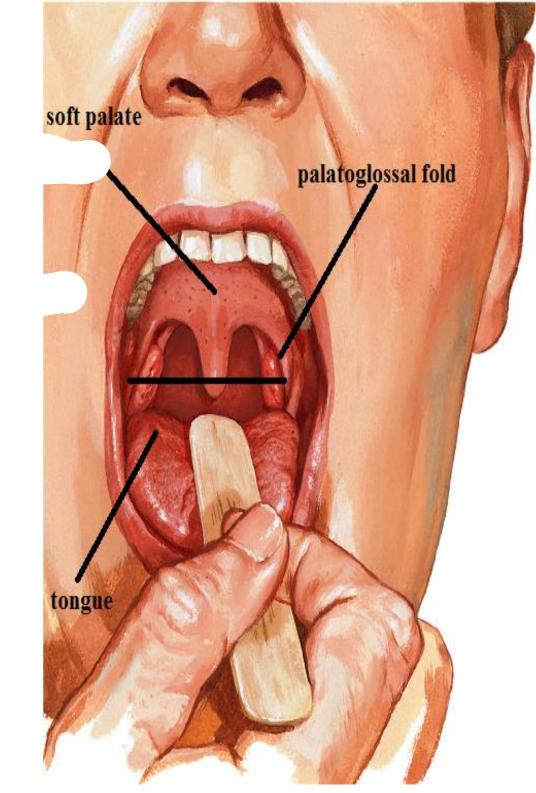

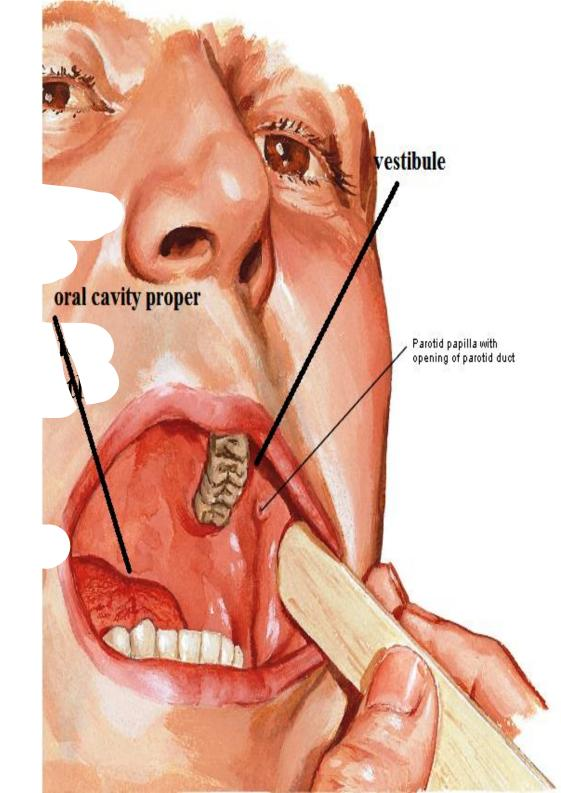

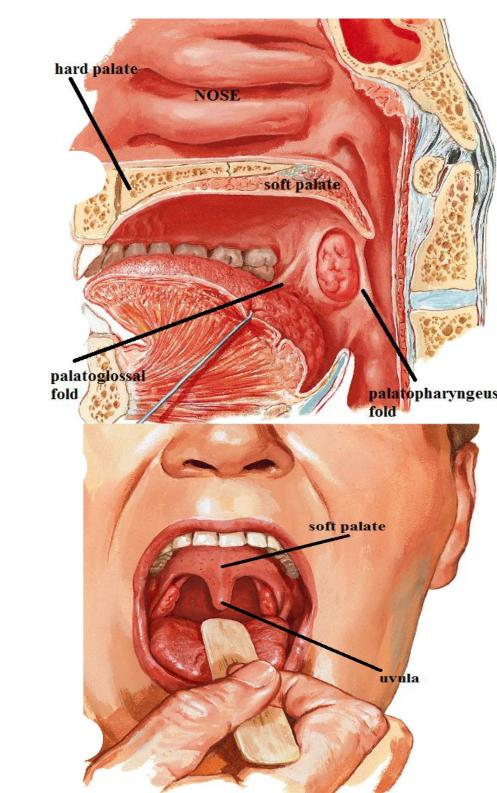

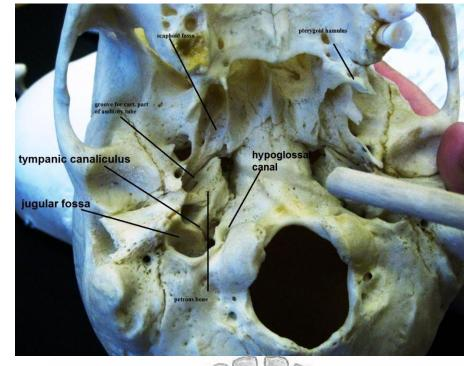

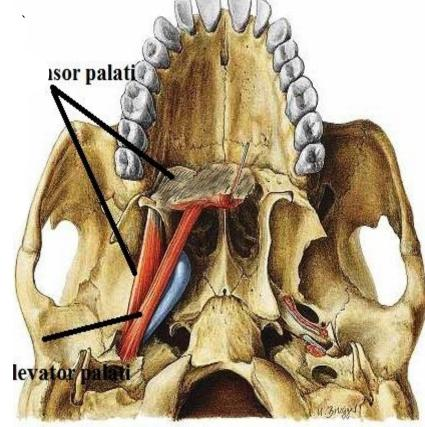

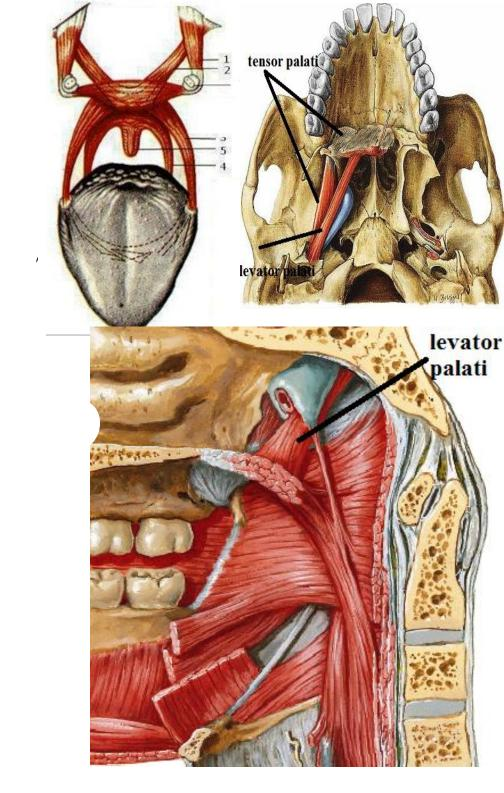

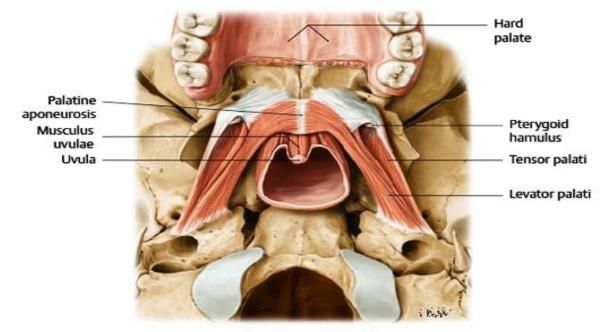

Inferior View of Hard and Soft Palate

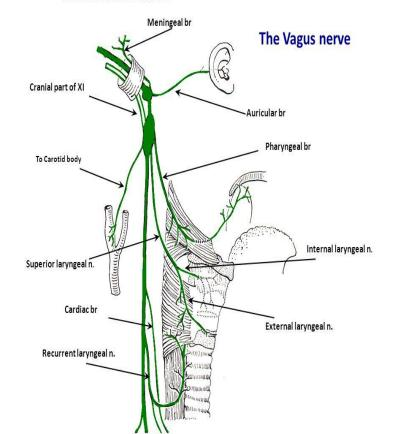

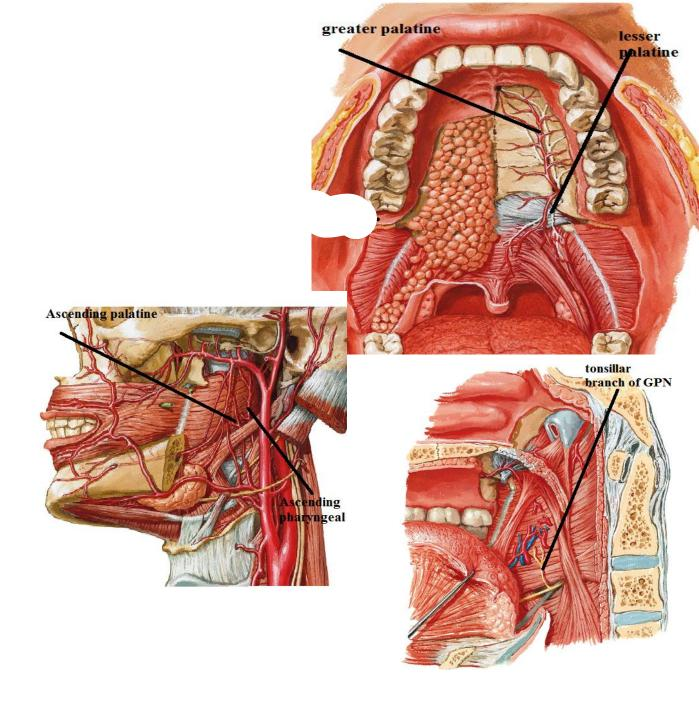

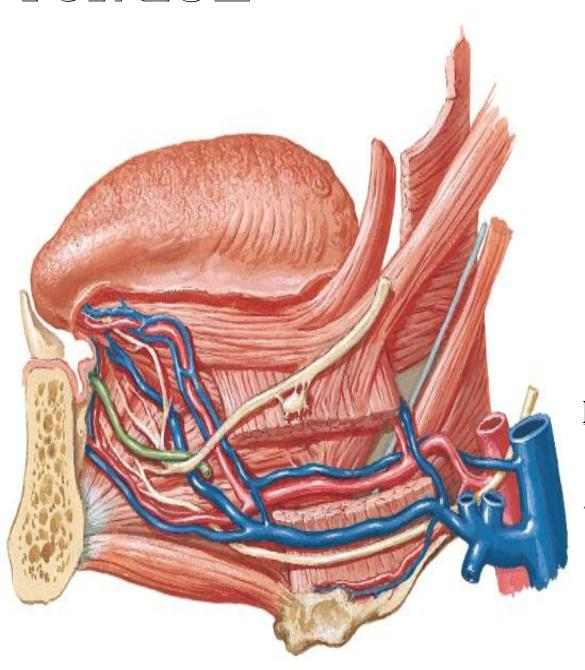

BY
DR ABULMAATY MOHAMED
ASSISTANT PROFESSOR
ANATOMY & EMBRYOLOGY
MUTAH UNIVERSITY

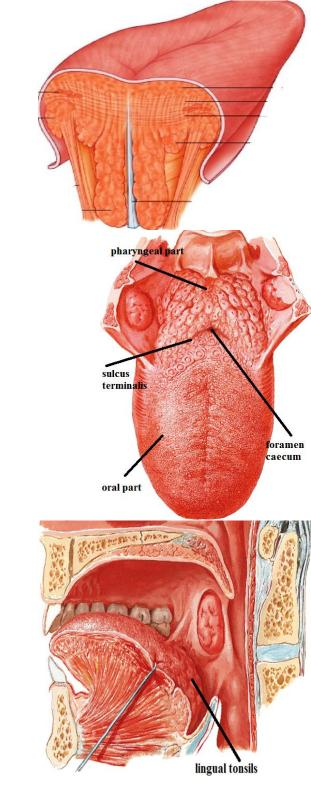

TONGUE Parts

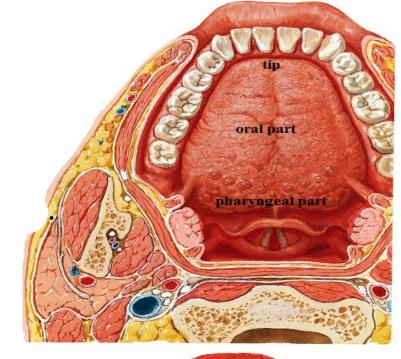

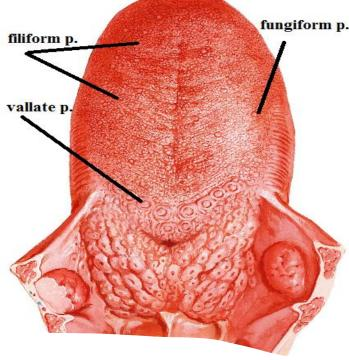

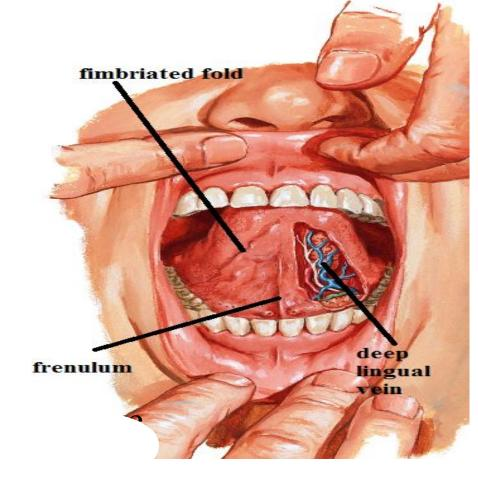

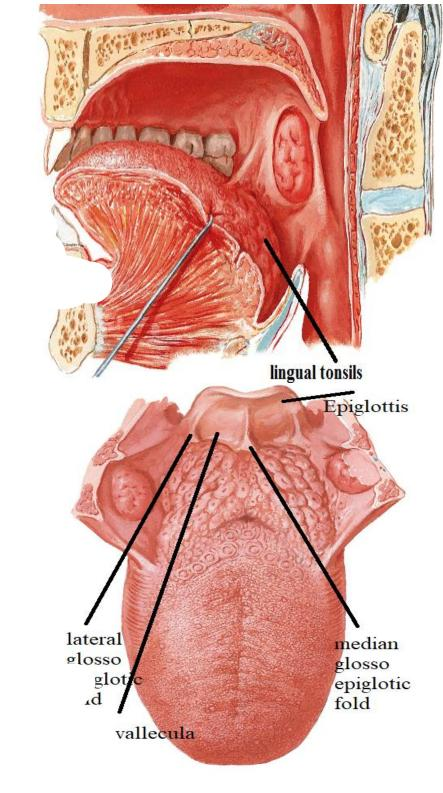

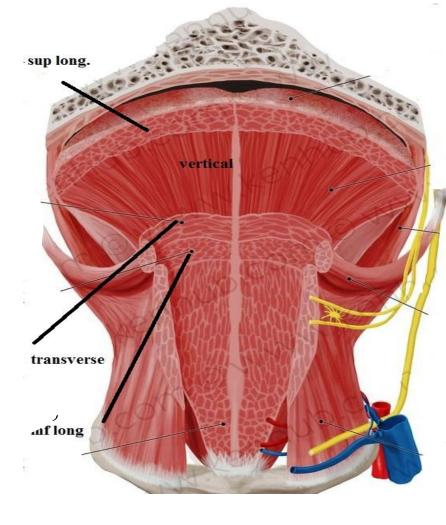

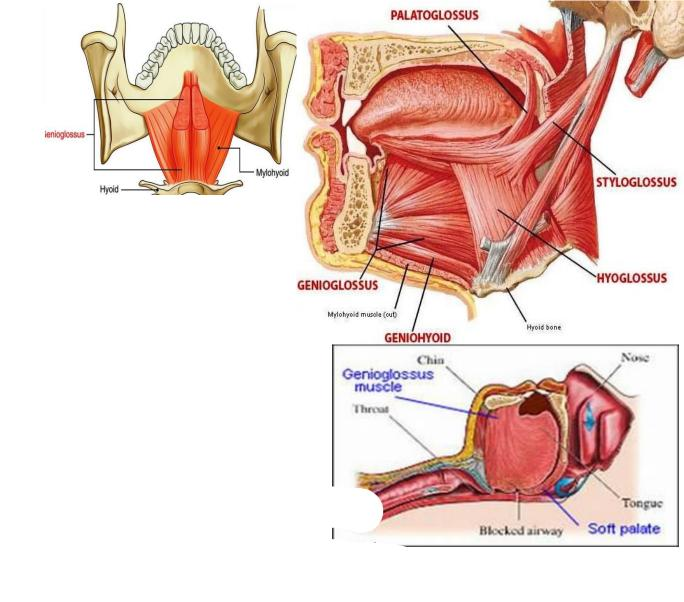

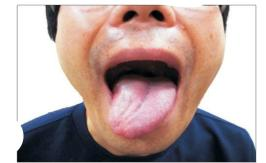

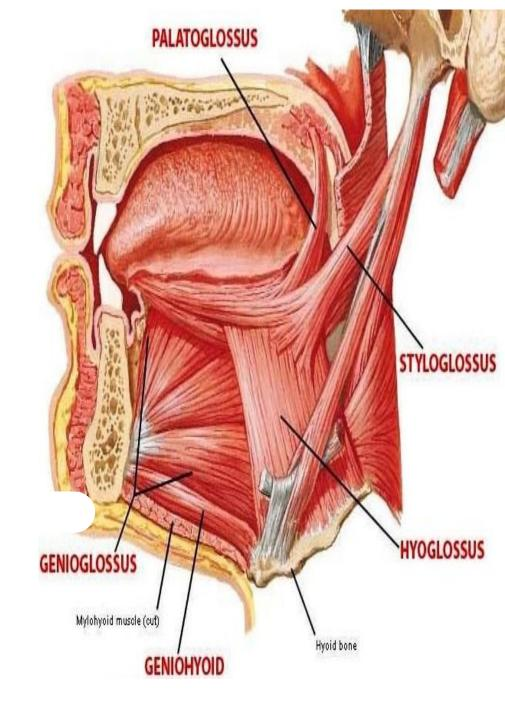

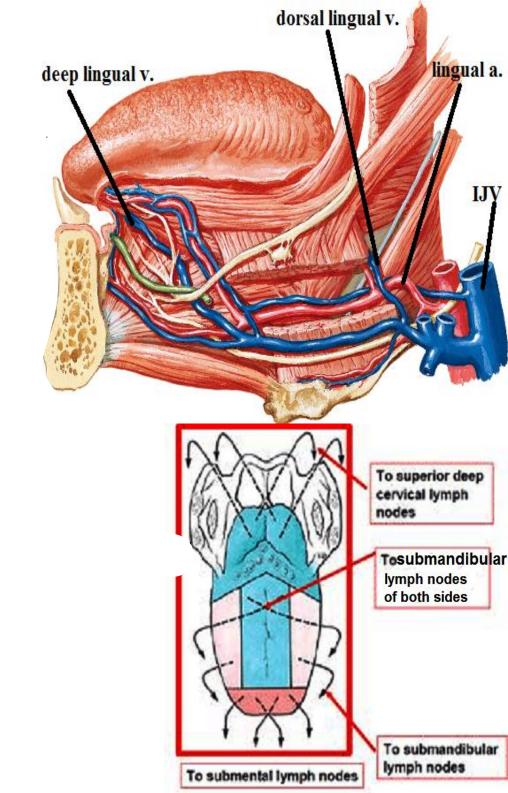

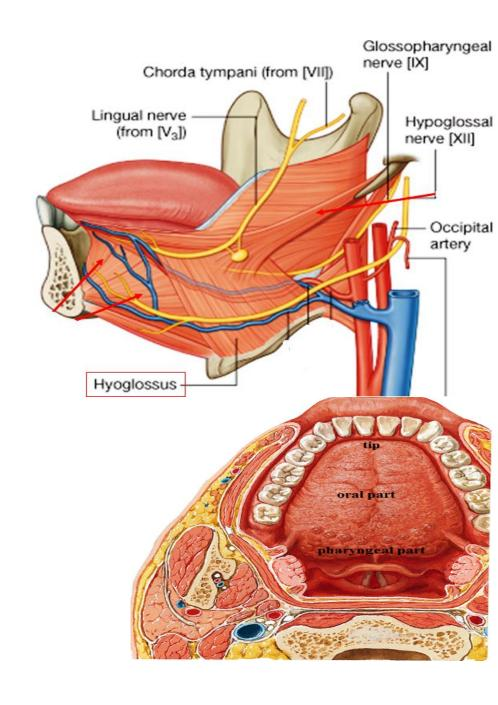

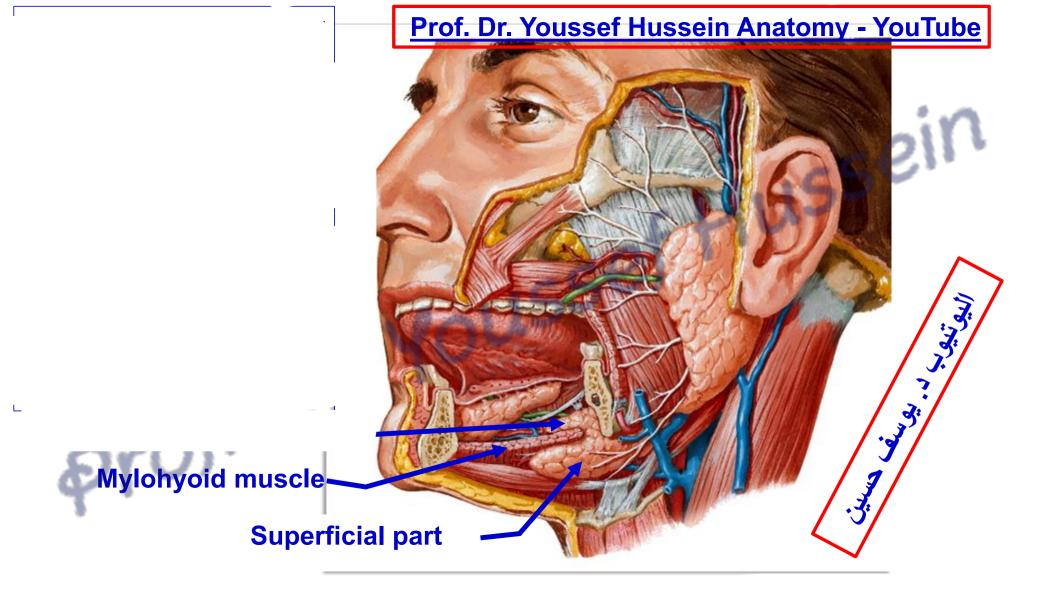

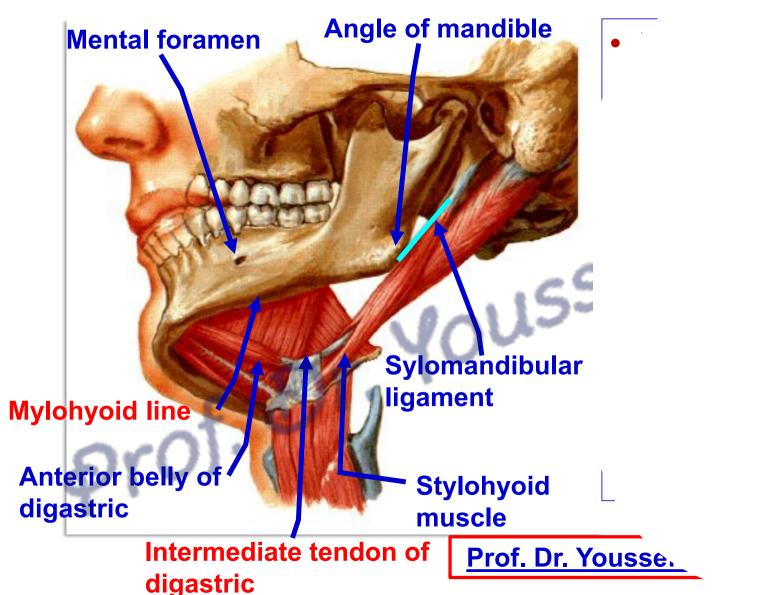

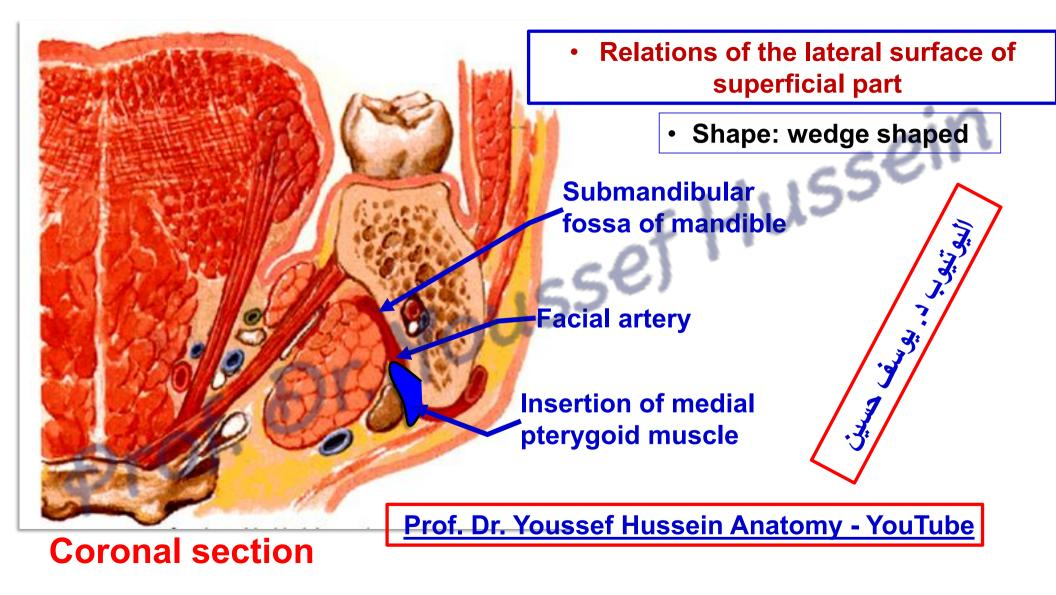

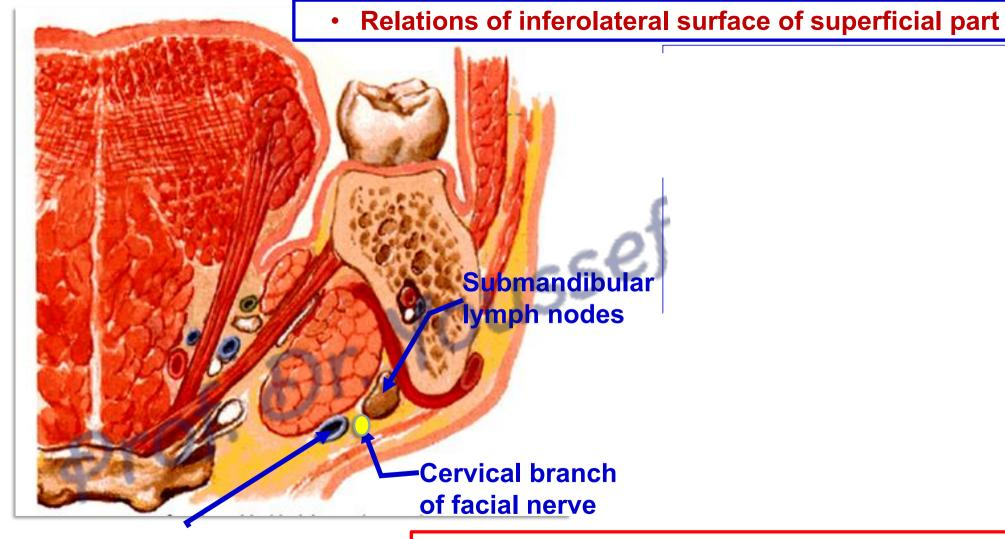

Facial vein

Prof. Dr. Youssef Hussein Anatomy - YouTube

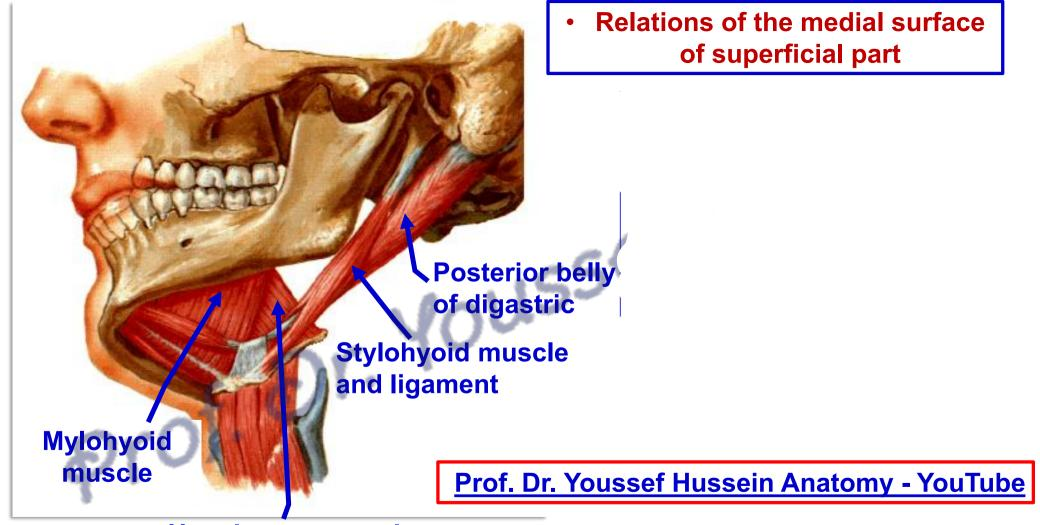

Hyoglossus muscle

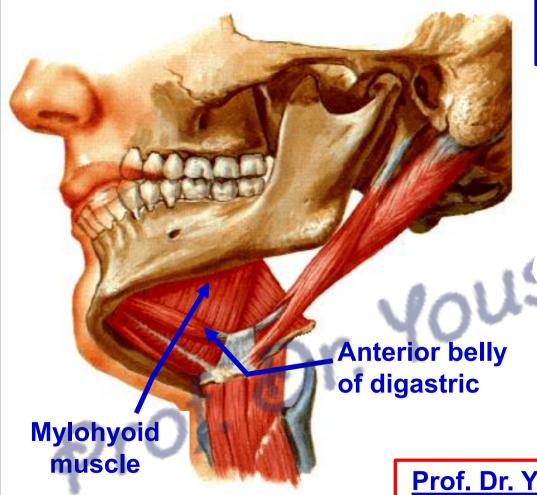

Relations of the medial surface of superficial part

Prof. Dr. Youssef Hussein Anatomy - YouTube

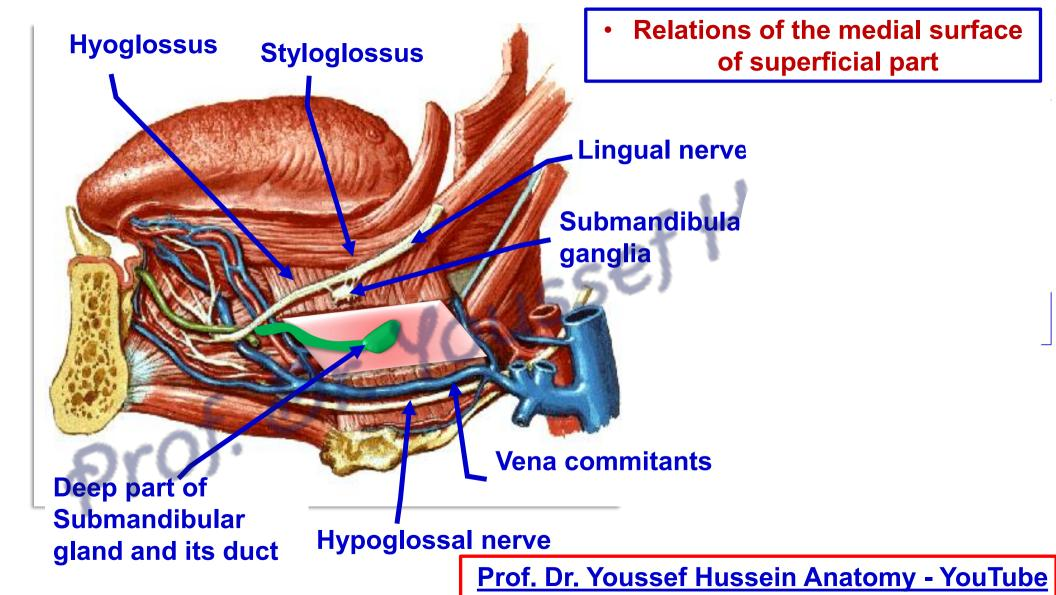

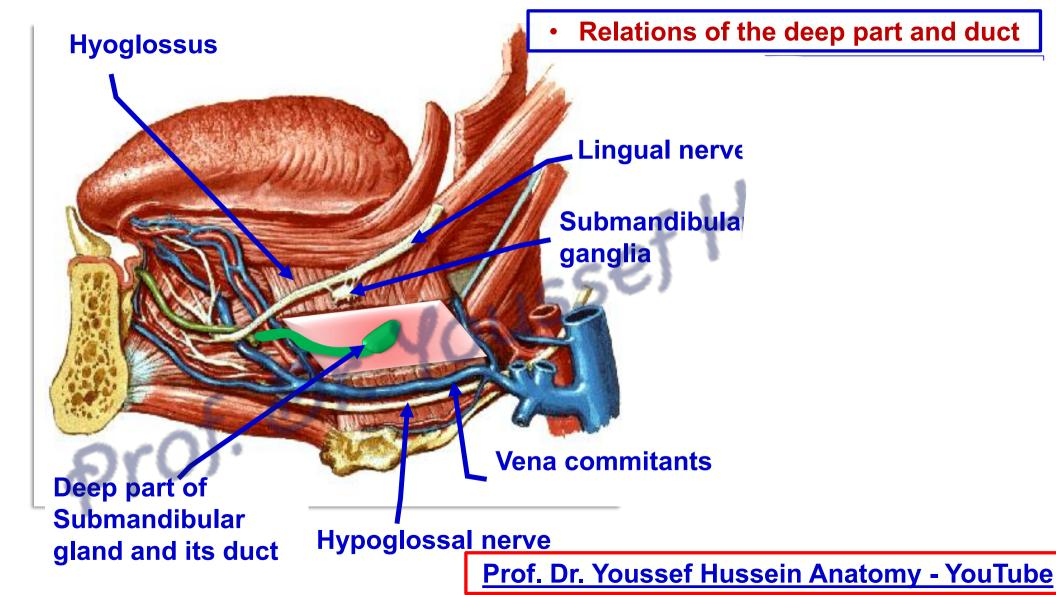

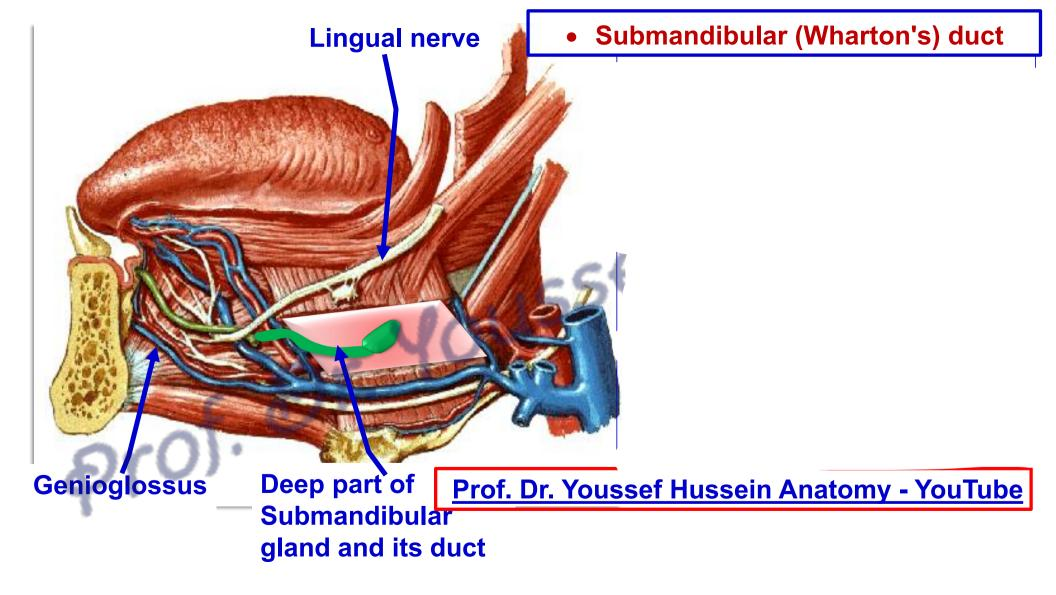

https://www.youtube.com/@ProfDrYoussefHusseinAnatomy/playlists Sublingual gland Prof. Dr. Youssef Hussein Anatomy - YouTube

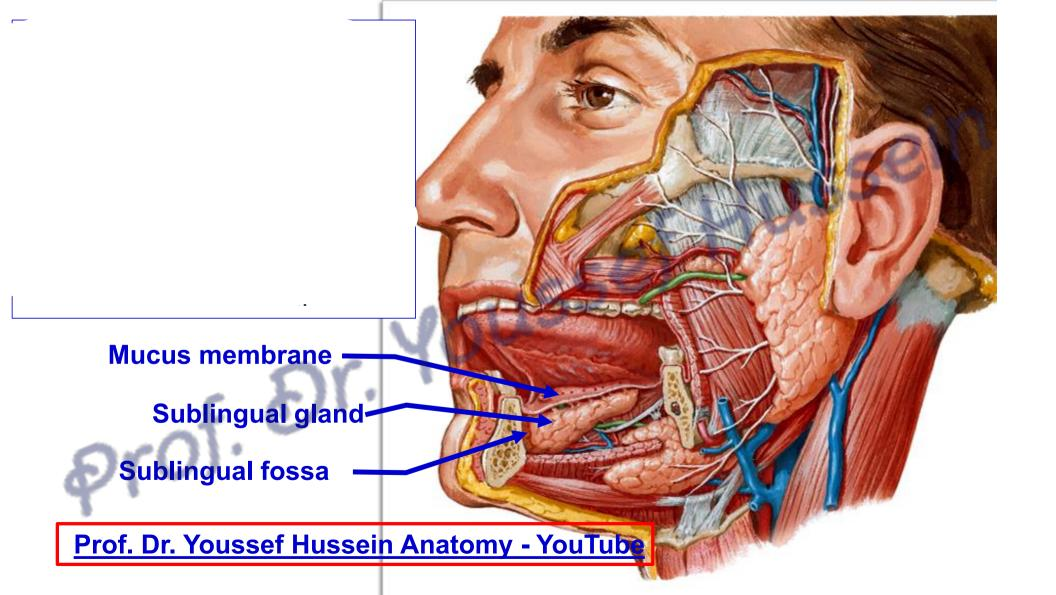

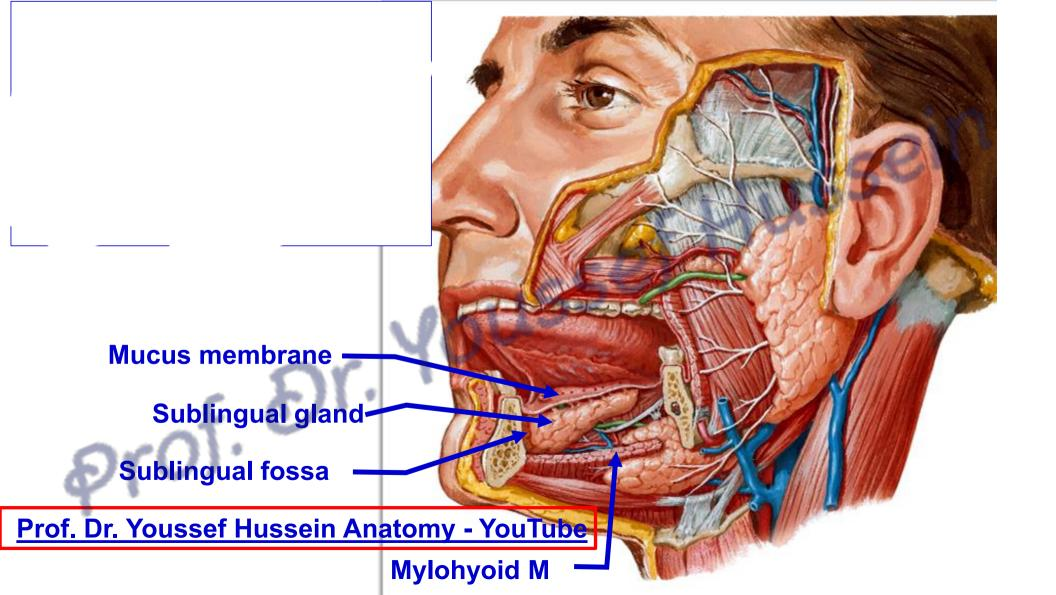

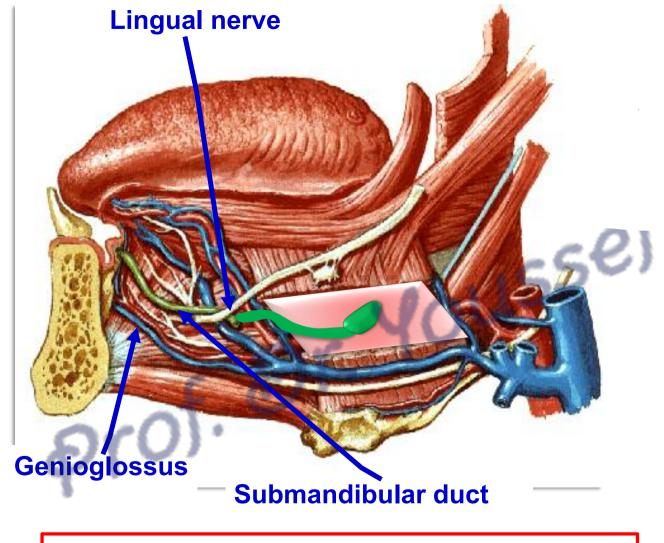



Prof. Dr. Youssef Hussein Anatomy - YouTube

- Relations of sublingual gland
 - Coronal section

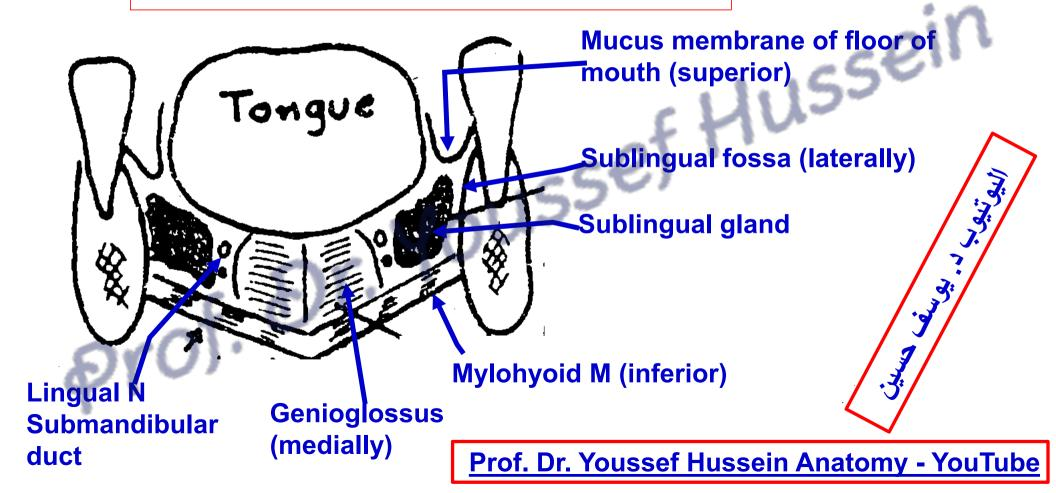

Floor of mouth cavity

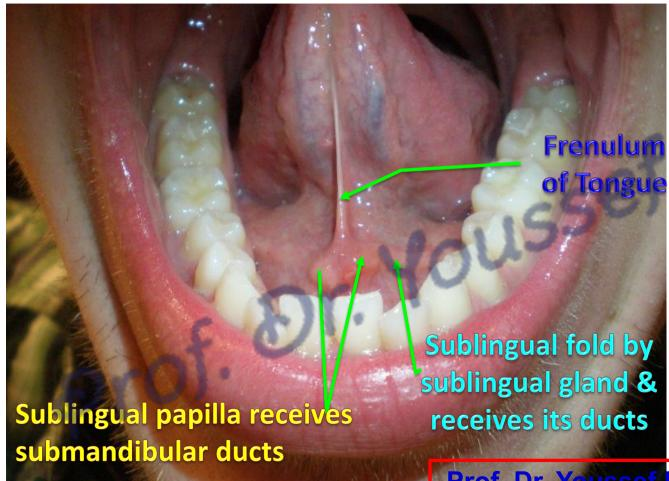

Prof. Dr. Youssef Hussein Anatomy - YouTube

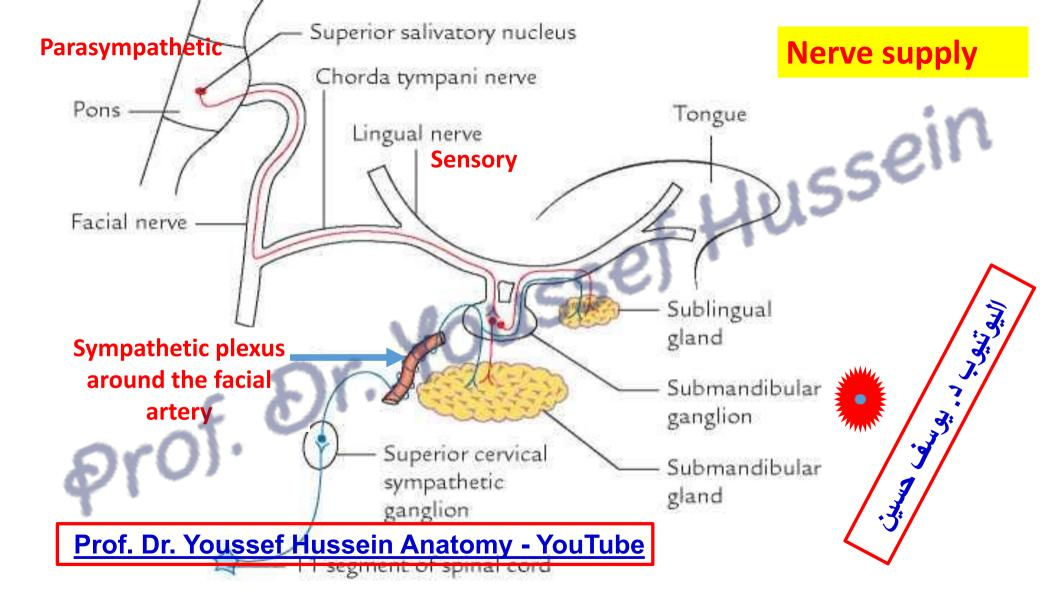

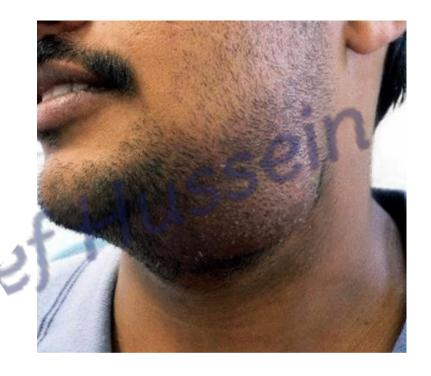

Prof. Dr. Youssef Hussein Anatomy - YouTube

https://www.youtube.com/@ProfDrYoussefHusseinAnatomy/playlists

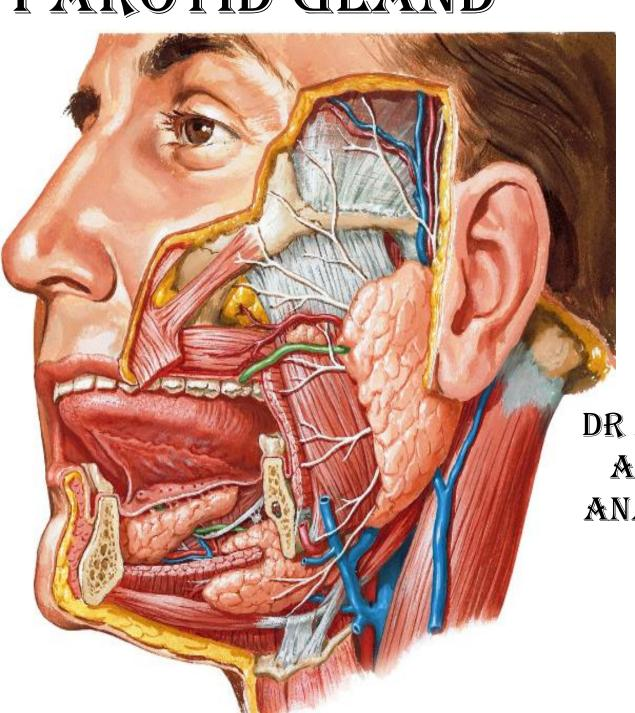

BY

DR ABULMAATY MOHAMED

ASSISTANT PROFESSOR

ANATOMY & EMBRYOLOGY

MUTAH UNIVERSITY

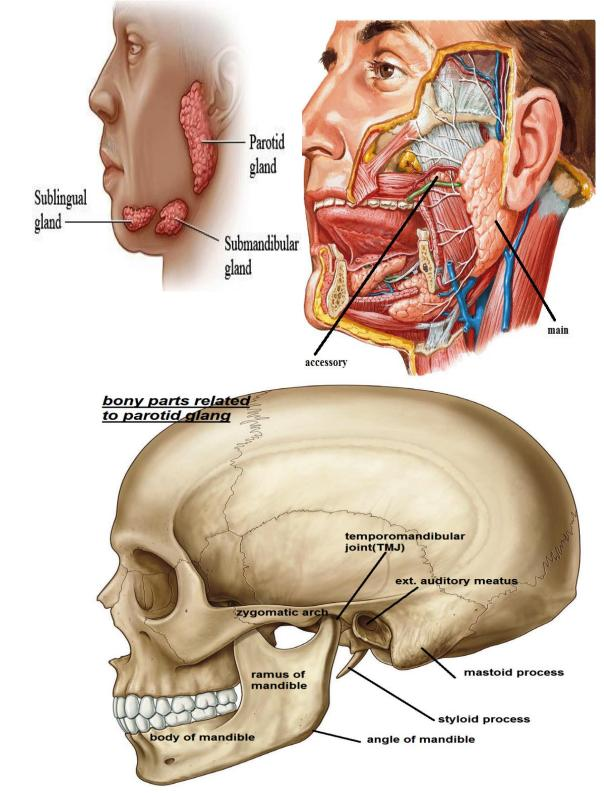



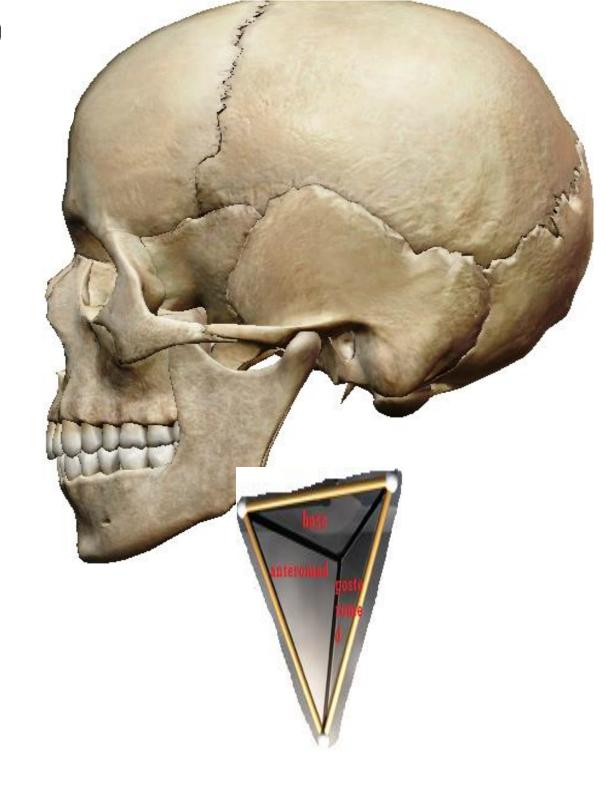

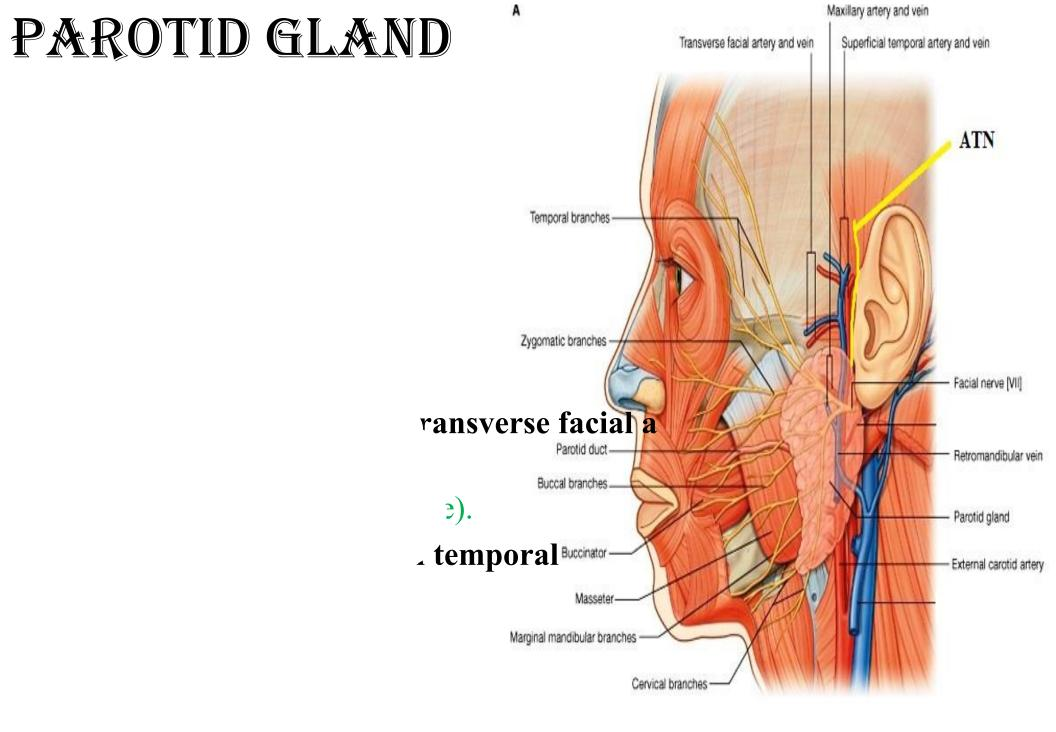

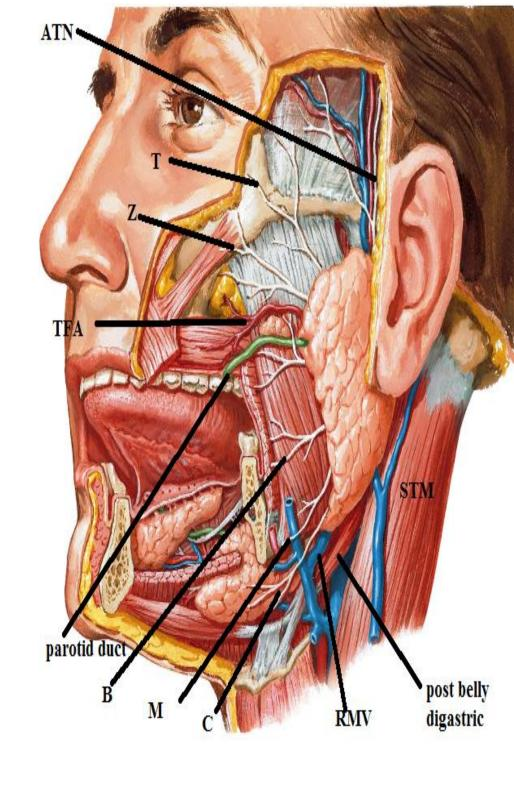

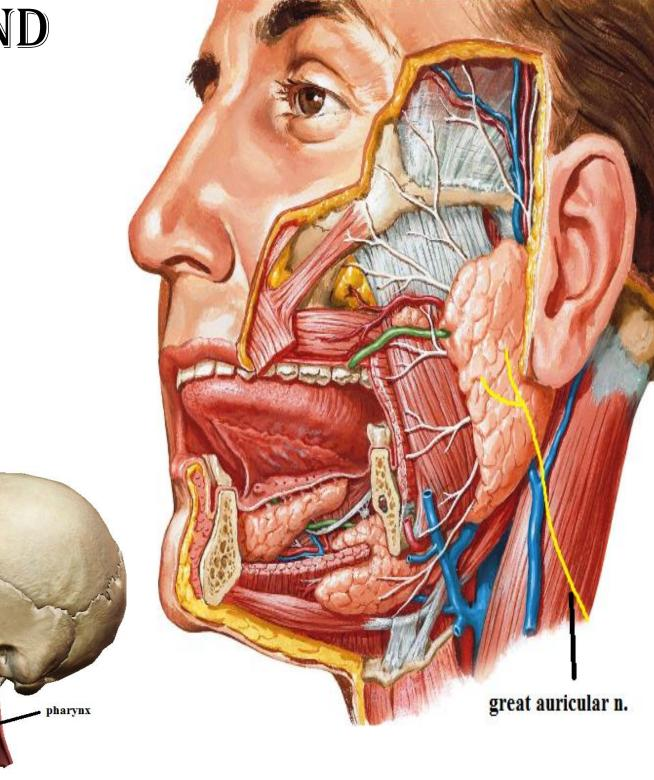

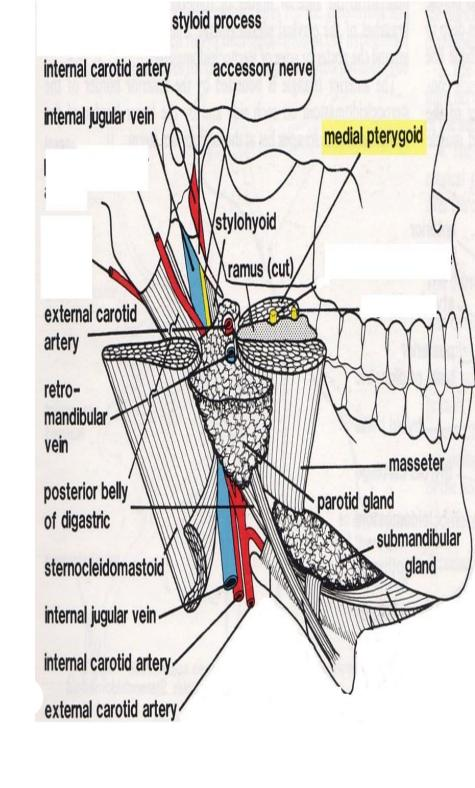

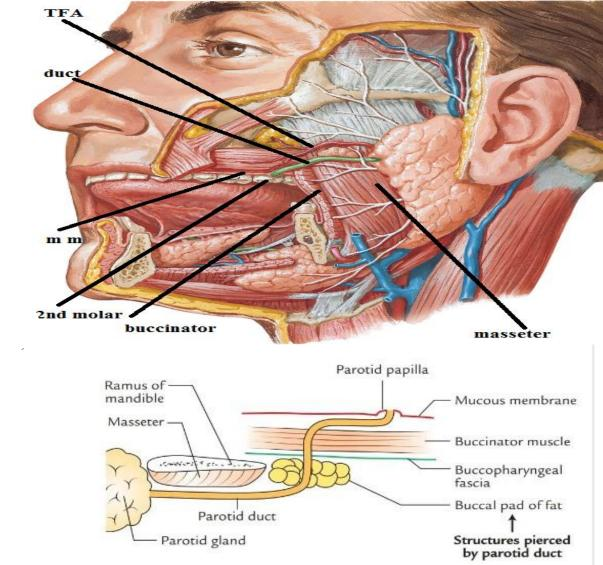

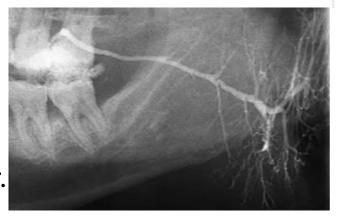

<u>Capsule</u>

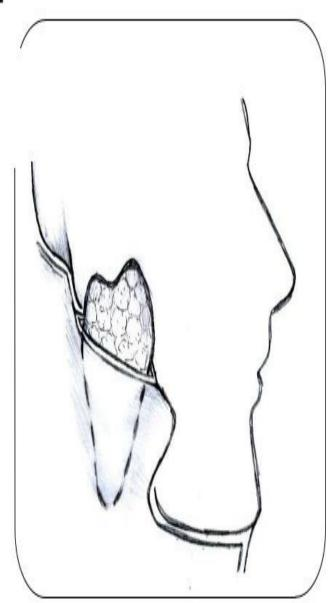

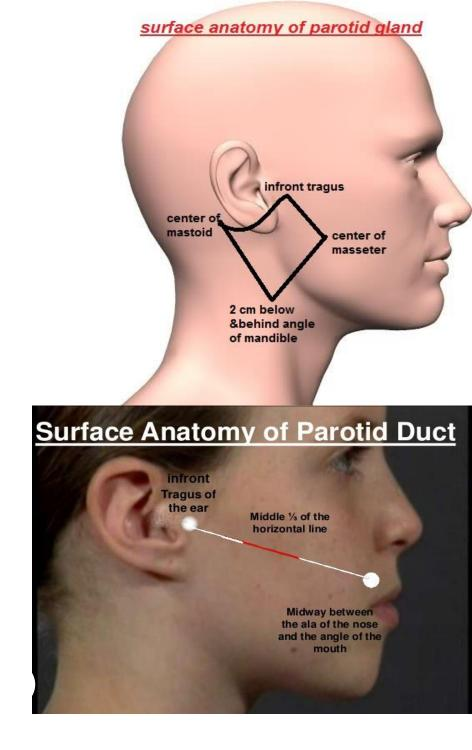

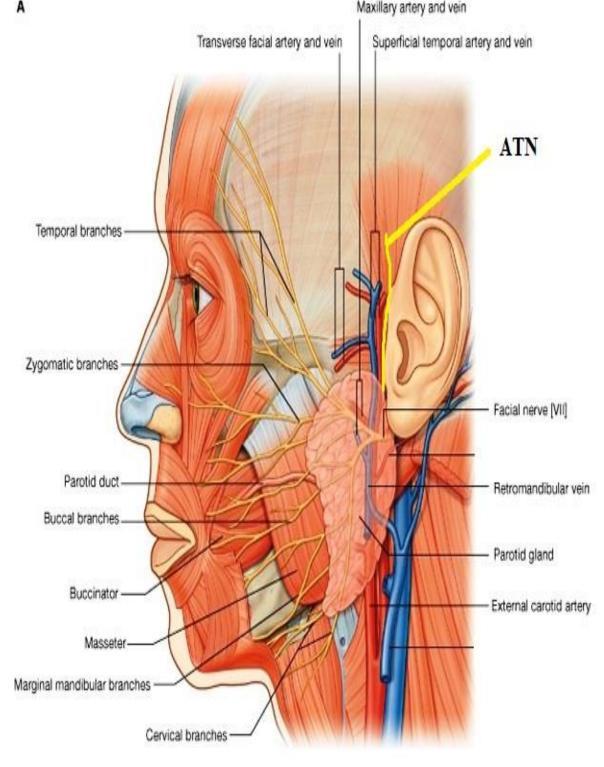

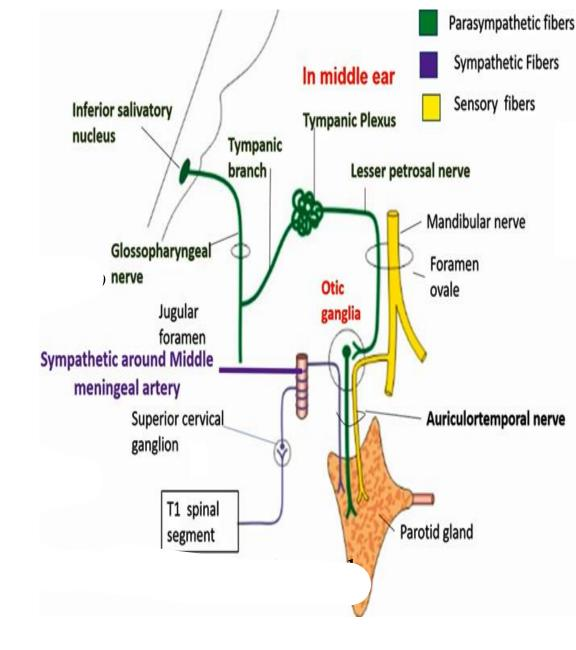

applied anatomy:

Mumps

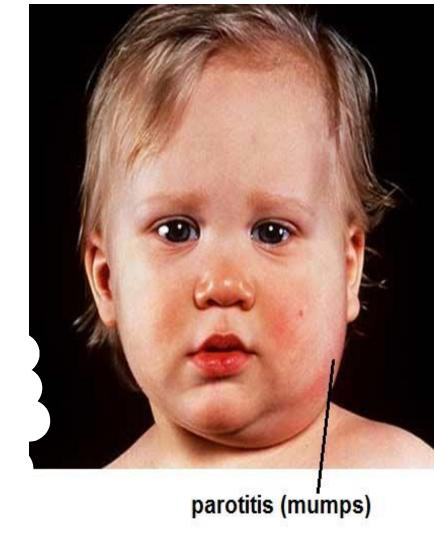



اليوتيوب د. يوسف حسين

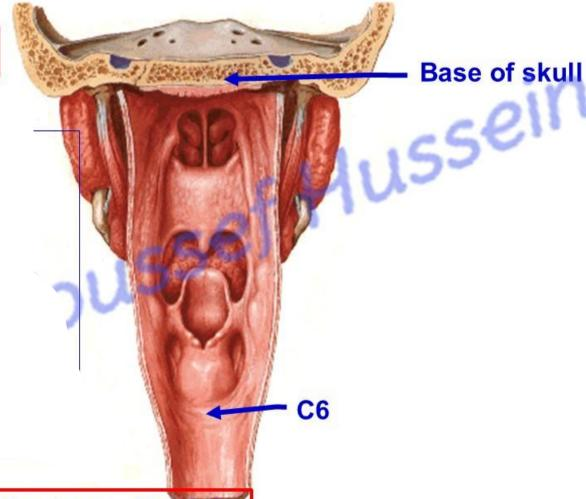

Prof. Dr. Youssef Hussein Anatomy - You Tube

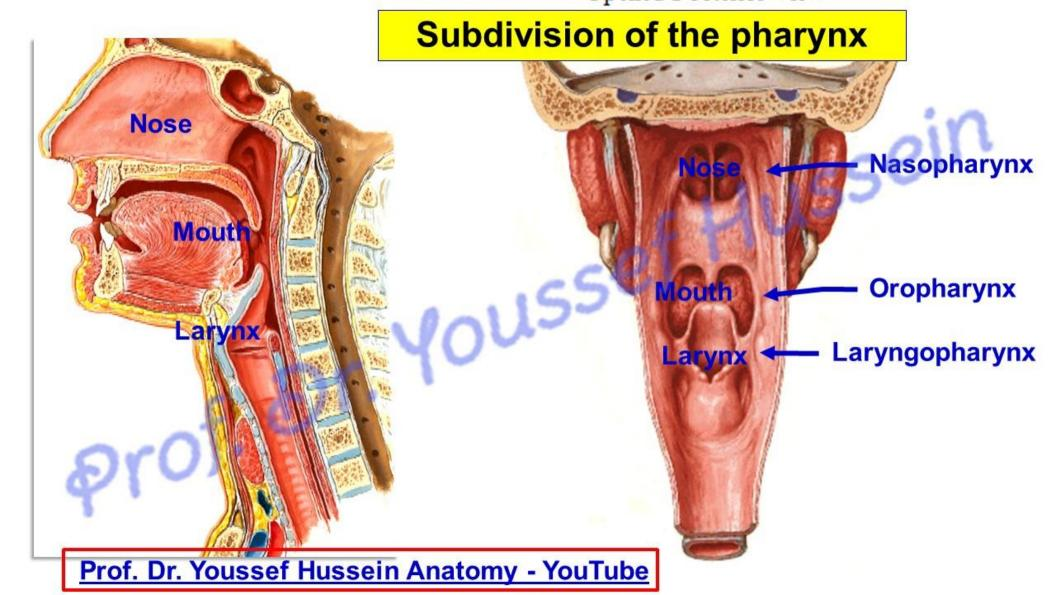

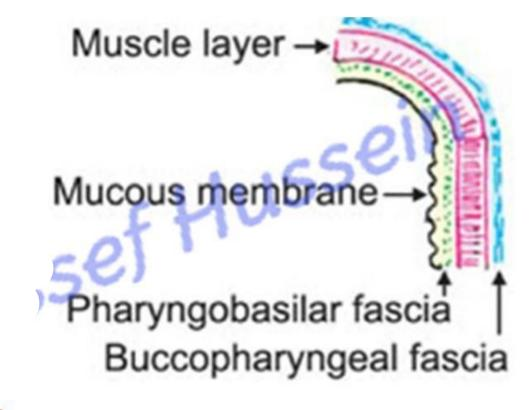



Prof. Dr. Youssef Hussein Anatomy - YouTube

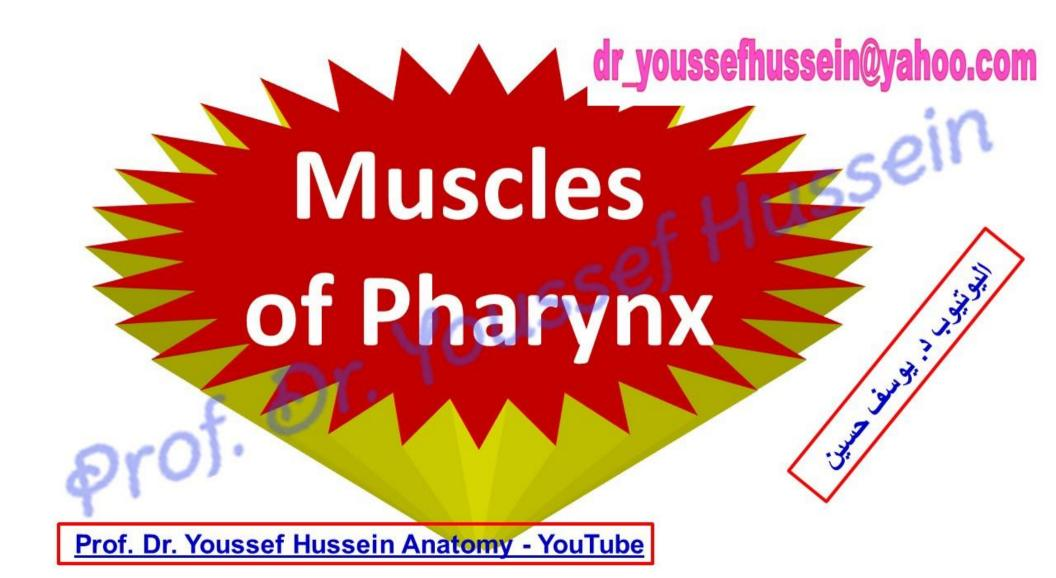

Prof. Dr. Youssef Hussein Anatomy - YouTube Posterior border of Medial pterygoid plate Pharyngeal tubercle **Pterygoid Hamulus** Pterygomandibular Superior constrictor ligament Posterior end of Middle constrictor mylohyoid line **Pharyngeal Raphe** Stylohyoid ligament Lesser horn of hyoid bone Inferior constrictor Greater horn of hyoid bone-Oblique line of thyroid cartilage Side of cricoid cartilage during Actions, peristaltic movement swallowing.

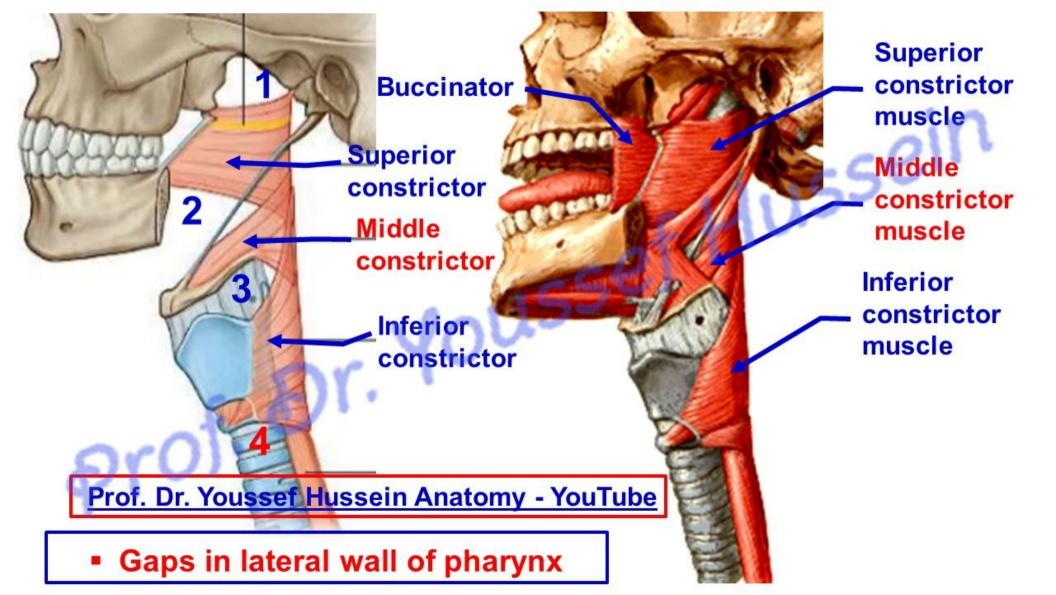

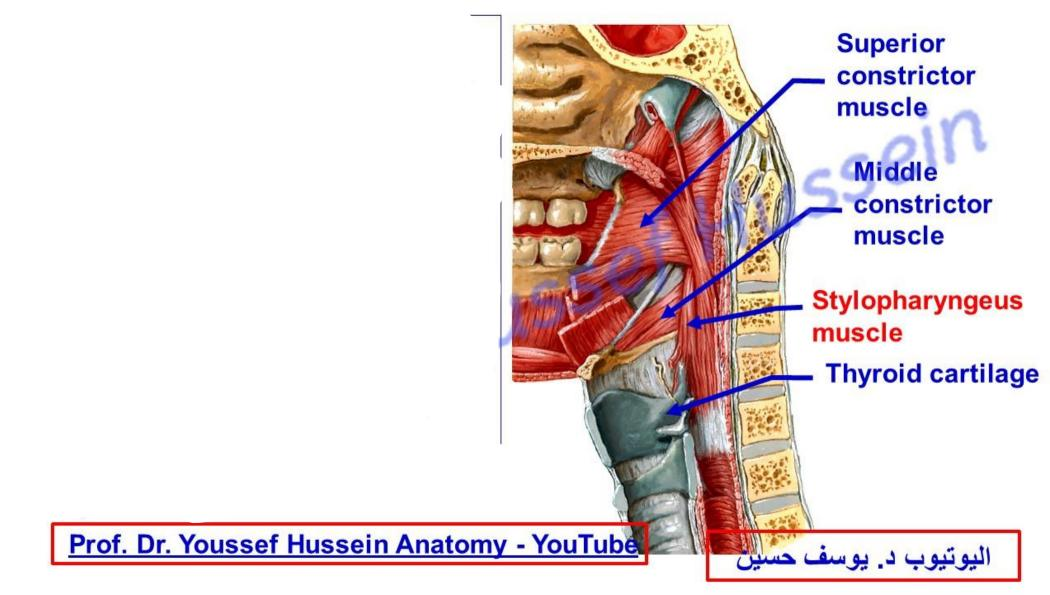

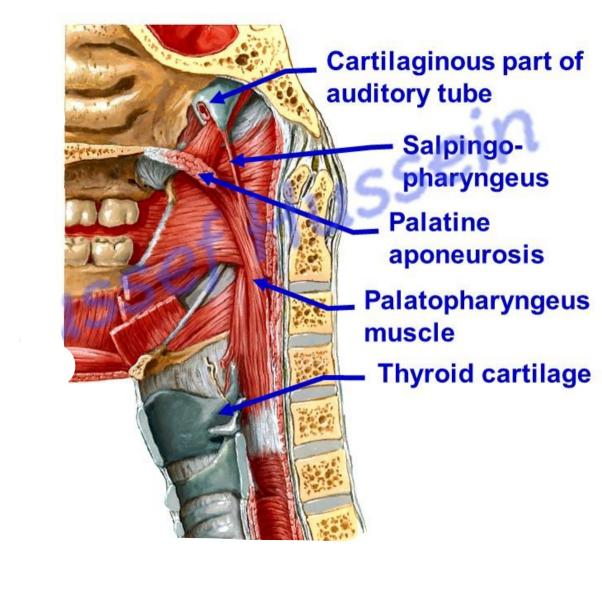



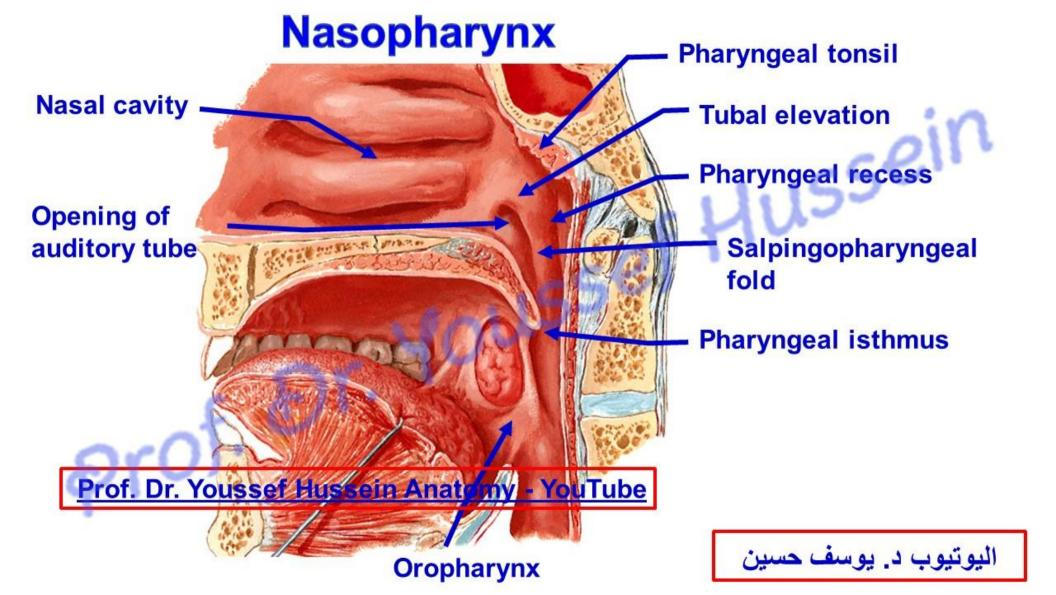

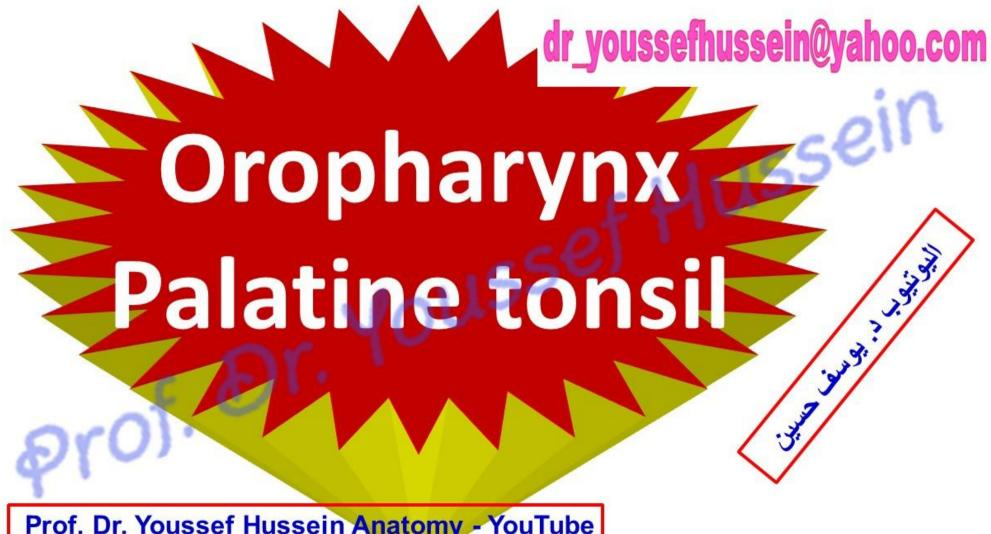

Prof. Dr. Youssef Hussein Anatomy - YouTube

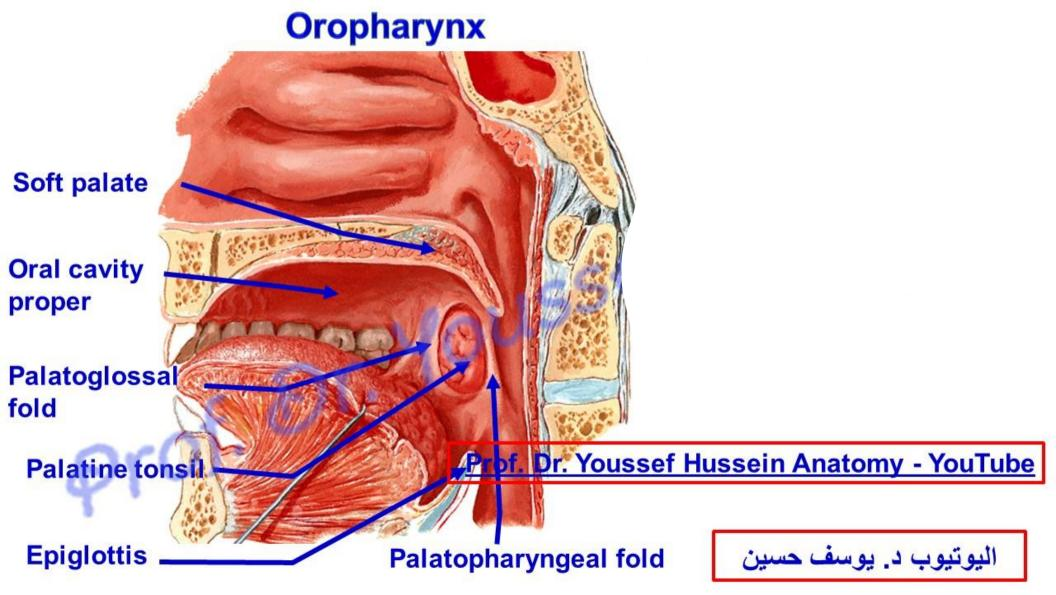

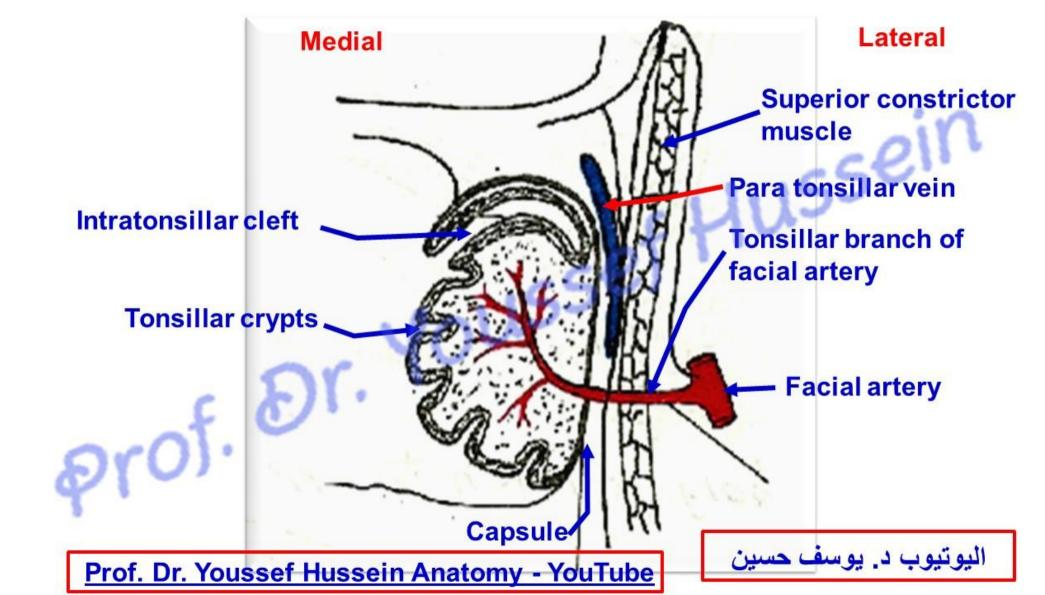

Palatine Tonsil

- Nerve supply: Glossopharyngeal nerve and lesser palatine nerve (maxillary).
- · Arterial supply: tonsillar branch of
 - 1- Tonsillar artery (branch of Facial artery, main blood supply).
 - 2- Ascending palatine artery (facial artery).
 - 3- Ascending pharyngeal artery (external carotid artery).
 - 4- Greater palatine artery (the 3rd part of maxillary artery).
- Venous drainage: Paratonsillar vein to the pharyngeal plexus of veins or common facial vein. Prof. Dr. Youssef Hussein Anatomy - YouTube
- Lymphatic drainage, to upper deep cervical lymph nodes
- Surface anatomy, it represents by an oval fossa

over ramus of mandible, a little above and infront angle of mandible.

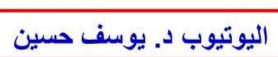

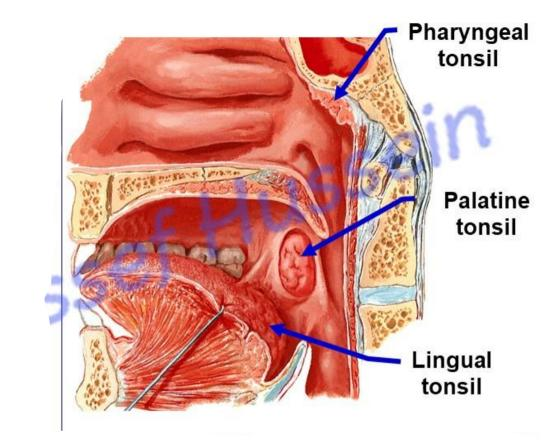



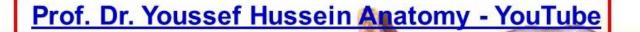

Laryngopharynx

Begins, upper border of epiglottis (C3)

End, lower border of cricoid cartilage (C6)

Trachea

Larynx

Laryngopharynx

issein

اليوتيوب د. يوسف حسين

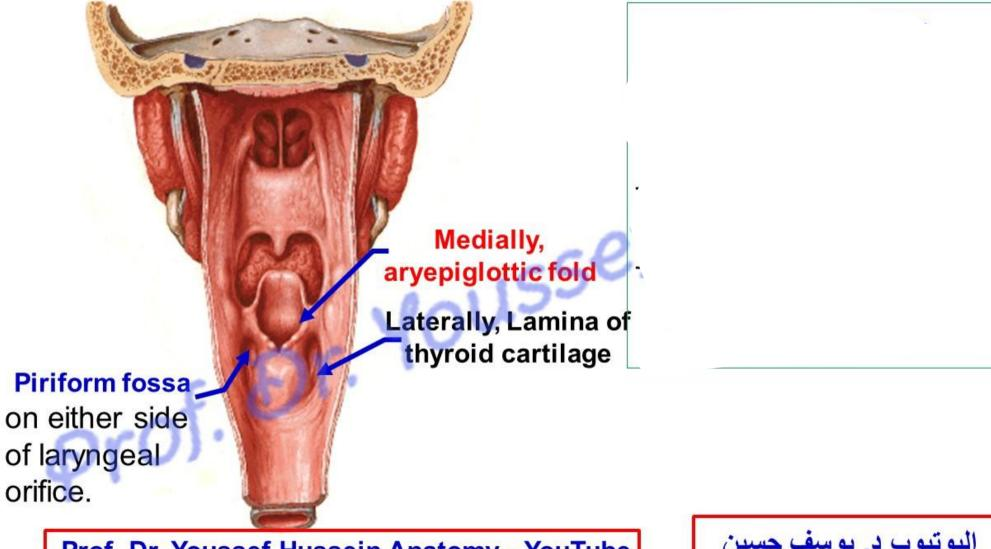

Prof. Dr. Youssef Hussein Anatomy - YouTube

OESOPHAGUS

OE

OESOPHAGUS

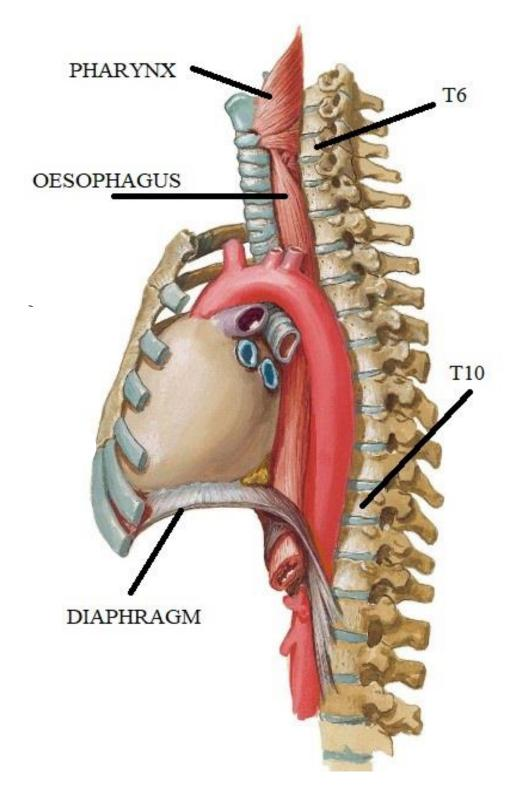

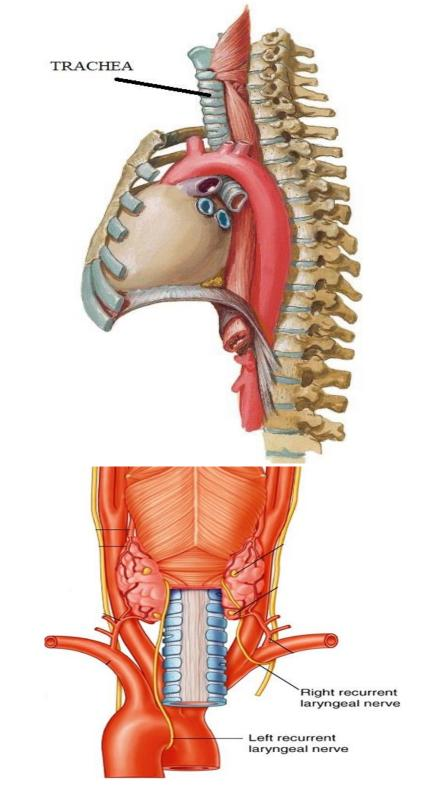

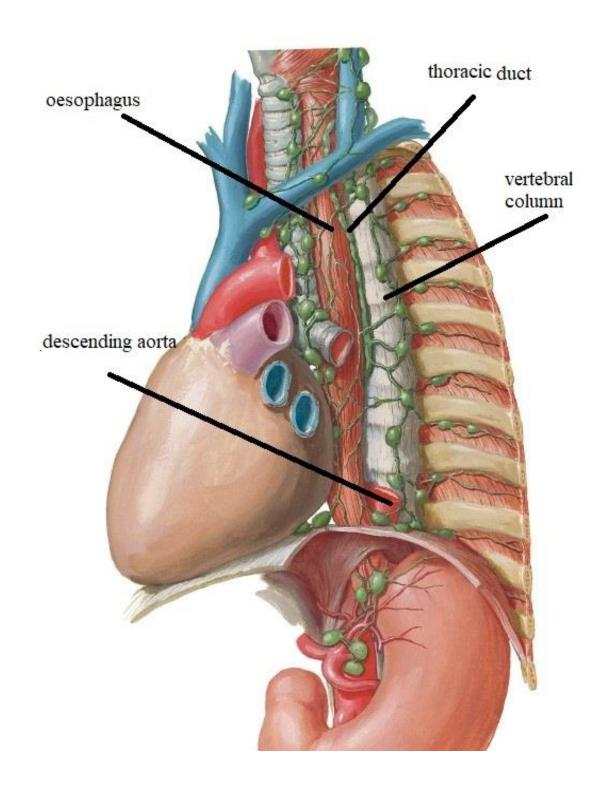

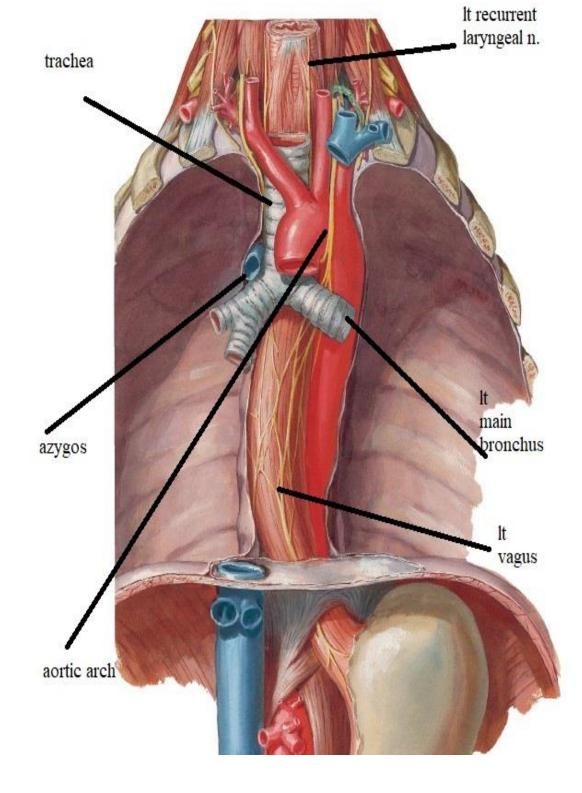

OESOPH&GUS

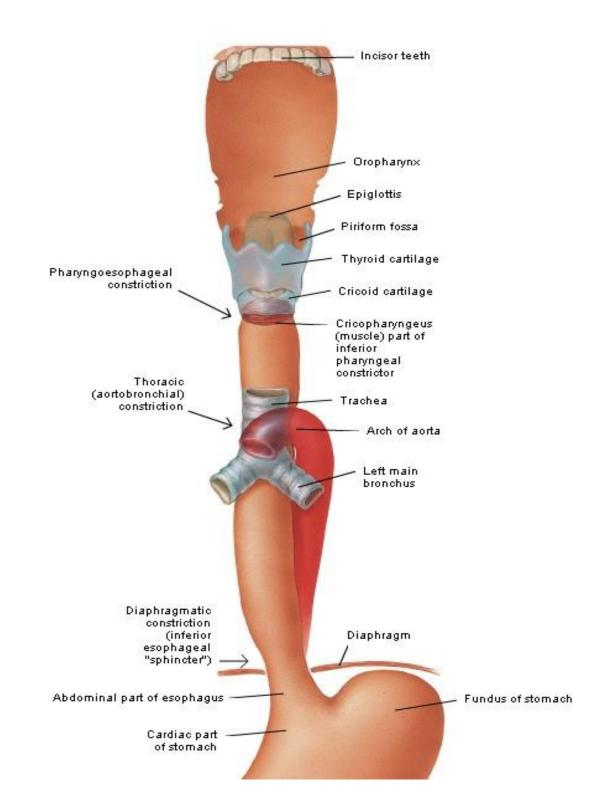

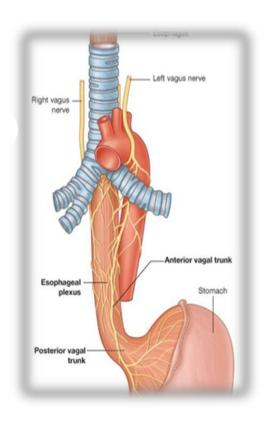

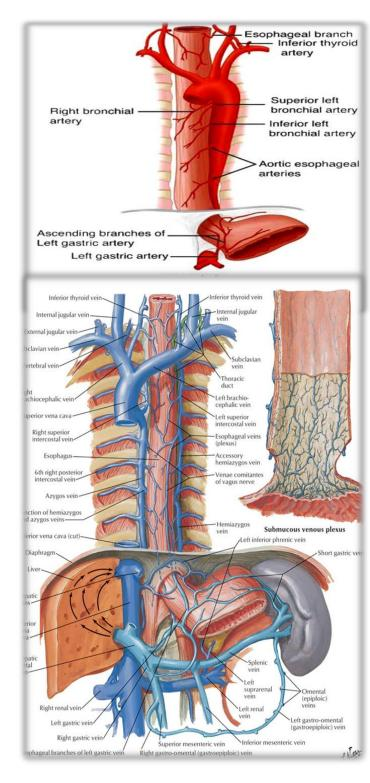

STOMACH

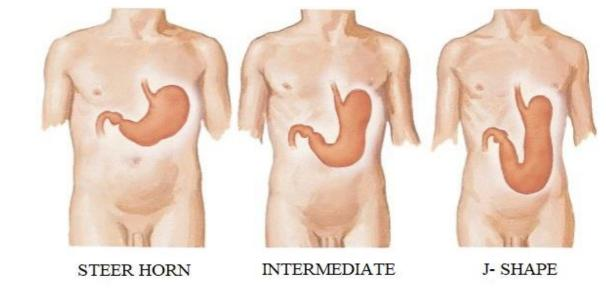

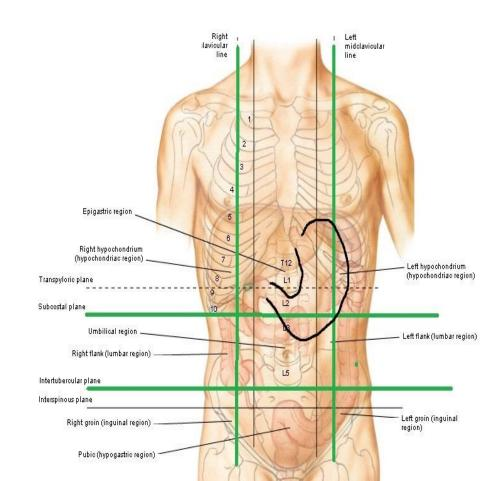

STOMACH

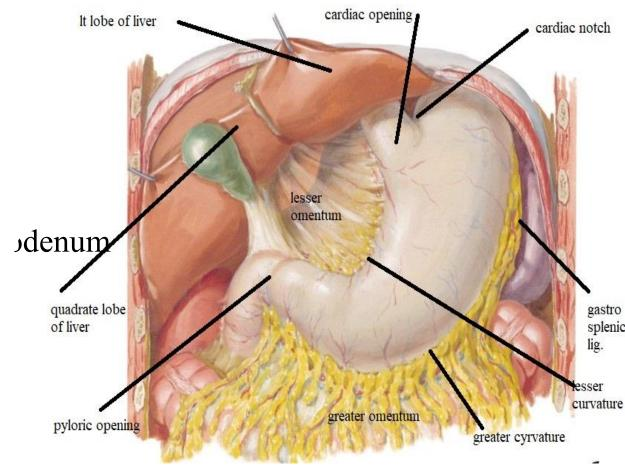

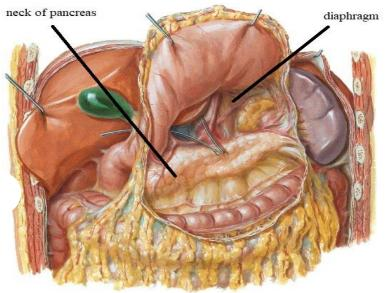

ST





















