#### THE PERITONEUM

Dr. Aiman Qais Afar Surgical Anatomist

College of Medicine / University of Mutah 2023-2024

Sunday 14 April 2024

# PERITONEUM (General Arrangement)

The peritoneum is a thin serous membrane that lines the walls of the abdominal and pelvic cavities and clothes the viscera.

The peritoneum can be regarded as a balloon against which organs are

pressed from outside

The parietal peritoneum lines the walls of the abdominal and pelvic cavities

**❖**The visceral peritoneum covers the organs.

Intraperitoneal organ **Parietal** Visceral peritoneum peritoneum Mesentery Retroperitoneal organ

# PERITONEUM (General Arrangement)

\*The potential space between the parietal and visceral layers, (which is in effect the inside space of the balloon), is called the peritoneal cavity.

❖In males, this is a closed cavity,

❖In females, there is communication with the exterior through the uterine tubes, the

uterus, and the vagina

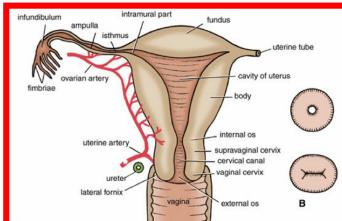

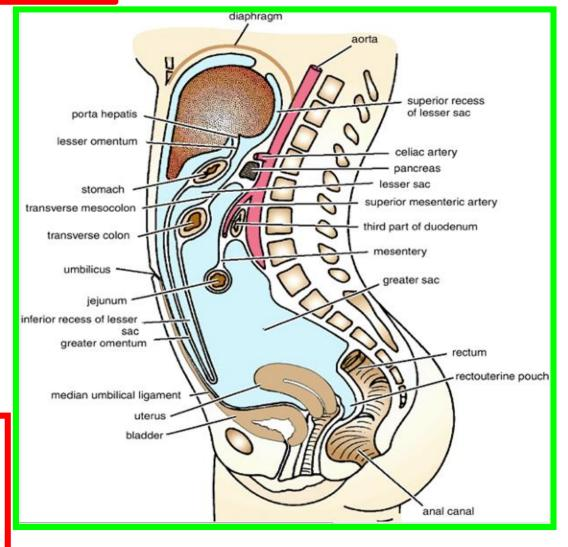

# PERITONEUM (General Arrangement)

□Between the parietal peritoneum and the fascial lining of the abdominal and pelvic walls is a layer of connective tissue called the extra peritoneal tissue

☐ In the area of the kidneys this tissue contains a large amount of fat, which supports the kidneys

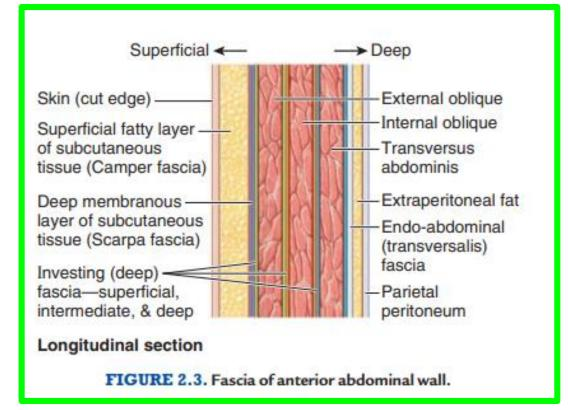

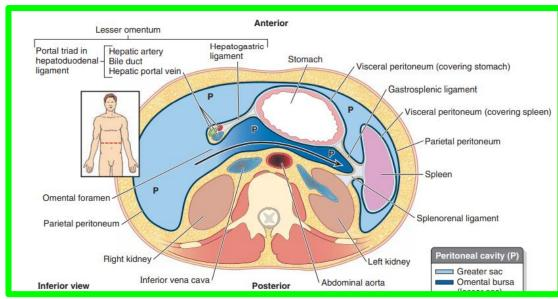

#### PERITONEUM

Dr. Aiman AL - Maathidy Sunday 14 April 2024

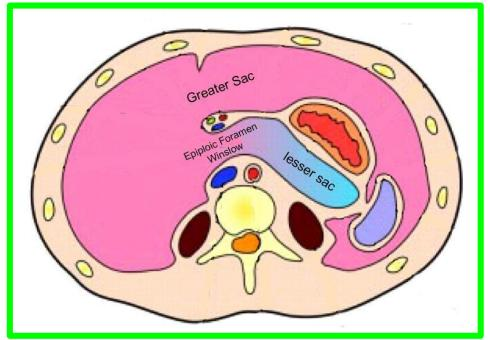

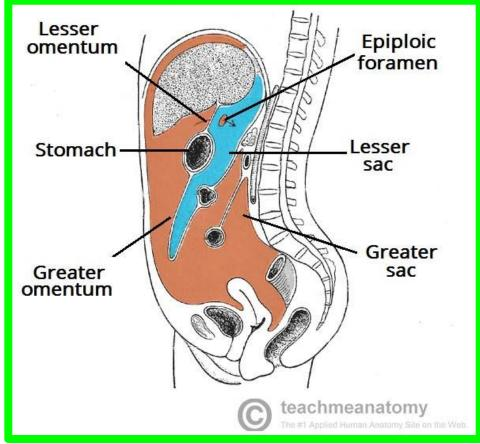

The peritoneal cavity is the largest cavity in the body and is divided into two parts:

- ❖The greater sac is the main compartment and extends from the diaphragm down into the pelvis.
- The lesser sac is smaller and lies behind the stomach.

# PERITONEUM

The greater and lesser sacs are in free communication with one another through an oval window called the opening of the lesser sac, or the epiploic

foramen.

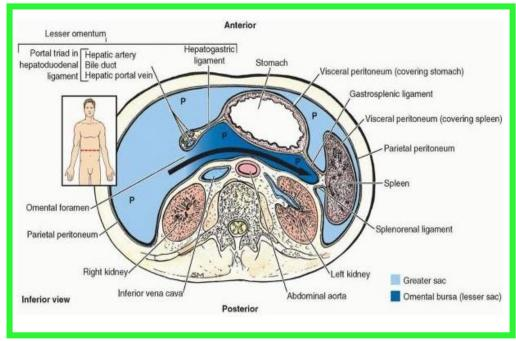

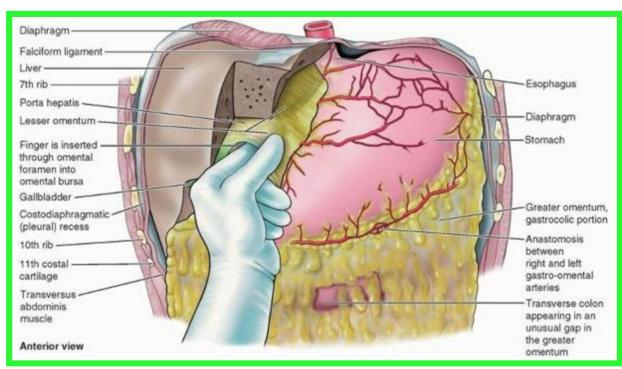

The peritoneum secretes a small amount of serous fluid, the peritoneal fluid, which lubricates the surfaces of the peritoneum and allows free movement between the viscera.

# Intraperitoneal and Retroperitoneal Relationships

Intraperitoneal organ when it is almost totally covered with visceral peritoneum like stomach, spleen, jejunum, ileum.

Retroperitoneal organ lie behind the peritoneum and are only partially covered with visceral peritoneum like pancreas, ascending and descending colon

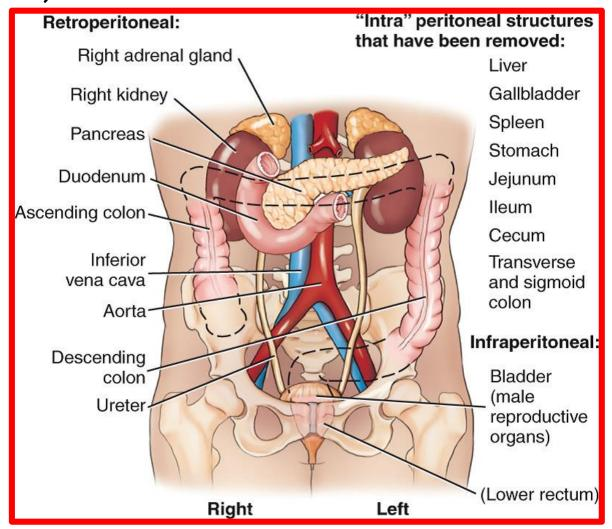

# Intraperitoneal and Retroperitoneal Relationships

No organ, however, is actually within the peritoneal cavity.

An intraperitoneal organ, such as the stomach, appears to be surrounded by the peritoneal cavity, but it is covered with visceral peritoneum and is attached to other

organs by omenta.

Liver

Gallbladder
Lesser omentum

Stomach
Duodenum

Transverse colon

Small intestine

Cecum

Urinary bladder

(b)

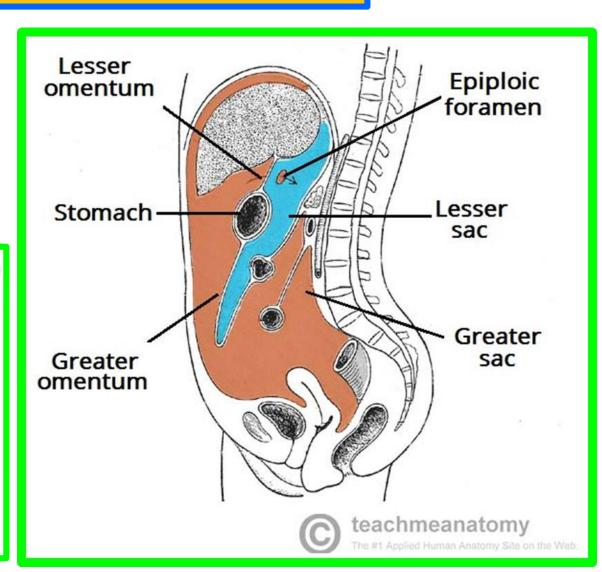

# **Peritoneal Ligaments**

- Peritoneal ligaments are two-layered folds of peritoneum that connect an organ with another organ or to the abdominal wall.
- The liver, is connected to the diaphragm by the Falciform ligament, the coronary ligament, and the right and left triangular ligaments

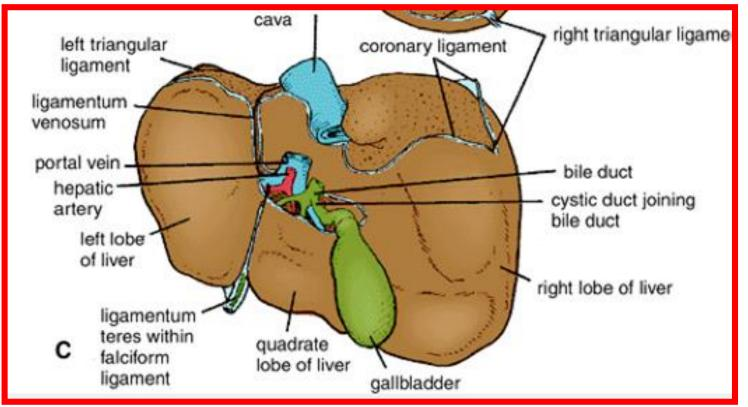

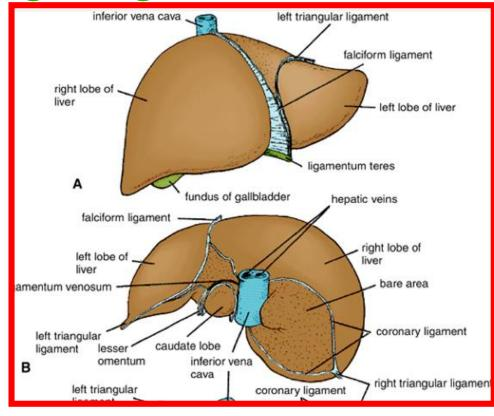

# **Peritoneal Ligaments**

- Liver to the stomach by the Hepatogastric ligament, the membranous portion of the lesser omentum.
- To duodenum by the hepatoduodenal ligament, the thickened free edge of the lesser omentum, which conducts the portal triad: portal vein, hepatic

artery, and bile duct

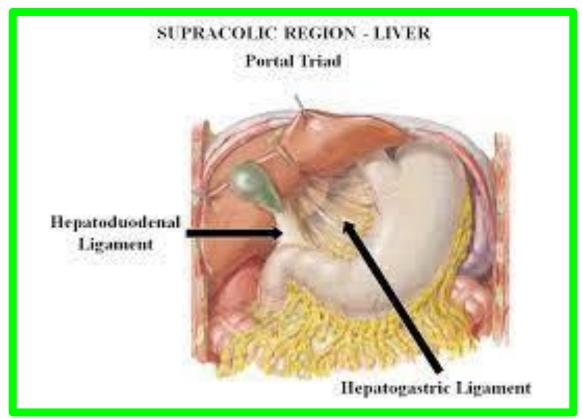

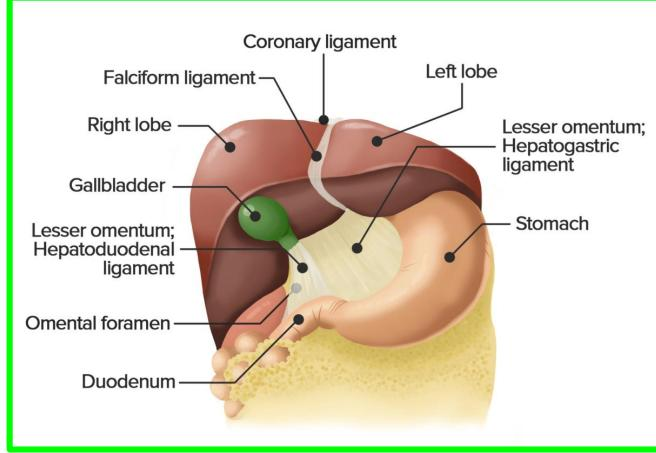

## **Peritoneal Ligaments**

#### The stomach is connected to the:

- ➤ Inferior surface of the diaphragm by the gastrophrenic ligament.
- > Spleen by the gastrosplenic ligament, which reflects to the hilum of spleen.
- Transverse colon by the gastrocolic ligament, the apron-like part of the greater omentum, which descends from the greater curvature, turns under, and then ascends to the transverse colon.

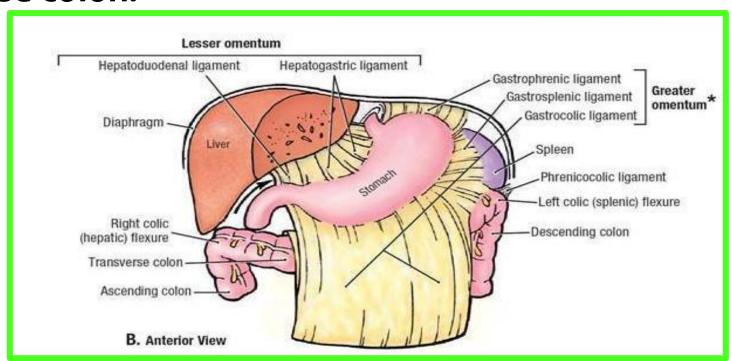



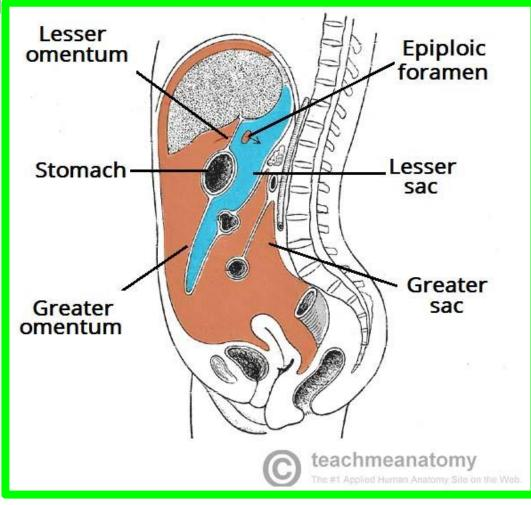

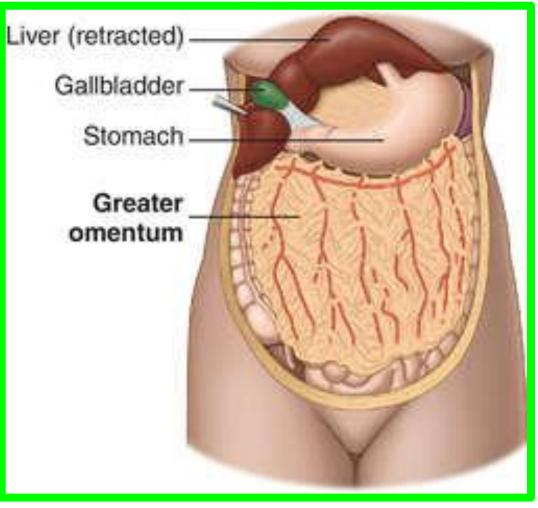

An omentum is a double-layered extension or fold of peritoneum that passes from the stomach and proximal part of the duodenum to adjacent organs in the abdominal cavity.

# **Omenta** The greater omentum

is a prominent, four-layered peritoneal fold that hangs down like an apron from the greater curvature of the stomach and the proximal part of the duodenum.

After descending, it folds back and attaches to the anterior surface of the transverse colon and its mesentery.

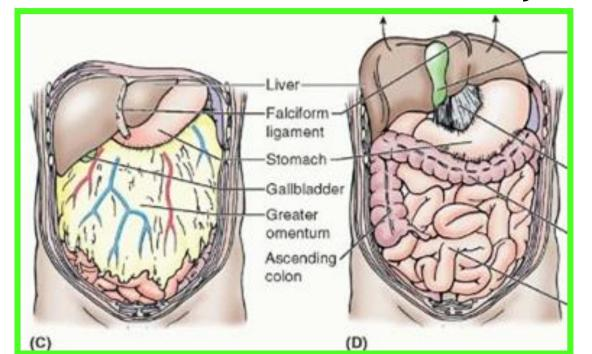

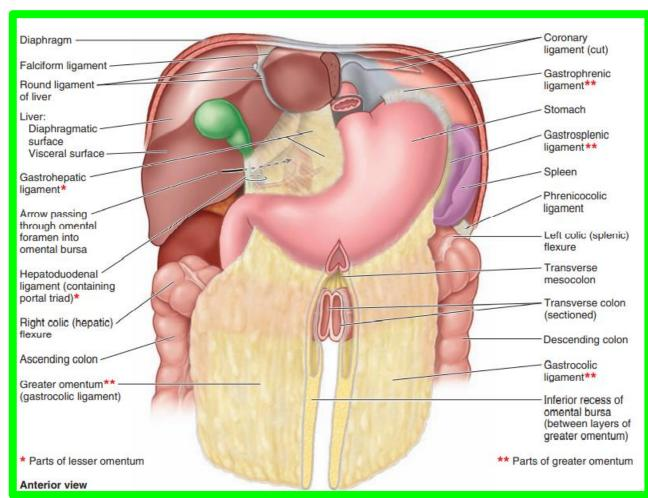

# **Omenta** The greater omentum

**Dr. Aiman AL - Maathidy** Sunday 14 April 2024

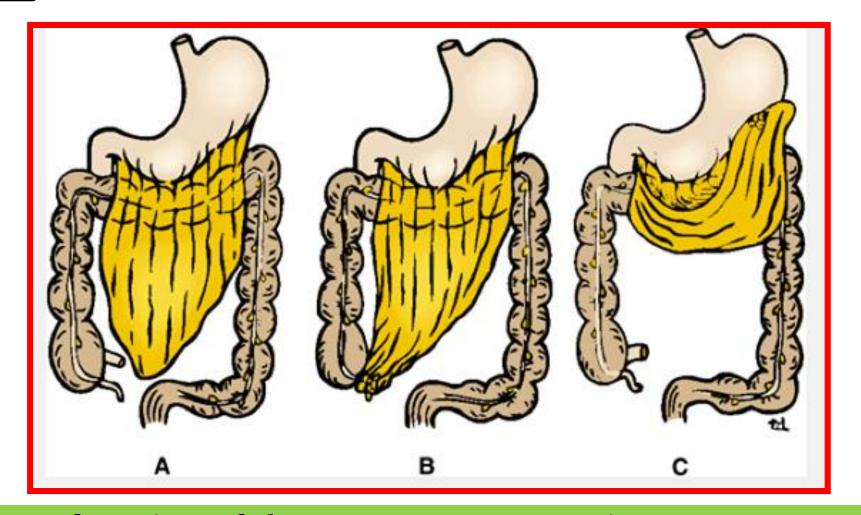

One important function of the greater omentum is to attempt to limit the spread of intraperitoneal infections.

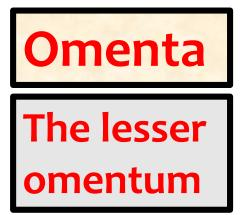

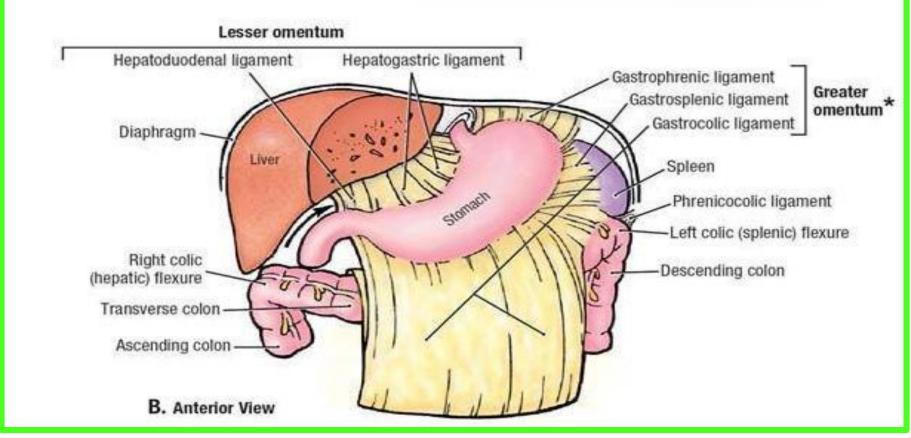

Is a much smaller, double-layered peritoneal fold that connects the lesser curvature of the stomach and the proximal part of the duodenum to the liver

> It also connects the stomach to a triad of structures that run between the duodenum and liver in the free edge of the lesser omentum

#### Mesenteries

- A mesentery is a double layer of peritoneum that occurs as a result of the invagination of the peritoneum by an organ and constitutes a continuity of the visceral and parietal peritoneum
- It provides a means for neurovascular communications between the organ and the body wall

A mesentery connects an intraperitoneal organ to the body wall—usually the posterior abdominal wall (e.g., mesentery of the small intestine)

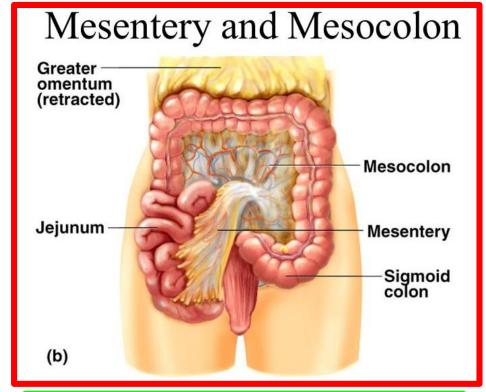

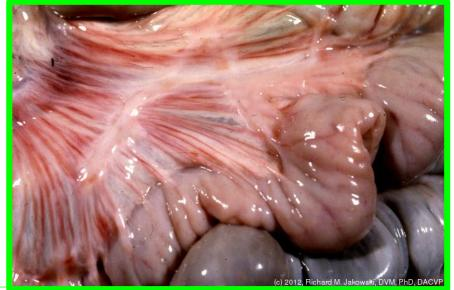

#### Mesenteries

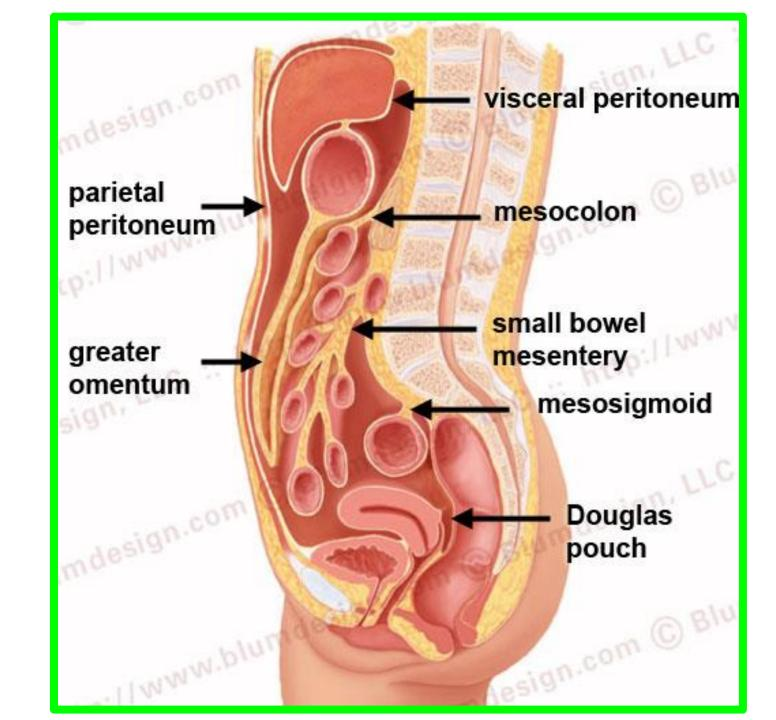

# **Subdivisions of Peritoneal Cavity**

The transverse mesocolon (mesentery of the transverse colon) divides the abdominal cavity into:

✓ A supracolic compartment, containing the stomach, liver, and spleen

✓ An infracolic compartment, containing the small intestine and ascending and descending

colon.

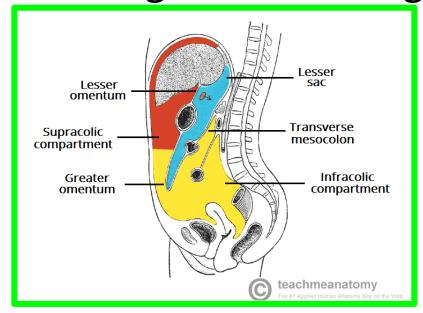

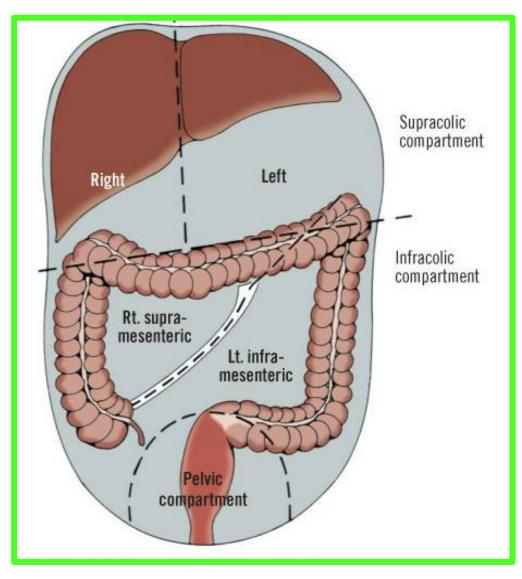

# **Subdivisions of Peritoneal Cavity**

✓ The infracolic compartment lies posterior to the greater omentum and is
divided into right and left infracolic spaces by the mesentery of the small

intestine...

❖ Free communication occurs between the supracolic and the infracolic compartments through the paracolic gutters

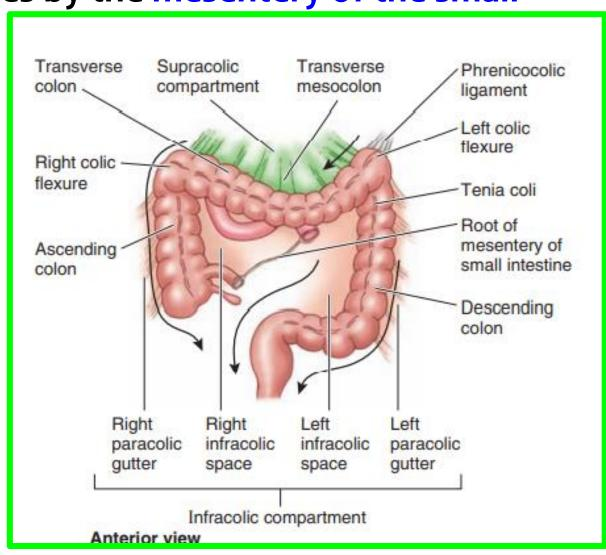

# Peritoneal Pouches, Recesses, Spaces, and Gutters

#### **Lesser Sac**

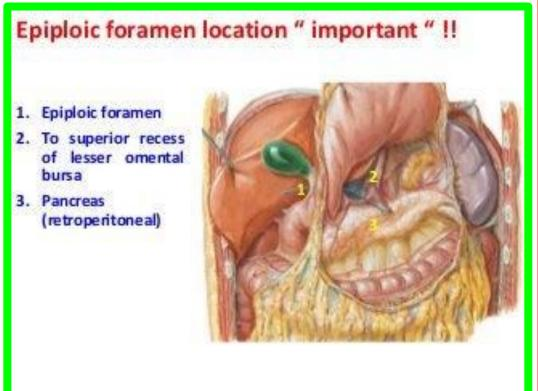

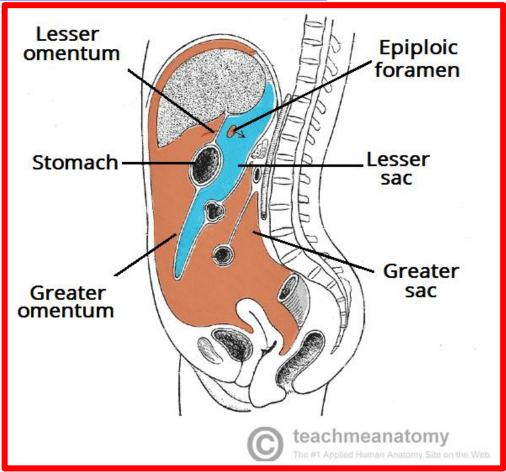

The lesser sac lies behind the stomach and the lesser omentum.

✓ It extends upward as far as the diaphragm and downward between the layers of the greater omentum.

#### Peritoneal Pouches, Recesses, Spaces, and Gutters

Dr. Aiman AL - Maathidy Sunday 14 April 2024

**Lesser Sac** 

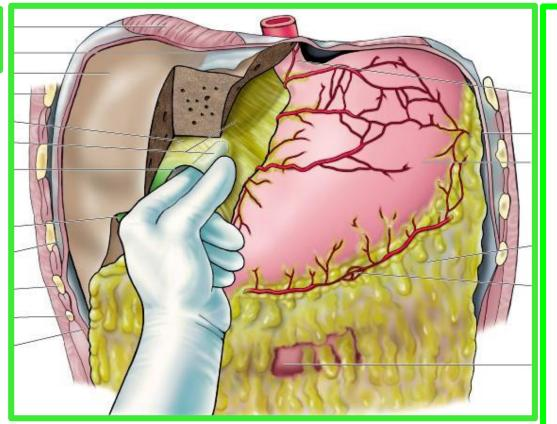

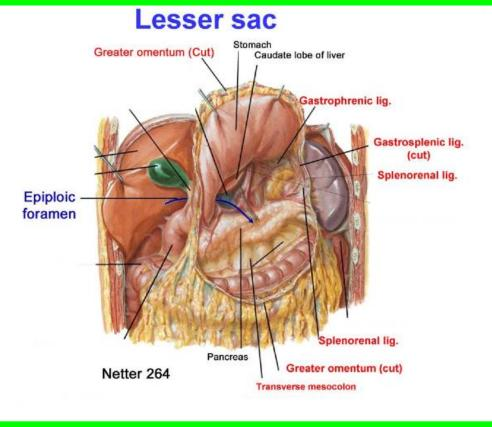

- ✓ The left margin of the sac is formed by the spleen and the gastrosplenic omentum and splenicorenal ligament.
- ✓ The right margin opens into the greater sac (the main part of the peritoneal cavity) through the opening of the lesser sac, or epiploic foramen.

#### **Lesser Sac**

The opening into the lesser sac (Epiploic Foramen) has the following boundaries

- ✓ Anteriorly: Free border of the lesser omentum, the bile duct, the hepatic artery, and the portal vein.
- **✓ Posteriorly: Inferior vena cava**
- ✓ Superiorly: Caudate process of the caudate lobe of the liver

✓ Inferiorly: First part of the duodenum

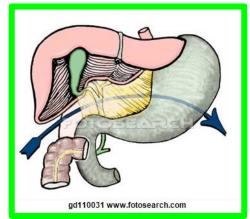

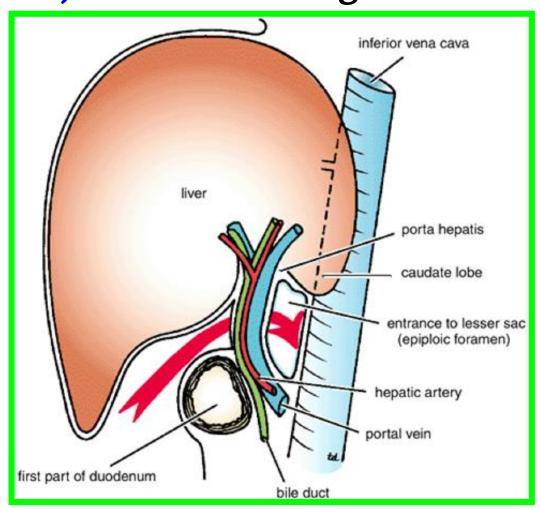

#### **Duodenal Recesses**

Close to the duodenojejunal junction, there may be four small pocket like pouches of peritoneum called the superior duodenal, inferior duodenal, paraduodenal, and retroduodenal recesses.

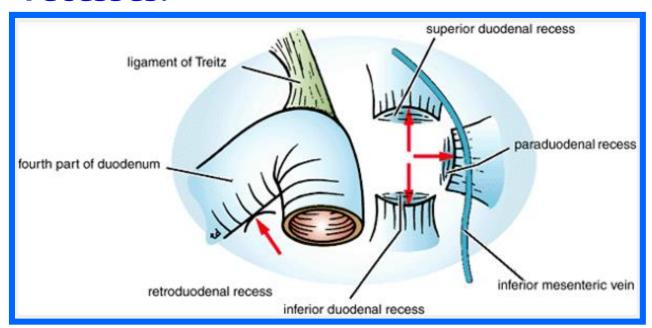

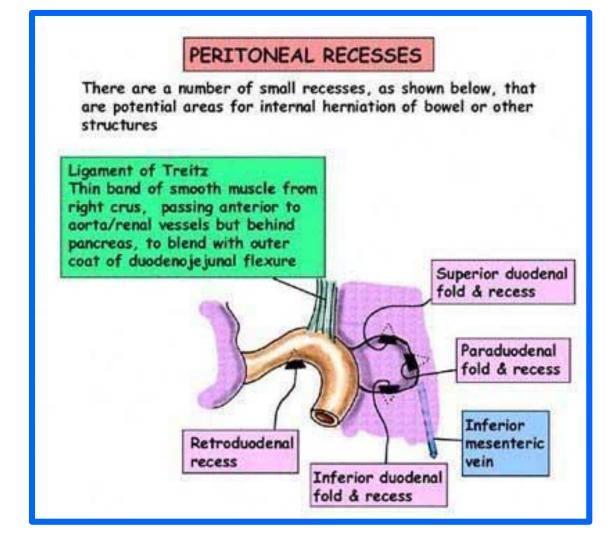

#### **Cecal Recesses**

Folds of peritoneum close to the cecum produce three peritoneal recesses called the superior ileocecal, the inferior ileocecal, and the retrocecal

#### recesses

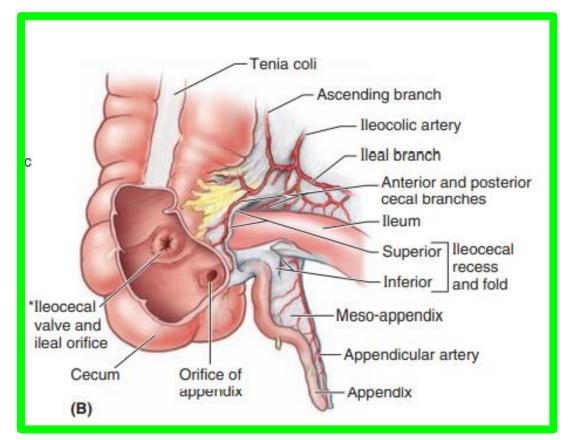

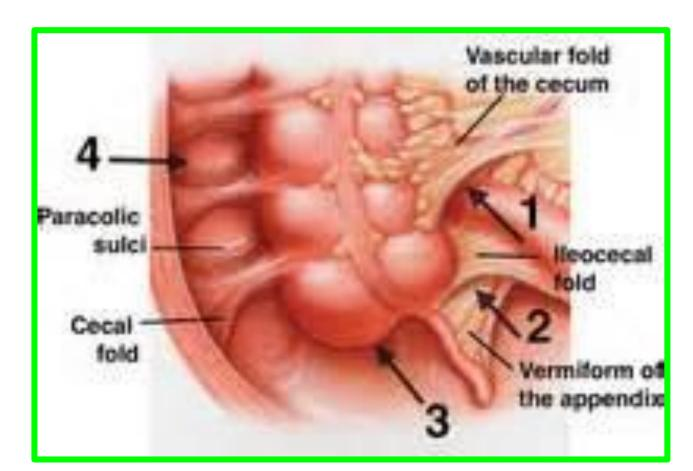

#### Peritoneal Pouches, Recesses, Spaces, and Gutters

# **Intersigmoid Recess**

The intersigmoid recess is situated at the apex of the inverted, V-shaped root of the sigmoid mesocolon, its mouth opens downward.

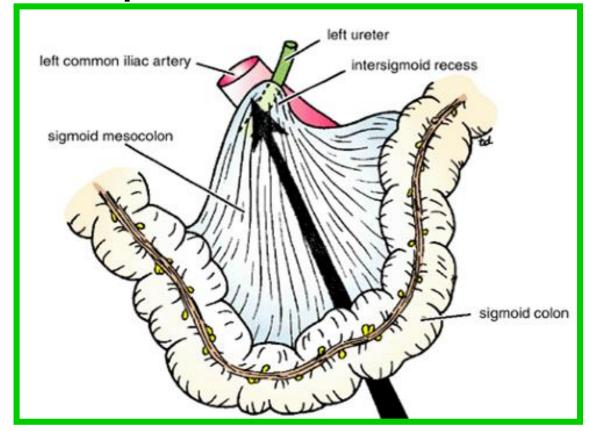

Sunday 14 April 2024 Dr. Aiman AL - Maathidy

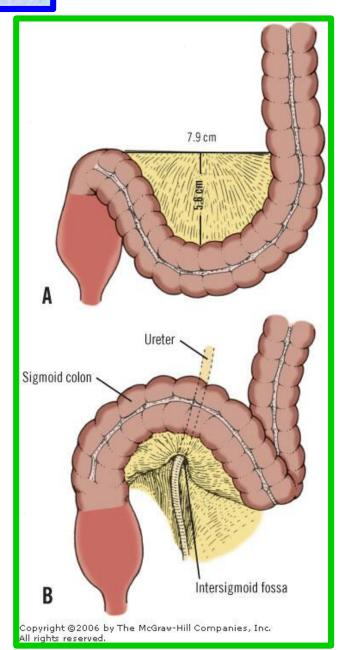

# Peritoneal Pouches, Recesses, Spaces, and Gutters

# **Subphrenic Spaces**

The right and left anterior subphrenic spaces lie between the diaphragm and the liver, on each side of the falciform ligament.

❖These two spaces are closed above by the superior layer of the coronary ligament and the anterior layer of the left triangular ligament respectively

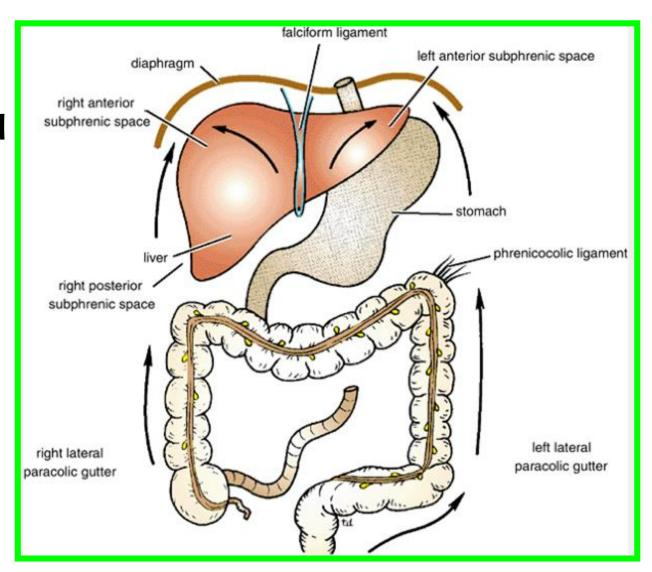

# **Subphrenic Spaces**

The right posterior subphrenic Behind the right lobe of the liver and in front of the right kidney is the right subhepatic space or hepatorenal pouch (of

Morison).

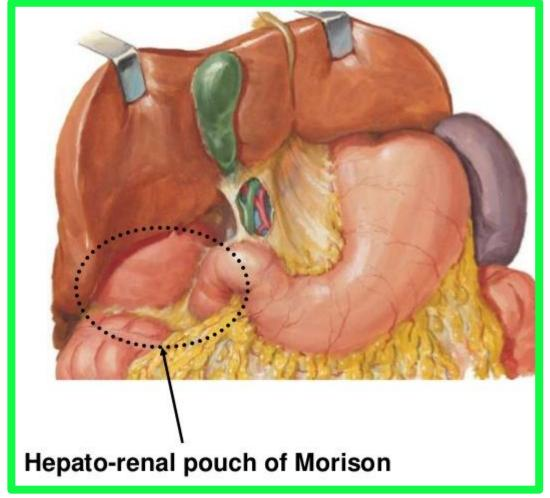

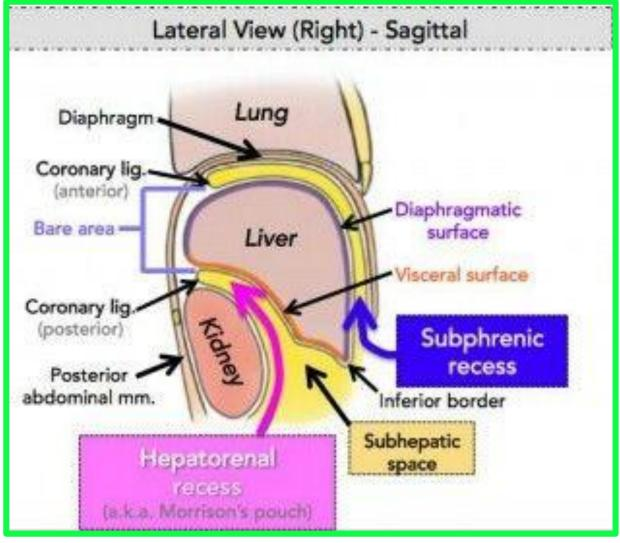

Dr. Aiman AL - Maathidy Sunday 14 April 2024

This space is closed above by the inferior layer of the coronary ligament and the small right triangular ligament. To the right it is bounded by the abdominal surface of the diaphragm. On the left side the space communicates through the epiploic foramen with the lesser sac or left subhepatic space.

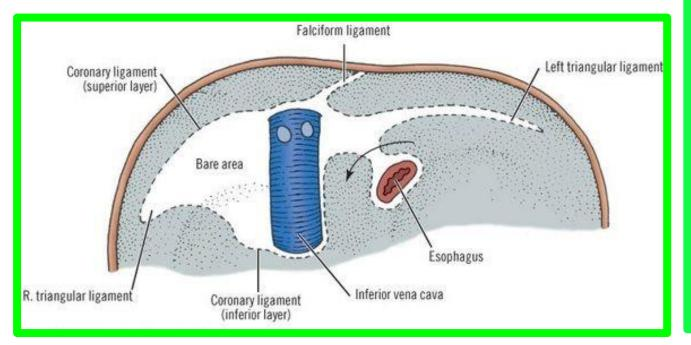

#### Diaphragmatic surface of liver

- 2 recesses have an important in this surface ...
- 1) The subphrenic recess separates the diaphragmatic surface of the liver from the diaphragm and is divided into right and left areas by the falciform ligament, a structure derived from the ventral mesentery in the embryo.
- 2) The hepatorenal recess is a part of the peritoneal cavity on the right side between the liver and the right kidney and right suprarenal gland.

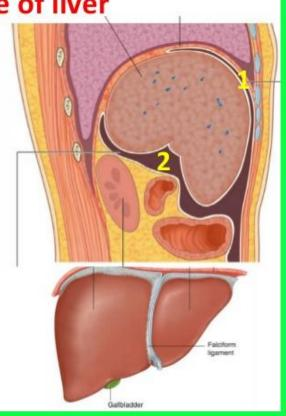

#### **Paracolic Gutters**

The paracolic gutters lie on the lateral and medial sides of the ascending and descending colons, respectively.

❖ The subphrenic spaces and the paracolic gutters are clinically important because they may be sites for the collection and movement of infected peritoneal fluid.

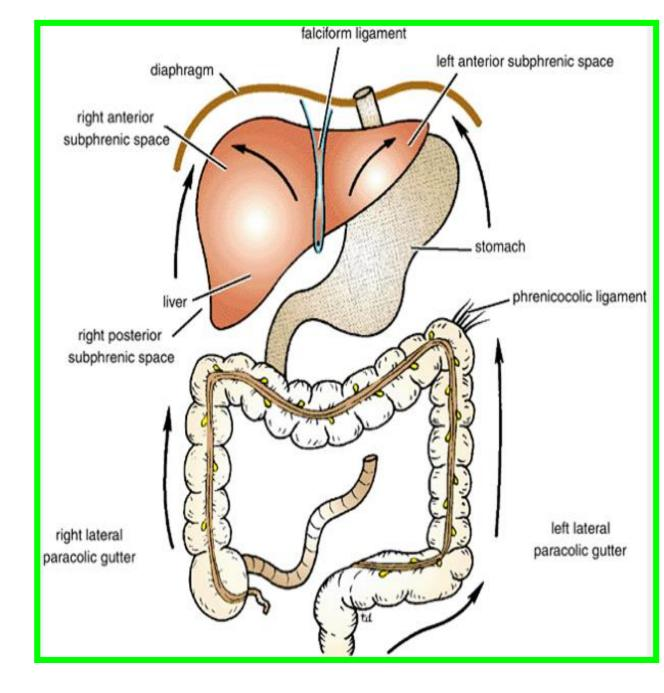

Peritonitis and Ascites ???

Fluid in Omental Bursa ???

**Abdominal Paracentesis ???** 

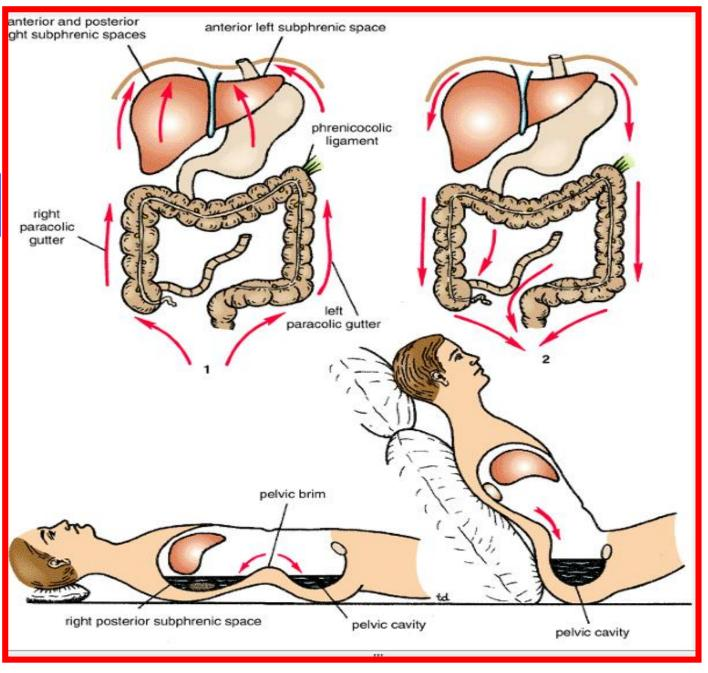

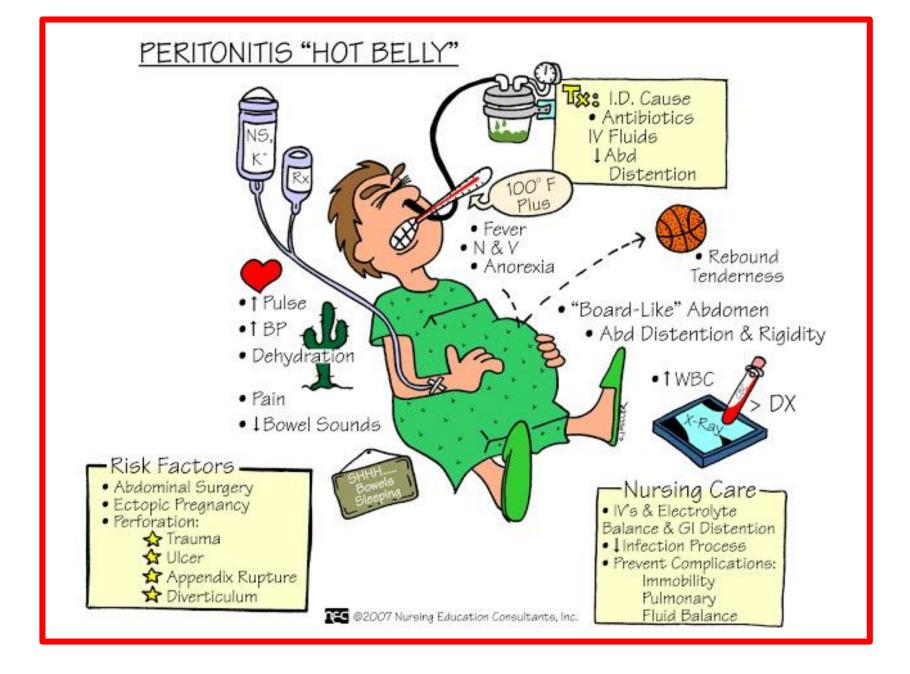

### **Peritonitis and Ascites ???**

### **Abdominal Paracentesis ???**

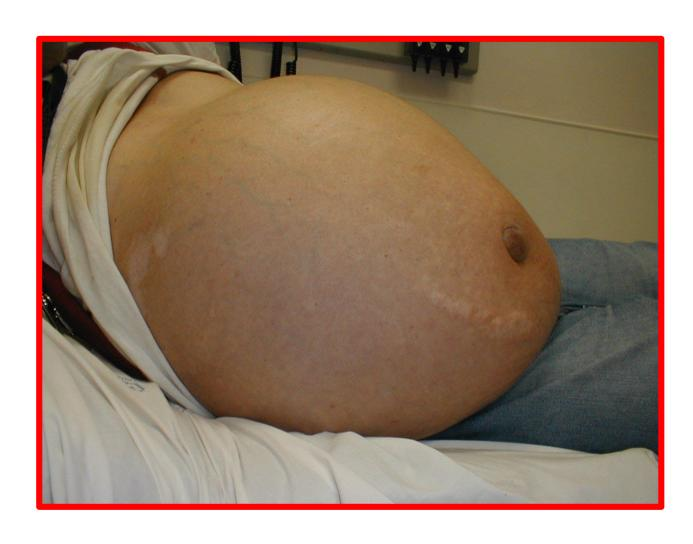

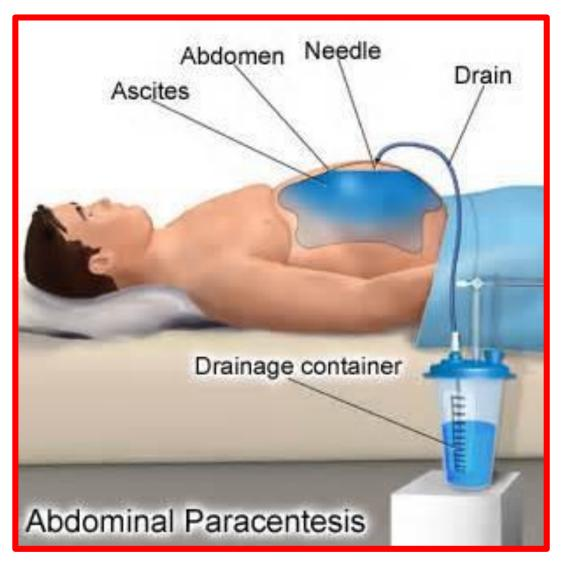

### **Nerve Supply of the Peritoneum**

The parietal peritoneum is sensitive to pain, temperature, touch, and pressure.

❖The parietal peritoneum lining the anterior abdominal wall is supplied by the lower six thoracic and first lumbar nerves.

❖The central part of the diaphragmatic peritoneum is supplied by the phrenic nerves; peripherally, the diaphragmatic peritoneum is supplied by the lower six thoracic nerves

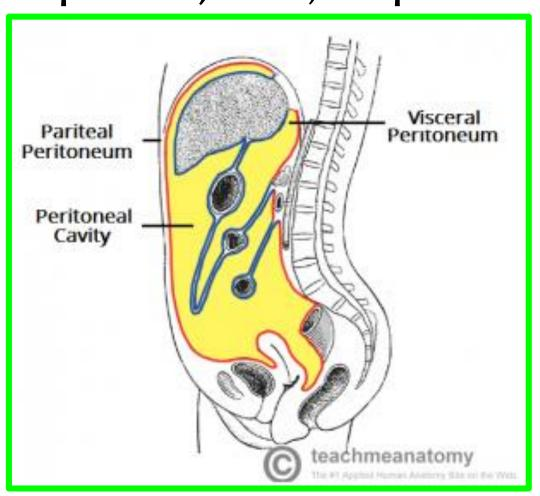

**❖The parietal peritoneum** in the pelvis is mainly supplied by the obturator nerve, a branch of the lumbar plexus.

# **Nerve Supply of the Peritoneum**

❖ The visceral peritoneum is sensitive only to stretch and tearing and is not sensitive to touch, pressure, or temperature

❖It is supplied by autonomic afferent nerves that supply the viscera or are traveling in the mesenteries.

- **❖Overdistention of a viscus** leads to the sensation of pain.
- ❖The mesenteries of the small and large intestines are sensitive to mechanical stretching



