



# Fungal infection of the skin

Presented by

**Professor Dina Abou Rayia** 

Microbiology and Immunology Department



# Three Main Layers of The Skin

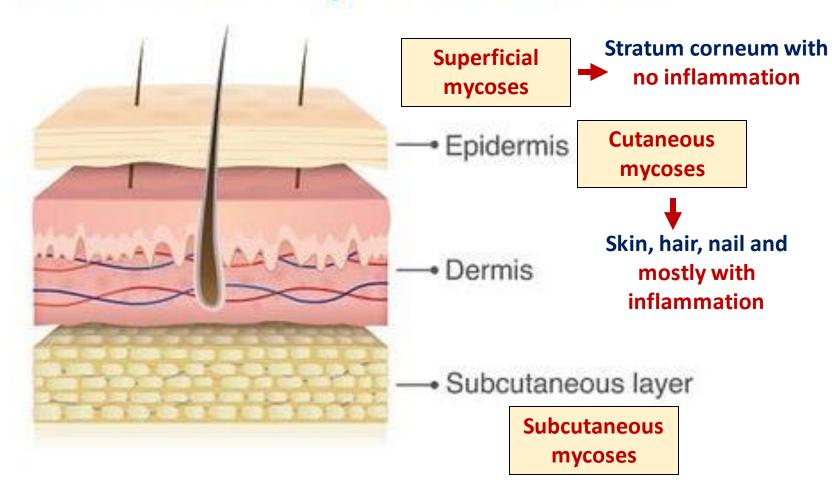



## Skin & subcutaneous Mycoses

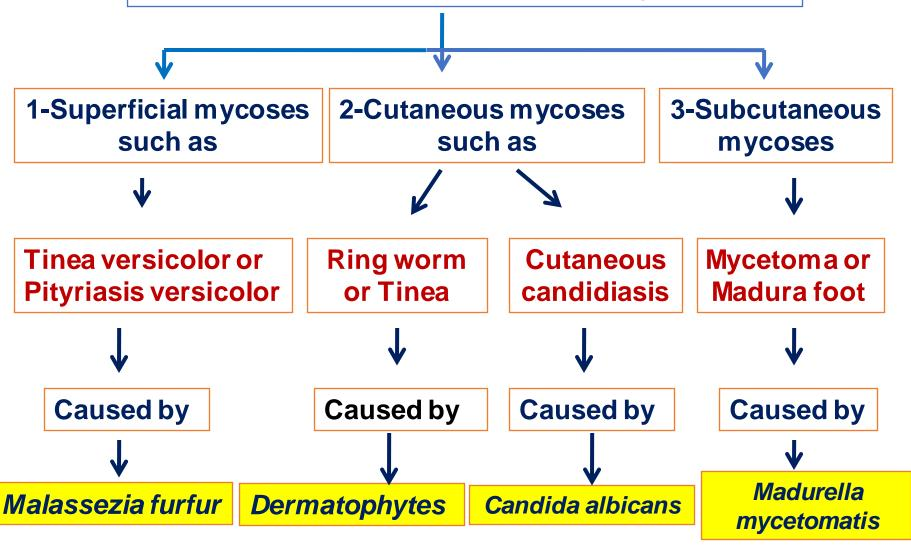

### **Superficial Mycoses**

# Tinea versicolor (Pityriasis versicolor)



- It is a superficial chronic fungal skin infection of the stratum corneum.
- **Caused by Malassezia furfur yeast.** →
- Characterized by superficial brownish scaly areas on light-skinned persons & depigmented areas on dark-skinned persons that affects mainly neck, shoulders, chest and back
- ➤ Its growth depends upon the skin's sebum (oily secretion by the sebaceous glands) and increase in hot humid atmosphere
- Asymptomatic & only has cosmetic importance.
- **≻**Not contagious

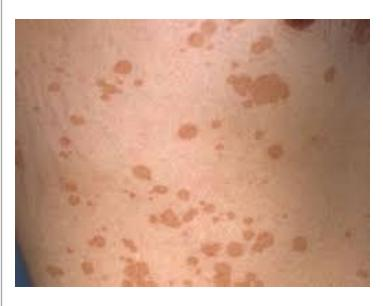

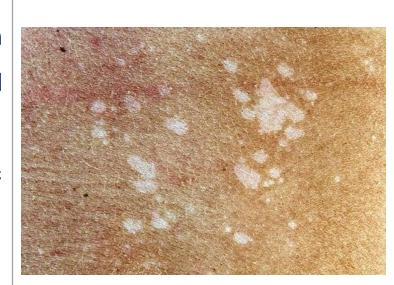

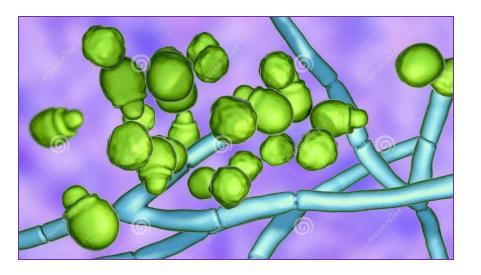



Bottle like yeast (spaghetti and meatball appearance)

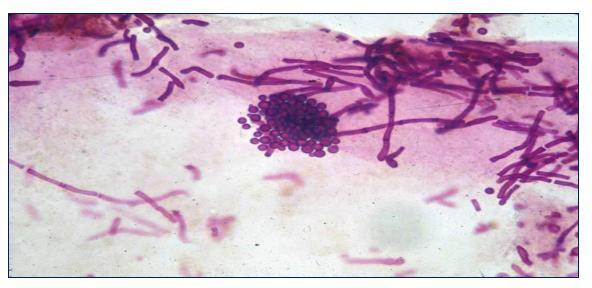

Malassezia furfur is a lipophilic gram-positive yeast showing short thick septate hyphae and clusters of budding yeast cells.

### **Diagnosis**



- KOH preparation of skin scales show short thick septate hyphae and clusters of budding yeast cells.
- Yellowish fluorescence under Wood's light.

### **Treatment**

- > Topical miconazole.
- >Lesions tend to re-occur and permanent cure is difficult to achieve.

### **Cutaneous Mycoses**

### Ring worm or Tinea



- Caused by dermatophytes (filamentous fungi) which include 3 genera: *Microsporum*, *Trichophyton* & *Epidermophyton*.
- These fungi affect the keratinized tissues such as skin, hair & nails.
- They spread peripherally from foci to produce ring-like lesions.
- Infection does not spread to deeper tissues.
- ➤It is contagious by contact

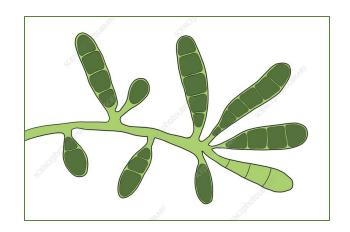

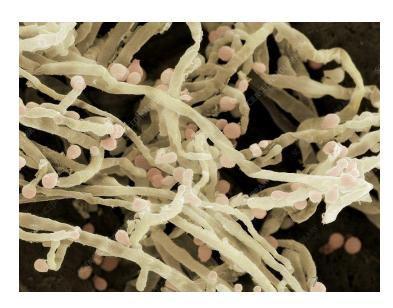



#### Source of infection



- 1- Man to man by direct contact.
- 2- From animals e.g., dogs and cats.
- 3- From the soil.

### <u>N.B.</u>

- The intact skin is an important barrier against infection.
- > Heat and humidity enhance the infection.

# Clinical forms



Tinea pedis or Athlete's foot

**V** 

Toes web

This is the most common kind of athlete's foot. It usually occurs between the two smallest toes it causes itching, burning and scaling

Tinea corporis (tinea circinate) & cruris

**Body & groin** 

Red, itchy scaly rash, ring-like with a raised border

Tinea capitis

Head

Tinea unguium

Nail

Loss of hair with different varieties

- Scaly (ectothrix)
- Black dot (endothrix)
  - Kerion (ectothrix)
    heals with scaring
    and permanent
    alopecia

White and opaque, thickened &broken nails

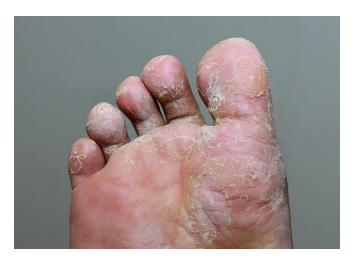

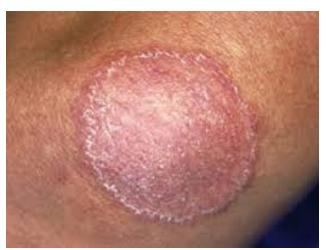

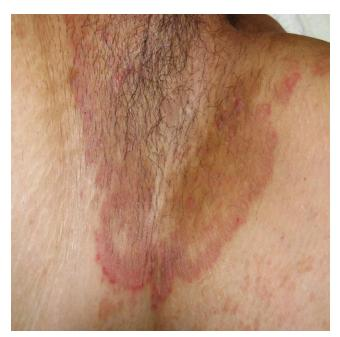

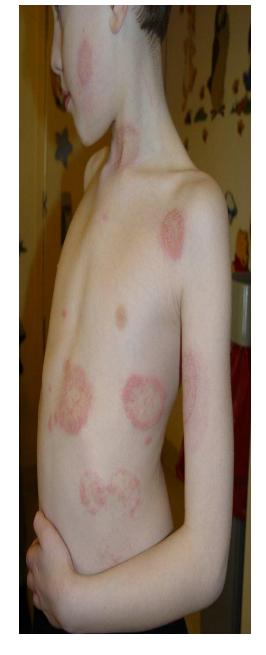

**Different forms of tinea** 

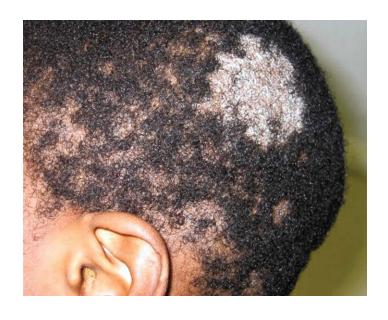

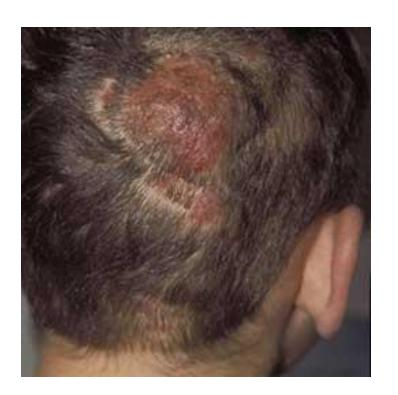

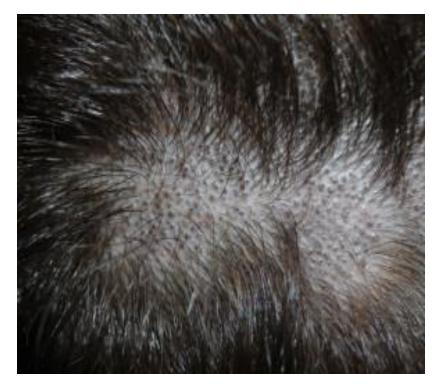

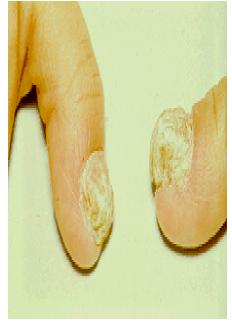

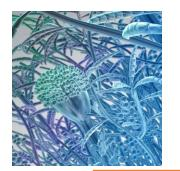

### **Diagnosis**



#### **Microscopic examination**

- **❖Skin scales, nail & hair are examined microscopically after digestion using 10% KOH.**
- ➤ Branching hyphyae are detected among epithelial cells of skin & nails.
- ➤ Hyphae or spores are detected in the hair. Spores either detected inside the hair (endothrix) or outside the hair (ectothrix).

**Culture** 

- **❖Culture on Sabouraud's dextrose agar (SDA) containing:**
- ➤ Actidione to inhibit saprophytes except dermatophytes.
- ➤ Chloramphenicol to inhibit bacteria.
- **❖The agar is incubated at room temperature for 4 wks.**

The arising colonies are examined microscopically after staining with lactophenol cotton blue stain.

#### **Treatment**

# Microscopic examination of infected hair



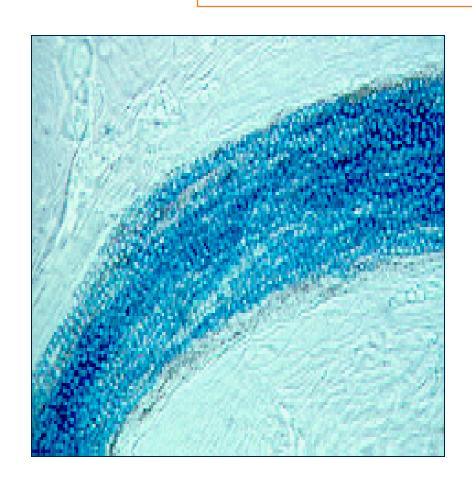

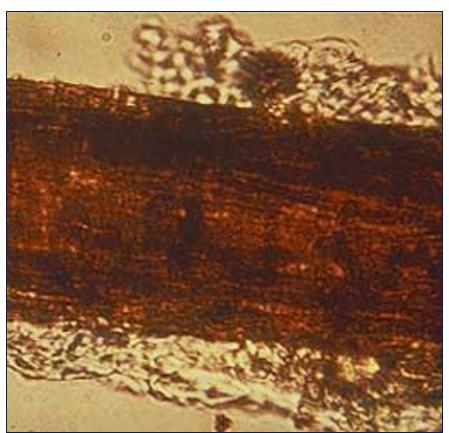

**Endothrix** 

**Ectothrix** 

### **Cutaneous Mycoses**

### **Candidiasis**



- ➤ Candida albicans is the most important species of candida.
- Candida albicans is an oval grampositive budding yeast that produces pseudohyphae.
- ➤It is one of the normal flora of the mucous membranes of the upper respiratory, GIT & female genital tracts.
- It predominates with lowering immunity causing the infection, so it is one of the opportunistic fungi.

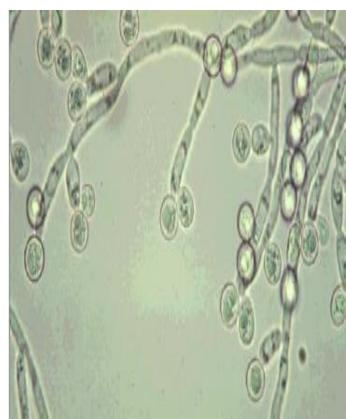



# Predisposing factors to Candida infections

- 1- Diseases such as AIDS & diabetes mellitus.
- 2- Drugs: prolonged treatment with broadspectrum antibiotics & corticosteroids.
- 3- General debility.
- 4- Indwelling urinary catheters.





# Skin invasion

-They are red (have lesions fluid blisters) satellite pustules. -Mainly affect warm moist areas such as the axilla. intergluteal folds, or infra mammary folds. -Mostly in obese

diabetics.

# Mouth infection

C. albicans produces white patches in the mouth (oral thrush or moniliasis).

#### **Vulvovaginitis**

-With itching & vaginal discharge.
-Common with diabetic woman & prolonged use of antibiotics

# Nails infection

业

with -Occurs repeatedly immersing in water (dish washing). -Painful redness swelling of nail folds thickening & nail loss of (paronychia).

# Systemic candidiasis

Occur in diabetics & Immuno - suppressed persons.

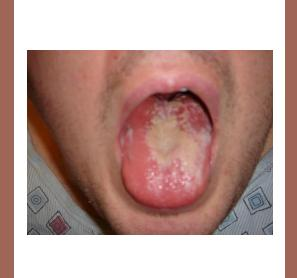

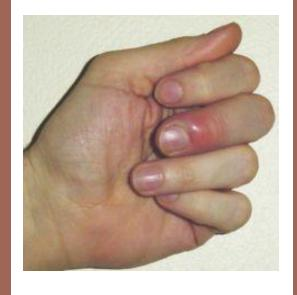

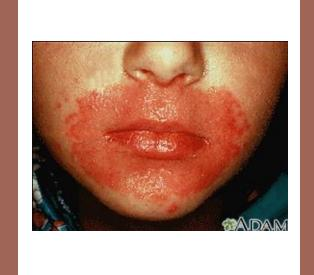

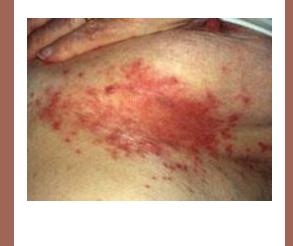

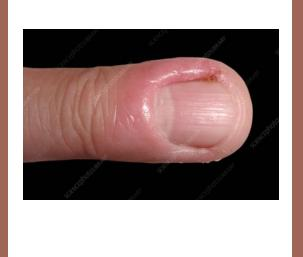

### **Laboratory diagnosis**



#### **Direct microscopic examination**

#### **Culture**

- Specimens from skin, vaginal discharge or exudates from mucous surfaces are examined.
- ➤ C. albicans is oval grampositive budding yeast cell with pseudohyphyae.

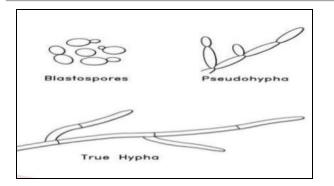

On nutrient agar, corn meal agar & SDA. Colonies are creamy in color & identified by:

- 1- Morphology: oval budding gram +ve yeast cells.
- 2- Differentiation tests:
- a. Germ tube test: germ tube is formed when spores incubated with human serum at 37 C for 30 min.
- b. Chlamydospore thick-walled large resting spore formation on corn meal agar.
- c. Biochemical reactions: *C.albicans* ferments glucose & maltose with acid & gas production.

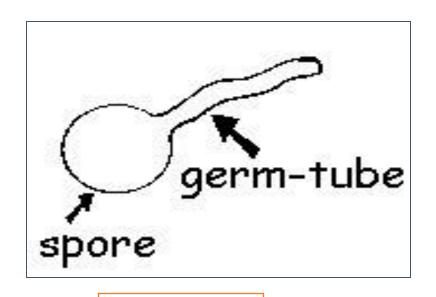



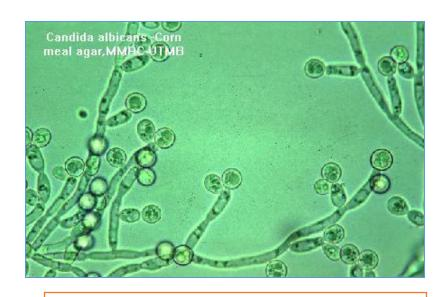

Terminal Chlamydospore & pseudohyphyae



Biochemical reaction of *Candida* 

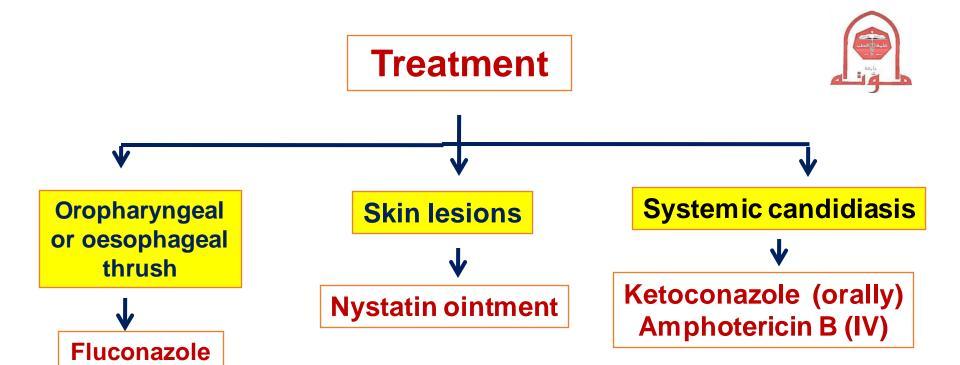



### Subcutaneous mycoses

### Mycetoma (Madura foot)

- Mycetoma is a disease caused by certain types of bacteria and fungi found in soil and water.
- They are introduced into subcutaneous tissues through trauma.
- ➤ Mycetoma is a chronic granulomatous infection usually affects the lower limbs.
- >The disease usually affects farmers.



### Causative organism of mycetoma

#### 1- Eumycetoma:

caused by fungi *Madurella mycetomatis* which having
true septate hyphae (divided
into cells) and spores.

2- Actinomycetoma: caused by species of actinomycetes (filamentous aerobic bacteria).

### **Clinical picture**

Swelling following trauma, painless, purplish discoloration & multiple sinuses drain pus containing yellow, white, red, or black granules. Black granules are common with fungi.

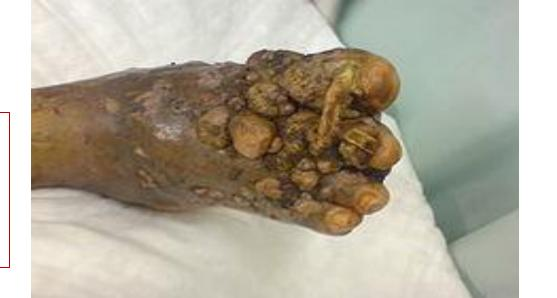



Differentiation between actinomycetes and *Madurella* is important ?????

**Madura foot** 

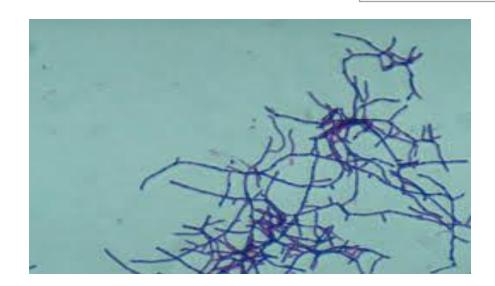

Actinomycetes filaments with no spores

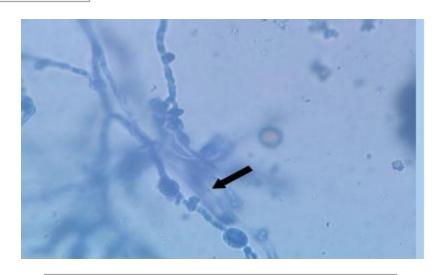

*Madurella mycetomatis* with intercalary chlamydospores

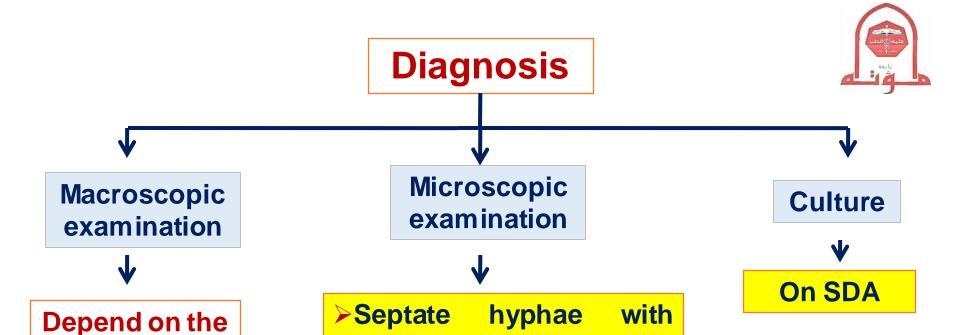

bacterial infection.

>Black granules

are common with

color of the

granules

spores in fungal infection.

spores in bacterial

>Filaments with



### **Treatment**

### Fungal mycetoma

#### 1. Medical:

- ketoconazole
- Itraconazole
- Amphotericin B
- 2. Surgical.

### **Actinomycetoma**

#### 1. Medical:

- Streptomycin
- Trimethoprim
- Sulphamethoxazole
- Dapson.
- 2. Surgical.



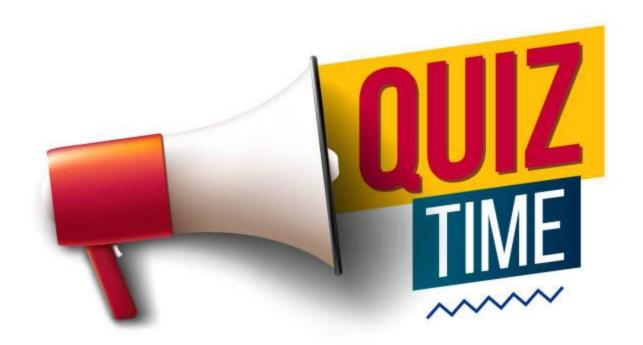

# Identify ??????

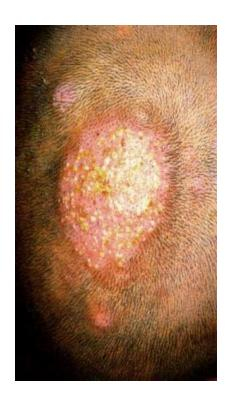

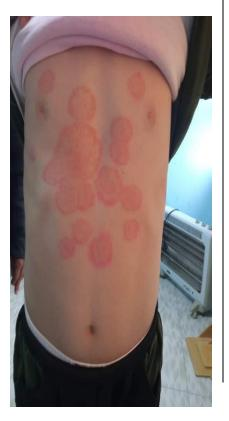

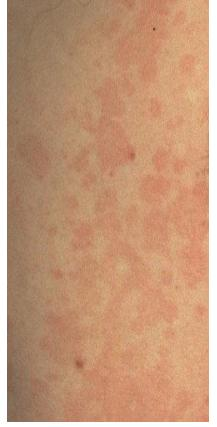

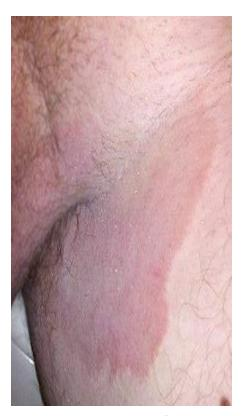

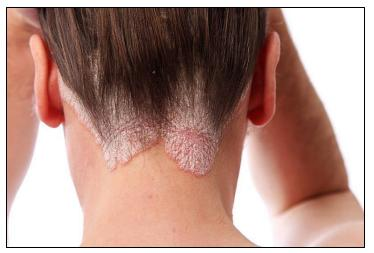

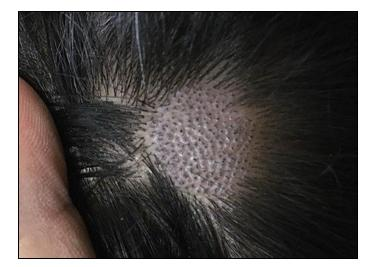

**Identify ??????** 







