urogenital system-III. Pathology of the Male Genital System Dr.Eman Kreishan, M.D.

10-5-2022.

Testis..anatomy.

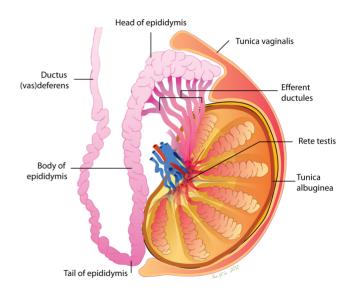



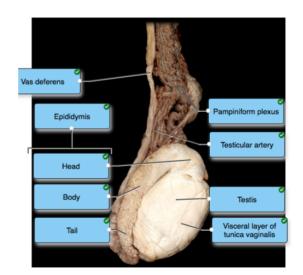

stology - Google Search X



Testes Histology - Testes, cat (lab. X



histology-world.com/photoalbum/displayimage.php?album=22&pid=3576#top_display_media



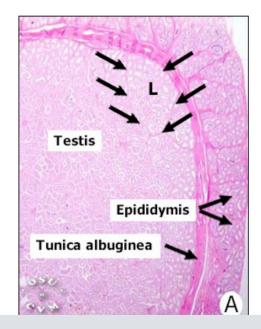

earch X Testes Histology - Testis (labels) - X +

histology-world.com/photoalbum/displayimage.php?album=22&pid=1161#top_display_media

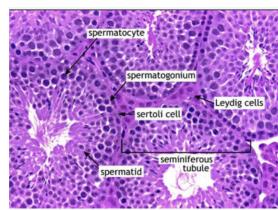

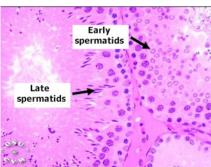

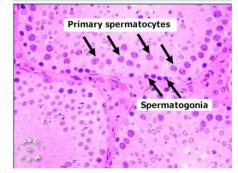

Epididymis ..histology.

Epididymis

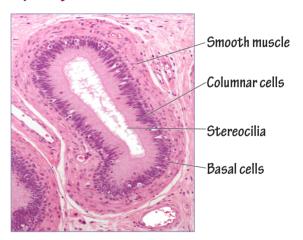

Testicular disorders

- Cryptorchidism.
- Vascular Disturbances.
- •Neoplasms.

1. Cryptorchidism

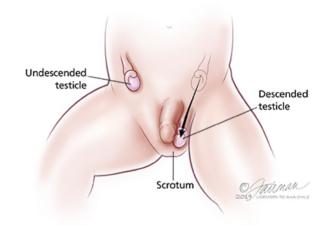



- It is a failure of testicular descent into the scrotum.
- Normally, the testes descend from the abdominal cavity into the pelvis (3rd month of gestation) then through the inguinal canals into the scrotum

(last 2 months of intraute

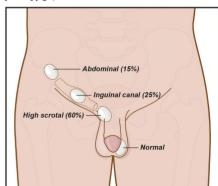



- Cryptorchidism affects 1% of the male population.
- Mostly the cause is unknown.
- Bilateral in ~ 10% of affected patients
- Undescended testes may become atrophic if bilateral sterility.
- Ass with a 3-5 fold increased risk for testicular cancer in <u>both</u> testes, (including normally descended testis) suggesting that some intrinsic abnormality)



• only established with certainty after 1 year of age, particularly in premature infants, because testicular descent into the scrotum is not always complete at birth.

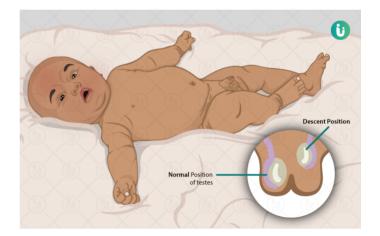

2. Vascular Disturbances. Torsion

- Torsion or twisting of the spermatic cord results in obstruction of testicular venous drainage (<u>thick-walled</u> & more resilient arteries are left patent)
- Leads to intense vascular engorgement & infarction if not relieved.

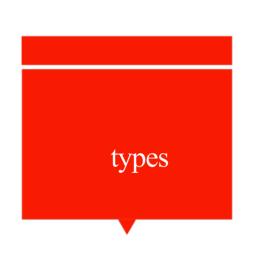

• Two types:

- Neonatal torsion:
- occurs in utero or shortly after birth. No associated anatomic defect is present.
- Adult torsion.

Adult Torsion

- Surgical emergency due to twisting of the testicle around the spermatic cord or vascular pedicle attachments .
- Mostly under 18 years old.
- Usually patient presented with Unilateral scrotal pain, nausea and vomiting.



 In contrast with neonatal torsion, it results from a bilateral congenital anomaly; testis is abnormally anchored in the scrotal sac, leading to ↑ mobility (bell clapper abnormality).

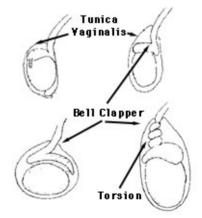

Testicular





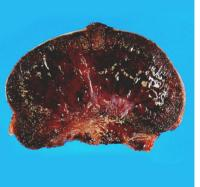

Microscopi

C

Damaged blood vessels with coagulative necrosis

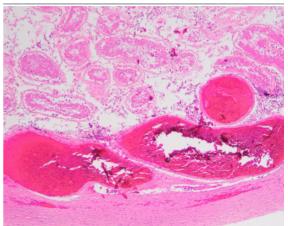

Treatment

- If explored surgically & the cord is manually untwisted within ~ 6 hours, the testis will likely remain viable.
- To prevent the catastrophic occurrence of another torsion in contralateral testis , unaffected testis is surgically fixed within the scrotum (orchiopexy).

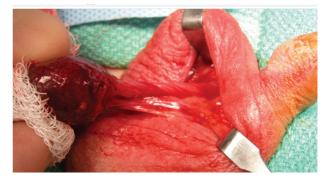



- In the 15-34-year-old age group, they are the most common tumors in men (peak in incidence).
- Heterogeneous groups include:
- Germ cell tumors: 95%, all are malignant.
- Sex cord-stromal tumors: uncommon, usually benign, & derived from Sertoli or Leydig cells.
 - The cause of testicular neoplasms is poorly understood.

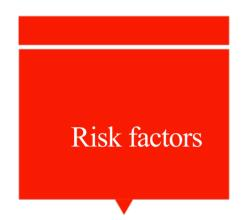

isochromosome 12 i(12p) Intersex syndromes

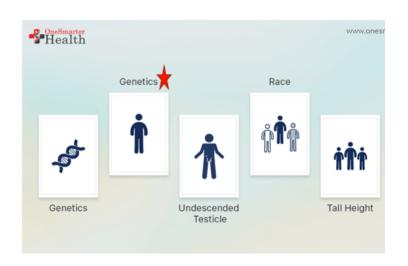

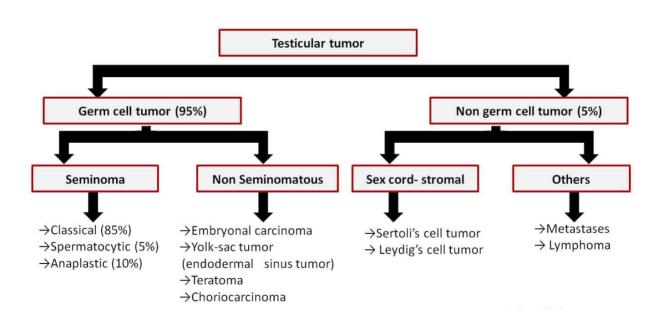

Clinical features

- Presentation: mostly as a painless testicular mass.
- Biopsy of a testicular neoplasm is associated with a risk of tumor spillage (contraindicated).
- Standard management of a solid testicular mass is radical orchiectomy, based on the presumption of malignancy.

1. Seminoma

- Third decade of life never in infants.
- Histologically identical tumors called dysgerminomas, in the ovary, and germinomas ,CNS & other extragonadal sites.
- Presentation: progressive painless enlargement of the testis.



Gross: soft, well-demarcated gray-white, usually w/o hemorrhage

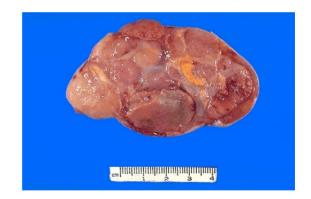



Large, uniform cells with clear, glycogen-rich cytoplasm, round nuclei, and conspicuous nucleoli.

Intervening fibrous septa with dense lymphocytic infiltrate.

Granulomatous reaction & syncytiotrophoblasts (15%).

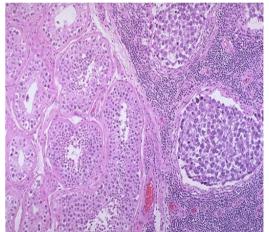

2. Embryonal carcinoma

- malignant germ cell tumor (GCT) resembling undifferentiated stem cells during embryonic development.
- Second most common type of testicular pure GCT
- Average age of presentation 25 35 years old, ~10 years younger than seminoma
- Can occur in Anterior mediastinum and retroperitoneum



• Gross: ill-defined, invasive masses containing foci of hemorrhage and necrosis.

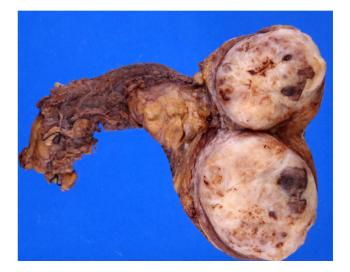

Microscopic

• large cells with basophilic cytoplasm, they are undifferentiated & may form primitive glands.

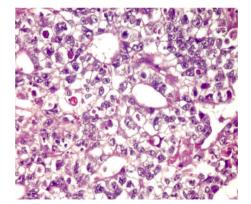

3. Yolk sac tumor

- The most common primary testicular neoplasm in children younger than 3 years old.
- In this age group, it has a very good prognosis.
- In adults, yolk sac tumors most often are seen admixed with embryonal carcinoma (incidence of yolk sac elements is 80% in mixed).

•Poorly circumscribed, nonencapsulated, predominantly solid. Gray to white to yellow to tan, gelatinous surface

Morphology

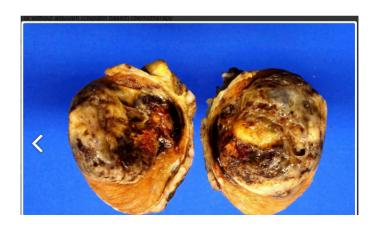

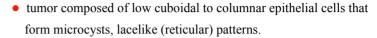

- A distinctive feature is the presence of structures resembling primitive glomeruli, the so-called Schiller-Duval bodies.
- Tumors have eosinophilic globules containing α1-anti-trypsin and alpha fetoprotein (AFP can be detected in the serum)



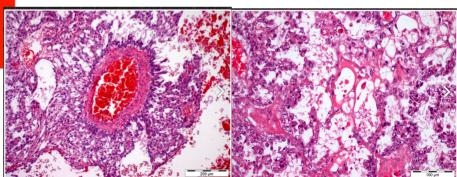

4. **Choriocarcinoma**

- Malignant germ cell tumor composed of syncytiotrophoblast, cytotrophoblast and intermediate trophoblast cells,
- May present initially with metastases (liver, lung, mediastinum, retroperitoneum) with normal testis or small tumor but with increased serum hCG.



- Gross:
- may be small lesions, even those with extensive systemic metastases
- May show total necrosis & extensive hemorrhage

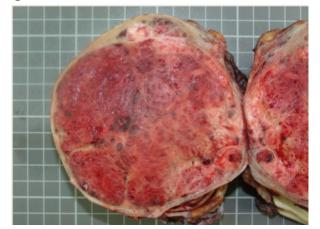

Microscopic

- histopathology:
 (1)Cytotrophoblast: Sheets of small cuboidal cells, irregularly intermingled with
- (2)Syncytiotrophoblast: large, eosinophilic cells with multiple dark, pleomorphic nuclei.

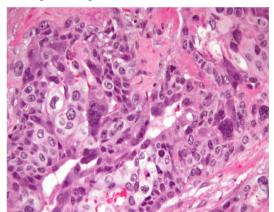

5. Teratoma

- Neoplastic germ cells differentiate along multiple somatic cell lineages.
- Pure forms of teratoma are common in infants and children, 2nd in frequency only to yolk sac tumors.
- In adults it is seen in combination with other histologic types (mixed), pure forms are rare.



- Elements may be:
- mature (resembling various tissues within the adult)
- immature (sharing features with fetal or embryonal tissues).

- In prepubertal males, teratomas are benign.
- The majority of teratomas in postpubertal males are malignant whether they have mature or immature elements.

Gross

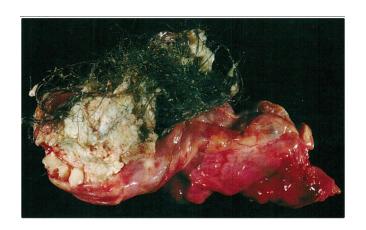



















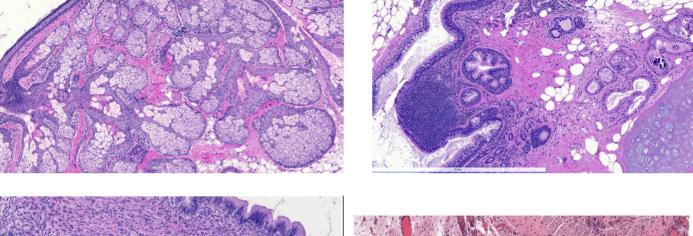

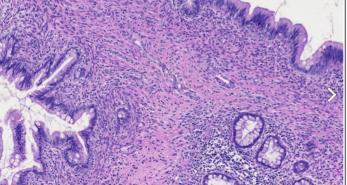

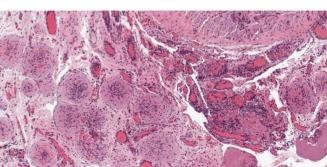



- Serum tumor markers secreted by germ cell tumors is important in two ways; diagnostically & in following the response to therapy after the diagnosis:
- Human chorionic gonadotropin (hCG): always elevated in choriocarcinoma
- Alpha fetoprotein (AFP): when elevated in testicular neoplasm, indicates a yolk sac tumor component.
- Lactate dehydrogenase (LDH): correlate with the tumor burden.

