FEMORAL TRIANGLE & ADDUCTOR CANAL

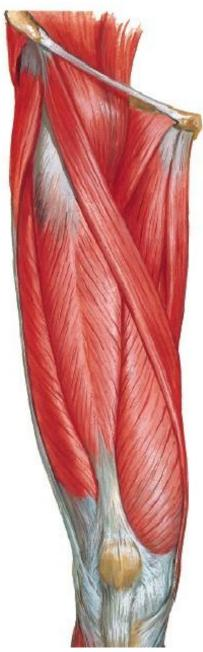

BÝ DR ABULMAATÝ MOHAMED ASSISTANT PROFESSOR ANATOMY & EMBRYOLOGÝ MUTAH UNIVERSITY

MUSCLES OF THE MEDIAL COMPART.

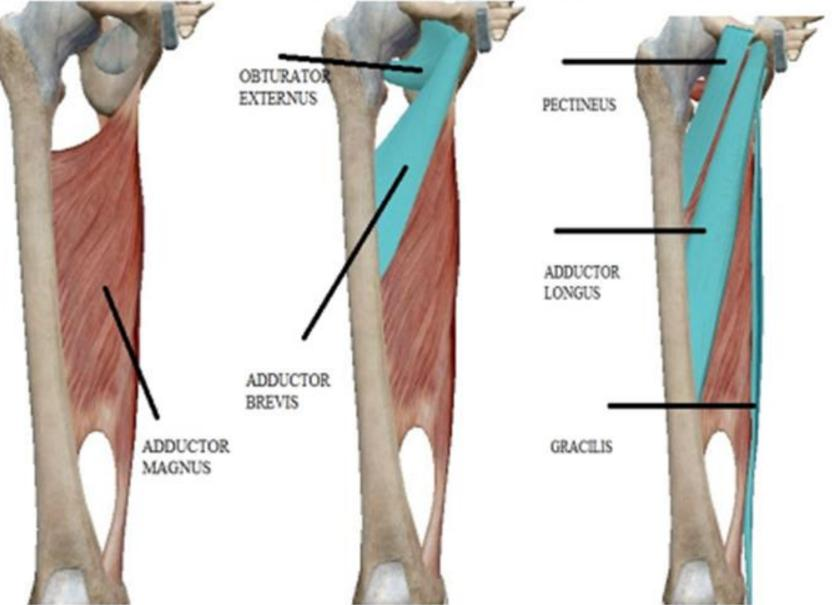

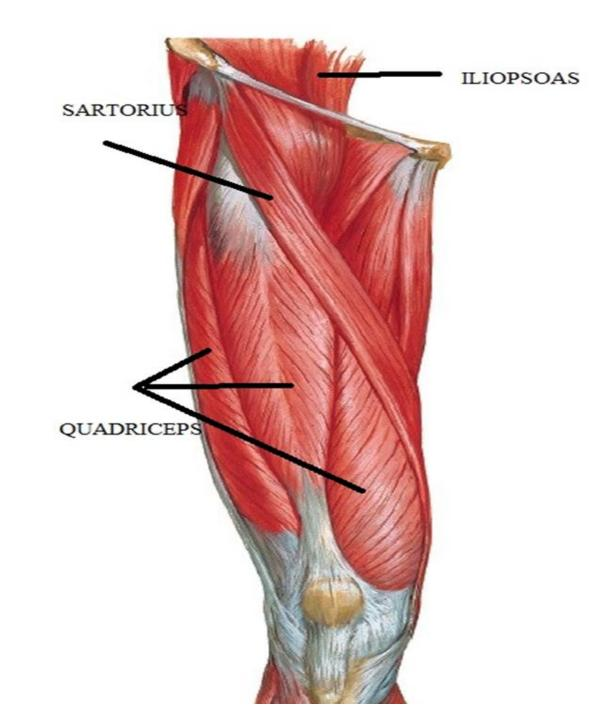

FEMORAL TRIANGLE

DEF. & SITE:

Tissue space in upper 1 /3 of thigh just below inguinal lig.

BOUNDARIES:

- Base : inguinal lig.
- Lateral: medial border of sartorius
- Medial: medial border of adductor longus
- Apex :overlapping of sartorius on adductor longus where it continues with adductor canal below Floor :
- -ilio psoas
- -pectineus
- -adductor longus

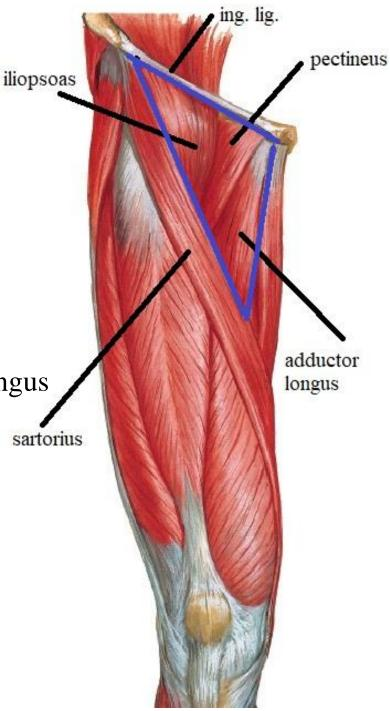

FEMORAL TRIANGLE

BOUNDARIES:

Roof :

-skin

-superficial fascia

-deep fascia: show saphenous opening.

CONTENTS : from medial to lateral

1-deep inguinal LNs

- 2-femoral V. & its tributaries
- 3-femoral art. & its branches
- 4-femoral sheath around upper parts of femoral vs
- 5-femoral br. of genitofemoral n.
- 6-femoral n. & its branches
- 7-lateral cu. n. of thigh

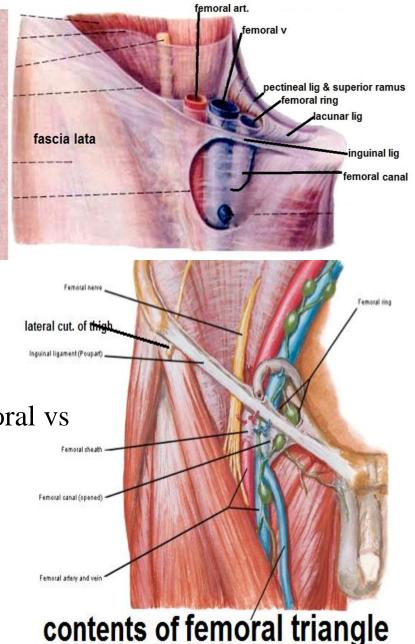

FEMORAL SHEATH

DEF.: fascial sheath around upper 1 inch of femoral vessels **FORMATION:**

Ant. Wall : prolongation of fascia transversalis of abdomen Post. Wall : prolongation of fascia iliaca of abdomen

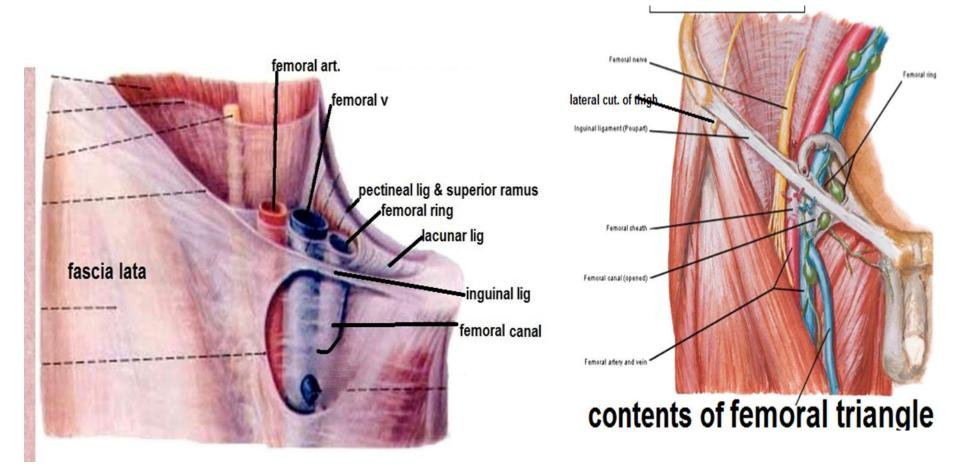

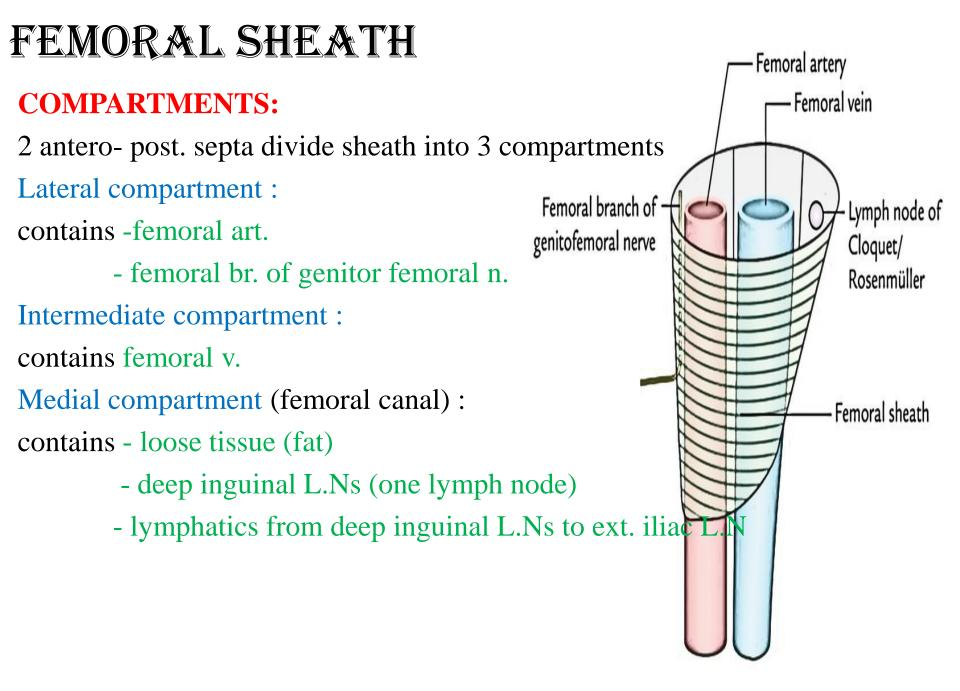

FEMORAL CANAL

DEF : tissue space in the medial compartment of femoral sheath **SHAPE:** conical canal with

Apex : downward & is closed by blending of its

walls with adventitia of femoral v.

Base :- upward, called femoral ring that is continuous with abdominal cavity & normally is closed by ext. peritoneal fat (femoral septum)

- boundaries ant. : inguinal lig.
 post. : pectineal lig.
 medial : lacunar lig.
 - lateral : femoral v.

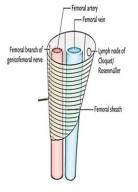

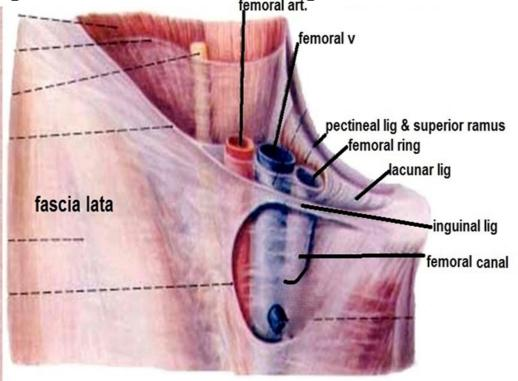

FEMORAL CANAL

CONTENTS : see before

VALUE: give a space for distention of femoral vein during exercise

SIGNIFICANCE : May give passage for femoral hernia

direction of hernia:

downward in the canal then

forward through saphenous opening

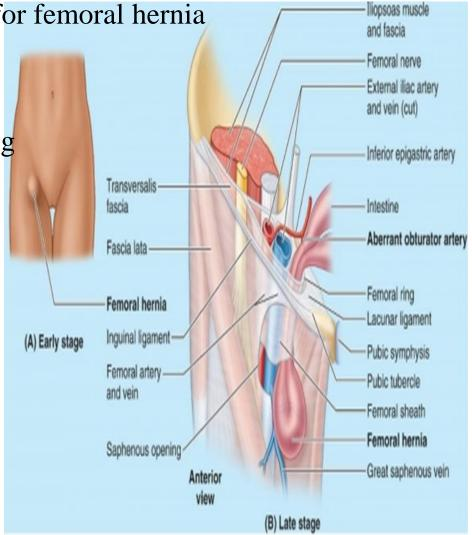

ADDUCTOR CANAL (SUB SARTORIAL, HUNTER'S CANAL)

DEF &SITE: tissue space in middle 1 3 of medial side of thigh **SHAPE & BOUNDARIES :** Δ in cut section with

Anterolateral wall:

vastus medialis & covering fascia

Post. Wall (floor):

adductor longus ,magnus & covering fascia

Anteromedial wall (roof):

sartorius & underlying fascia

Upper end:

apex of femoral Δ where the canal continues with femoral Δ

Lower end:

adductor opening(hiatus) where the canal continues with popliteal fossa

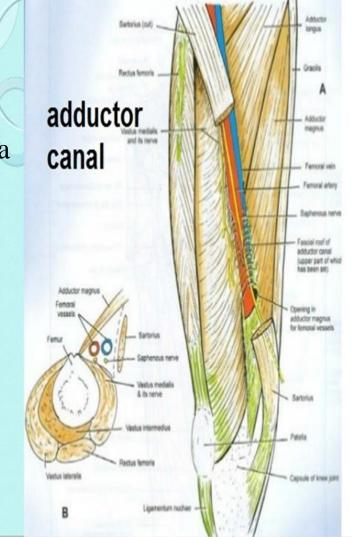

ADDUCTOR CANAL

CONTENTS :

- 1-femoral art : (terminal part)
- 2-femoral v :
- 3-descending genicular art.:
- 4-deep lymph vessels:
- 5-saphenous n. :
- 6-n. to vastus medialis:
- 7-terminal part of obturator nerve





