THROMBOSIS

Eman kreishan, M.D 8-12-2021.

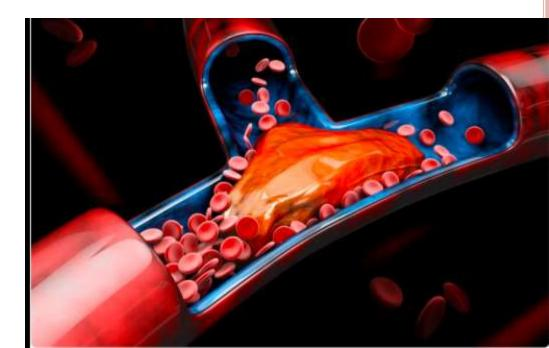

Major Components of Hemostasis

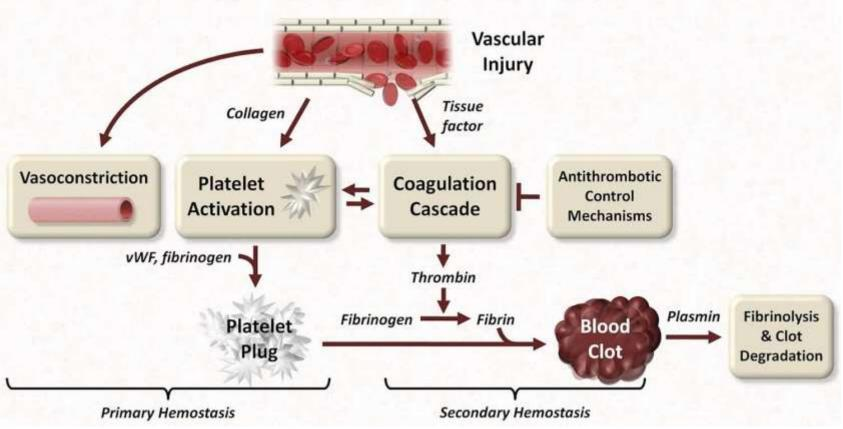

THROMBOSIS

• **Thrombosis** is the formation of a blood clot, known as a thrombus, within a blood vessel.

- The primary abnormalities that lead to intravascular thrombosis are:
- ✤ (1) endothelial injury.
- ♦ (2) stasis or turbulent blood flow.
- (3) hypercoagulability of the blood

≻(the so-called "Virchow triad")

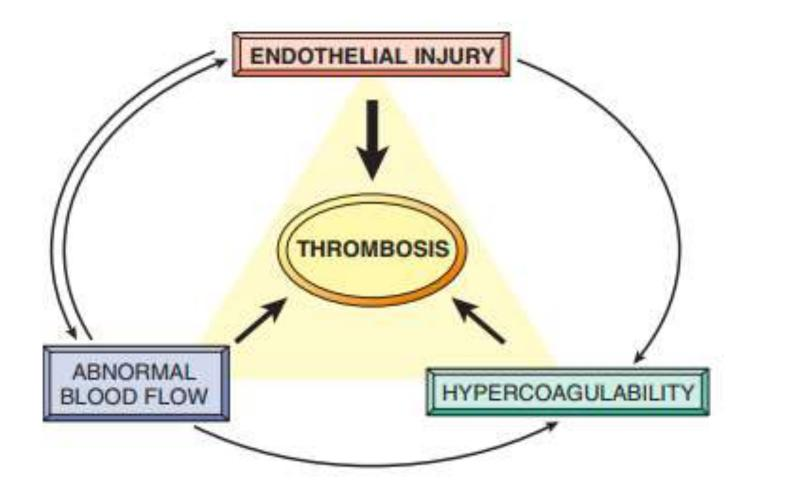

1. ENDOTHELIAL INJURY

- Endothelial injury leading to platelet activation.
- cardiac and arterial clots are typically rich in platelets.
- Endothelial injury may be caused by:
- > physical injury.
- infectious agents.
- inflammatory mediators.
- metabolic abnormalities, such as hypercholesterolemia or homocystinemia,
- ▹ toxins absorbed from cigarette smoking.

severe endothelial injury may trigger thrombosis by exposing VWF and tissue factor

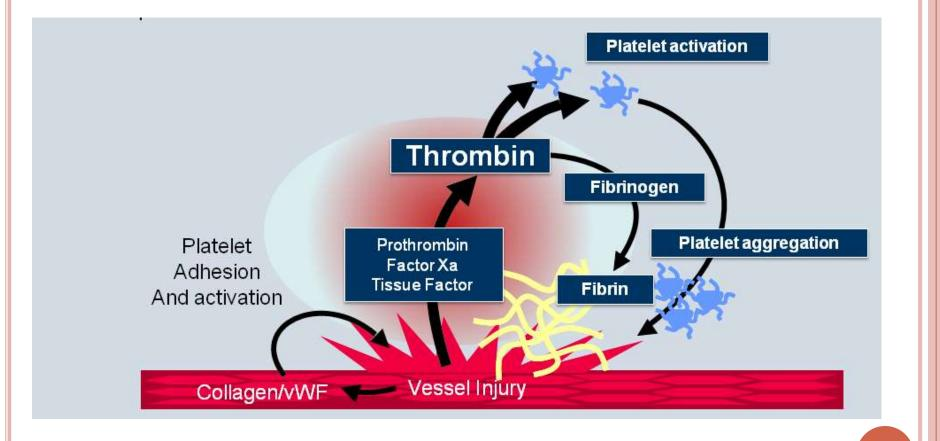

- Endothelial injurythat's mean:
- > platelet activation: exposed VWF, TF.
- > Endothelial dysfunction : <u>prothrombotic endothelium</u>.
- > Procoagulant changes:
- thrombomodulin, thrombin

Anti-fibrinolytic effects:
Plasminogen activator inhibitors (PAI).
t-PA.

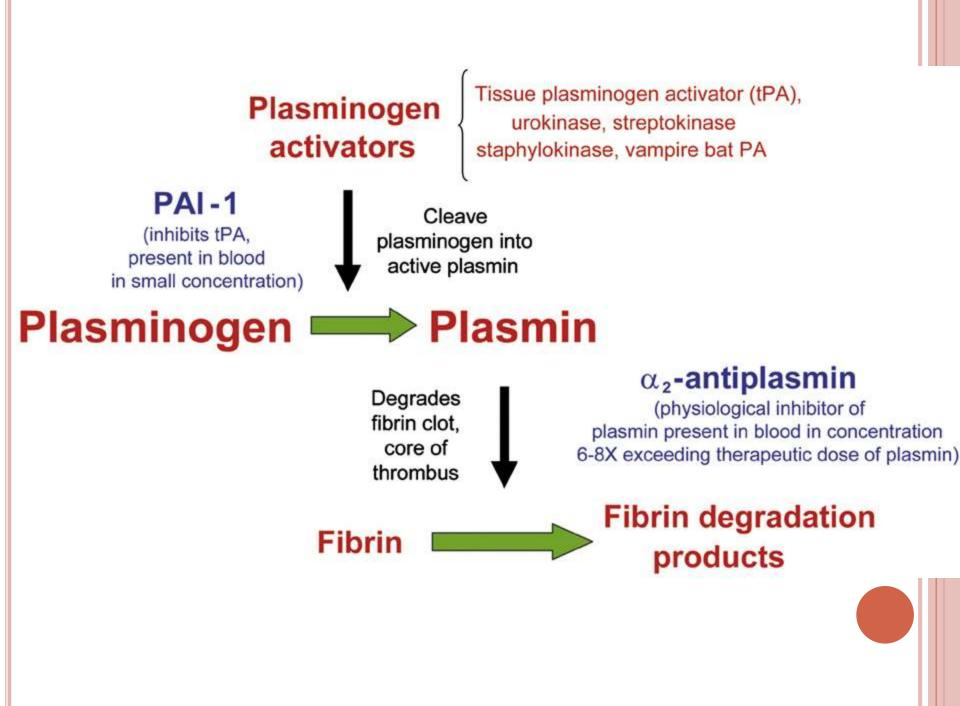

2. Abnormal Blood Flow

• Stasis is a major factor in the development of venous thrombus.

• stasis and turbulence have the following effects:

- Stasis allows platelets and leukocytes to come into contact with the endothelium when the flow is sluggish.
- Stasis also slows the washout of activated clotting factors and impedes the inflow of clotting factor inhibitors.

- Normally laminar, with the blood components arranged in layers
- The plasma forms the outer layer & slides smoothly along the endothelium
- Blood cells form the 'axial' layer in the centre of the blood stream
- This allows the blood to flow smoothly, layers slide over each other, axial part moves fastest.

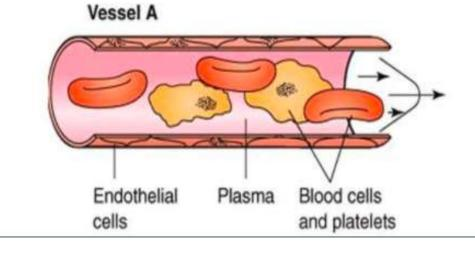

- When we take a blood pressure the sounds we here are caused by turbulent flow of blood
- Turbulent flow -caused by change in vessel diameter, increase in velocity, & low blood viscosity

Vessel B

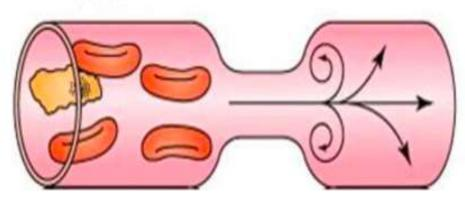

- <u>Turbulent and static blood flow contributes to</u> <u>thrombosis in a number of clinical setting:</u>
- 1. Ulcerated atherosclerotic plaques.
- 2. aortic aneurysms create local stasis and consequently are fertile sites for thrombosis

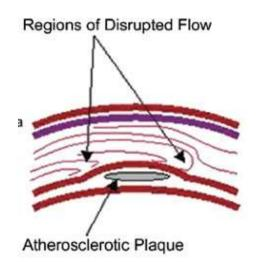

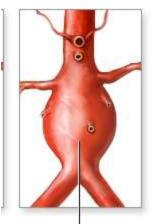

Aorta with large abdominal aneurysm

- 3. Hyperviscosity syndromes (such as polycythemia vera)increase resistance to flow and cause small vessel stasis.
- 4. sickle cell anemia:
- The deformed red cells in cause vascular occlusions.

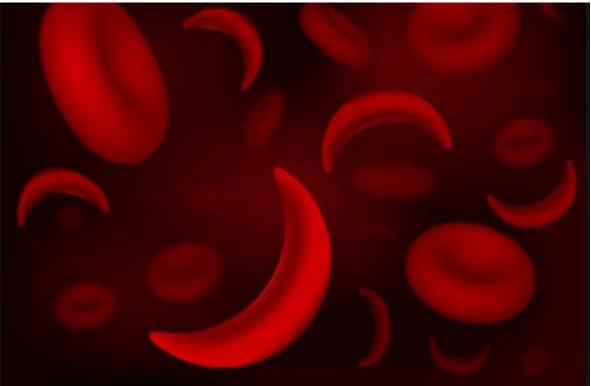

3. Hypercoagulability

• Hypercoagulability refers to an abnormally high tendency of the blood to clot, and is typically caused by alterations in coagulation factors.

• Is an important underlying risk factor for venous thrombosis

- The alterations of the coagulation pathways that predispose affected persons to thrombosis can be divided into:
- > Primary (genetic):
- $\boldsymbol{\ast}$ mutations in the factor V .
- elevated levels of homocysteine *
- > secondary (acquired) disorders:
- oral contraceptive.
- Pregnancy**.
- Cancers***.

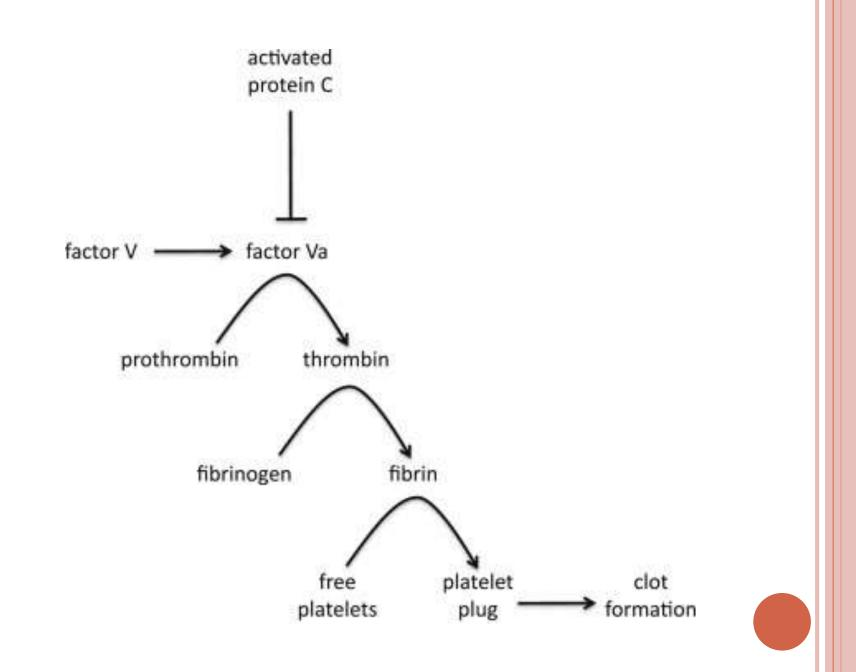

• Among the acquired thrombophilic states, two are particularly important clinical problems and deserve special mention:

- 1. Heparin-induced thrombocytopenia (HIT) syndrome:
- occurs in patients treated with unfractionated heparin.
- It is marked by the development of autoantibodies that bind complexes of heparin and platelet membrane protein (platelet factor-4).
- Its resulting in platelet activation, aggregation, and consumption (hence thrombocytopenia), as well as causing endothelial cell injury.

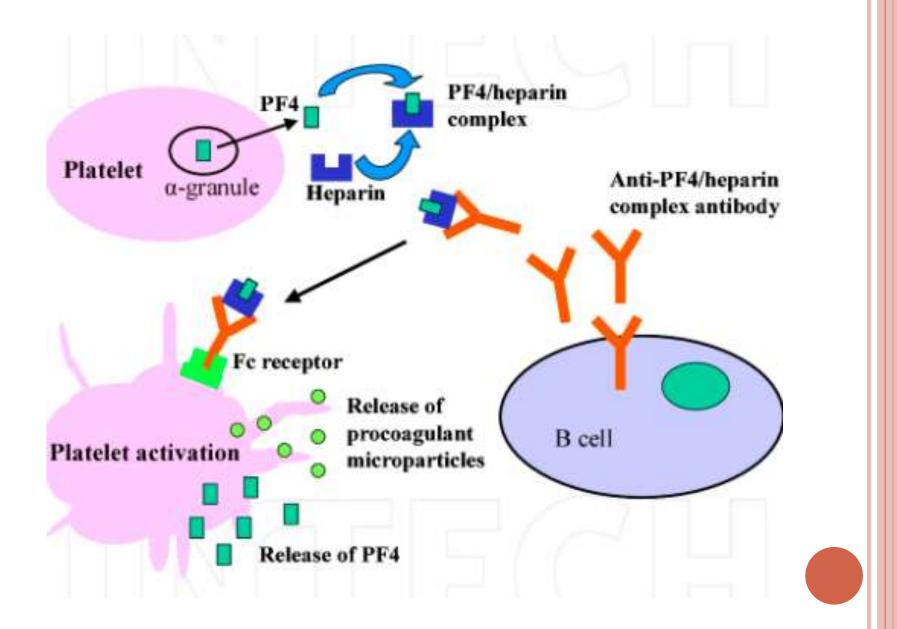

- 2. Anti-phospholipid antibody syndrome:
- Acquired antibodies against phospholipid protein complexes.
- Suspected antibody targets include β2-glycoprotein I, a plasma protein that associates with the surfaces of endothelial cells, trophoblasts, and prothrombin
- clinical manifestations, including :
- recurrent thromboses.
- ▹ repeated miscarriages.
- cardiac valve vegetations.
- > thrombocytopenia

• Depending on the vascular bed involved, the clinical presentations can include:

- pulmonary embolism (following lower extremity venous thrombosis).
- pulmonary hypertension (from recurrent subclinical pulmonary emboli)
- Stroke.
- bowel infarction.
- renovascular hypertension.

MORPHOLOGY

• Thrombi can develop anywhere in the cardiovascular system.

• Arterial or cardiac thrombi typically arise at sites of endothelial injury or turbulence.

• venous thrombi characteristically occur at sites of stasis.

• Mural thrombi:

• Thrombi occurring in heart chambers or in the aortic lumen

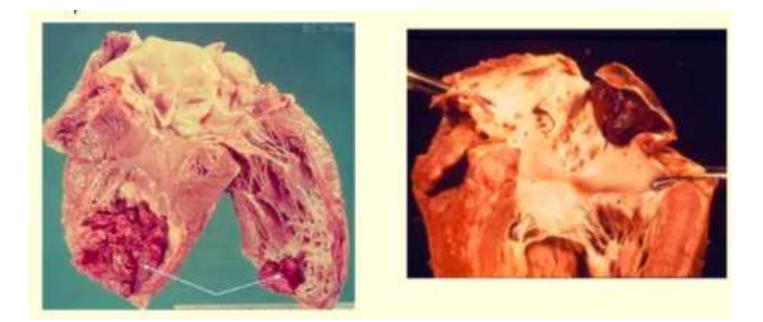

*Arterial thrombi are frequently occlusive. They are typically rich in platelets

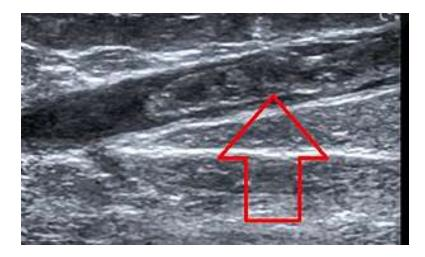

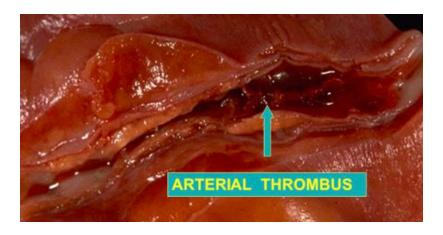

VENOUS THROMBI (PHLEBOTHROMBOSIS):

- they frequently propagate some distance toward the heart, forming a long cast within the vessel lumen that is prone to give rise to emboli.
- they tend to contain more red cells.

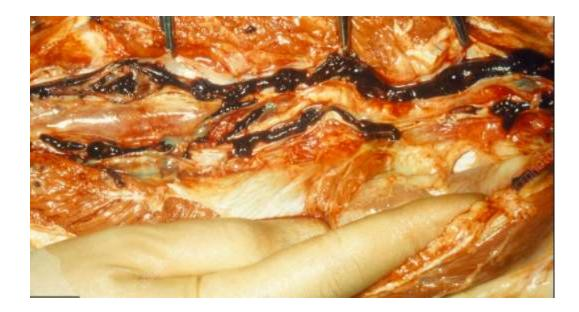

- Vegetations: Thrombi on heart valves, divided into:
- infective endocarditis: Infective thrombotic masses
- > nonbacterial thrombotic endocarditis: Sterile vegetations.
- LibmanSacks endocarditis:
- > Sterile, occur in the systemic lupus erythematosus.

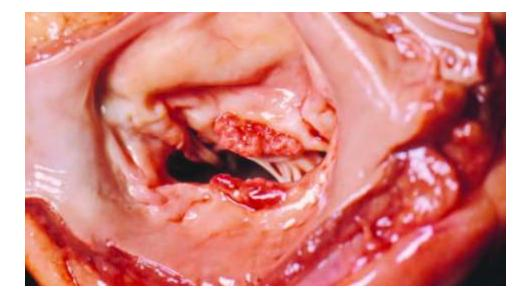

- Thrombi can have grossly (and microscopically) apparent laminations called lines of Zahn; these represent
- pale platelet and fibrin layers alternating with darker red cell—rich layers.

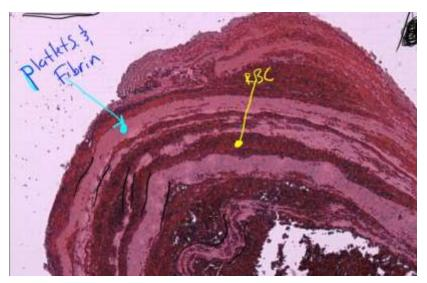

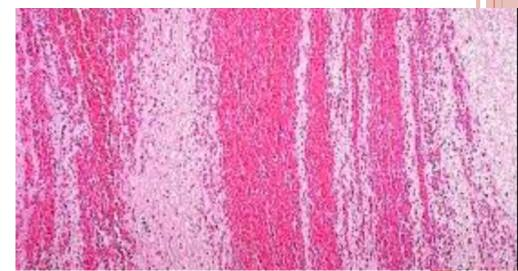

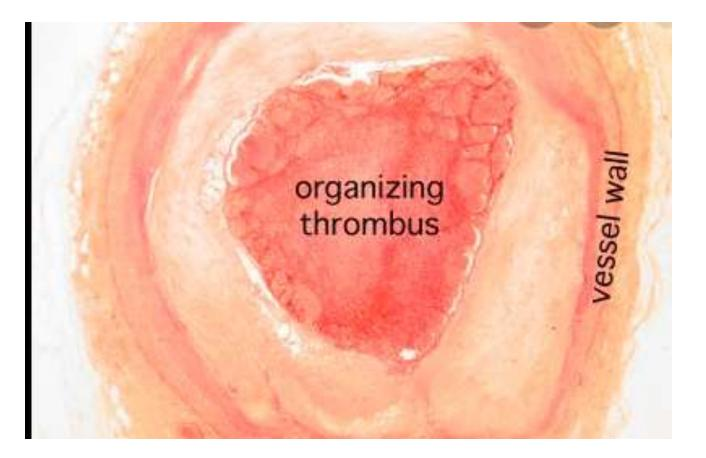

FATE OF THE THROMBUS

- 1. Propagation: The thrombus enlargment.
- 2. Embolization: transported in the vasculature.
- 3. Dissolution: shrinkage and complete dissolution.
- 4. Organization
- ingrowth of endothelial cells, smooth muscle cells, and fibroblasts.
- 5. Recanalization: capillary channels are formed create canal along the length of the thrombus, thereby reestablishing the continuity of the original lumen.

CLINICAL FEATURES

- 1. Venous Thrombosis (Phlebothrombosis) Pain.
- local congestion and swelling from impaired venous outflow.
- varicose ulcers.
- rarely embolize.

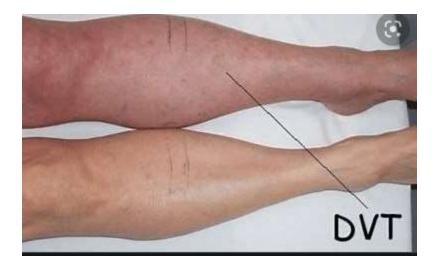

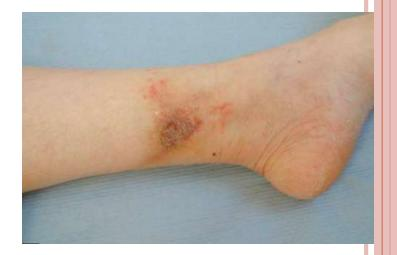

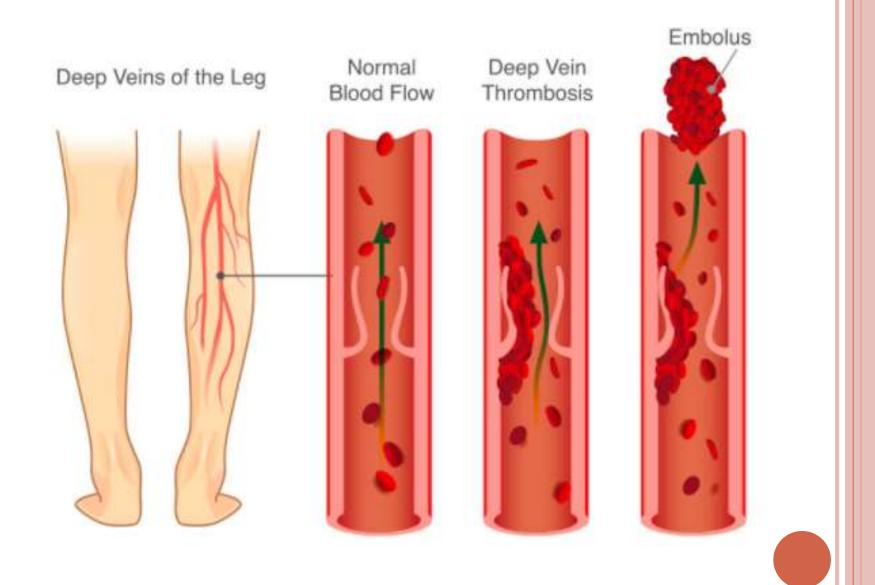

- 2. Arterial and Cardiac Thrombosis;
- Atherosclerosis is a major cause of arterial thromboses because it is associated with the loss of endothelial integrity and with abnormal blood flow.
- Both cardiac and aortic mural thrombi are prone to embolization. The brain, kidneys, and spleen are particularly likely targets because of their rich blood supply.

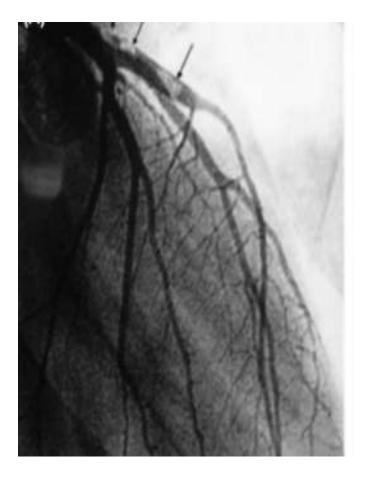

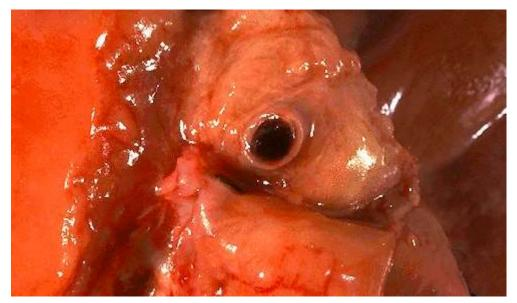

thrombosis of a coronary artery

Massive thrombosis (*arrows*) from distal portion of left main coronary artery

DISSEMINATED INTRAVASCULAR COAGULATION (DIC)

• DIC is widespread thrombosis within the microcirculation that may be of sudden or insidious onset.

- DVT = widespread microvascular thrombosis + fibrinolytic mechanisms activation.
- DVT consumes platelets and coagulation proteins (hence the synonym consumptive coagulopathy).

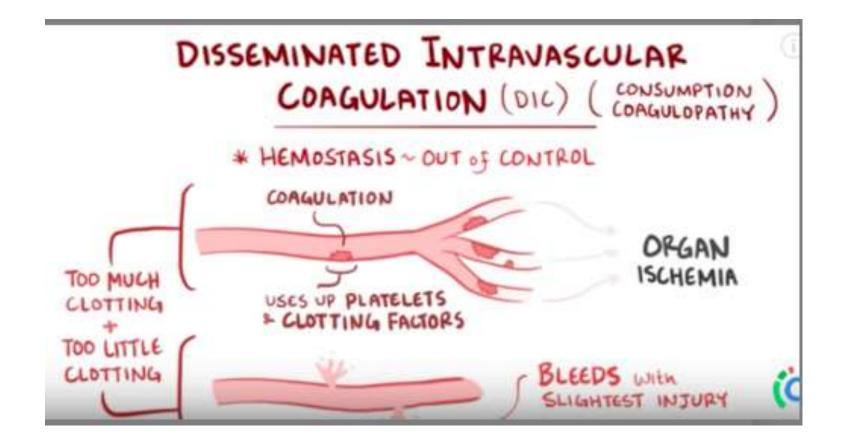

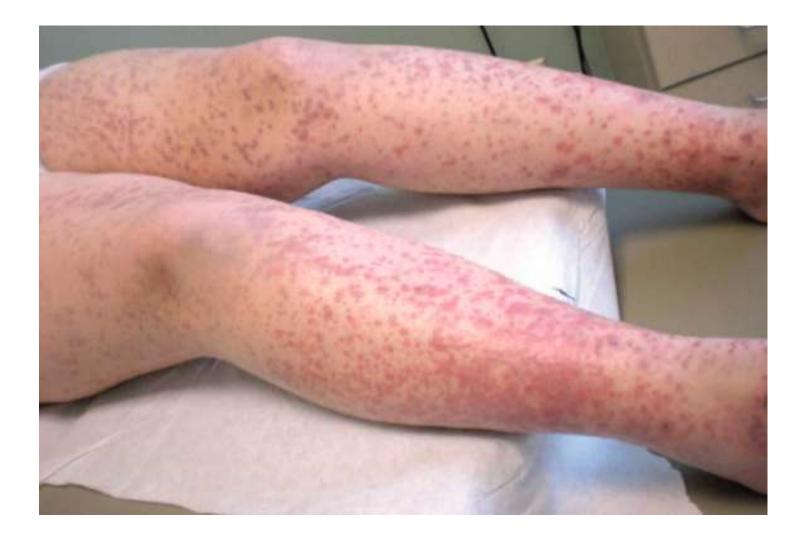

Excessive hemorrhage (Bruising, petechiae).