Introduction to The digestive system 2021 Professor Dr. Hala El-mazar



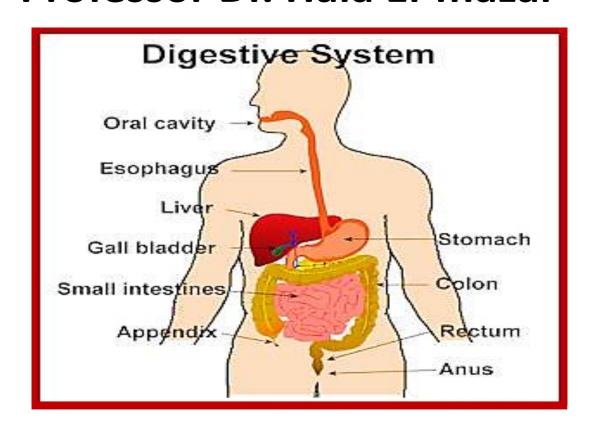

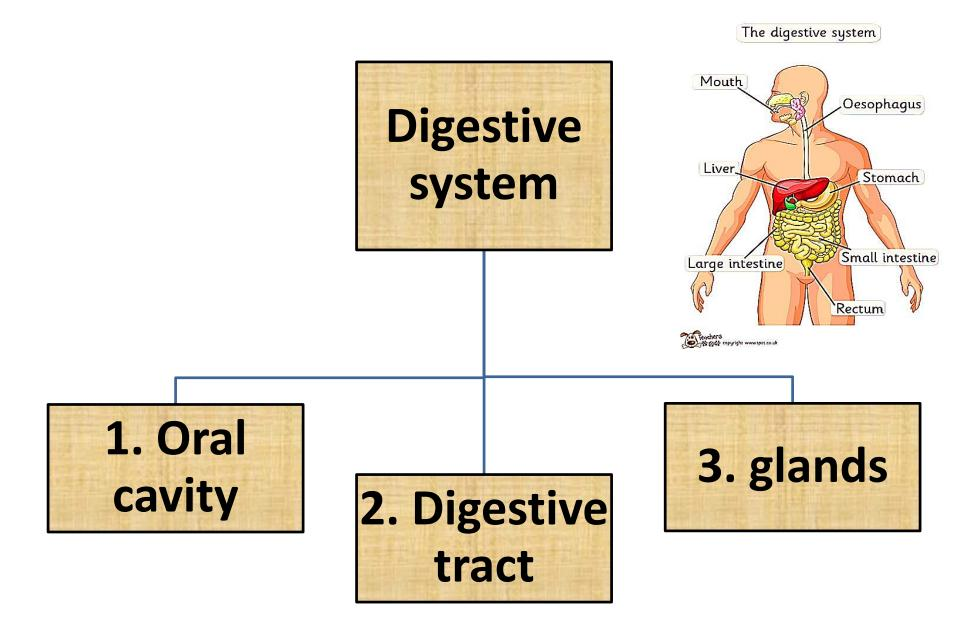

The digestive system includes the following parts:

The oral cavity (lips, tongue, teeth & salivary glands)

The alimentary canal (9- 10 meter)
 (esophagus, stomach, small/ large intestine & anal canal)

The associated glands (liver, pancreas)

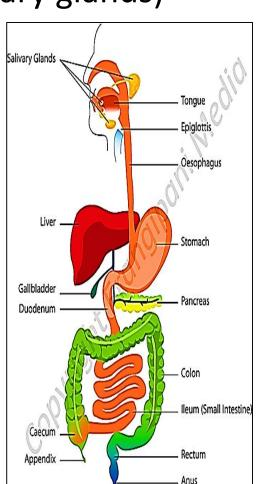

Function of digestive system:

Ingestion & fragmentation of food......oral cavity

Digestion..... oral cavity, salivary glands, stomach, small intestine, liver & pancreas

 Absorption..... small intestine (food) & large intestine (water)

Elimination of waste products..... anal canal

The mouth (oral, buccal) cavity

contains:

- Lips
- Tongue
- Gingiva
- The teeth

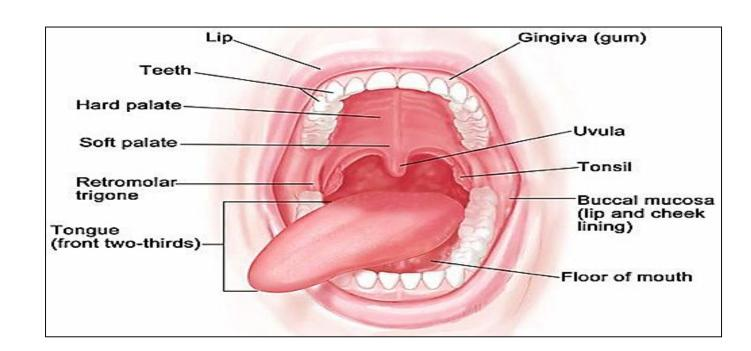

- Hard and soft palates form roof of mouth.
- Salivary glands (3 pairs) & their ducts
- Ends by pharynx

The lining of The oral cavity is called <u>mucous membrane</u> which is formed of 2 layers:

A- Epithelium:

Stratified squamous
 (Keratinized or non-keratinized)

B- Lamina propria:

formed of dense C.T. & contains **minor salivary glands**B.V. & lymphatics , nerves

Lamina propria

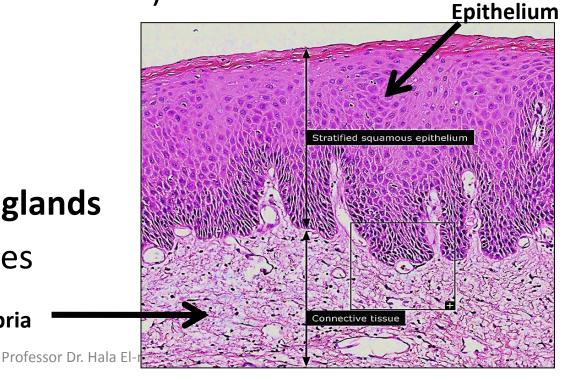

Mucous Membrane

The lips Labial.....

A- outer surface covered by skin

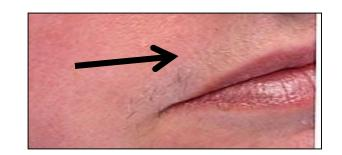

B- inner surface covered by mucus membrane

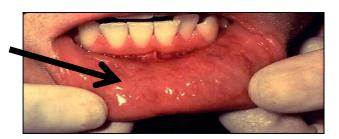

C- Lip margin (red margin)

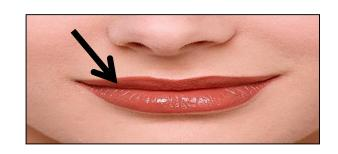

D- The inside of the lips contains bundles of striated voluntary muscle orbicularis oris + dense fibro-elastic C.T.



Professor Dr. Hala El-mazar

Structure of lip:

1- Outer surface: covered with thin skin

keratinized stratified squamous epithelium

contains hair follicles, sebaceous, & sweat glands

2- Inner surface: covered by mucous m

A) Non- keratinized stratified squamous

B) Lamina propria: loose C.T.,

contains B.V., lymphatic's, nerves

labial glands *

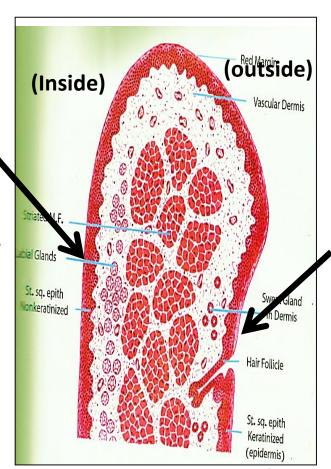

C- Red margin of lip: covered with modified skin:

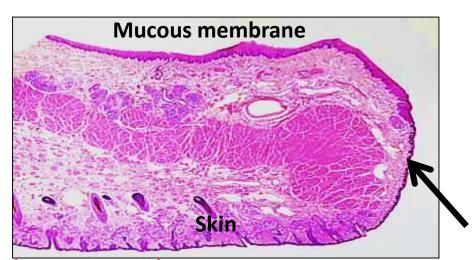

1- Thin

less keratinized, No hair follicles, No sebaceous or sweet

glands.

2- Transparent: Red due to the reflection of the underlying *B.V.*

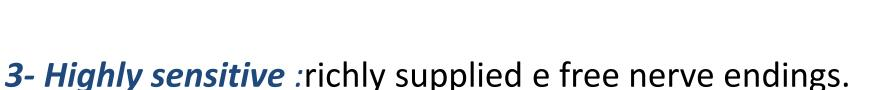

The lip margin (vermillion) represent the change in the epidermis from highly keratinized facial skin to less Keratinized labial skin. richly supplied with free nerve endings. So it is *highly sensitive*.

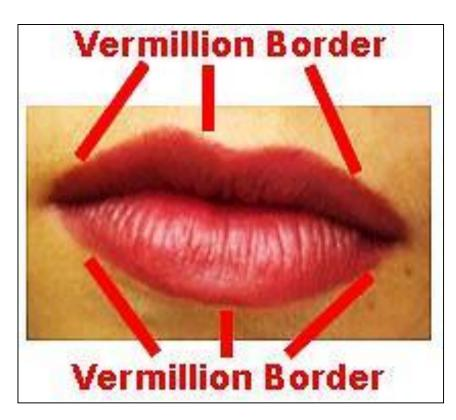

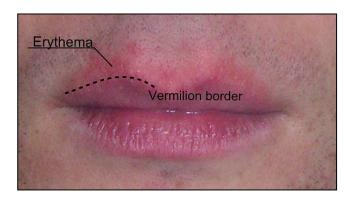

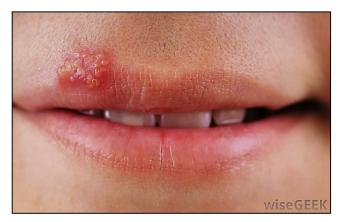

The tongue

Function of tongue:

- Taste: contains taste receptors
- Mastication
- Formation of Bolus
- Swallowing
- Speech
- Suckling in babies



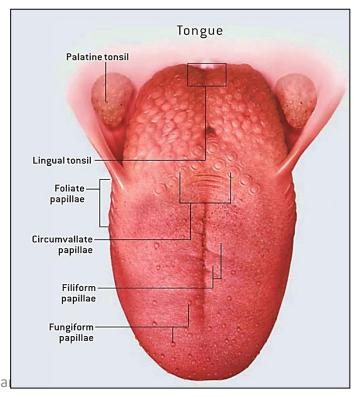

The tongue lingual......

It has:

1- dorsal (upper) surface:

Rough, has lingual (tongue) papillae

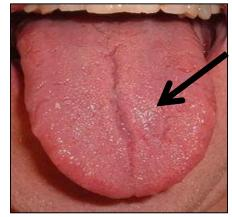

(Dorsal surface)

•Covered e partially keratinized stratified squamous epith.

2- ventral surface:

- Smooth, vascular
- Covered e non- keratinized st. squ. Epith

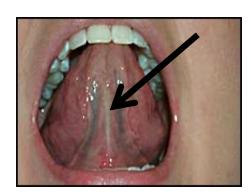

(Ventral surface)

3- Inside of tongue:

Contain bundles of **striated voluntary muscles** running in different directions & CT containing small **salivary glands.**Professor Dr. Hala El-mazar

{Dorsal (upper) surface} Str. Sq. epith Lingual Papillae Longitudinal_ Striated Corium Transverse Muscle F. Vertical --Superior longitudinal Palatoglossus -Vertical -Transverse Styloglossus -Intrinsic Extrinsic - Inferior longitudinal muscles muscles BL. Vessel Nerve Hyoglossus Str. Sq. epith Septum Corium Genioglossus Lingual Glands Duct {Ventral (lower) surface} Tongue (L.S.)

Structure of the tongue

The dorsum of the tongue is divided by a V- shaped groove called Sulcus terminalis

- It divides the tongue into:
- body (anterior 2/3)
- base (posterior 1/3)

- Ant 2/3 contains lingual papillae
- Post 1/3 contains lingual tonsil

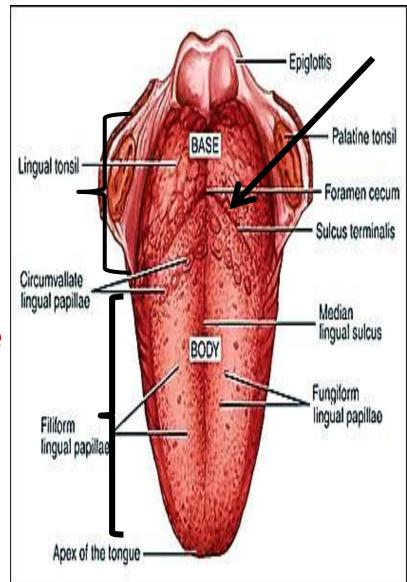

- The ventral surface of tongue is covered e mucous membrane loosely attached to underlying C.T.
- Contains NO papillae,
- Lingual glands are embedded in muscles of ventral surface

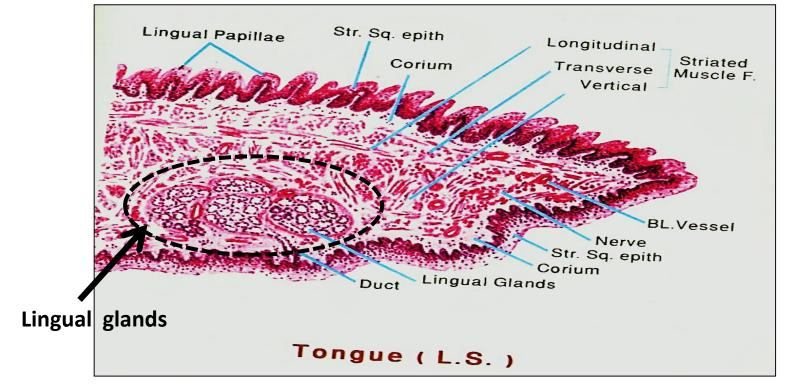

Tongue (lingual) papillae

> Little projections on dorsal surface & sides of the tongue

> Formed of C.T. Core covered by partially keratinized

stratified squamous epithelium

- Lingual papillae are 4 types:
- 1. Filiform papillae
- 2. Fungiform papillae
- 3. Circumvallates papillae
- 4. Foliate papillae

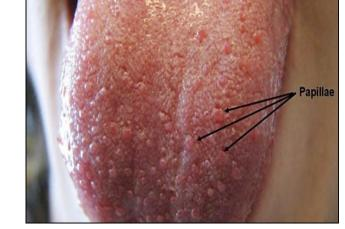

(Dorsal surface of tongue showing lingual papillae)

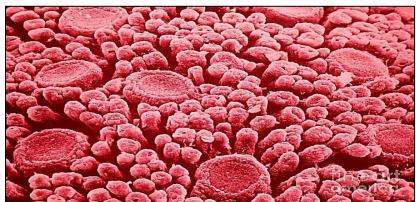

Lingual papillae:

There are 4 Types:

1. Filiform papillae

2. Fungiform papillae

3. Circumvallate papillae

4. Foliate Papillae

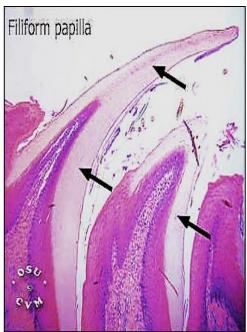

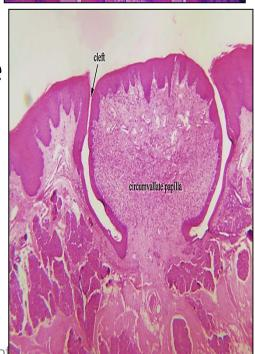

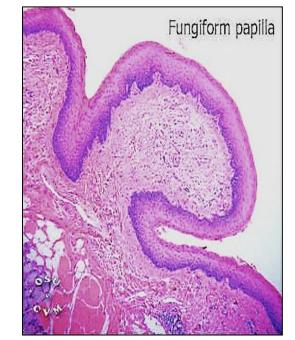

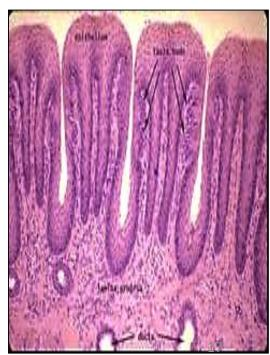

Filiform papillae:

- Conical shape
- contain NO taste buds
- Formed of C.T. core covered e

keratinized stratified squ. epithelium

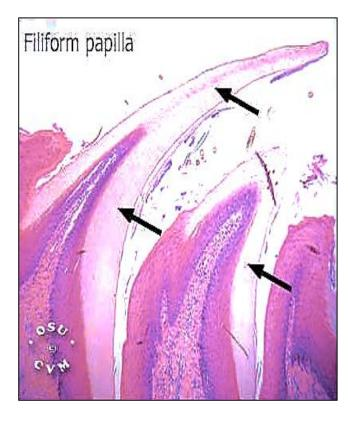

Numerous in # found on ant. 2/3 of tongue

 give the tongue surface a roughness that aids in manipulating foods in the mouth (mechanical papillae)

Fungiform papillae:

- Short , broad , very vascular
- Few in number, found on ant 2/3 of tongue among Filiform papillae
- Taste buds found on the surface of papillae
- Covered with <u>Non- keratinized</u> <u>stratified squamous epithelium</u>
- Red due to presence of many B.V. in underlying C.T.

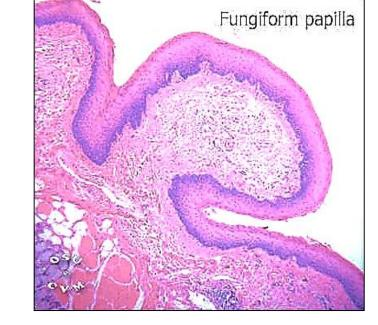

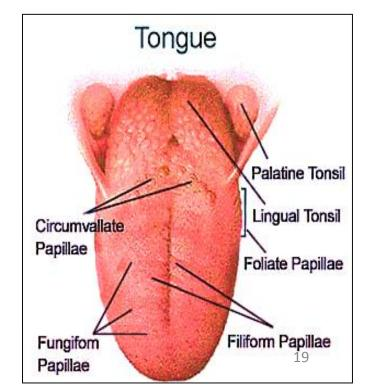

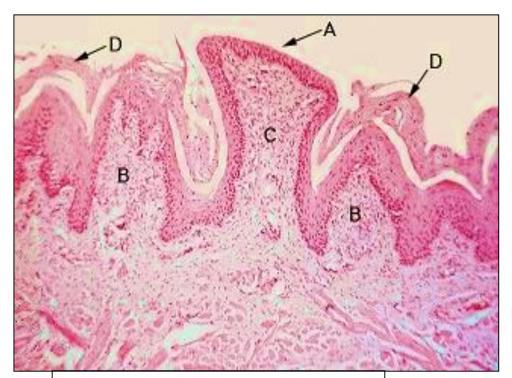

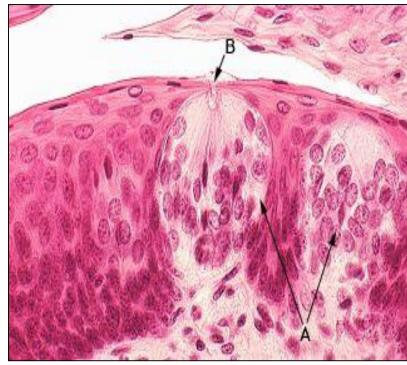

A: fungiform papillae

D: keratinized filiform papillae

B: connective tissue

Taste buds are intraepithelial structure

Circumvallate papillae:

- largest papillae, 8- 12 in number
- Found in front of <u>sulcus terminalis</u>
- They don't project on the surface
- Each one is surrounded e groove (trench)
- Von Ebner's glands (serous salivary)
 Open by duct at base of papillae
- covered e <u>Non- keratinized st.squ.epith</u>
- Taste buds present on the lateral sides of these papillae

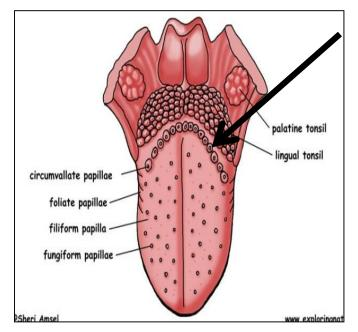

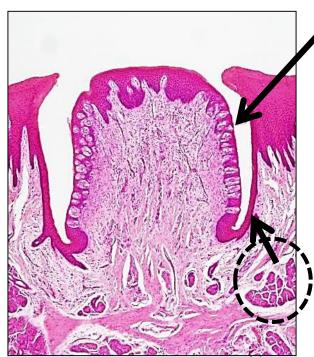

Papillae foliate:

- Each papillae is formed of vertical folds
- Found on sides of tongue
- covered e <u>non- k. stratified squamous epithelium</u>
- Each papillae is separated by groove and contains many taste buds
- This type is at high risk for oral cancer

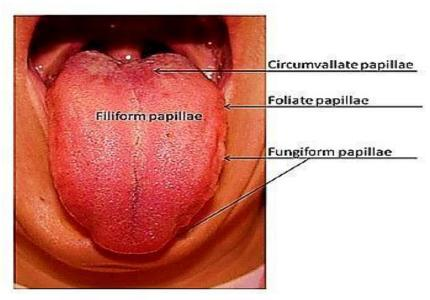

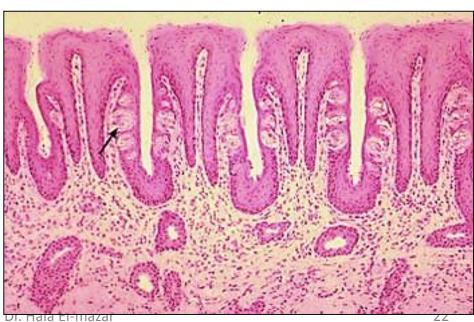

(Different shapes of lingual papillae)

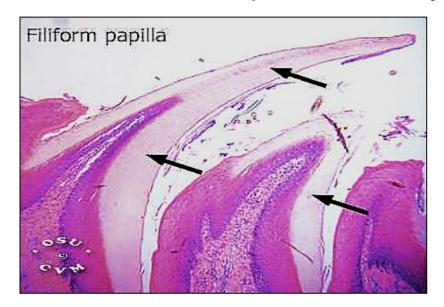

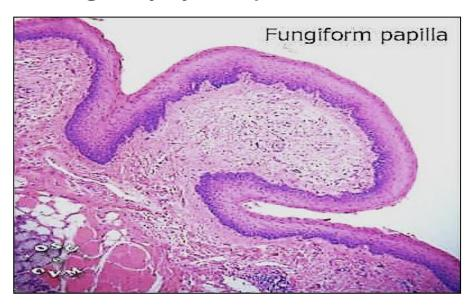

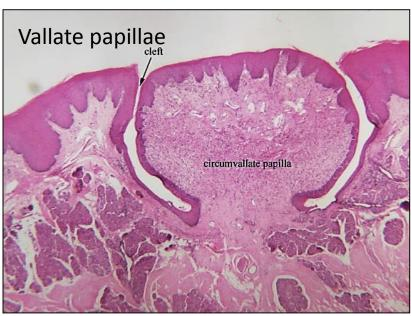

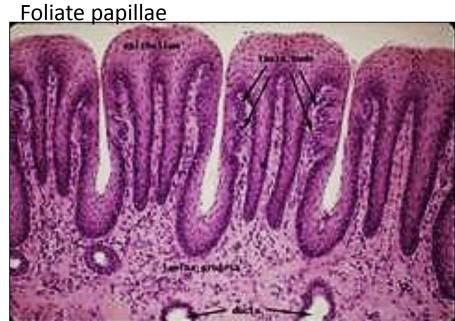

Professor Dr. Haia Ei-IIIazar

73

Taste buds (neuro-epithelium)

Oval structures present on dorsal surface of tongue, in the

epithelium of the lingual papillae

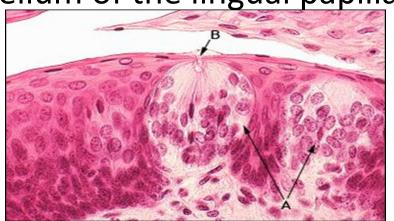

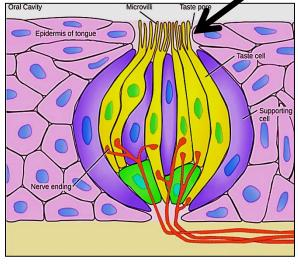

- Each taste bud formed of <u>3 types of cells & taste pore</u> for contact of saliva
- 1- Sensory (taste) cells: tall columnar cells, <u>Central in</u> <u>position</u>, with microvilli (taste hairs) to receive tastants
- 2- Supporting cells
- 3- Basal cells (stem cells): for regeneration

The sensation of taste can be categorized into five basic tastes: sweet, sour, salt, bitter, and umami.

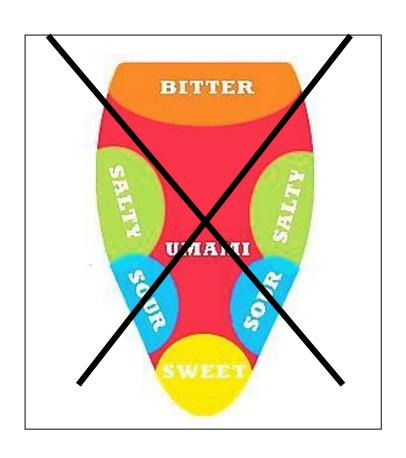



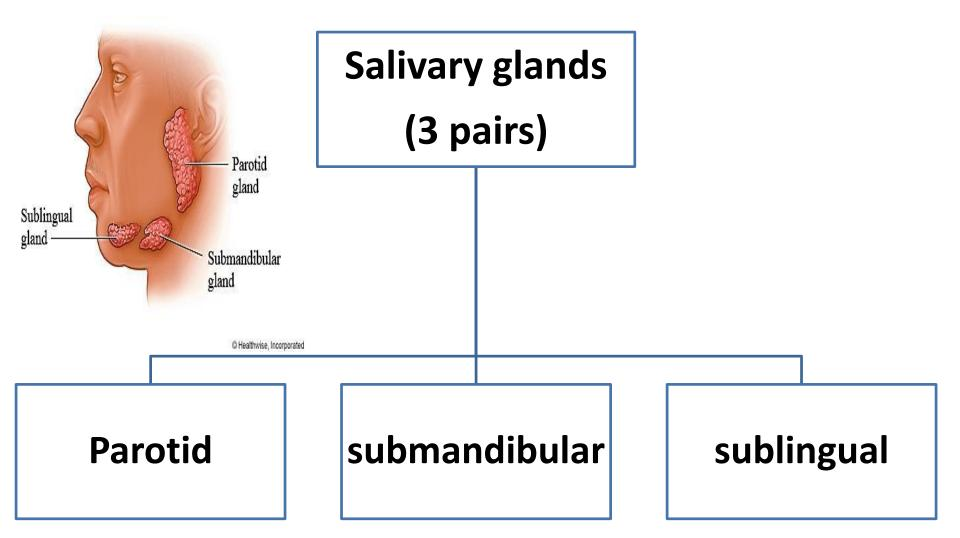

Salivary glands

3 pairs: parotid, sublingual, submandibular

They are <u>exocrine glands</u>

Multicellular glands

- They secrete Saliva
- Saliva may be:
- 1. serous: parotid
- mucous : sublingual

(Blood vessel) (Surface or cavity) (duct) Exocrine Gland: Secretes Endocrine Gland: Secretes Substance Substance onto a Surface, Into the Bloodstream Usually Through a Duct

(Exocrine)

(Endocrine)

3. both: submandibular_{Professor Dr. Hala El-mazar}

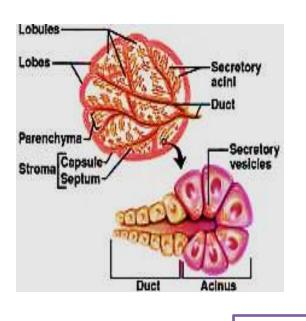

Gland structure

1- stroma

(C.T. frame)

2- Parenchyma

(secretory cells)

Structure of the salivary glands

A- Stroma

C.T. framework supports the gland and transmit the

blood vessels ,nerves, lymphatics, & ducts

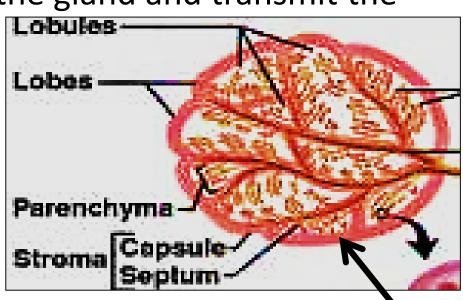

- > It consists of:
- Capsule: covers the gland from outside
- Septa: divide the glands into lobes &lobules
- Reticular network: present in the background of the gland (stained e Ag)

B- Parenchyma

Includes:

- A- Secretory units (salivary acini) → secrete saliva
- B- Duct system → conduct saliva to the mouth cavity

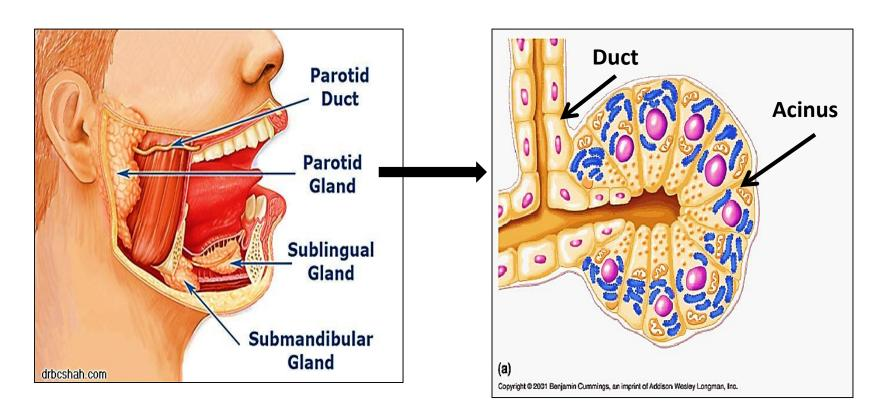

A- Secretory acini

- Group of cells encircling a lumen
- The cells are either:
 - a- secretory cells (serous or mucus)
 - b- non- secretory cells (Myoepithelia)

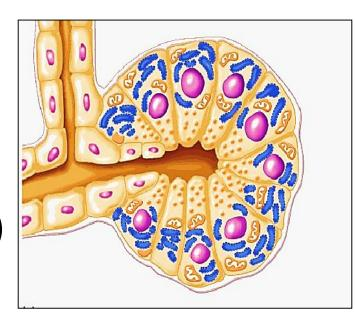

The acini are classified according to the type of secretion into:

- 1. serous
- 2. mucous
- 3. mixed (muco-serous)

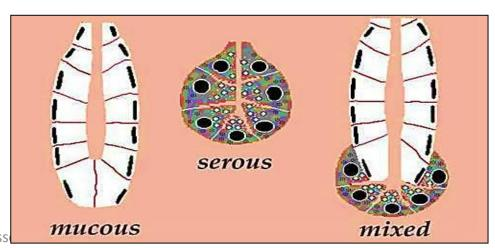

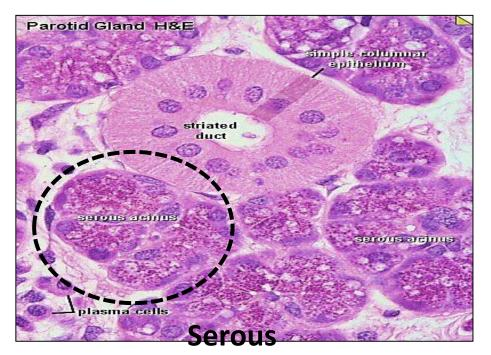

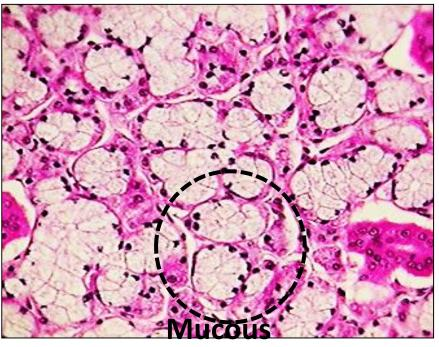

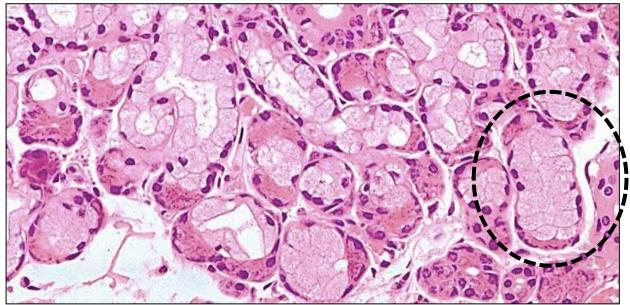

Mixed

Crescent of Gianuzzi (serous demilune):

group of <u>serous cells</u> form a <u>crescent</u>
 at one side of a mucous acinus.

 The serous secretion of these cells reach the lumen of the mucous acinus by passing through intercelluar canlicauli.

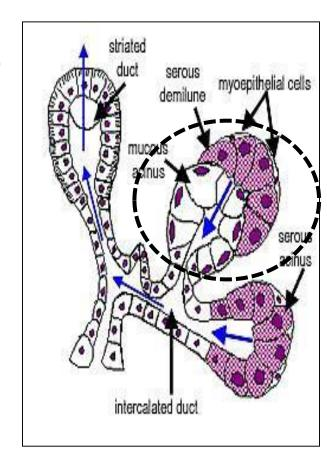

Parotid gland:

Acini: are pure <u>serous</u>

Sublingual gland:

The smallest & the only unecapsulated

Acini: mostly mucous capped

with serous demilunes

Produce mainly mucous

Submandibular gland:

Acini: mixed <u>serous</u> & <u>mucous</u>

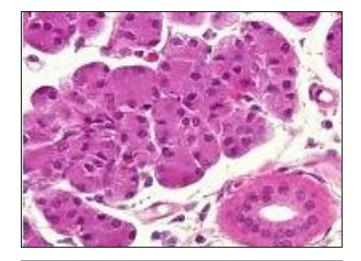

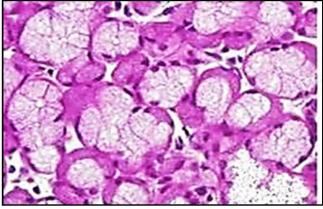

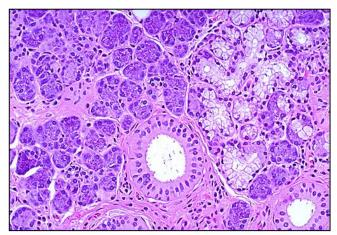

2- The Gastro- intestinal tract

Composed of:

- Esophagus
- Stomach
- Small intestine
- Large intestine
- Anal canal

GIT is a <u>tube</u>, its wall made of <u>4 layers</u>
Some modifications occur along its length

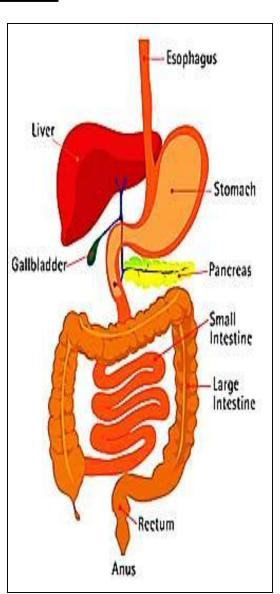

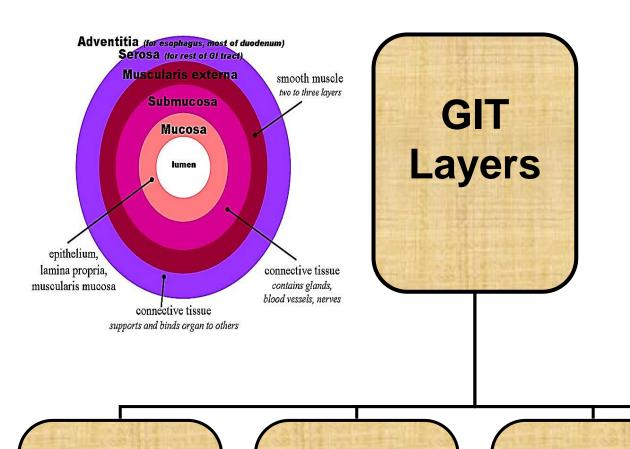

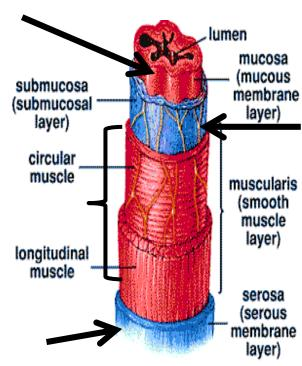

1. Mucosa

2. Submucosa 3.
Musculosa
muscularis
externa)

4. Serosa Or Adventitia

Professor Dr. Hala Fl-mazar

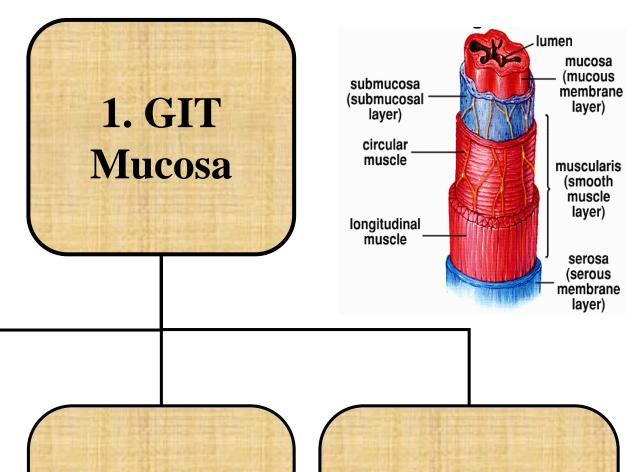

1.Epithelium
Simple columnar
Except esophagus &
anal canal..?

2.Lamina propria
Loose CT
Mucous glands
Lymphatic nodules

3.Muscularis mucosa
Layer of smooth ms.
produce
folds of mucosa

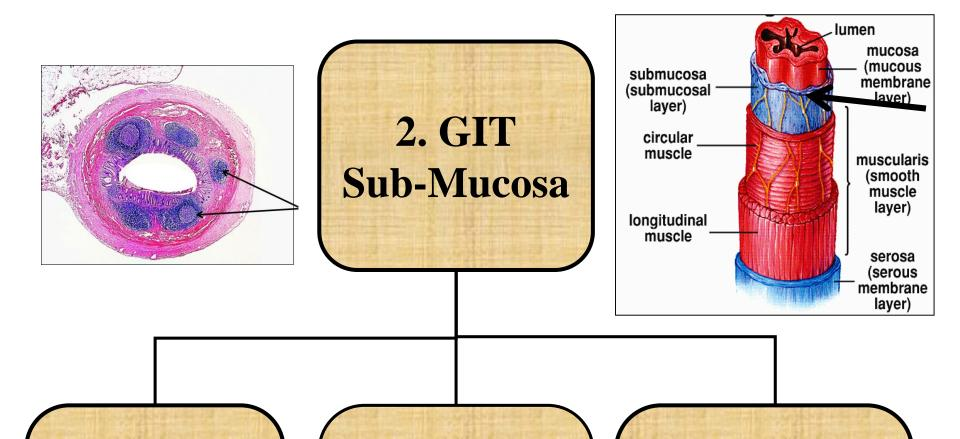

Dense irregular CT

May contain
Mucous glands
Lymphatic nodules

Meissner's plexus (autonomic ganglia)

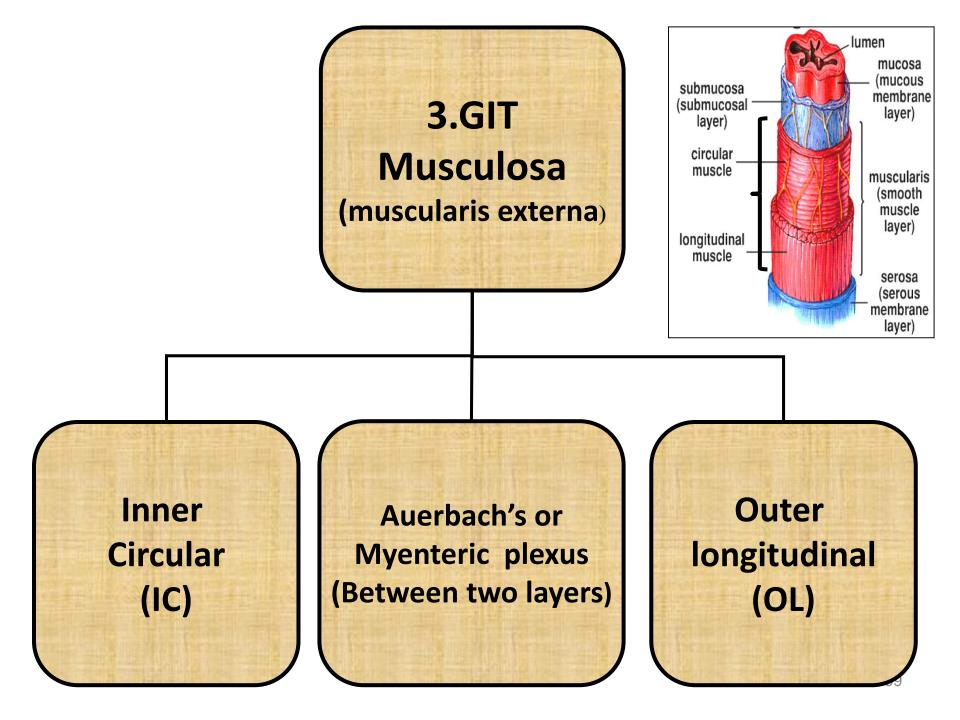

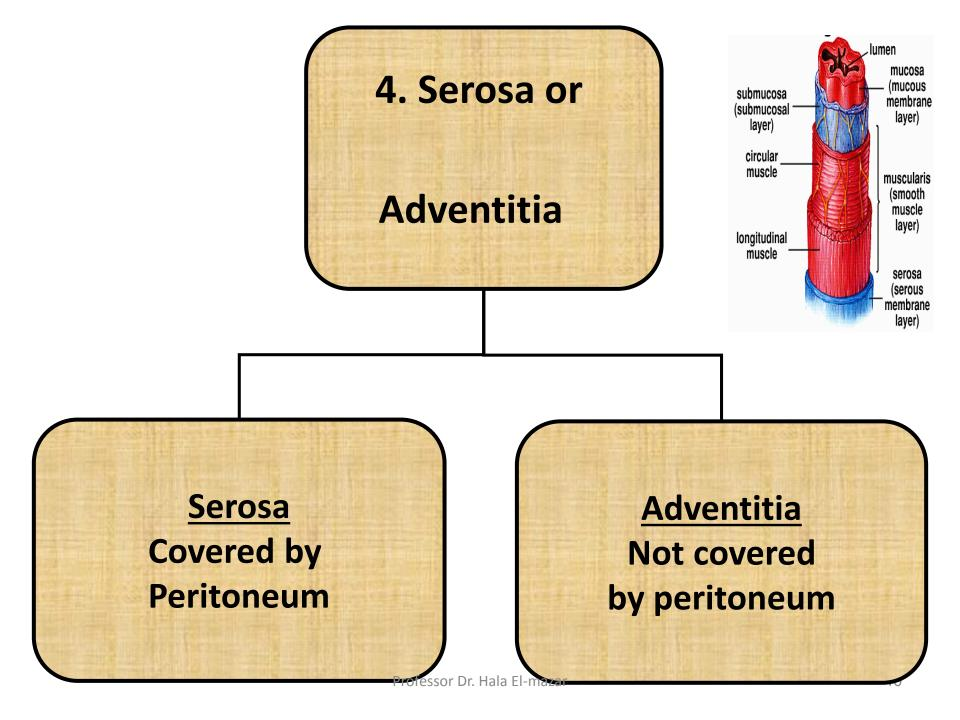

The esophagus

Muscular tube connects the pharynx with stomach,

transport food

Its wall consists of 4 layers:

Mucosa

Submucosa:

Musculosa

Adventitia

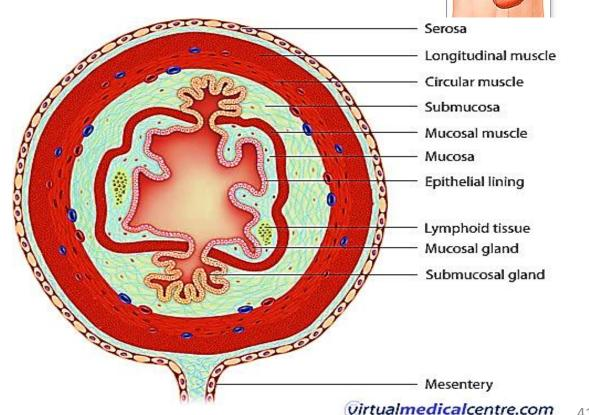

Esophagus

Stomach

Esophagus

Mucosa

Epithelium: thick layer of non-keratinized stratified Squamous epithelium

Submucosa: C.T. contains BV,
 & esophageal mucous glands

• Musculosa: upper 1/3 striated, lower 1/3 smooth ms. middle 1/3 mixture of both

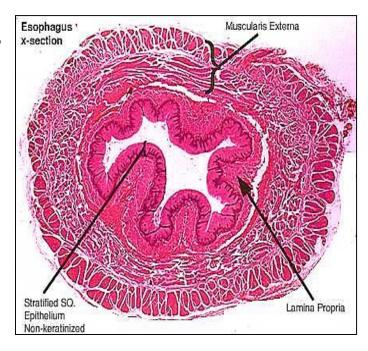

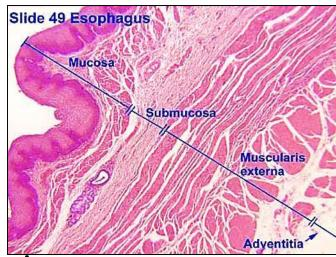

Adventitia: C.T. layer with NO peritoneum

Cross section in the Esophagus

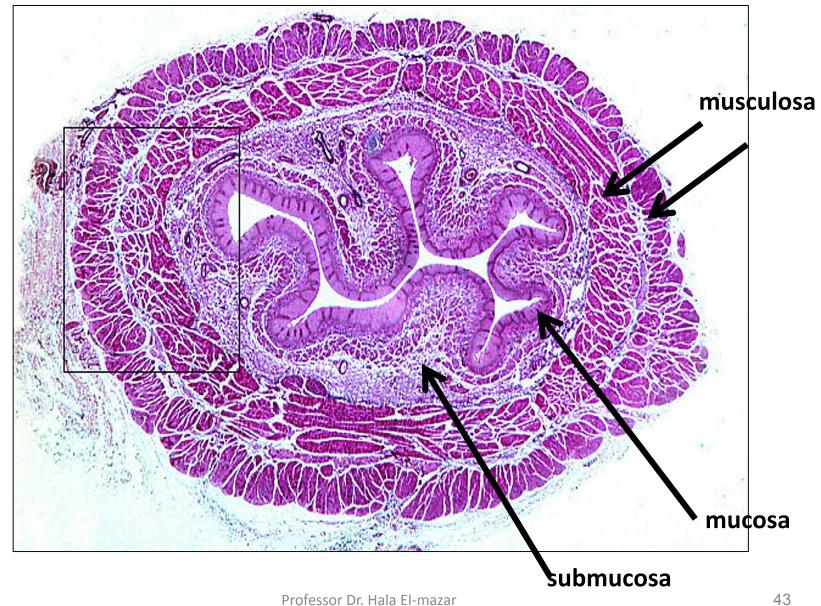

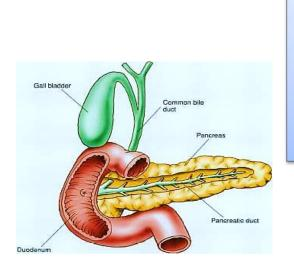

Pancreas

Exocrine

(Acini+ ducts)

Endocrine

Islets of Langerhans (Cells+ blood vessels)

3- Organs associated with digestive tract

- Liver
- Pancreas
- Gall bladder

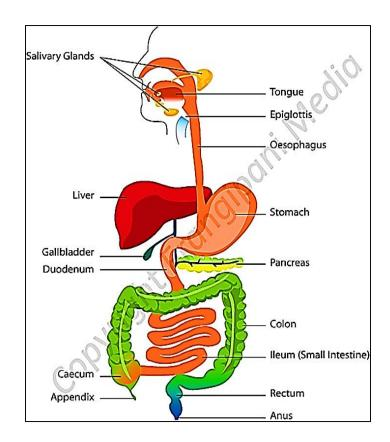

Pancreas

Is a gland with mixed gland

Exocrine part:

Secretory acini secrete enzymes
 that pass through pancreatic duct
 small intestine

Endocrine part (Islets of Langerhans):

- More at tail of pancreas
- Lie between exocrine acini
- Secrete hormones directly to blood

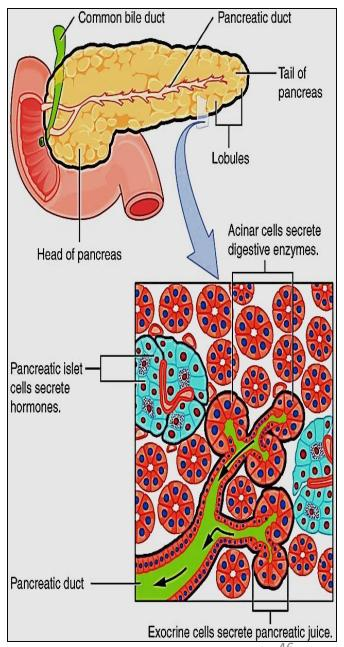

Section in pancreas

Pancreatic acini

Showing an islet of Langerhans

Islet surrounded by pancreatic acini

Islet cells enclose bl. vessels within

 Islet cells surrounded by reticular fibers to separate it from acinar cells

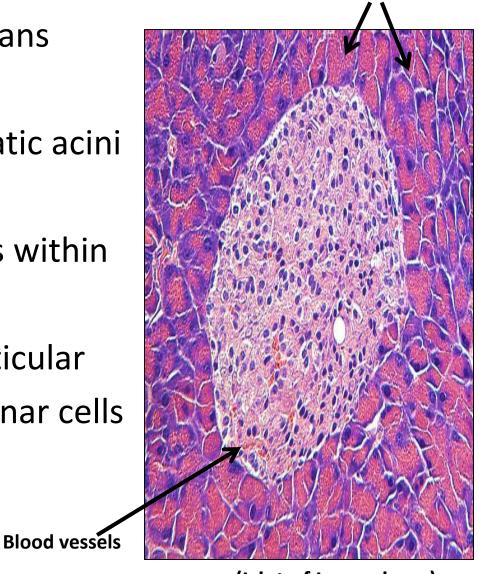

(Islet of Langerhans)

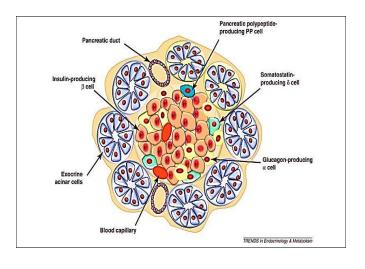

Cells of islet of Langerhans

Alpha cells 20% Glucagon 个 bl. glucose

Beta cells
70%
Insulin

bl. glucose

Delta cells
Somatostatin
Control other
Hormone
levels

F - cells

Pancreatic

Polypeptide
hormone

Controls

Pancreatic
acini

Regulation of blood glucose level

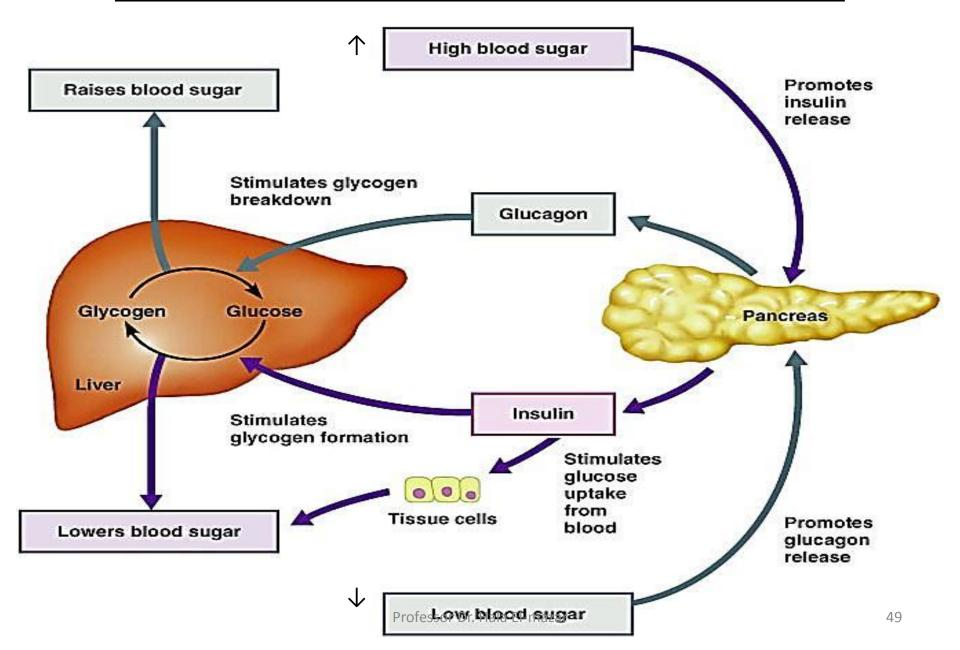

Thank you

